Axial (+3) Image



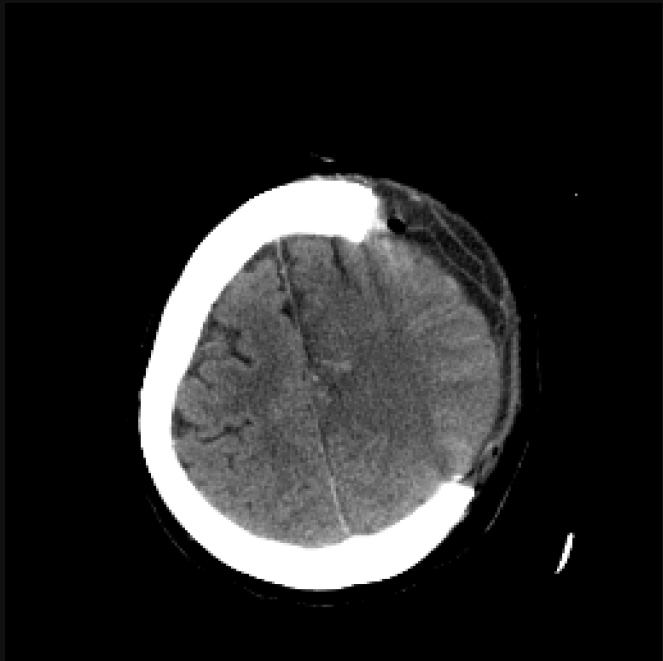

Axial (+3) Ground Truth



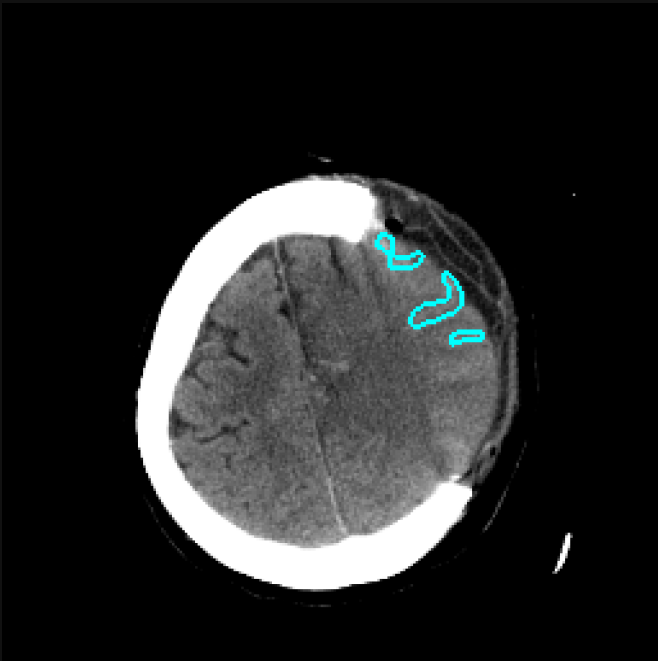

Axial (+3) Eval Composite



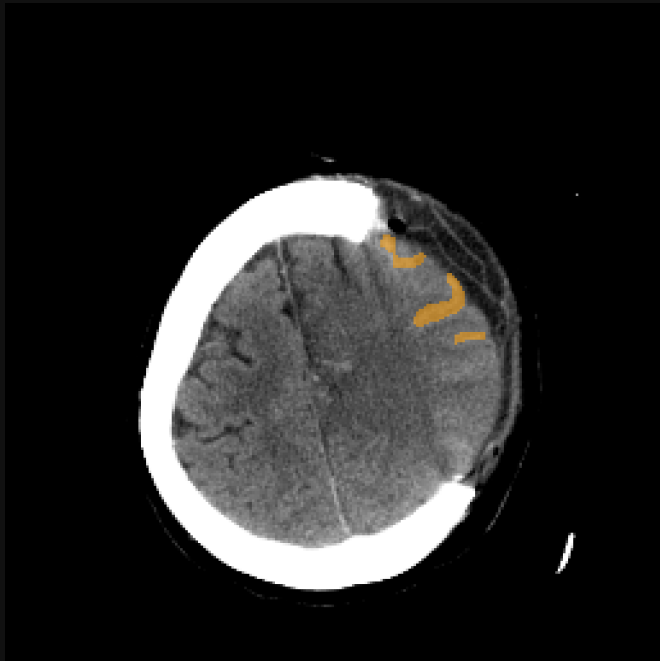

Patient: BHSD_0099
Dice: 0.0000 | IoU: 0.0000
Prec: 0.0000 | Rec: 0.0000 | Spec: 0.9990
TP:0 FP:4339 FN:3110 TN:4186855

GT Vol: 14.83 mL | Pred Vol: 20.69 mL
RVD: +39.5%
HD95: 144.26 mm | ASSD: 85.25 mm

Lesions GT/Pred: 15/4
Lesion Sens/Prec: 0.00/0.00

Optimal Thresh: 0.30 (Dice 0.0000)

Diagnosis:
Severe over-segmentation; spurious false-positive clusters present.
True Positive
False Positive
False Negative
Ground Truth

Axial (Center) Image



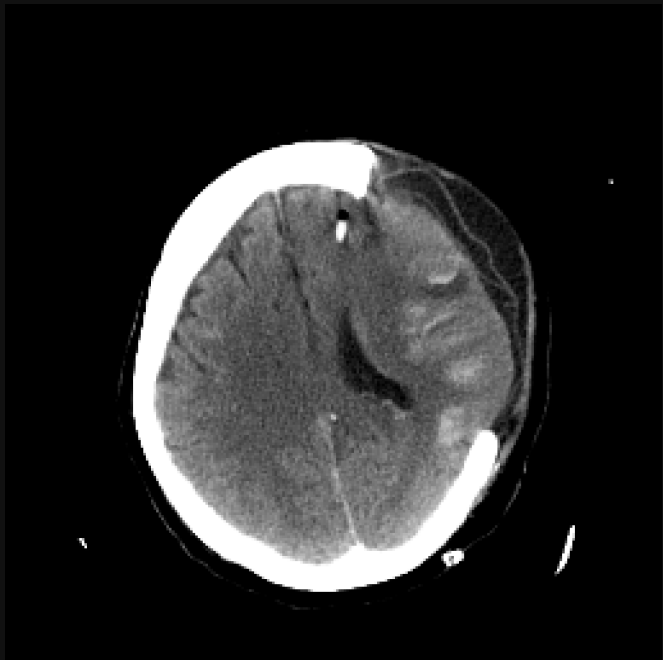

Axial (Center) Ground Truth



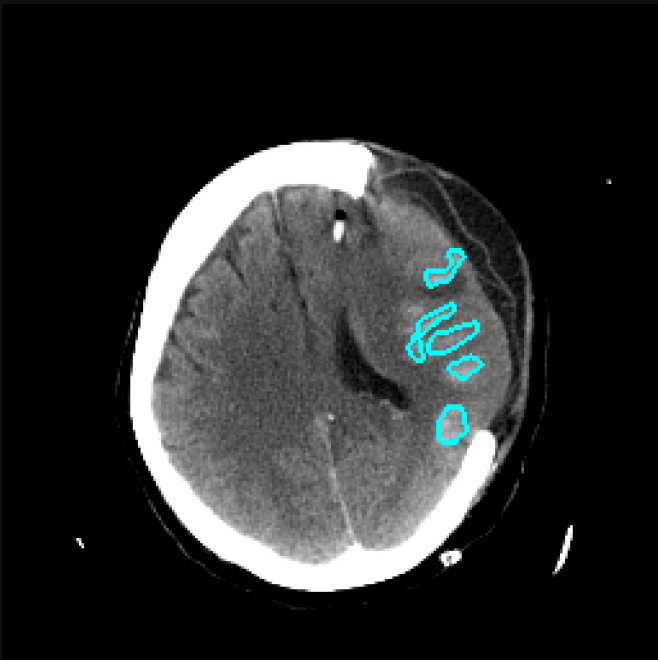

Axial (Center) Eval Composite



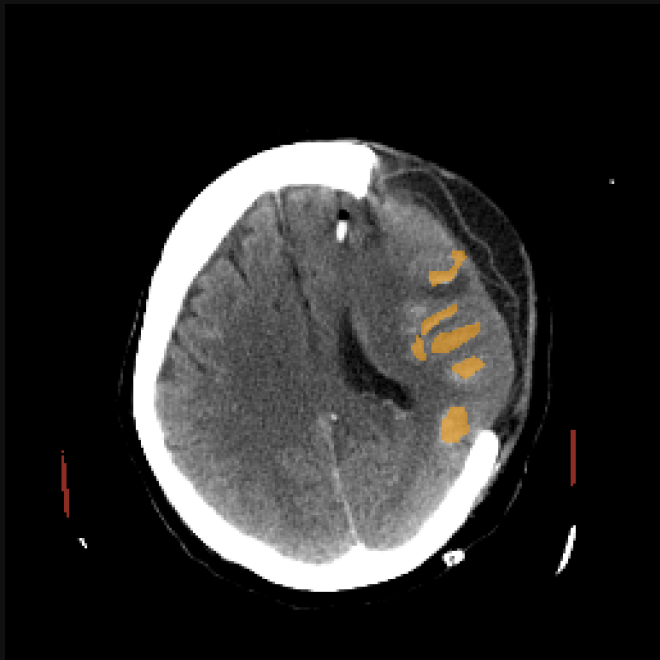

Axial (-3) Image



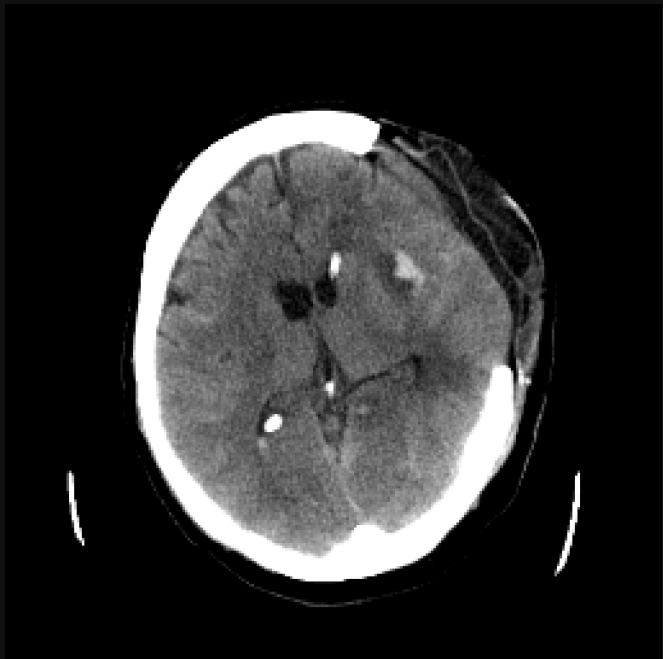

Axial (-3) Ground Truth



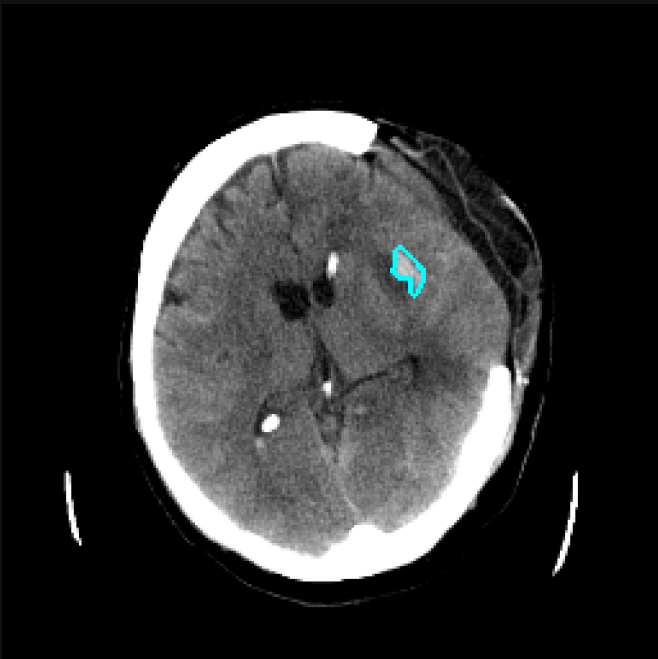

Axial (-3) Eval Composite

