

Axial (+3) Image



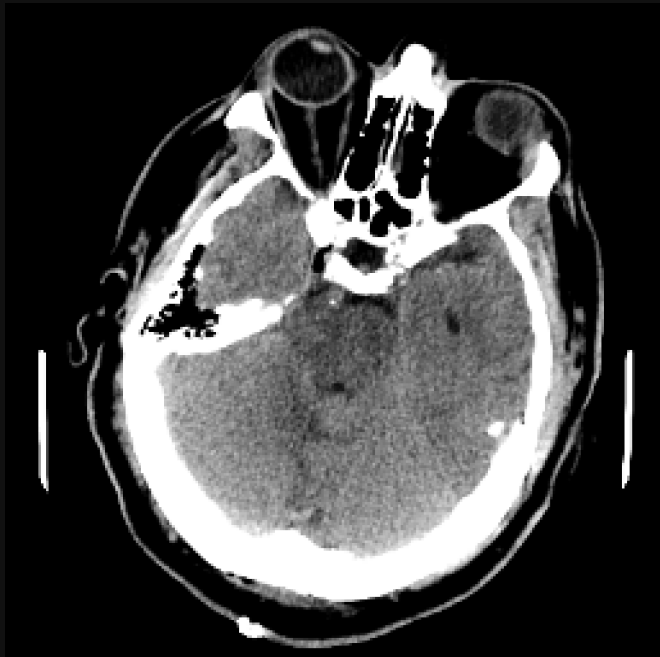

Axial (+3) Ground Truth



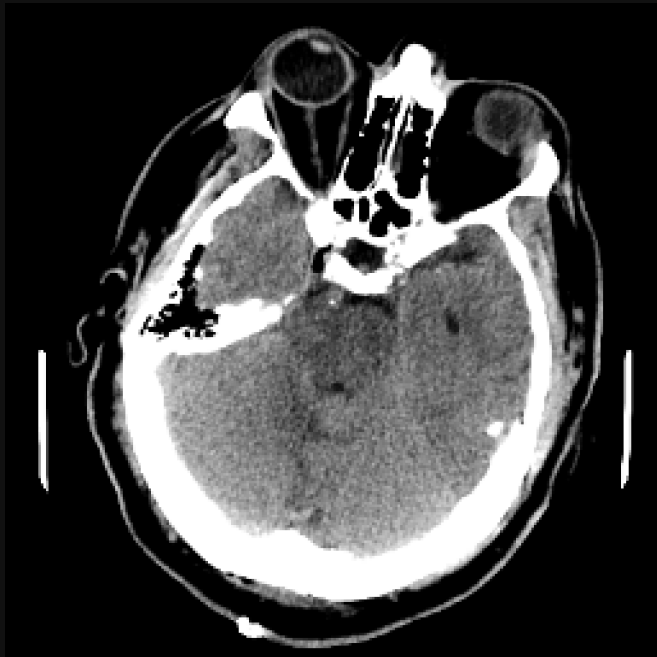

Axial (+3) Eval Composite



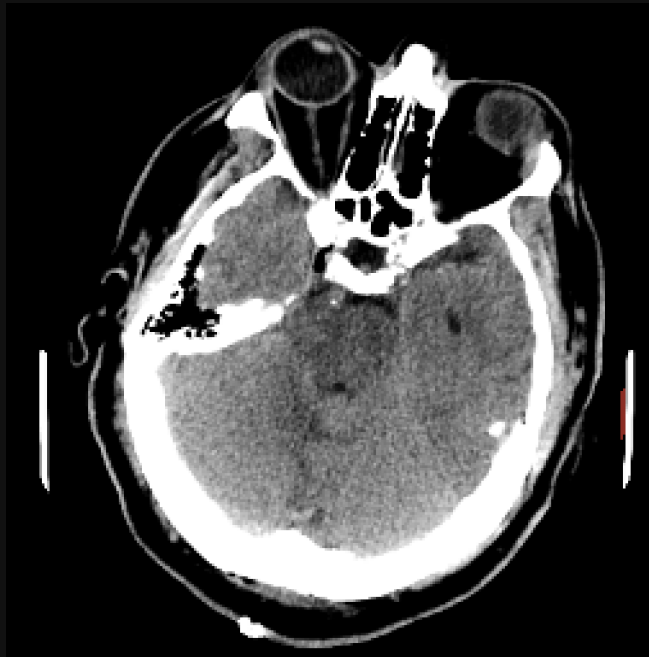

Patient: BHSD_0100
Dice: 0.0829 | IoU: 0.0433
Prec: 0.1331 | Rec: 0.0602 | Spec: 0.9998
TP:160 FP:1042 FN:2496 TN:4190606

GT Vol: 9.72 mL | Pred Vol: 4.40 mL
RVD: -54.7%
HD95: 117.82 mm | ASSD: 70.92 mm

Lesions GT/Pred: 2/5
Lesion Sens/Prec: 0.00/0.00

Optimal Thresh: 0.30 (Dice 0.1009)

Diagnosis:
Severe under-segmentation; missed significant hemorrhage volume.
True Positive
False Positive
False Negative
Ground Truth

Axial (Center) Image



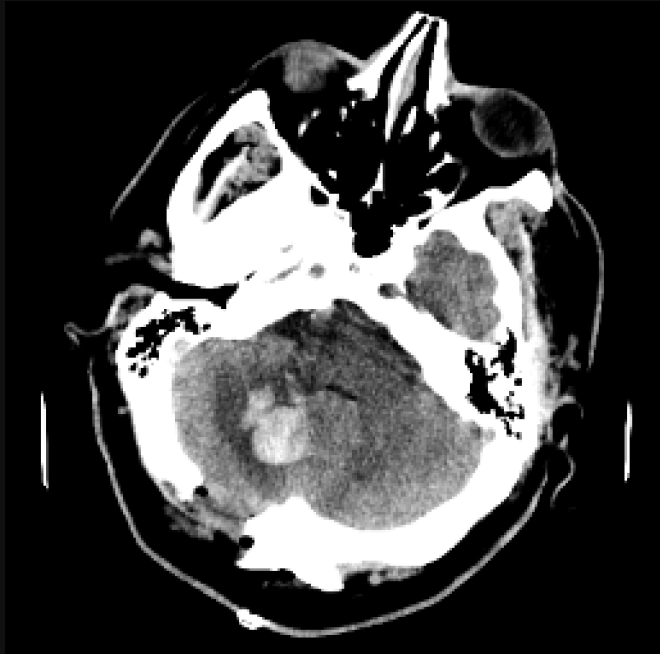

Axial (Center) Ground Truth



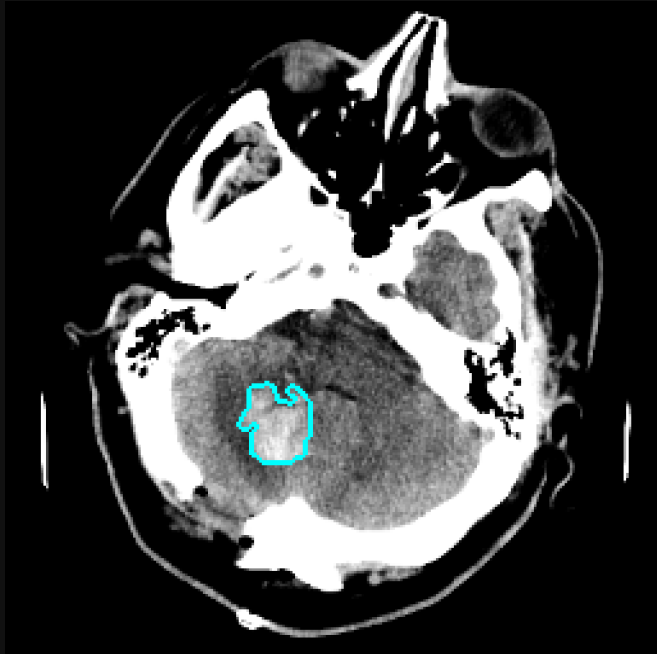

Axial (Center) Eval Composite



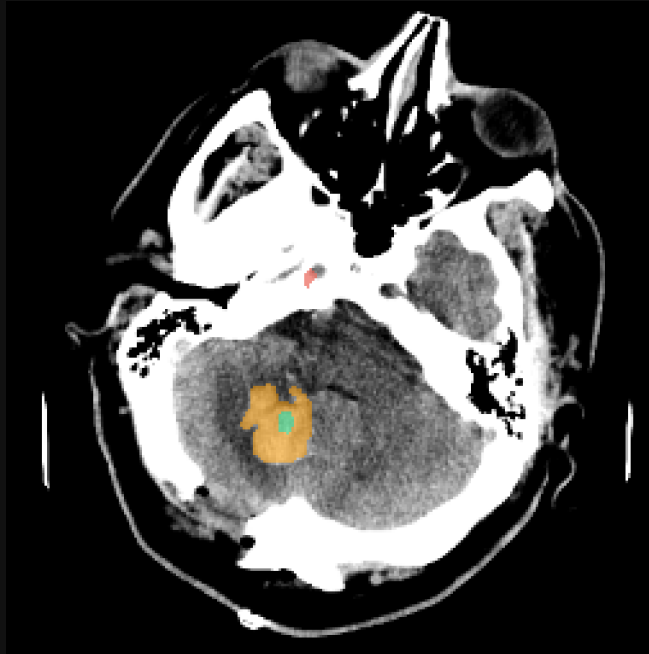

Axial (-3) Image



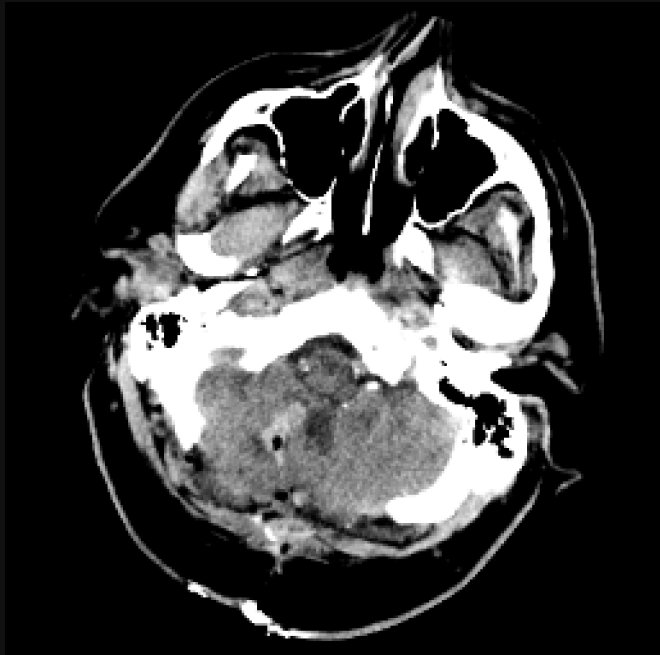

Axial (-3) Ground Truth



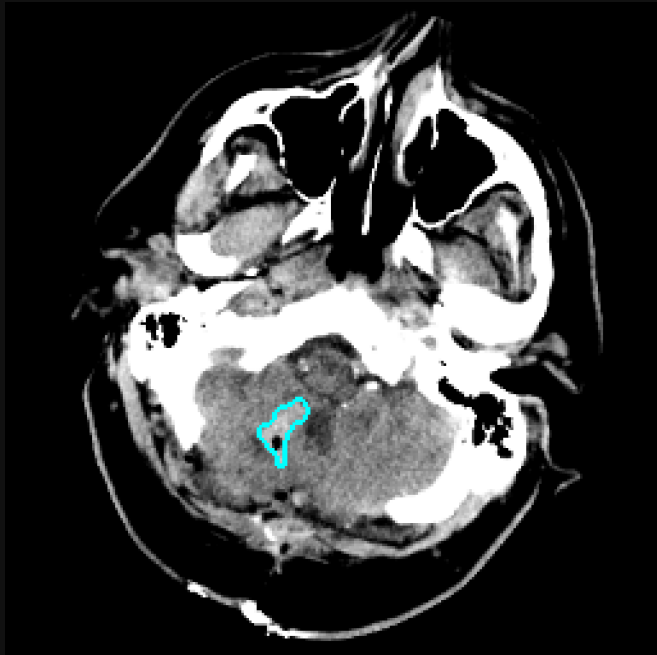

Axial (-3) Eval Composite

