Axial (+3) Image



Axial (+3) Ground Truth



Axial (+3) Eval Composite



Patient: BHSD_0101
Dice: 0.0000 | IoU: 0.0000
Prec: 0.0000 | Rec: 0.0000 | Spec: 1.0000
TP:0 FP:74 FN:40 TN:4194190

GT Vol: 0.19 mL | Pred Vol: 0.35 mL
RVD: +85.0%
HD95: 151.68 mm | ASSD: 144.87 mm

Lesions GT/Pred: 1/6
Lesion Sens/Prec: 0.00/0.00

Optimal Thresh: 0.30 (Dice 0.0000)

Diagnosis:
Model struggled on a small lesion (GT volume 0.19 mL) — low Dice here is partly a size-effect artifact, not purely a model failure. Boundary distance is large (HD95=151.7mm), indicating localized regions of substantial disagreement even where bulk overlap looks fine.

True Positive
False Positive
False Negative
Ground Truth

Axial (Center) Image



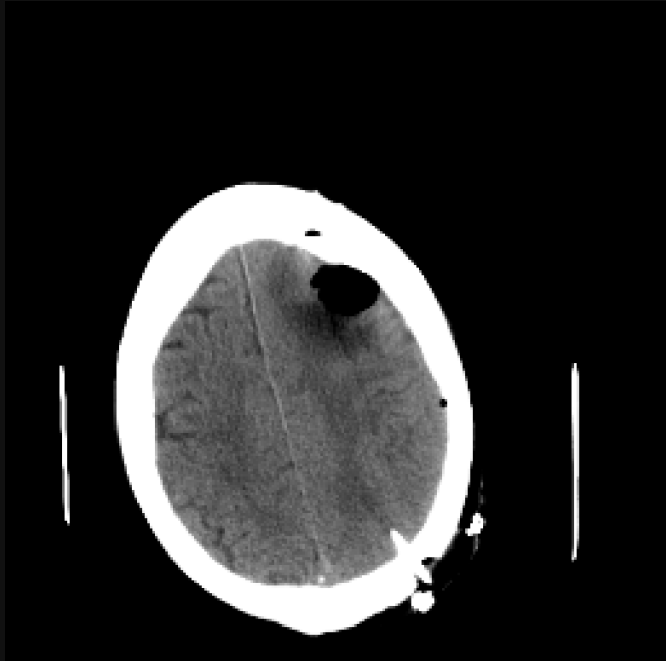

Axial (Center) Ground Truth



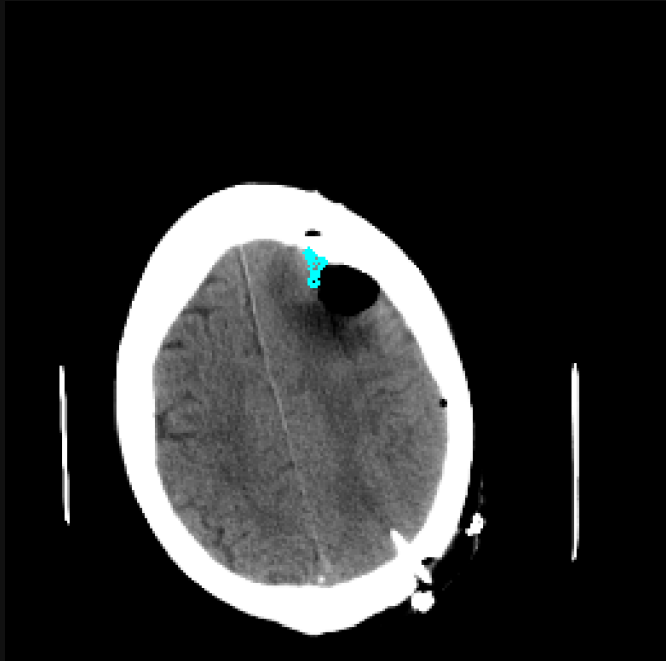

Axial (Center) Eval Composite



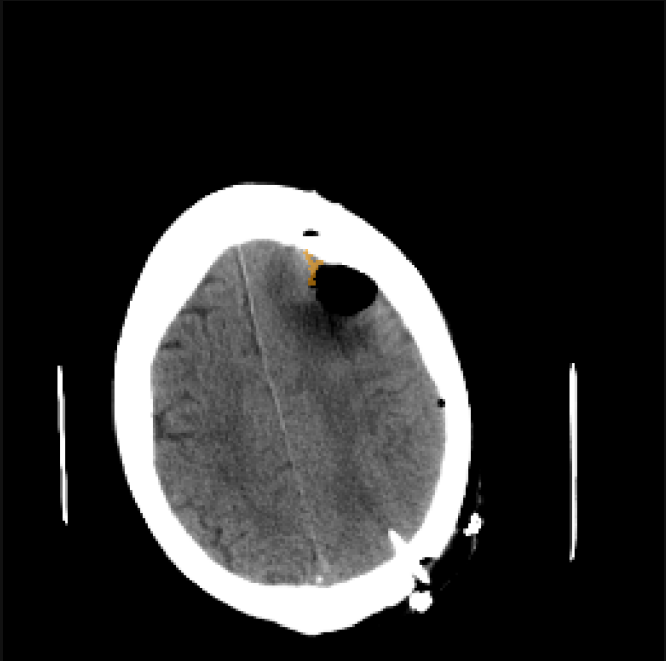

Axial (-3) Image



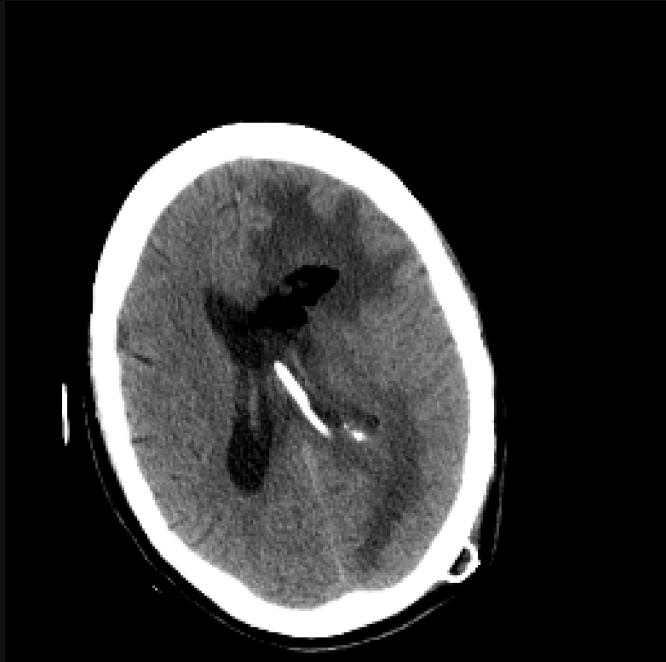

Axial (-3) Ground Truth



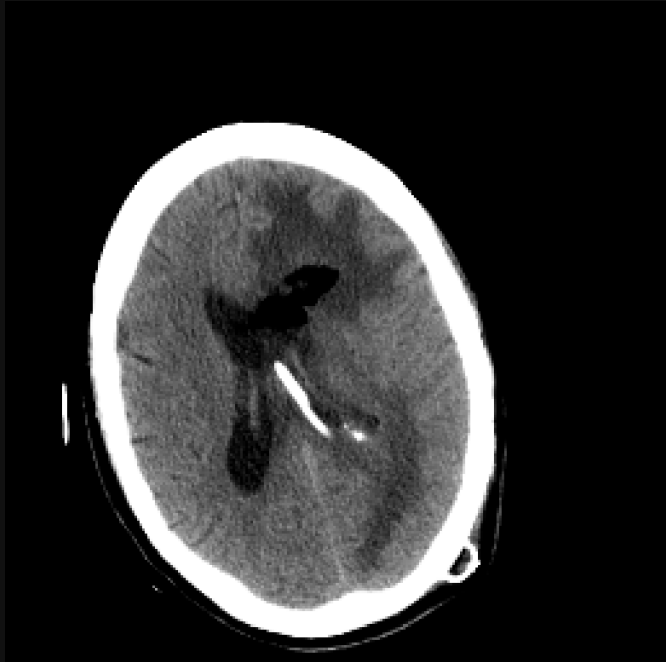

Axial (-3) Eval Composite

