Axial (+3) Image



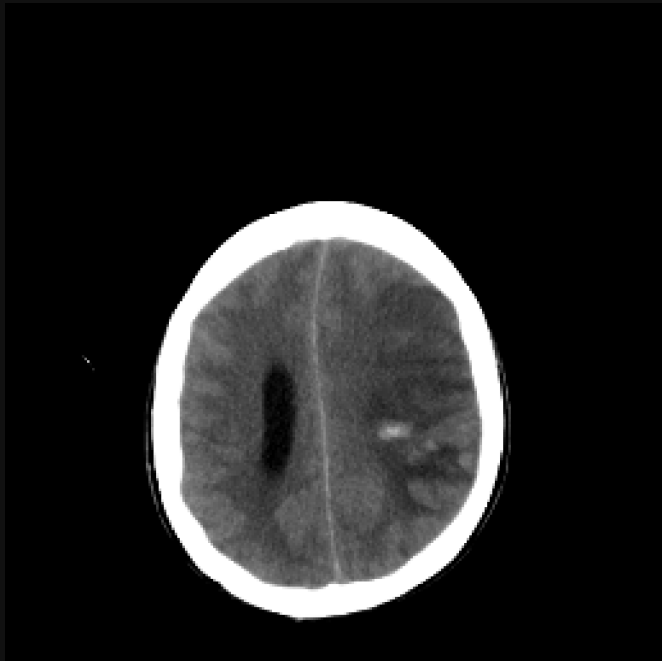

Axial (+3) Ground Truth



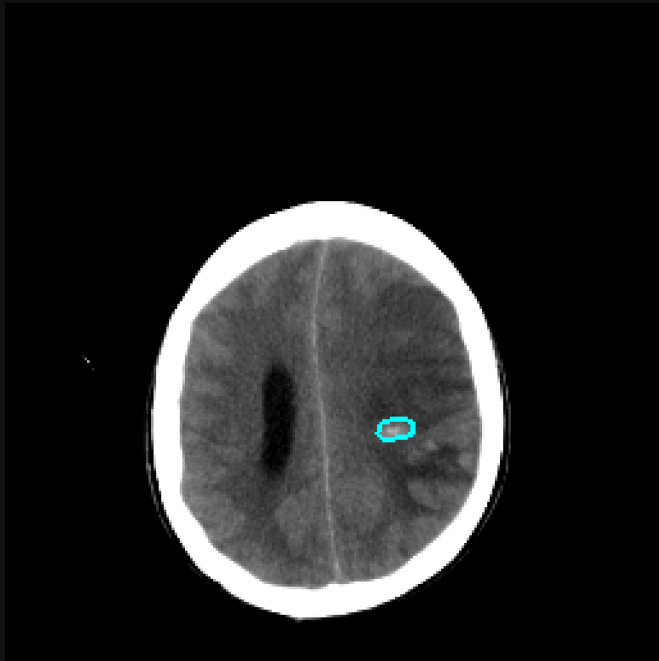

Axial (+3) Eval Composite



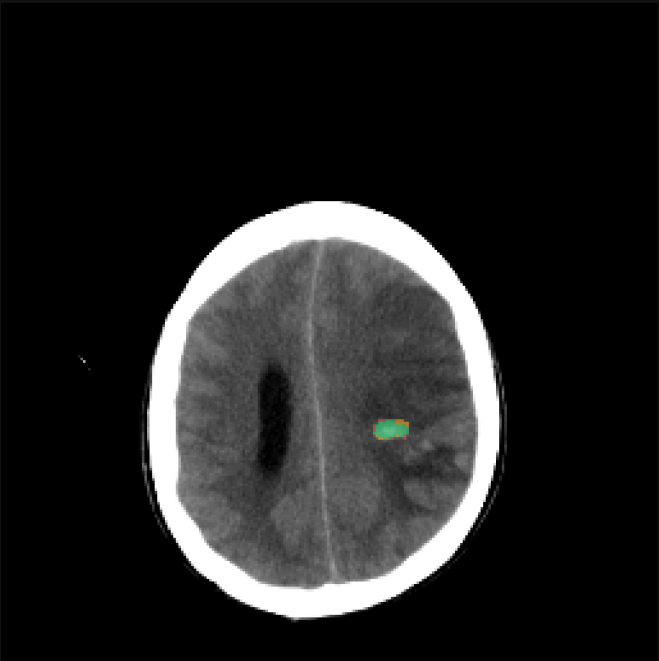

Patient: BHSD_0103
Dice: 0.6593 | IoU: 0.4917
Prec: 0.5433 | Rec: 0.8382 | Spec: 0.9993
TP:3709 FP:3118 FN:716 TN:4186761

GT Vol: 25.35 mL | Pred Vol: 39.10 mL
RVD: +54.3%
HD95: 10.11 mm | ASSD: 4.02 mm

Lesions GT/Pred: 2/1
Lesion Sens/Prec: 0.50/1.00

Optimal Thresh: 0.70 (Dice 0.6814)

Diagnosis:
Tendency toward over-segmentation and false-positive boundaries.
Multi-focal Case: Missed 1 of 2 distinct hemorrhage foci entirely, despite decent false-positive overlap on the detected ones. Boundary distance is large (HD95=10.1mm), indicating localized regions of substantial disagreement even where bulk overlap looks fine.

True Positive
False Positive
False Negative
Ground Truth

Axial (Center) Image



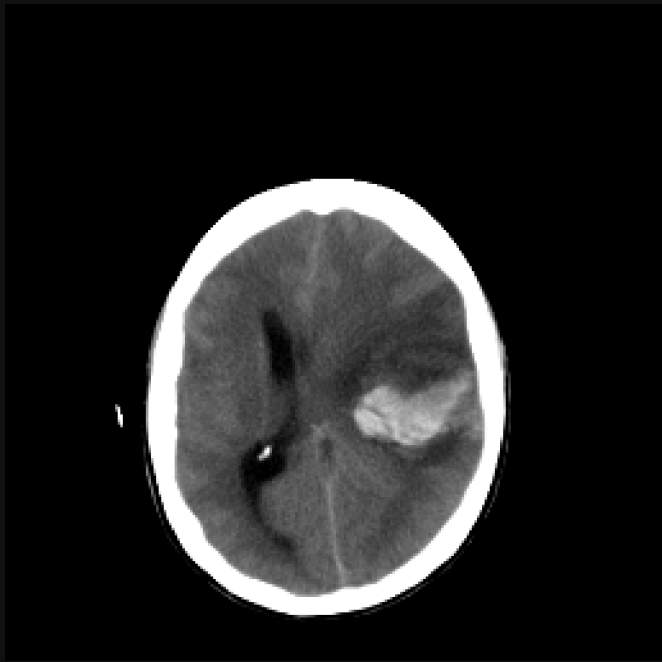

Axial (Center) Ground Truth



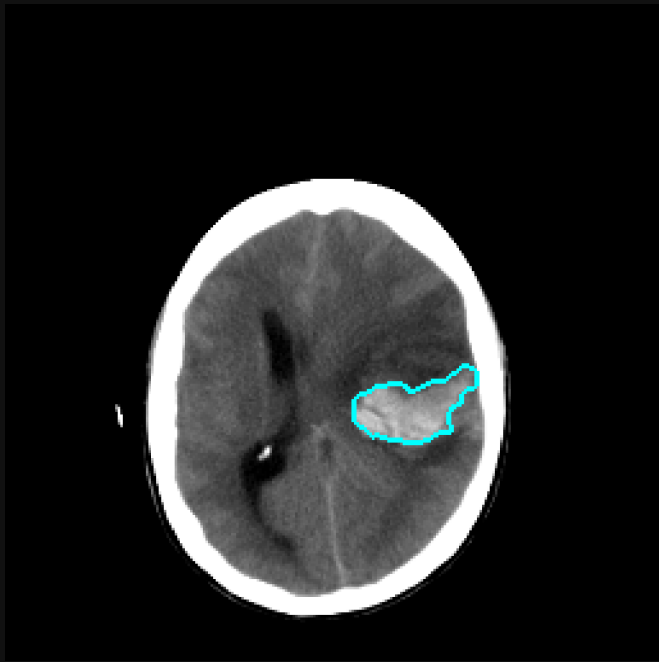

Axial (Center) Eval Composite



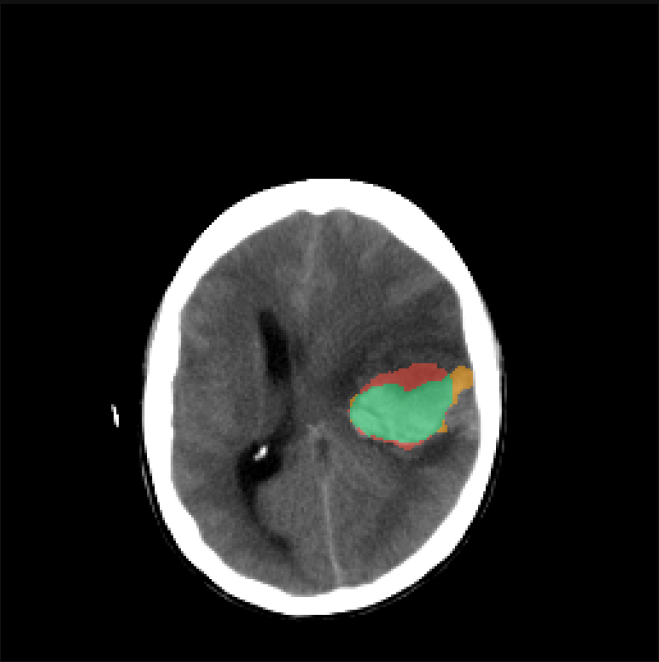

Axial (-3) Image



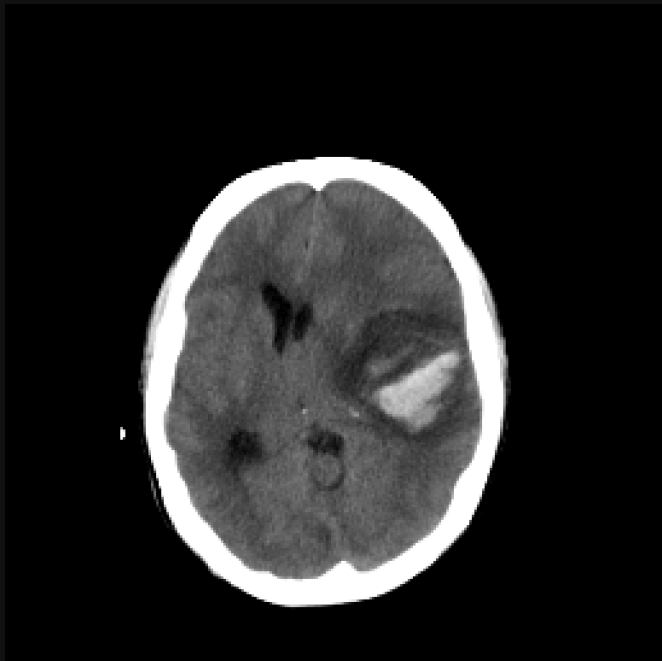

Axial (-3) Ground Truth



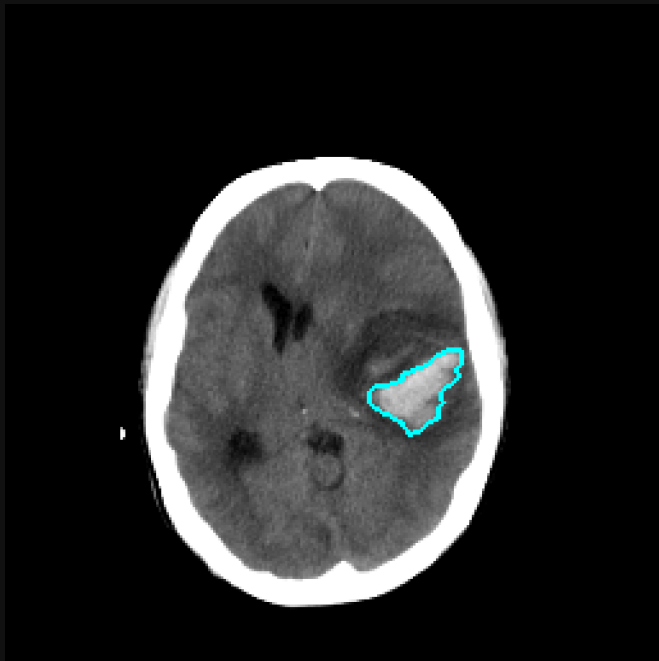

Axial (-3) Eval Composite

