Axial (+3) Image



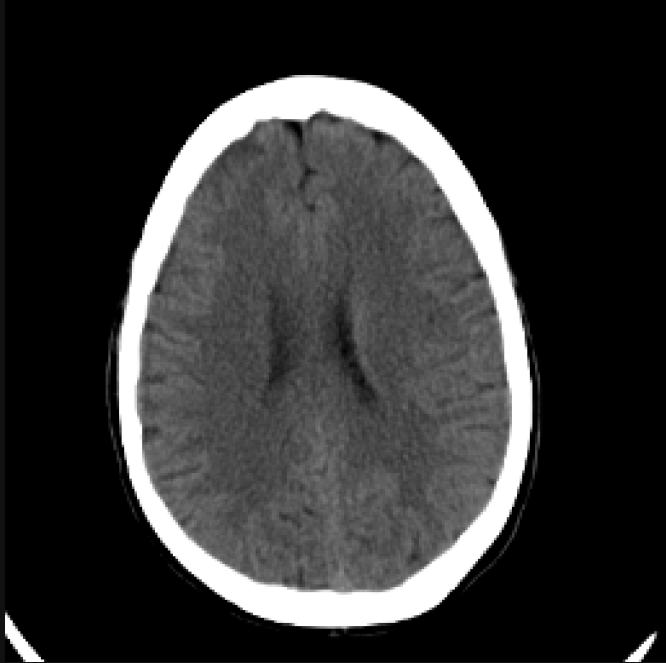

Axial (+3) Ground Truth



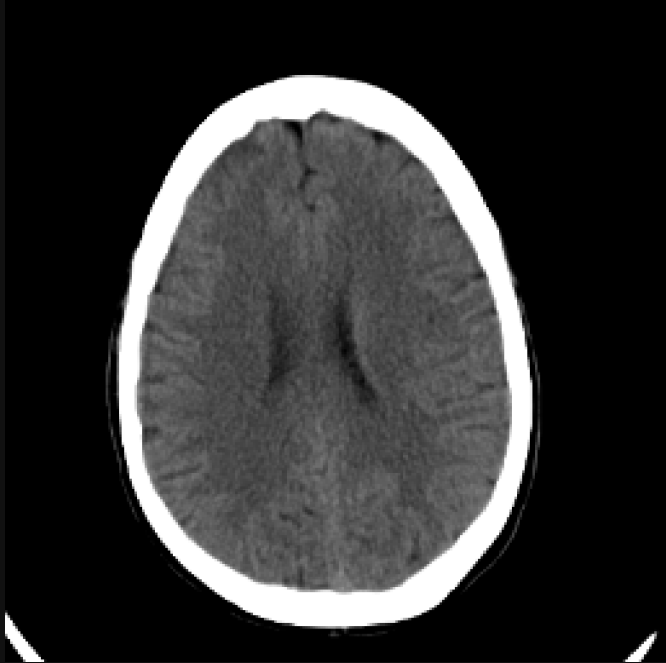

Axial (+3) Eval Composite



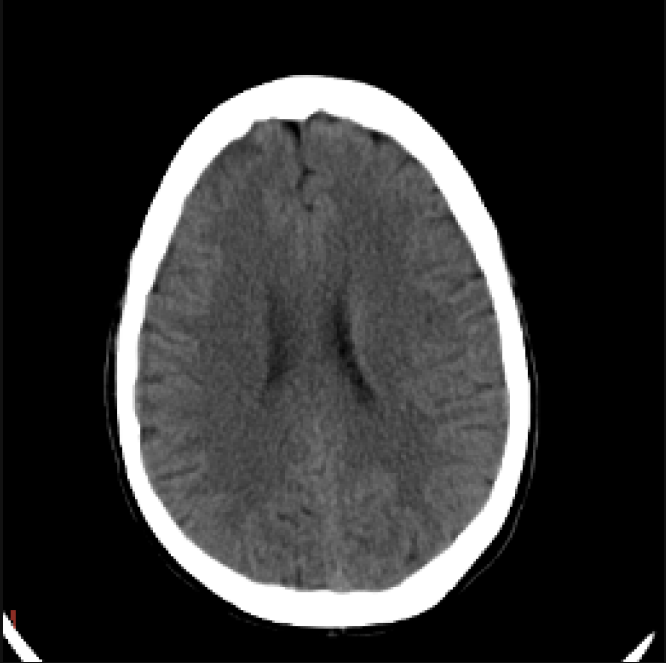

Patient: BHSD_0104
Dice: 0.0000 | IoU: 0.0000
Prec: 0.0000 | Rec: 0.0000 | Spec: 0.9998
TP:0 FP:832 FN:148 TN:4193324

GT Vol: 0.54 mL | Pred Vol: 3.02 mL
RVD: +462.2%
HD95: 102.59 mm | ASSD: 68.98 mm

Lesions GT/Pred: 1/10
Lesion Sens/Prec: 0.00/0.00

Optimal Thresh: 0.30 (Dice 0.0000)

Diagnosis:
Model struggled on a small lesion (GT volume 0.54 mL) — low Dice here is partly a size-effect artifact, not purely a model failure. Boundary distance is large (HD95=102.6mm), indicating localized regions of substantial disagreement even where bulk overlap looks fine.

- True Positive
- False Positive
- False Negative
- Ground Truth

Axial (Center) Image



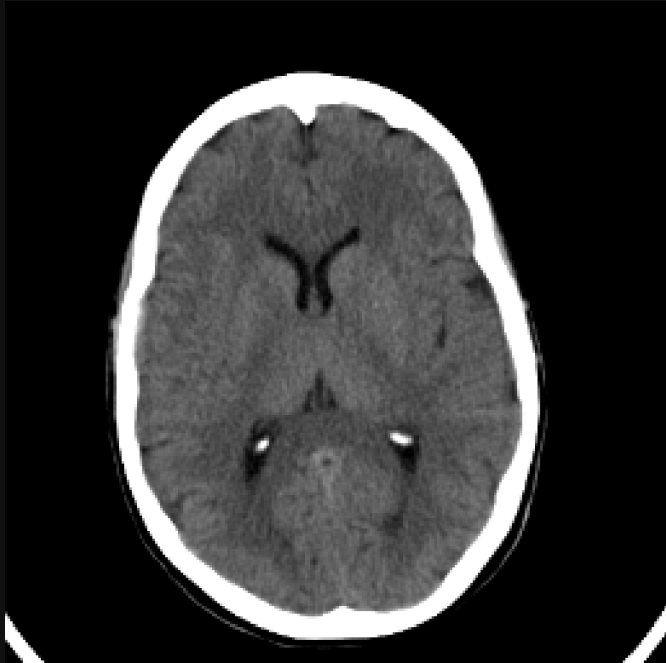

Axial (Center) Ground Truth



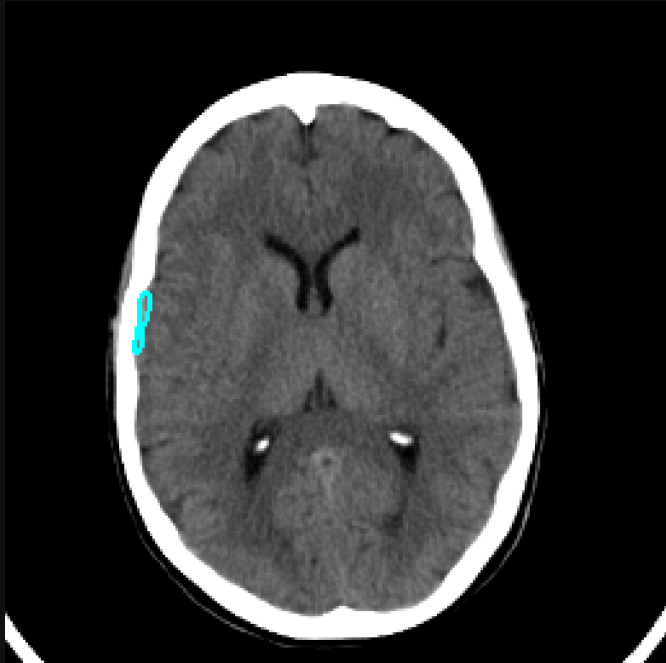

Axial (Center) Eval Composite



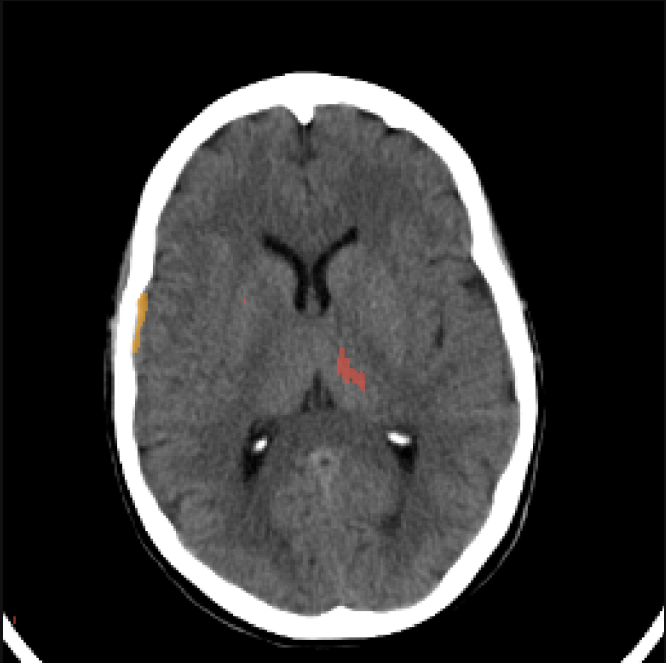

Axial (-3) Image



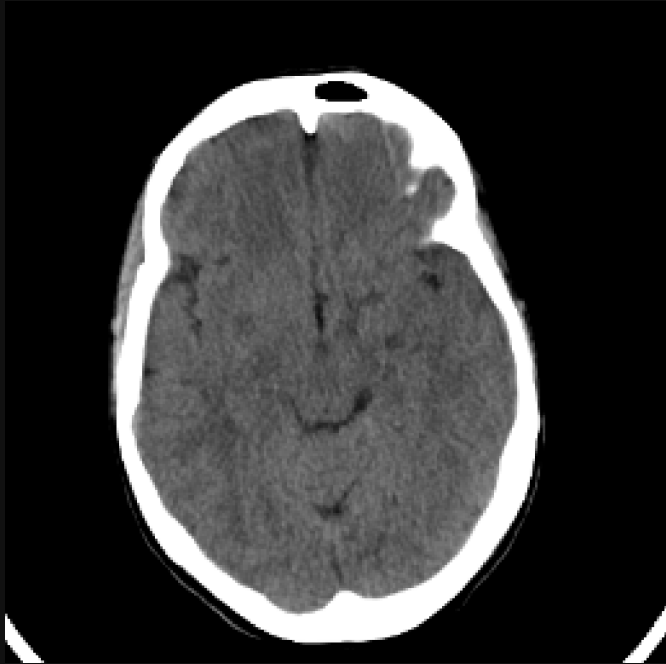

Axial (-3) Ground Truth



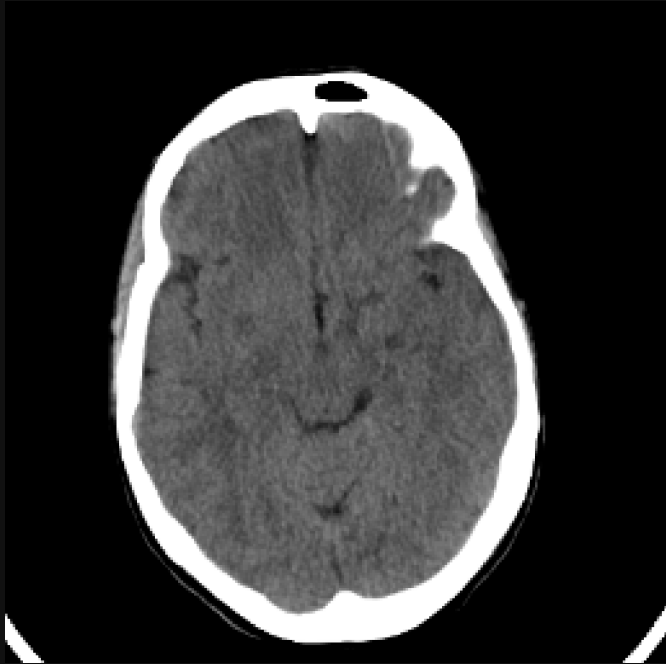

Axial (-3) Eval Composite

