

Axial (+3) Image



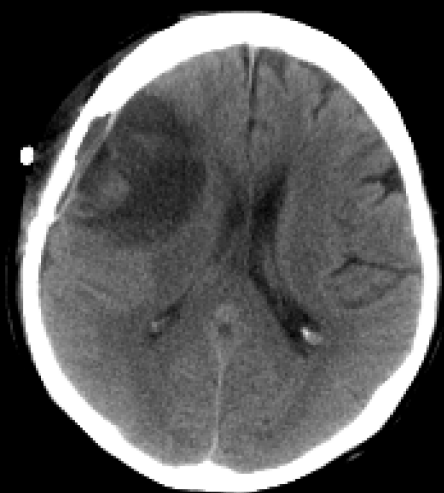

Axial (+3) Ground Truth



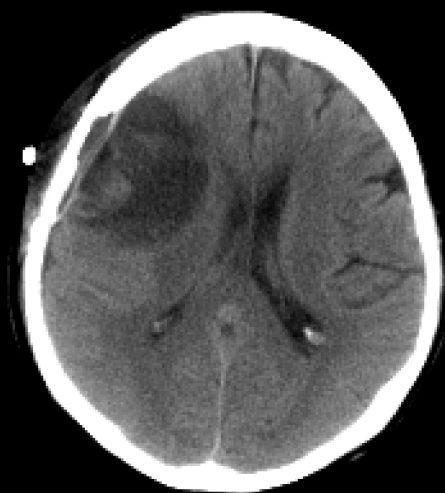

Axial (+3) Eval Composite



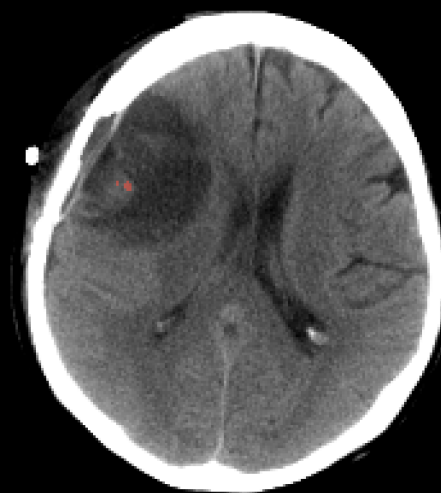

Patient: BHSD_0106
Dice: 0.0053 | IoU: 0.0026
Prec: 0.0046 | Rec: 0.0062 | Spec: 0.9996
TP:8 FP:1735 FN:1288 TN:4191273

GT Vol: 6.18 mL | Pred Vol: 8.31 mL
RVD: +34.5%
HD95: 41.32 mm | ASSD: 27.92 mm

Lesions GT/Pred: 4/5
Lesion Sens/Prec: 0.00/0.00

Optimal Thresh: 0.50 (Dice 0.0053)

Diagnosis:
Severe over-segmentation; spurious false-positive clusters present.
Major focal case: missed 4 of 4 distinct hemorrhage foci entirely, despite
minor false-positive overlap on the detected ones. Boundary distance is
large (HD95 = 41.3mm), indicating localized regions of substantial
disagreement even where bulk overlap looks fine.

Axial (Center) Image



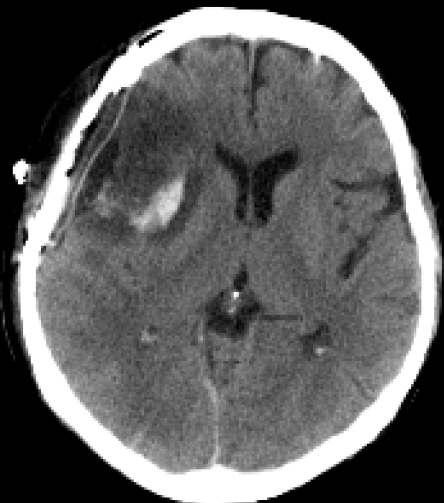

Axial (Center) Ground Truth



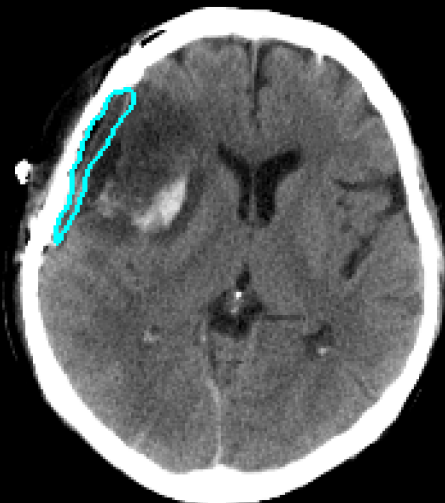

Axial (Center) Eval Composite



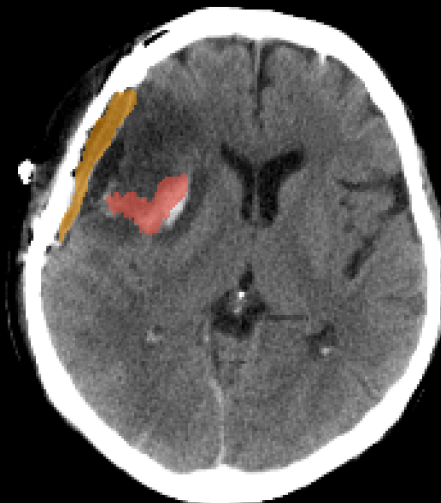

Axial (-3) Image



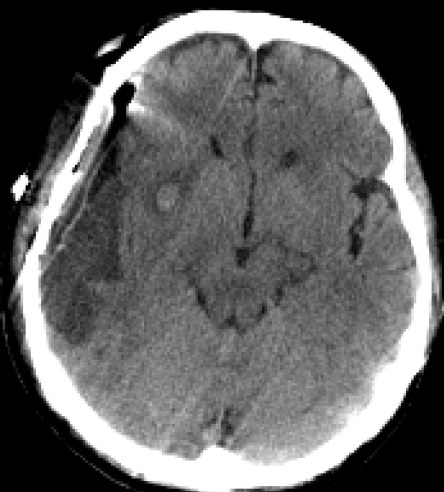

Axial (-3) Ground Truth



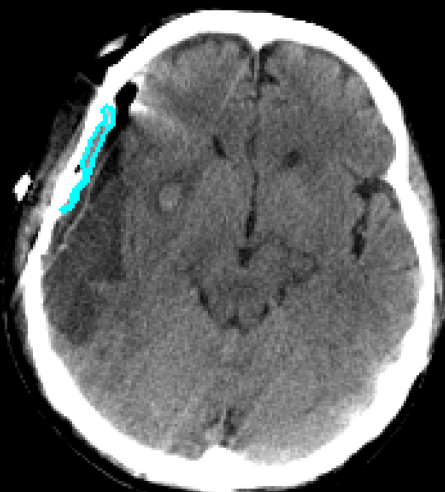

Axial (-3) Eval Composite

