Axial (+3) Image



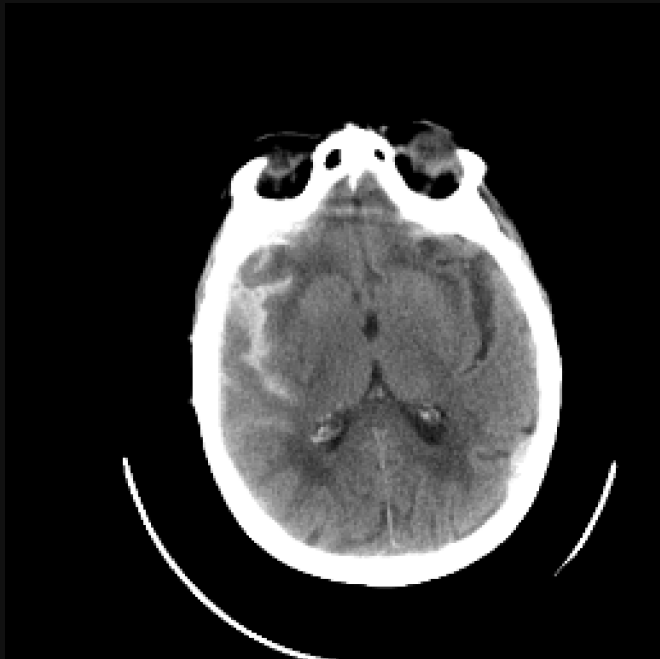

Axial (+3) Ground Truth



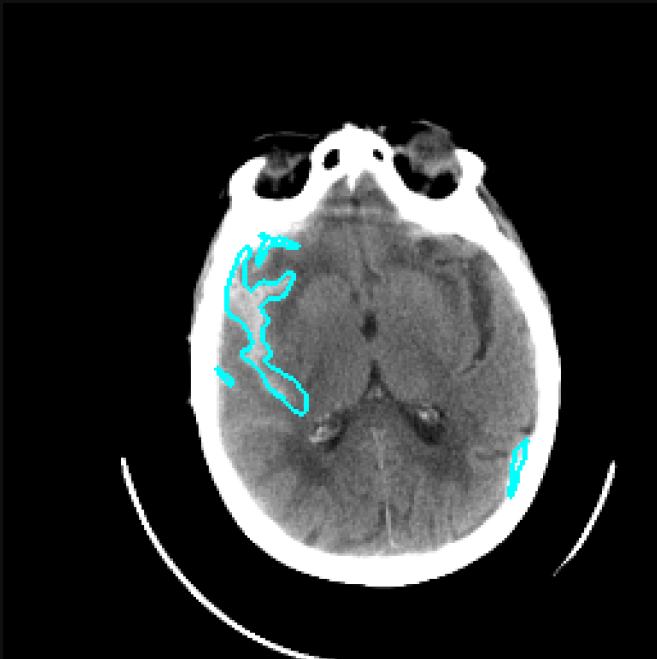

Axial (+3) Eval Composite



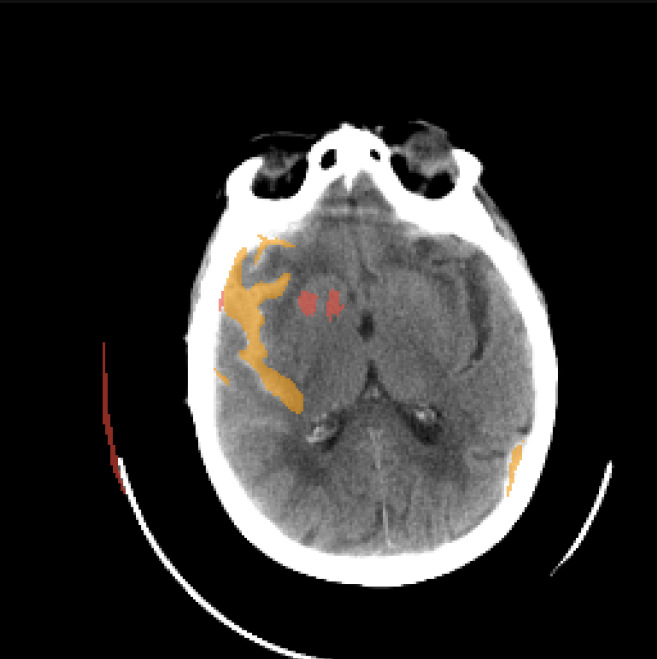

Patient: BHSD_0107
Dice: 0.2374 | IoU: 0.1347
Prec: 0.2075 | Rec: 0.2774 | Spec: 0.9981
TP:2045 FP:7811 FN:5328 TN:4179120

GT Vol: 35.16 mL | Pred Vol: 47.00 mL
RVD: +33.7%
HD95: 68.57 mm | ASSD: 30.16 mm

Lesions GT/Pred: 6/9
Lesion Sens/Prec: 0.17/0.14

Optimal Thresh: 0.70 (Dice 0.2498)

Diagnosis:
Severe over-segmentation; spurious false-positive clusters present.
Multi-focal case: missed 5 of 6 distinct hemorrhage foci entirely, despite
detrimental false overlap on the detected ones. Boundary distance is
large (HD95=68.6mm), indicating localized regions of substantial
disagreement even where bulk overlap looks fine.

Legend:
True Positive
False Positive
False Negative
Ground Truth

Axial (Center) Image



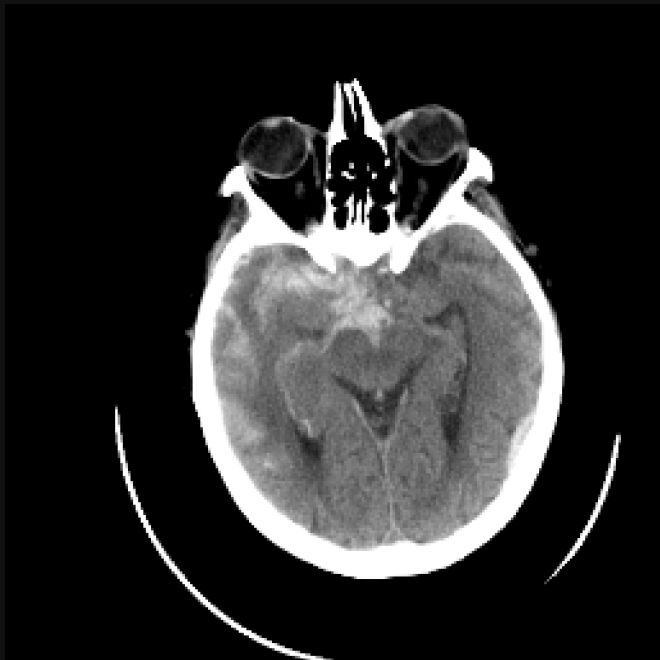

Axial (Center) Ground Truth



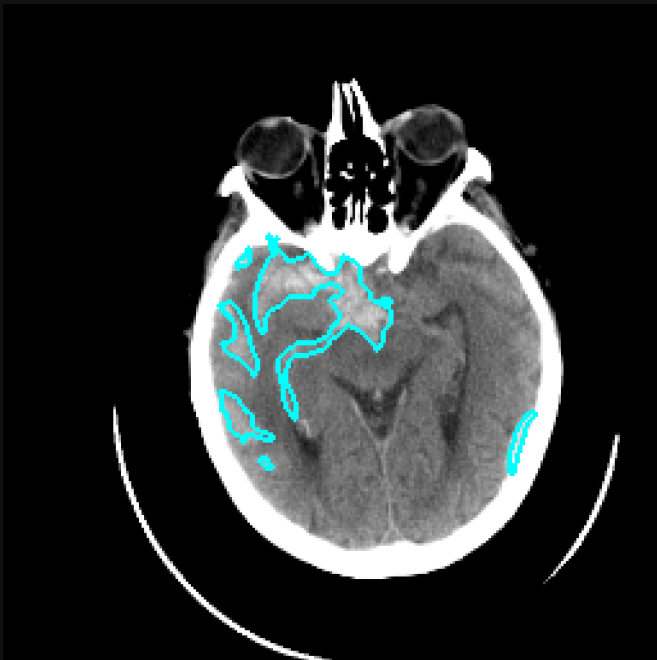

Axial (Center) Eval Composite



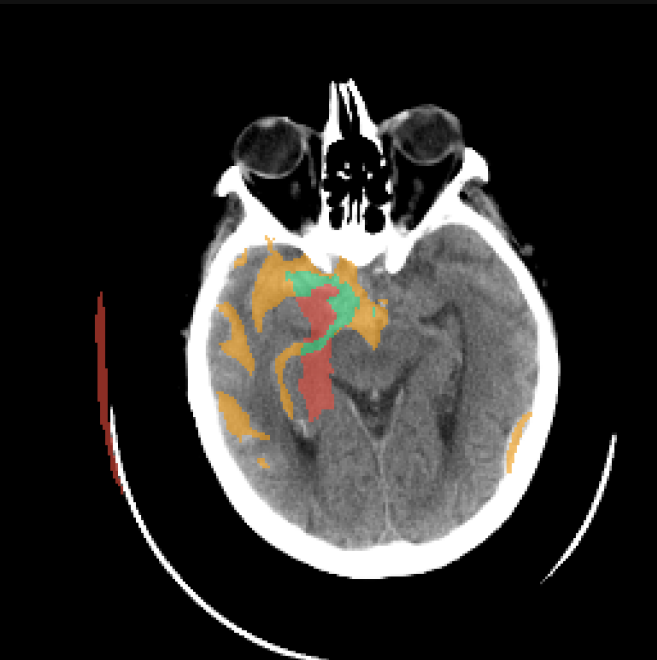

Axial (-3) Image



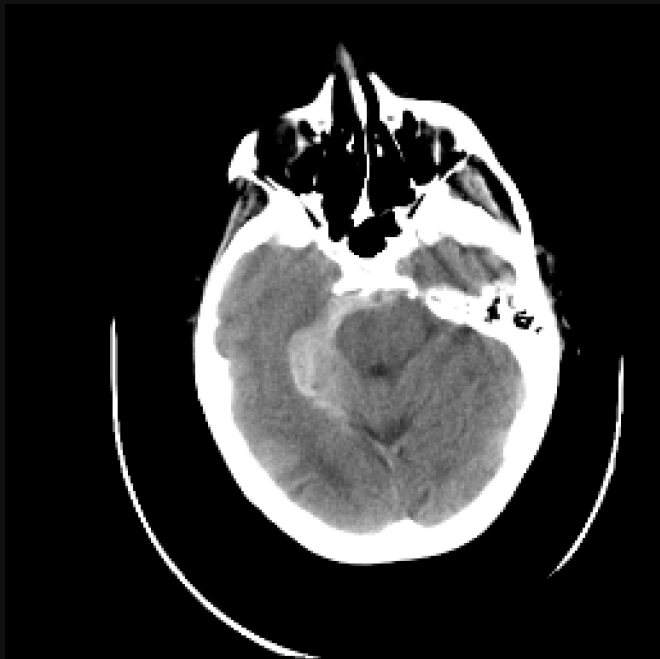

Axial (-3) Ground Truth



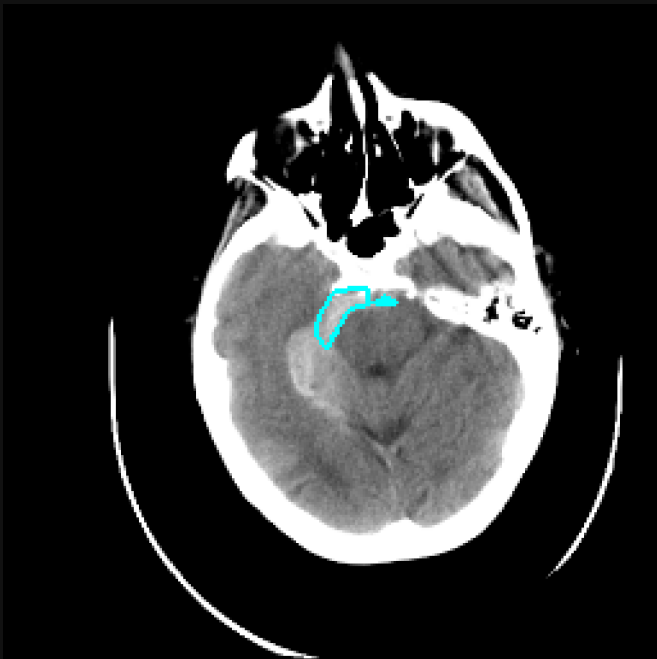

Axial (-3) Eval Composite

