Axial (+3) Image



Axial (+3) Ground Truth



Axial (+3) Eval Composite



Patient: BHSD\_0108  
Dice: 0.0000 | IoU: 0.0000  
Prec: 0.0000 | Rec: 0.0000 | Spec: 0.9993  
TP:0 FP:2896 FN:83 TN:4191325

GT Vol: 0.40 mL | Pred Vol: 13.81 mL  
RVD: +3389.2%  
HD95: 141.98 mm | ASSD: 98.25 mm

Lesions GT/Pred: 1/6  
Lesion Sens/Prec: 0.00/0.00

Optimal Thresh: 0.30 (Dice 0.0000)

Diagnosis:  
Model struggled on a small lesion (GT volume 0.40 mL) — low Dice here is partly a size-effect artifact, not purely a model failure. Boundary distance is large (HD95=142.0mm), indicating localized regions of substantial disagreement even where bulk overlap looks fine.

True Positive  
False Positive  
False Negative  
Ground Truth

Axial (Center) Image



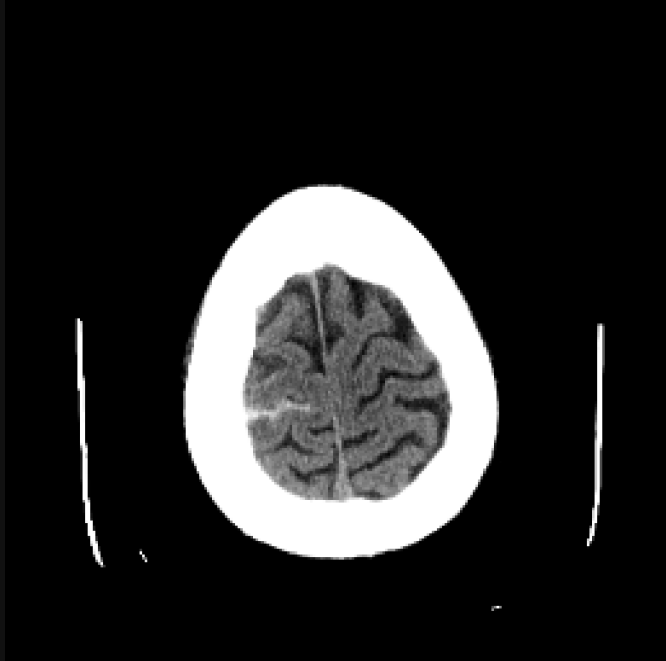

Axial (Center) Ground Truth



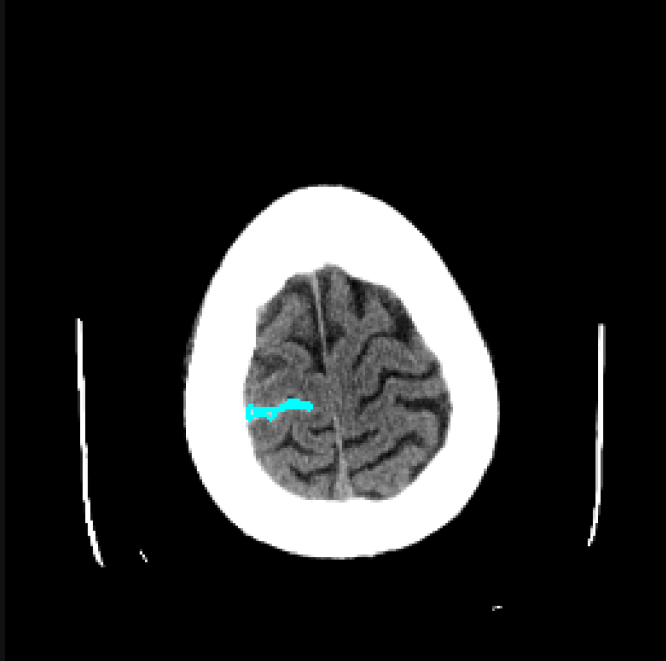

Axial (Center) Eval Composite



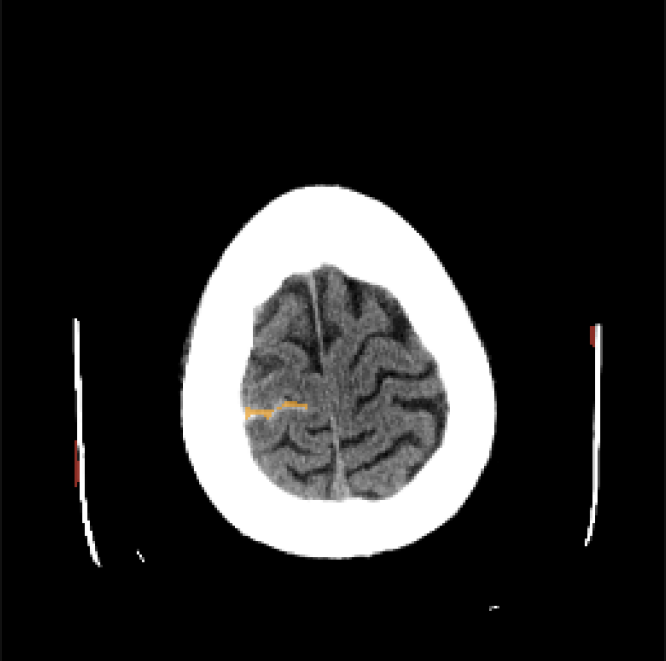

Axial (-3) Image



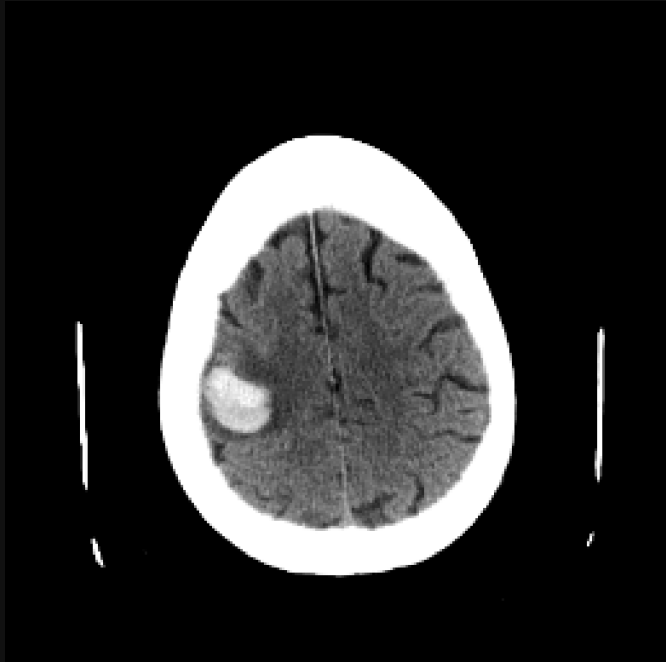

Axial (-3) Ground Truth



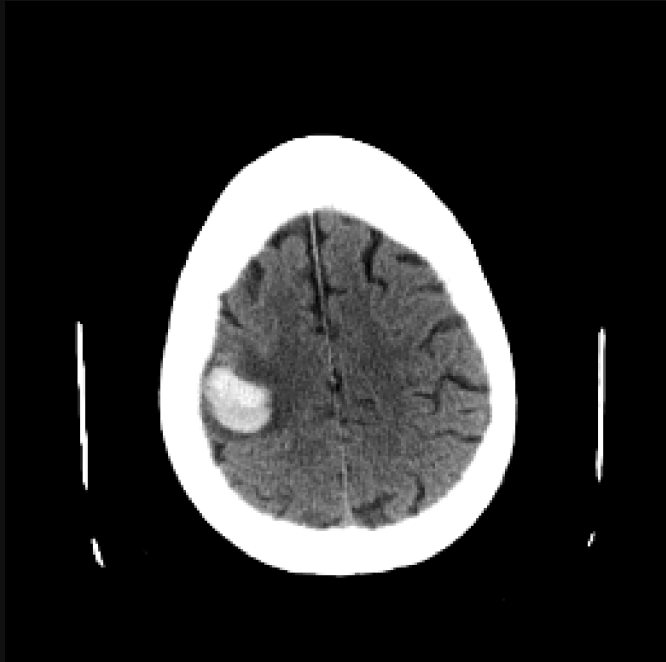

Axial (-3) Eval Composite

