Axial (+3) Image



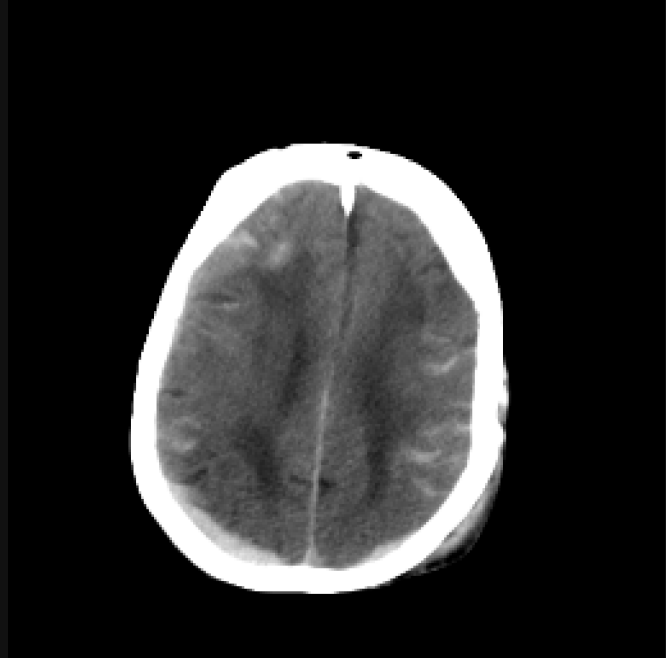

Axial (+3) Ground Truth



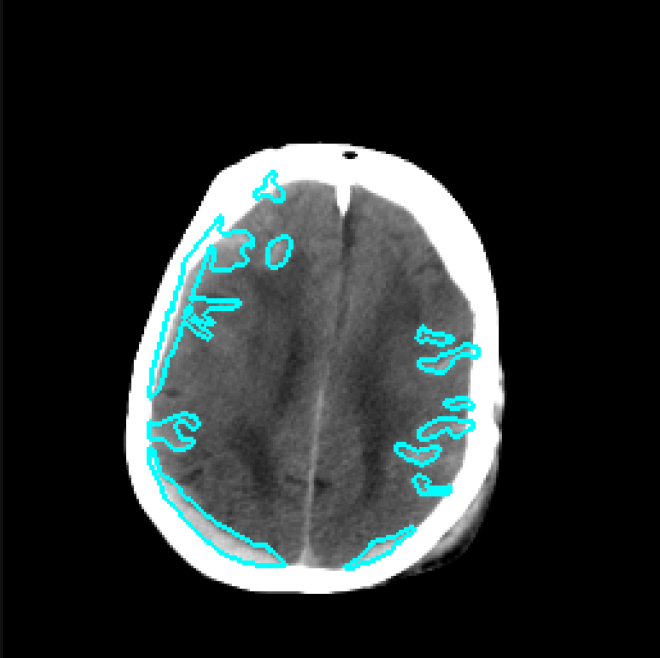

Axial (+3) Eval Composite



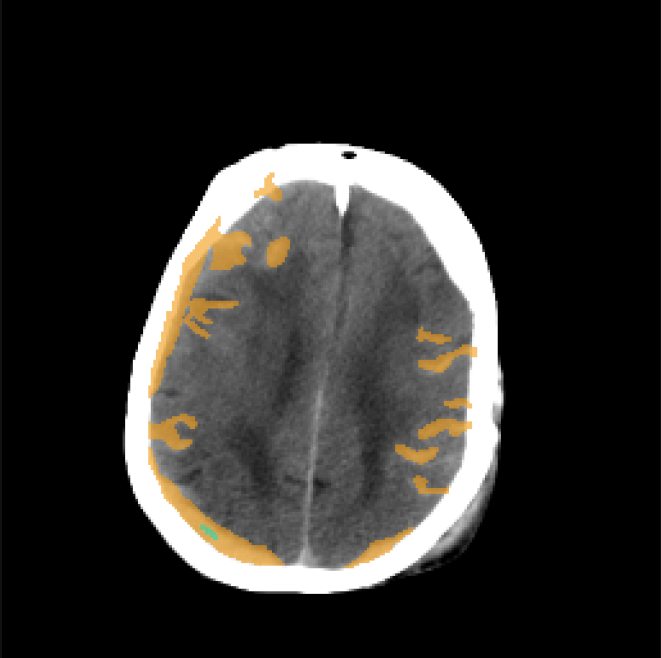

Patient: BHSD_0110
Dice: 0.0108 | IoU: 0.0054
Prec: 0.0441 | Rec: 0.0062 | Spec: 0.9990
TP:198 FP:4294 FN:31958 TN:4157854

GT Vol: 153.33 mL | Pred Vol: 21.42 mL
RVD: -86.0%
HD95: 75.77 mm | ASSD: 16.77 mm

Lesions GT/Pred: 20/9
Lesion Sens/Prec: 0.00/0.00

Optimal Thresh: 0.30 (Dice 0.0156)

Diagnosis:
Severe under-segmentation; missed significant hemorrhage volume.
Multi-focal case: Missed 20 of 20 distinct hemorrhage foci entirely, despite
countable pixel overlap on the detected ones. Boundary distance is large
(HD95=75.8mm), indicating localized regions of substantial disagreement
even where bulk overlap looks fine.

Legend:
True Positive
False Positive
False Negative
Ground Truth

Axial (Center) Image



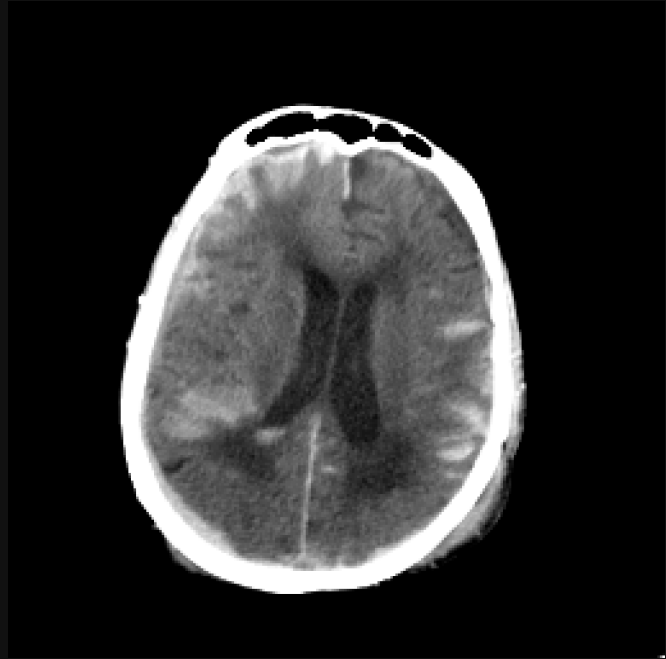

Axial (Center) Ground Truth



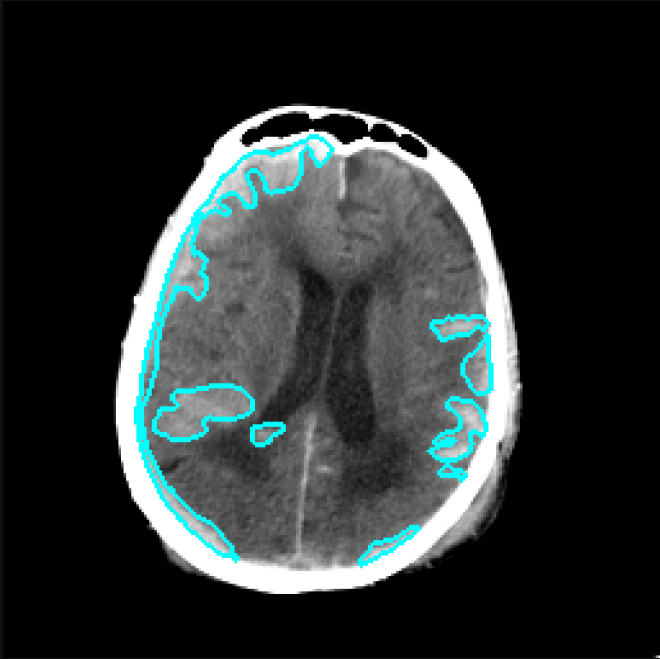

Axial (Center) Eval Composite



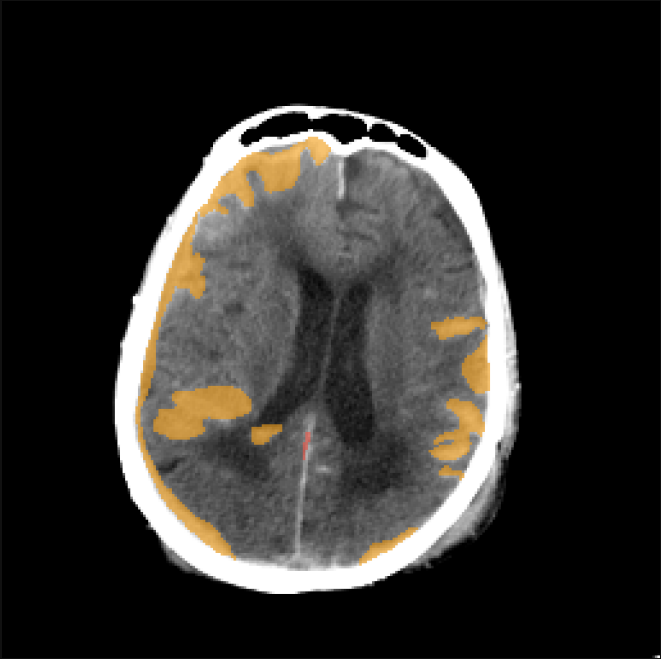

Axial (-3) Image



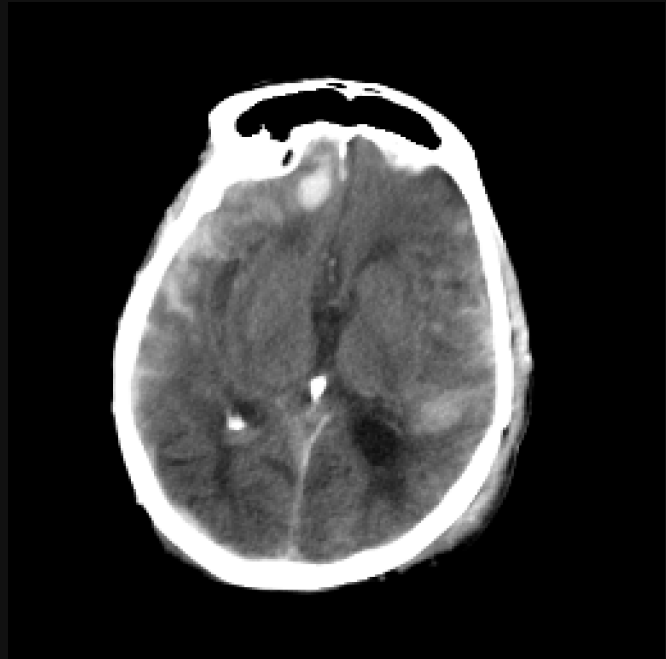

Axial (-3) Ground Truth



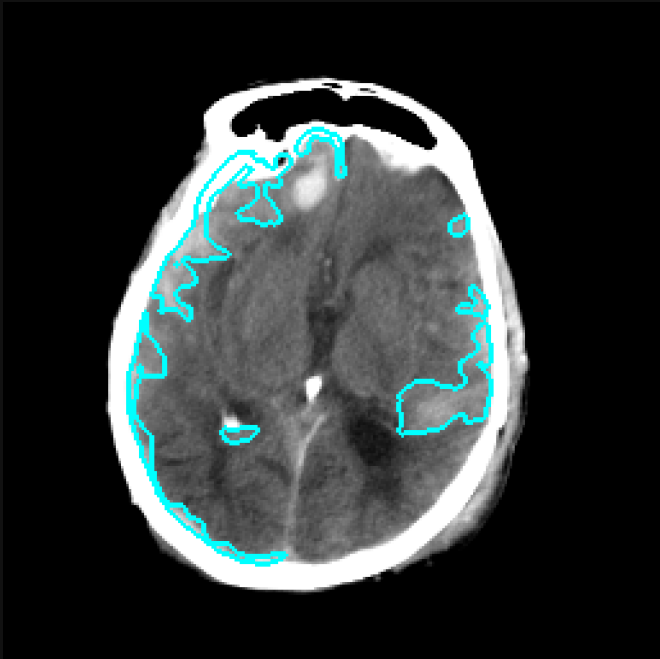

Axial (-3) Eval Composite

