Axial (+3) Image



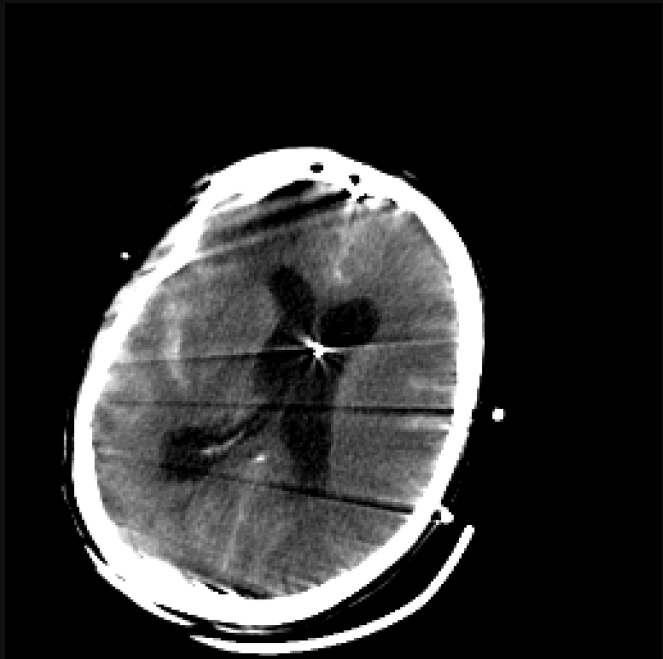

Axial (+3) Ground Truth



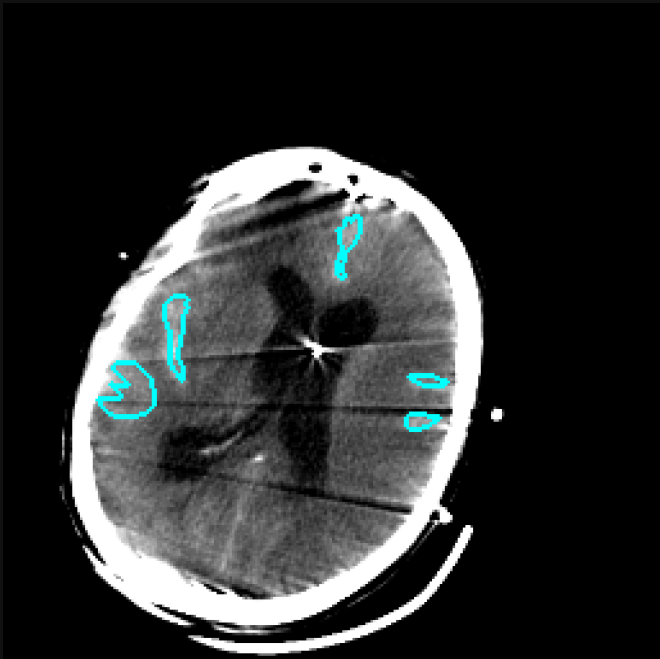

Axial (+3) Eval Composite



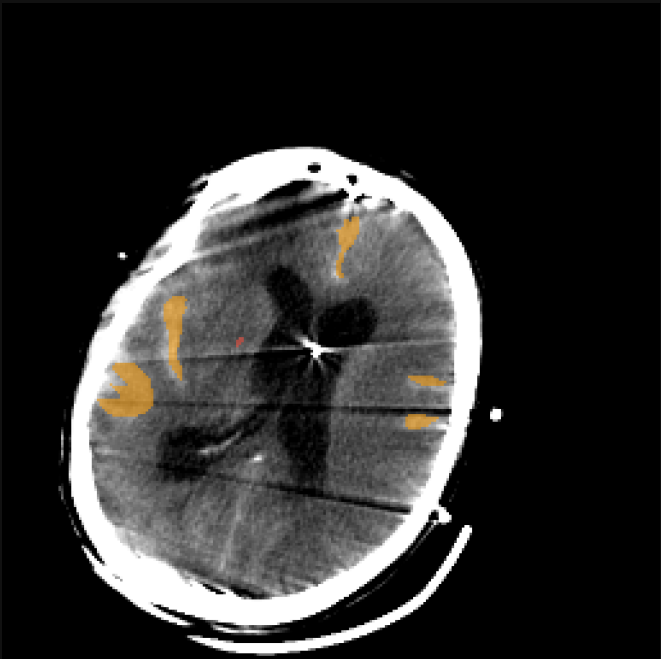

Patient: BHSD_0111
Dice: 0.0543 | IoU: 0.0279
Prec: 0.0966 | Rec: 0.0377 | Spec: 0.9993
TP:307 FP:2870 FN:7830 TN:4183297

GT Vol: 39.89 mL | Pred Vol: 15.58 mL
RVD: -61.0%
HD95: 60.15 mm | ASSD: 15.18 mm

Lesions GT/Pred: 20/8
Lesion Sens/Prec: 0.05/0.33

Optimal Thresh: 0.30 (Dice 0.0657)

Diagnosis:
Severe under-segmentation; missed significant hemorrhage volume.
True Positive: Missed 19 of 20 distinct hemorrhage foci entirely, despite
False Positive: Bulk overlap on the detected ones. Boundary distance is large
(HD95=60.2mm), indicating localized regions of substantial disagreement
False Negative: even where bulk overlap looks fine.
Ground Truth

Axial (Center) Image



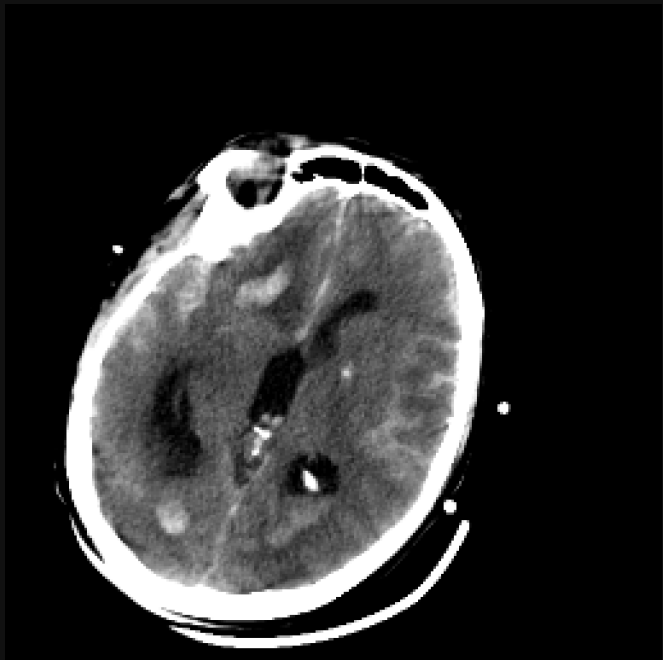

Axial (Center) Ground Truth



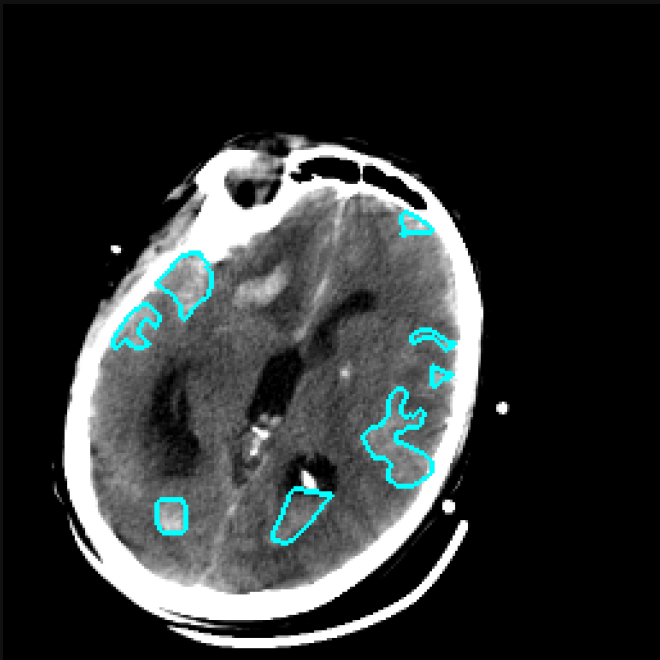

Axial (Center) Eval Composite



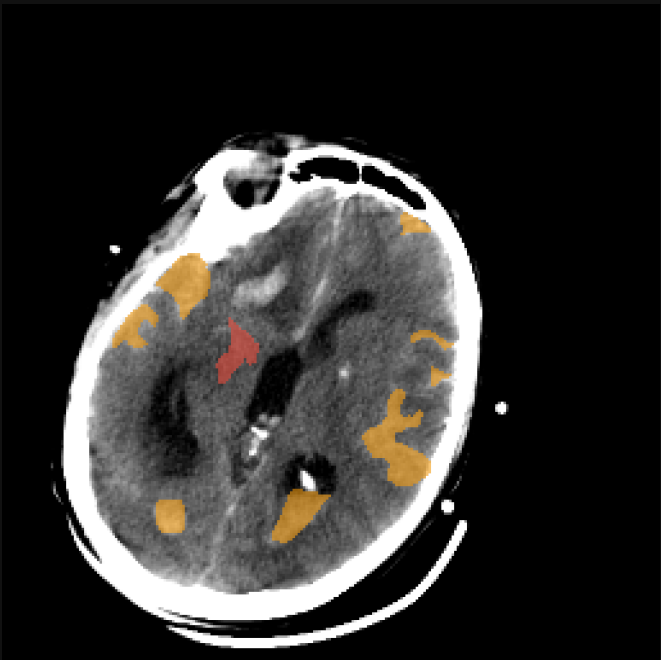

Axial (-3) Image



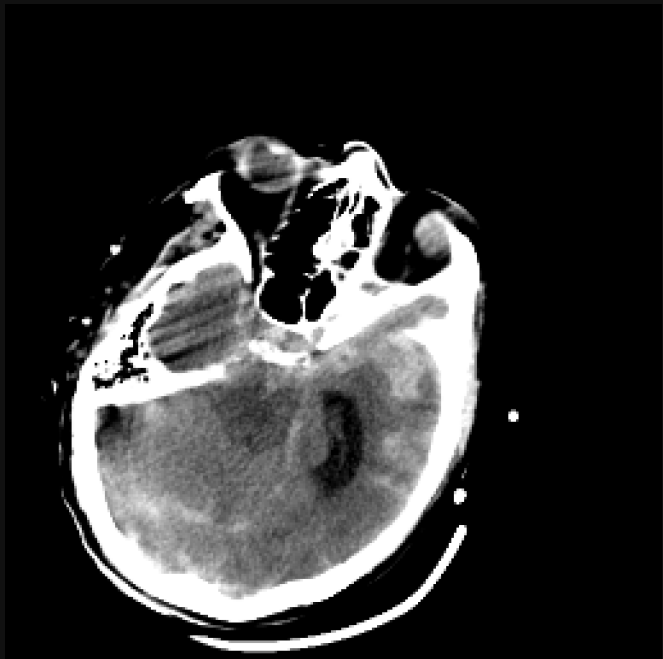

Axial (-3) Ground Truth



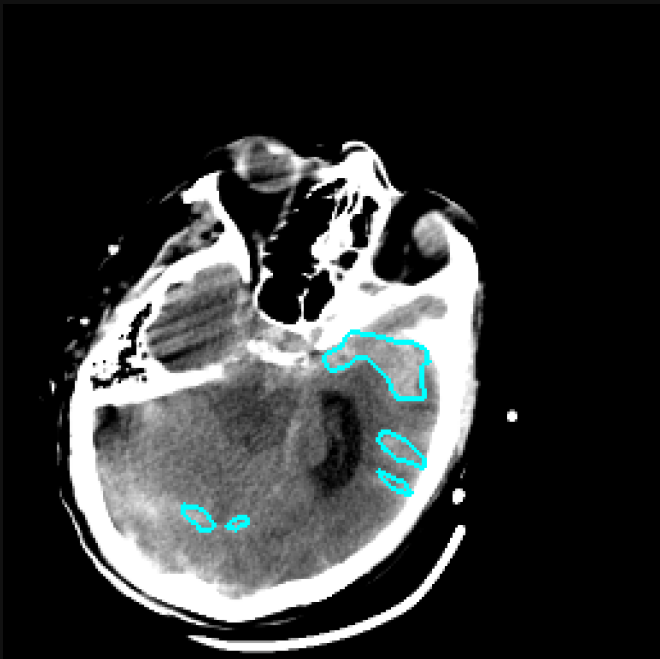

Axial (-3) Eval Composite

