Axial (+3) Image



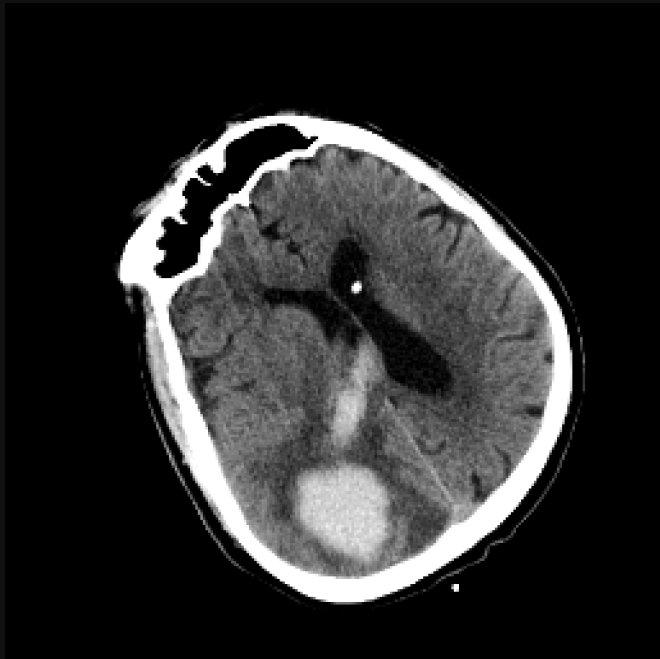

Axial (+3) Ground Truth



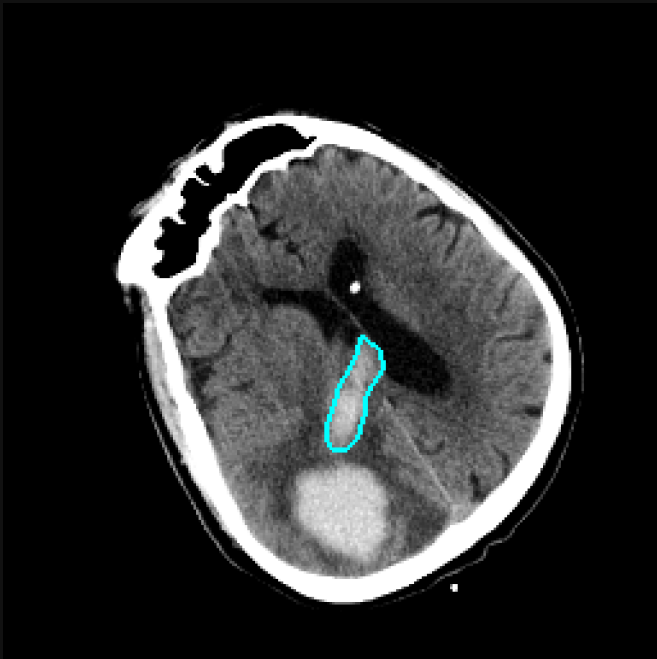

Axial (+3) Eval Composite



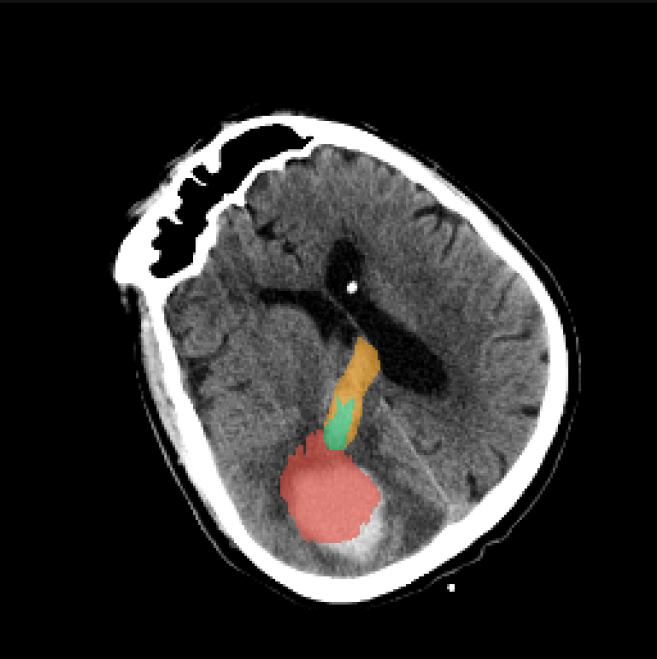

Patient: BHSD_0112
Dice: 0.2297 | IoU: 0.1298
Prec: 0.1444 | Rec: 0.5620 | Spec: 0.9971
TP:2070 FP:12267 FN:1613 TN:4178354

GT Vol: 17.56 mL | Pred Vol: 68.36 mL
RVD: +289.3%
HD95: 39.20 mm | ASSD: 16.57 mm

Lesions GT/Pred: 8/5
Lesion Sens/Prec: 0.12/0.20

Optimal Thresh: 0.70 (Dice 0.2349)

Diagnosis:
Severe over-segmentation; spurious false-positive clusters present.
True Positive
False Positive
False Negative
Ground Truth

Axial (Center) Image



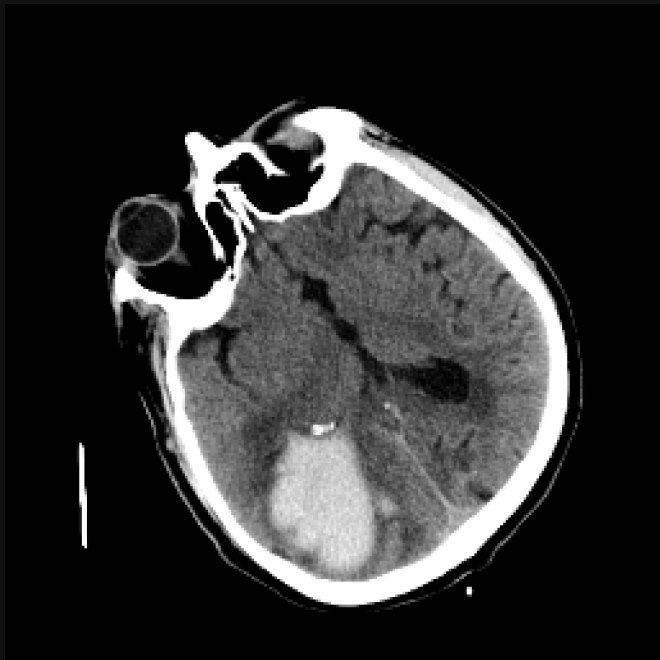

Axial (Center) Ground Truth



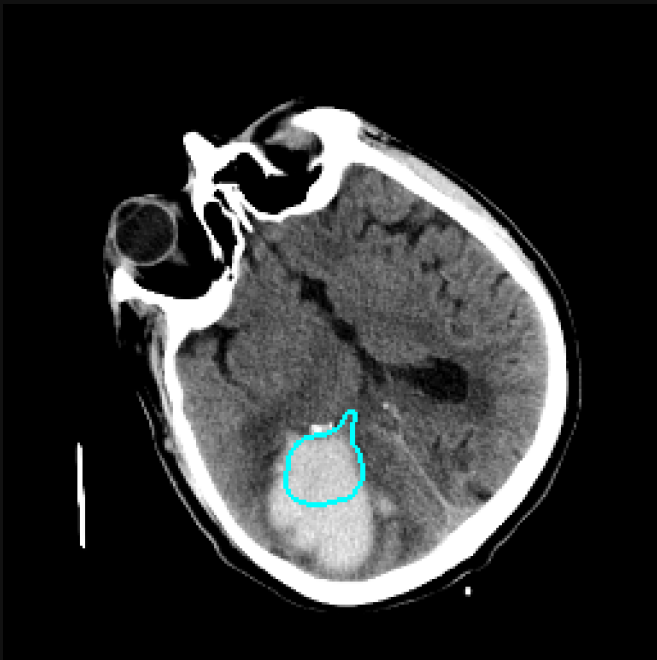

Axial (Center) Eval Composite



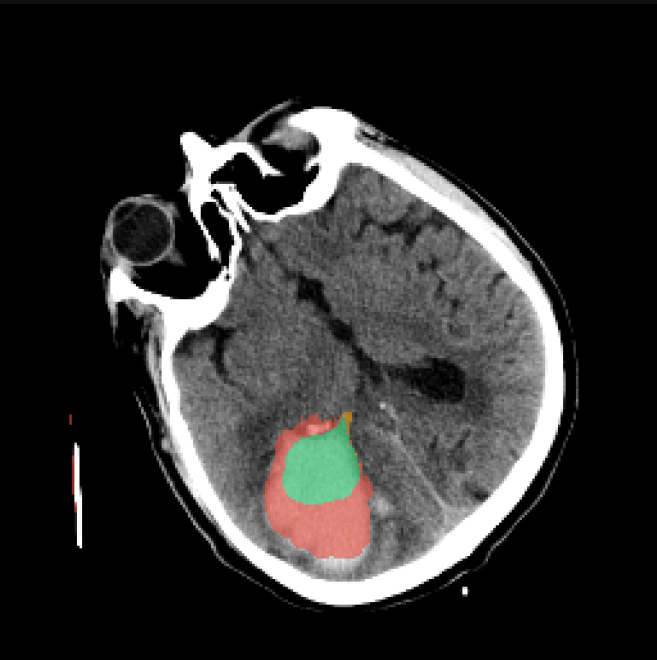

Axial (-3) Image



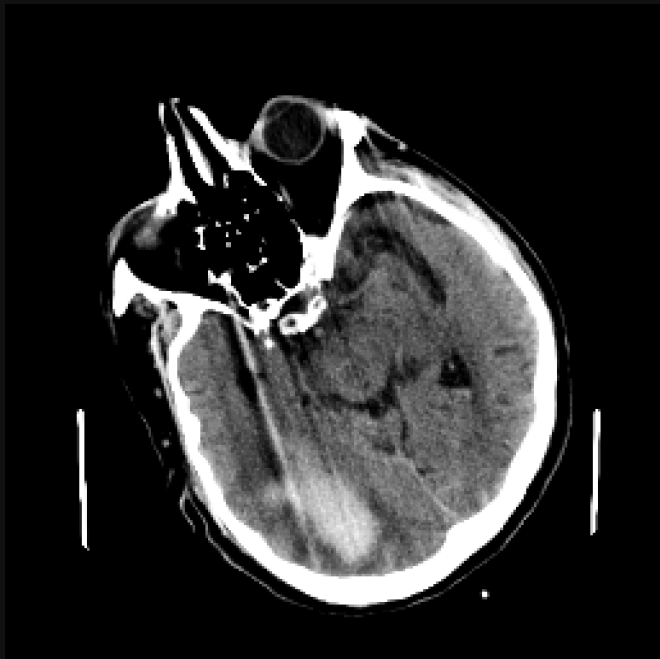

Axial (-3) Ground Truth



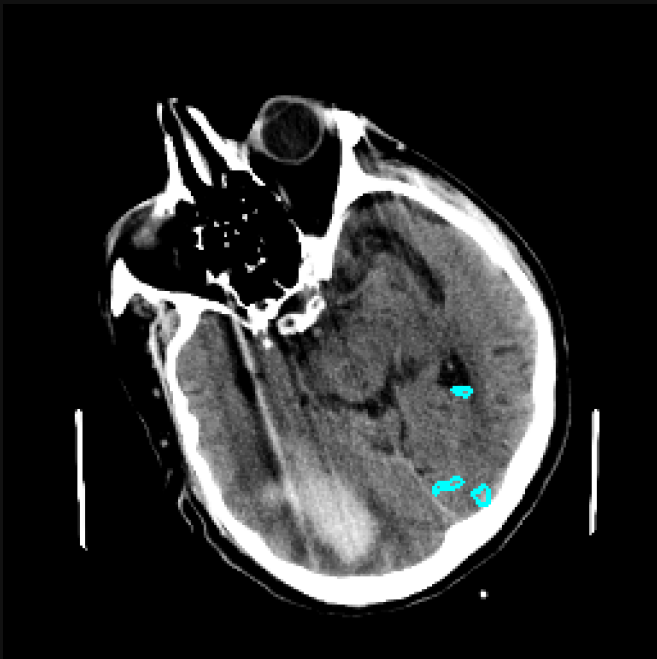

Axial (-3) Eval Composite

