Axial (+3) Image



Axial (+3) Ground Truth



Axial (+3) Eval Composite



Patient: BHSD_0113
Dice: 0.0000 | IoU: 0.0000
Prec: 0.0000 | Rec: 0.0000 | Spec: 0.9995
TP:0 FP:1922 FN:135 TN:4192247

GT Vol: 0.64 mL | Pred Vol: 9.16 mL
RVD: +1323.7%
HD95: 138.16 mm | ASSD: 106.47 mm

Lesions GT/Pred: 4/9
Lesion Sens/Prec: 0.00/0.00

Optimal Thresh: 0.30 (Dice 0.0000)

Diagnosis:
No true lesion, a small lesion (GT volume 0.64 mL) — low Dice here is partly a size-effect artifact, not purely a model failure. Multi-focal case: missed 4 of 4 distinct hemorrhage foci entirely, despite decent voxel-level overlap on the detected ones. Boundary distance is large (HD95=138.16mm) indicating localized regions of substantial disagreement even where bulk overlap looks fine.

Axial (Center) Image



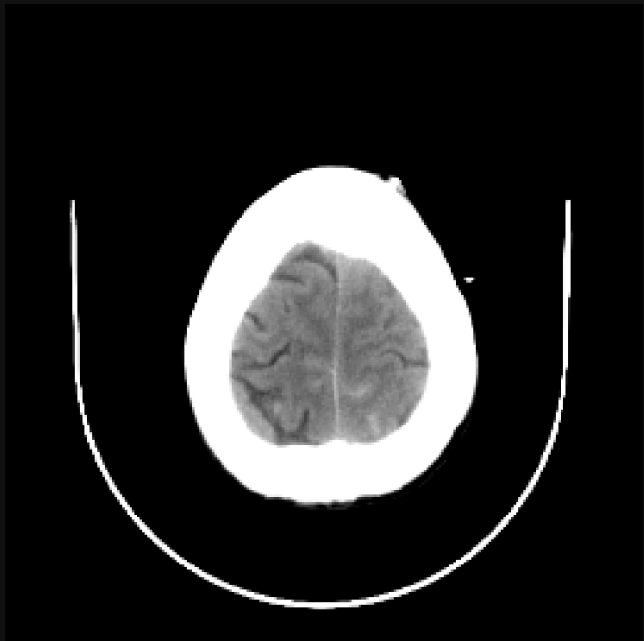

Axial (Center) Ground Truth



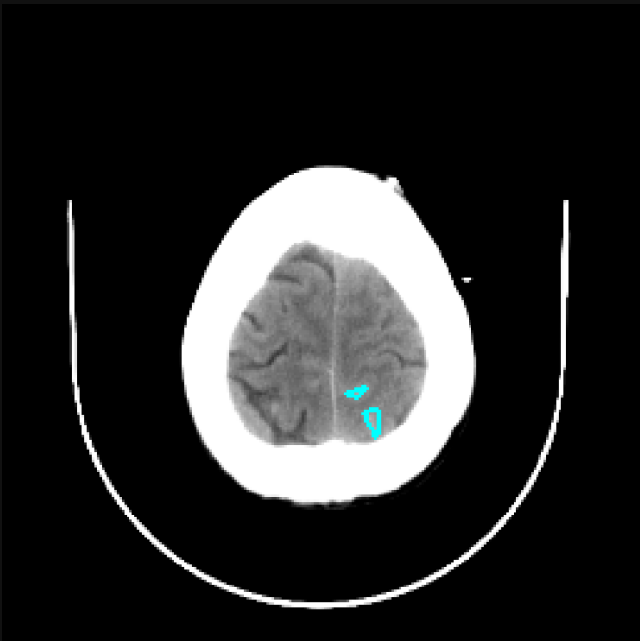

Axial (Center) Eval Composite



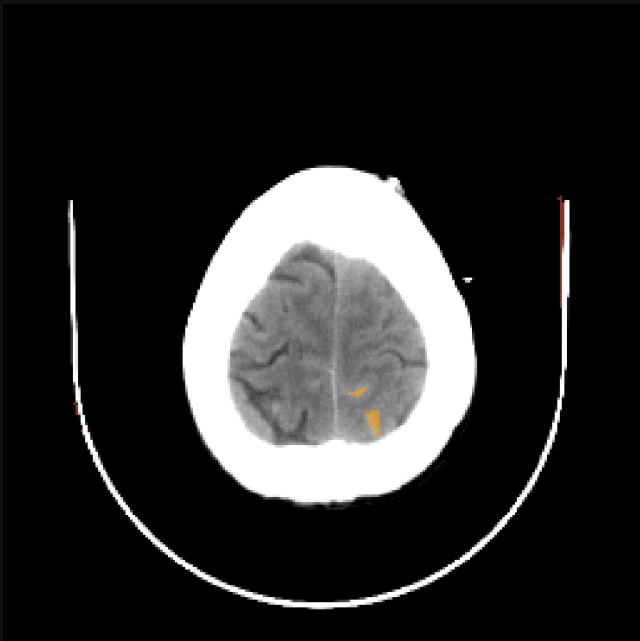

Axial (-3) Image



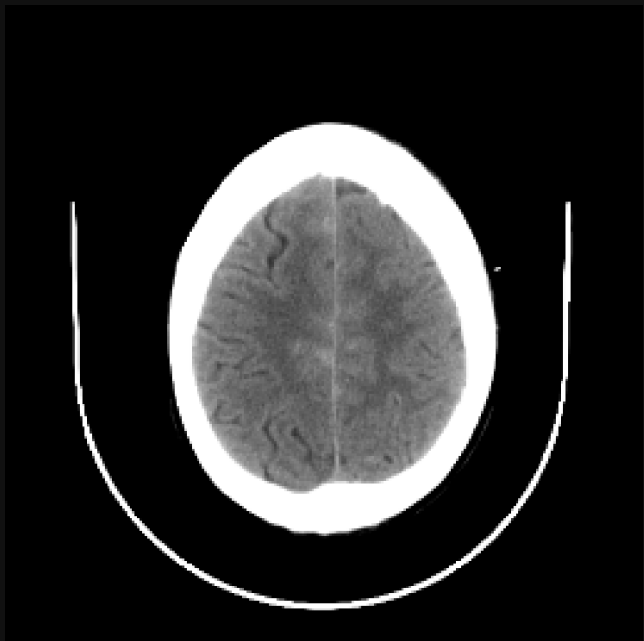

Axial (-3) Ground Truth



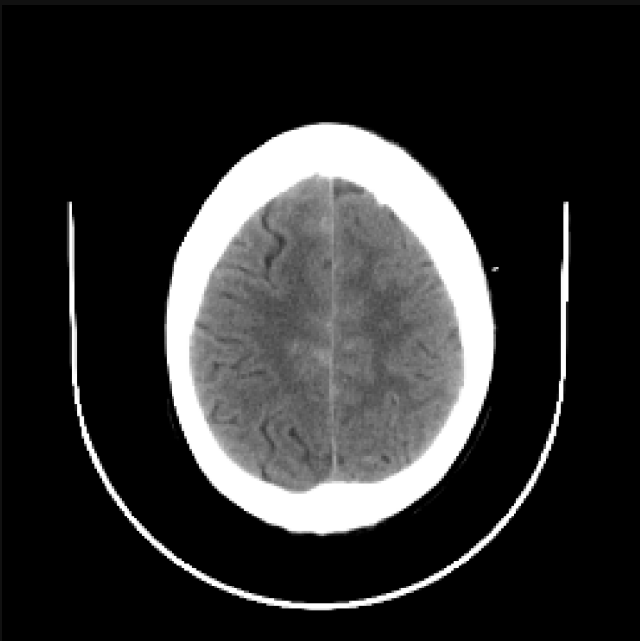

Axial (-3) Eval Composite

