Axial (+3) Image



Axial (+3) Ground Truth



Axial (+3) Eval Composite



Patient: BHSD_0114
Dice: 0.0000 | IoU: 0.0000
Prec: 0.0000 | Rec: 0.0000 | Spec: 1.0000
TP:0 FP:91 FN:159 TN:4194054

GT Vol: 0.78 mL | Pred Vol: 0.45 mL
RVD: -42.8%
HD95: 68.25 mm | ASSD: 41.84 mm

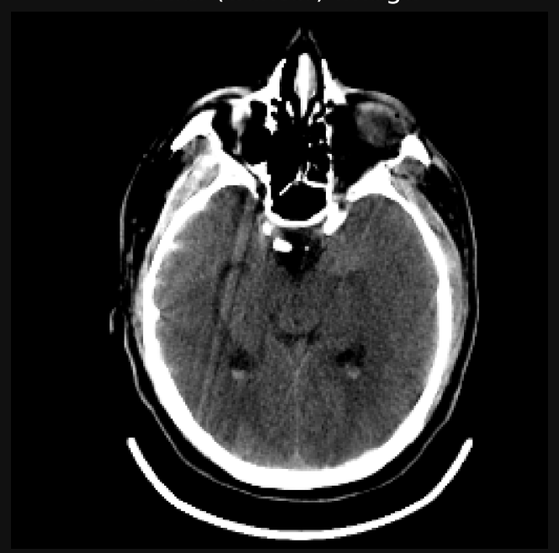
Lesions GT/Pred: 2/4
Lesion Sens/Prec: 0.00/0.00

Optimal Thresh: 0.30 (Dice 0.0000)

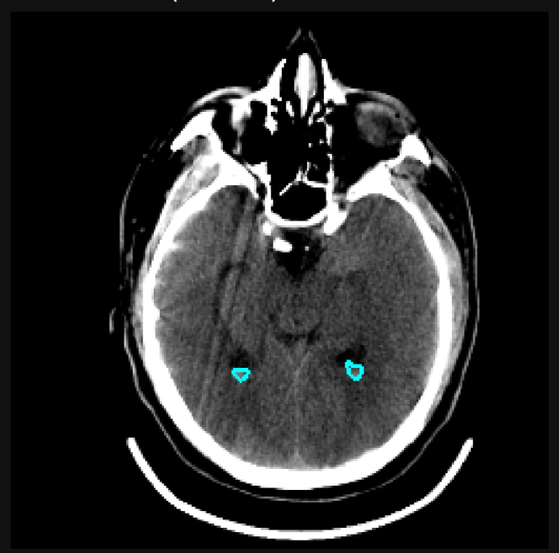
Diagnosis:
Model struggled on a small lesion (GT volume 0.78 mL) — low Dice here is partly a size-effect artifact, not purely a model failure. Multi-focal case: missed 2 of 2 distinct hemorrhage foci entirely, despite decent voxel-level overlap on the detected ones. Boundary distance is large (HD95=68.3mm), indicating localized regions of substantial disagreement even where bulk overlap looks fine.

True Positive
False Positive
False Negative
Ground Truth

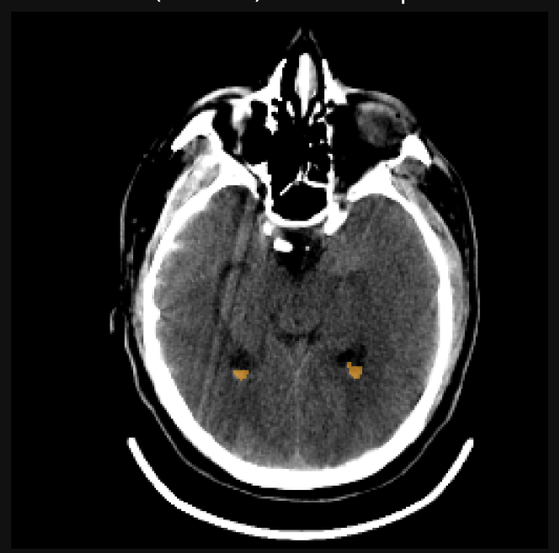
Axial (Center) Image



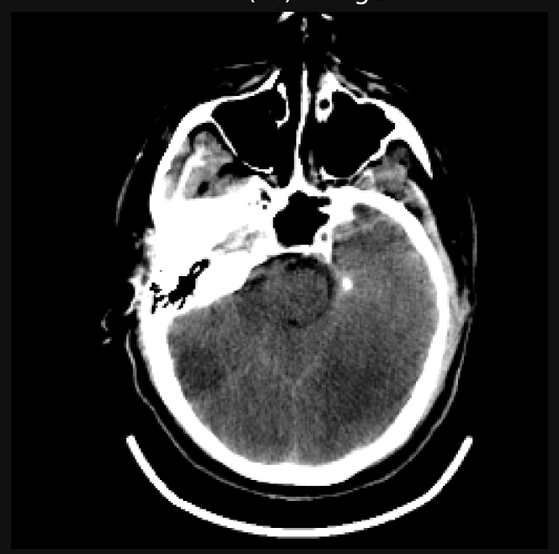
Axial (Center) Ground Truth



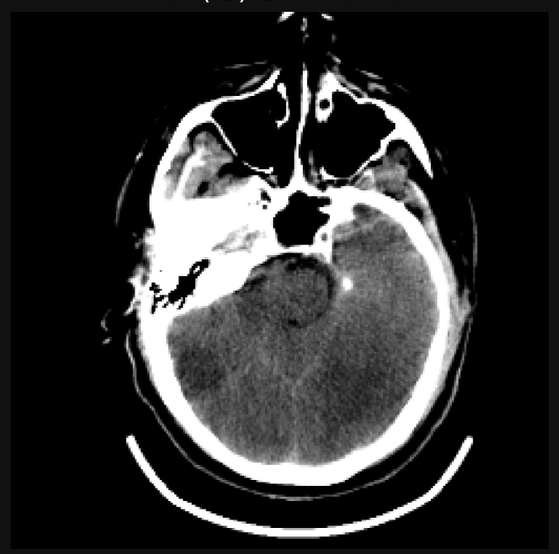
Axial (Center) Eval Composite



Axial (-3) Image



Axial (-3) Ground Truth



Axial (-3) Eval Composite

