

Axial (+3) Image



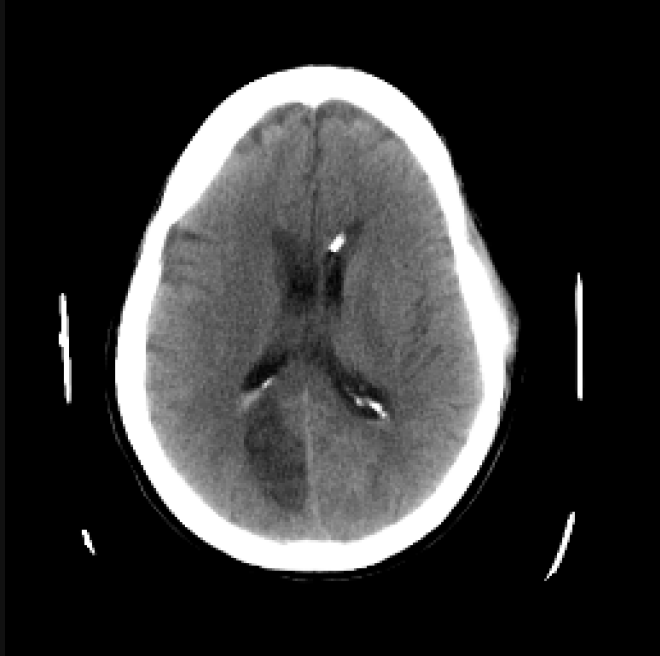

Axial (+3) Ground Truth



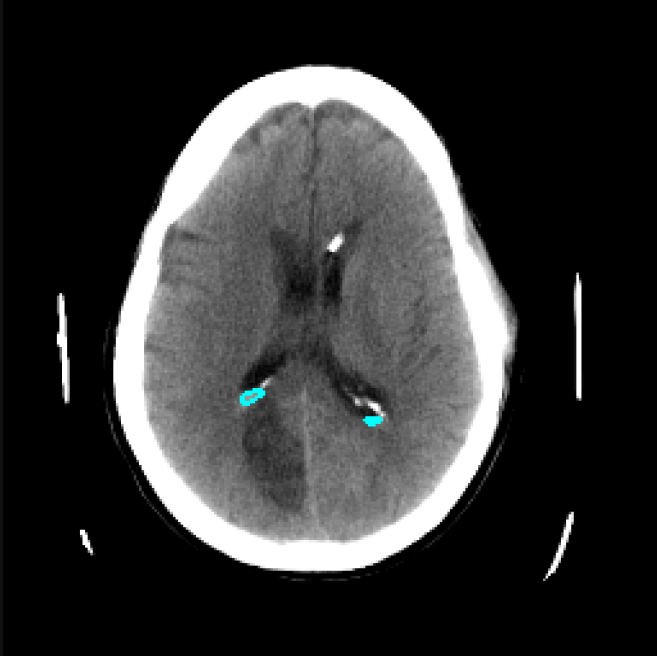

Axial (+3) Eval Composite



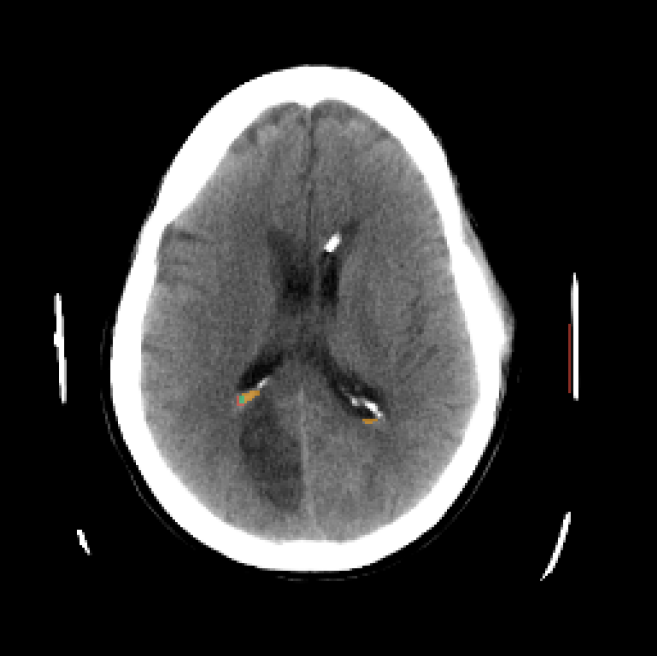

Patient: BHSD\_0115  
Dice: 0.0127 | IoU: 0.0064  
Prec: 0.0074 | Rec: 0.0470 | Spec: 0.9985  
TP:47 FP:6326 FN:954 TN:4186977

GT Vol: 4.77 mL | Pred Vol: 30.39 mL  
RVD: +536.7%  
HD95: 95.38 mm | ASSD: 67.33 mm

Lesions GT/Pred: 7/9  
Lesion Sens/Prec: 0.14/0.11

Optimal Thresh: 0.70 (Dice 0.0138)

Diagnosis:  
Severe over-segmentation; spurious false-positive clusters present.  
Multi-focal case: missed 6 of 7 distinct hemorrhage foci entirely, despite dense false-positive overlap on the detected ones. Boundary distance is large (HD95=95.4mm), indicating localized regions of substantial disagreement even where bulk overlap looks fine.

Legend:  
True Positive  
False Positive  
False Negative  
Ground Truth

Axial (Center) Image



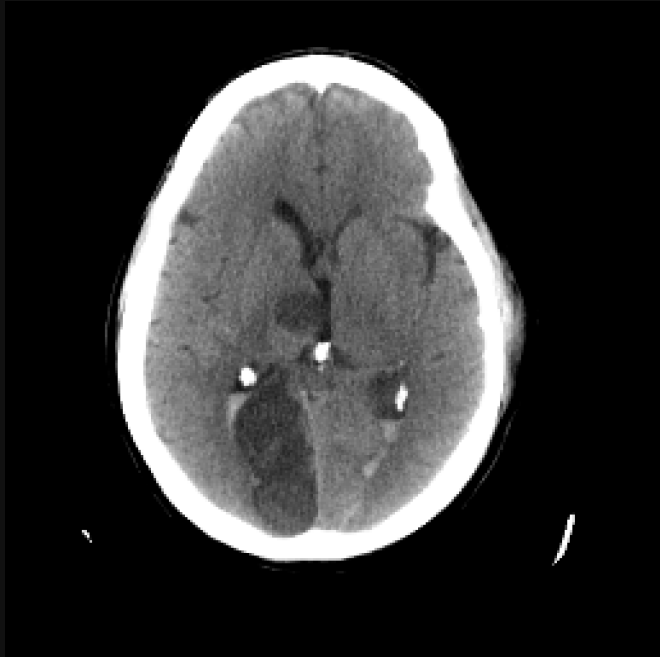

Axial (Center) Ground Truth



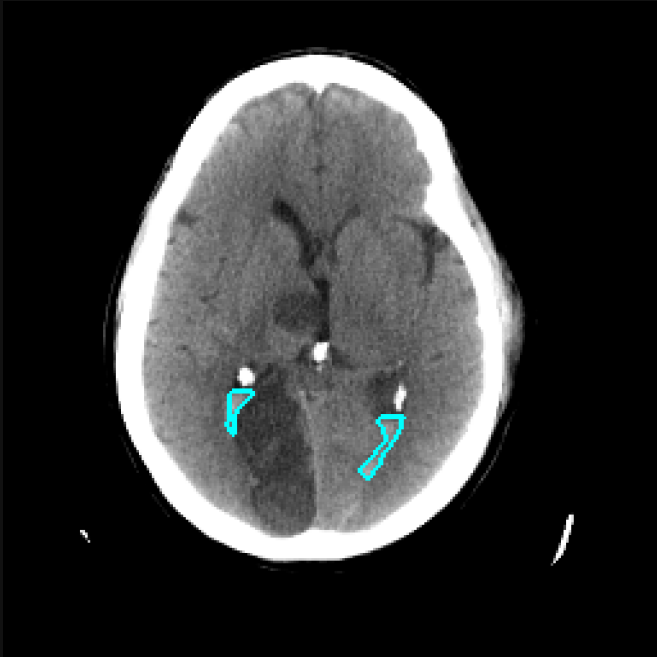

Axial (Center) Eval Composite



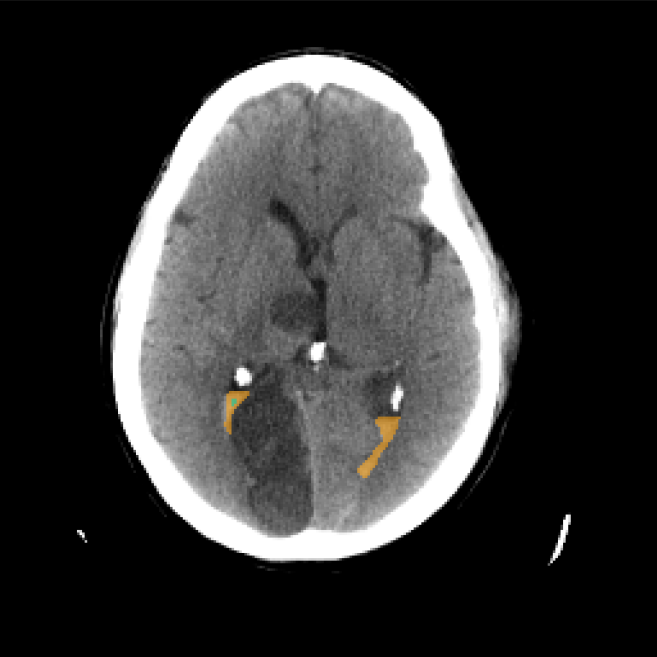

Axial (-3) Image



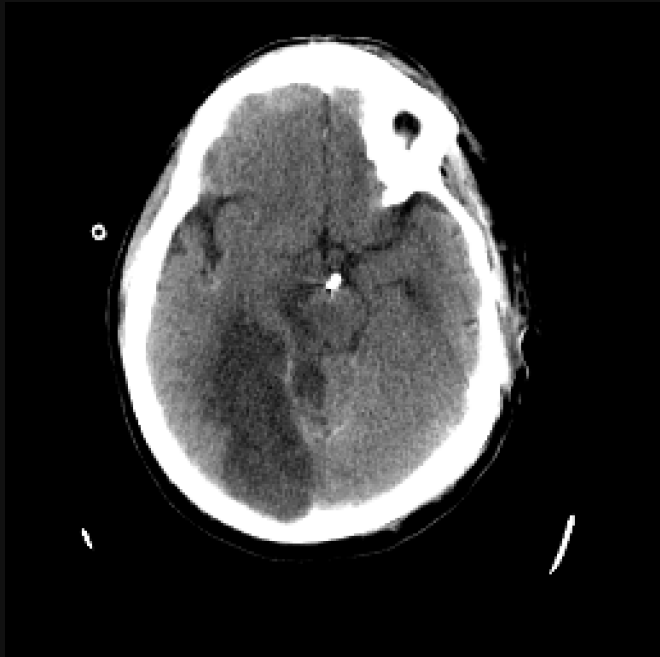

Axial (-3) Ground Truth



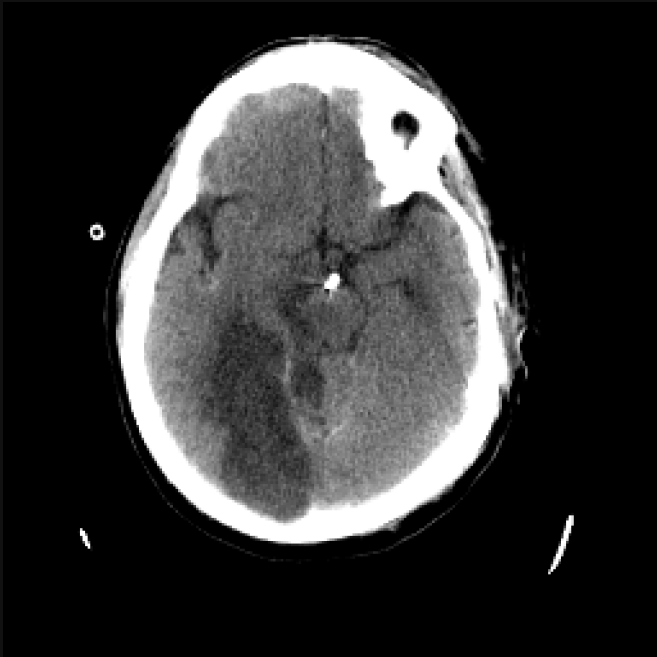

Axial (-3) Eval Composite

