Axial (+3) Image



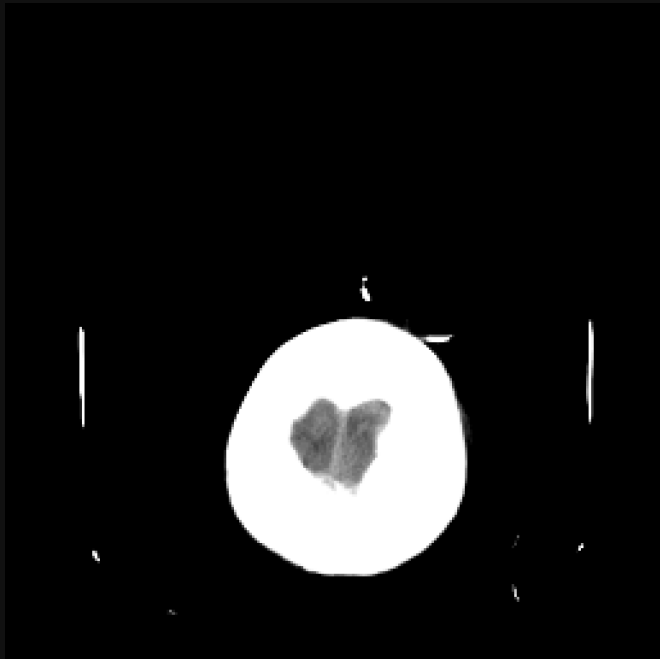

Axial (+3) Ground Truth



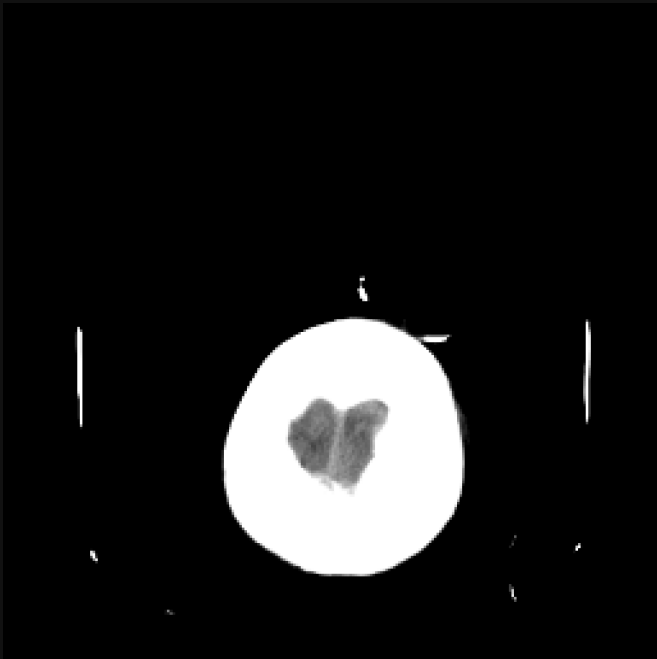

Axial (+3) Eval Composite



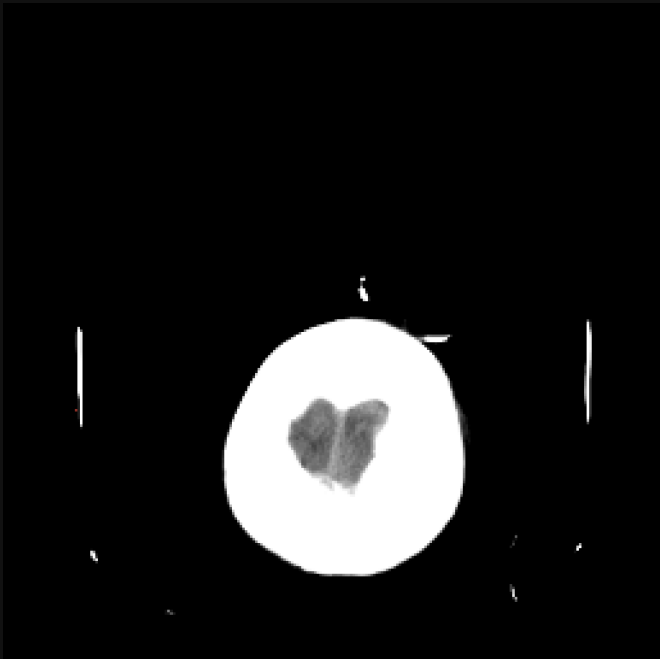

Patient: BHSD\_0116  
Dice: 0.2319 | IoU: 0.1312  
Prec: 0.3510 | Rec: 0.1732 | Spec: 0.9996  
TP:875 FP:1618 FN:4177 TN:4187634

GT Vol: 24.09 mL | Pred Vol: 11.89 mL  
RVD: -50.7%  
HD95: 129.19 mm | ASSD: 72.44 mm

Lesions GT/Pred: 3/12  
Lesion Sens/Prec: 0.33/0.08

Optimal Thresh: 0.70 (Dice 0.2399)

Diagnosis:  
Severe under-segmentation; missed significant hemorrhage volume.  
Multi-focal case: missed 2 of 3 distinct hemorrhage foci entirely, despite  
distant false positive overlap on the detected ones. Boundary distance is  
large (HD95=129.2mm), indicating localized regions of substantial  
disagreement even where bulk overlap looks fine.

Legend:  
True Positive  
False Positive  
False Negative  
Ground Truth

Axial (Center) Image



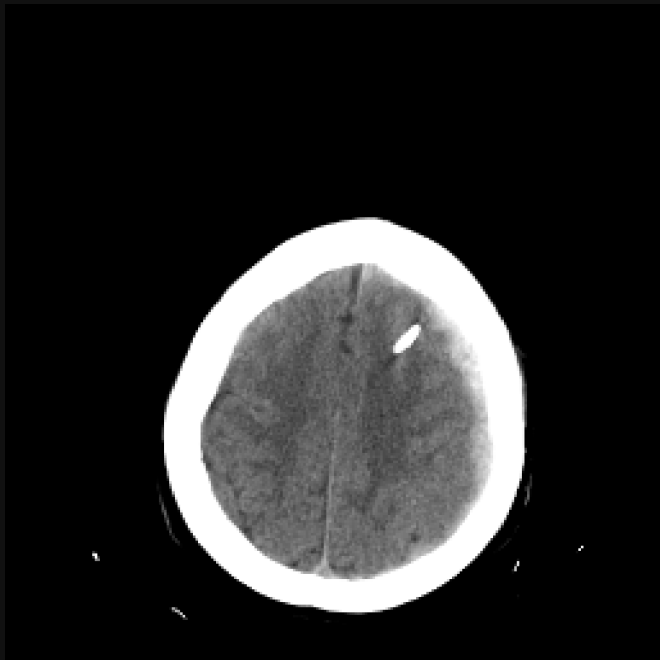

Axial (Center) Ground Truth



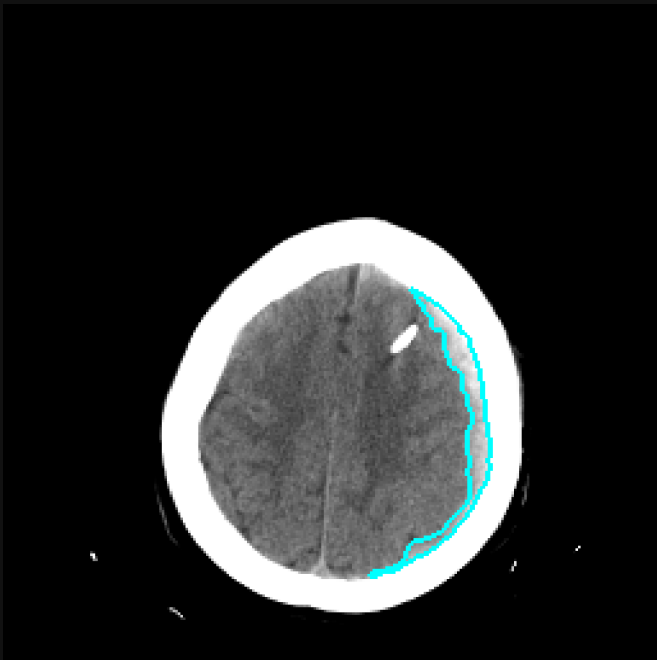

Axial (Center) Eval Composite



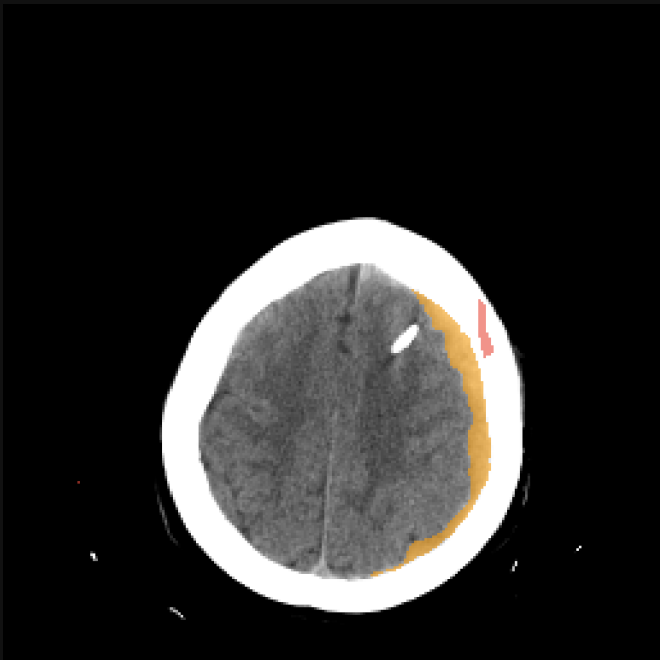

Axial (-3) Image



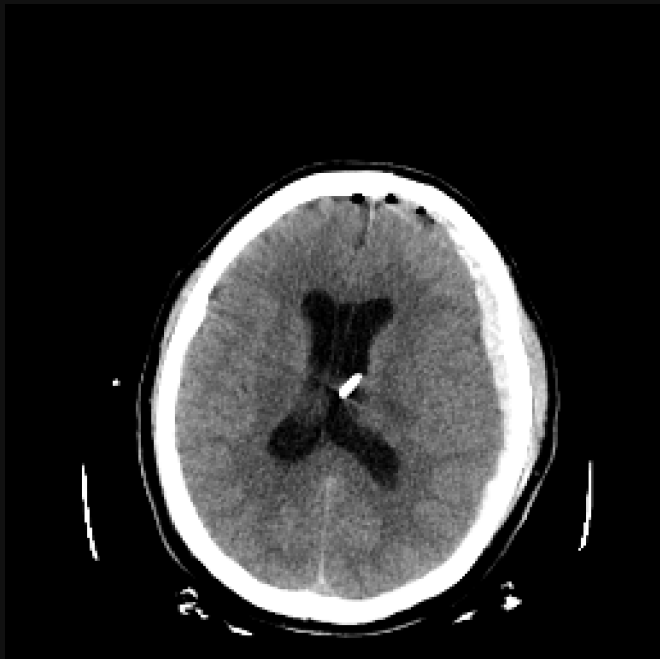

Axial (-3) Ground Truth



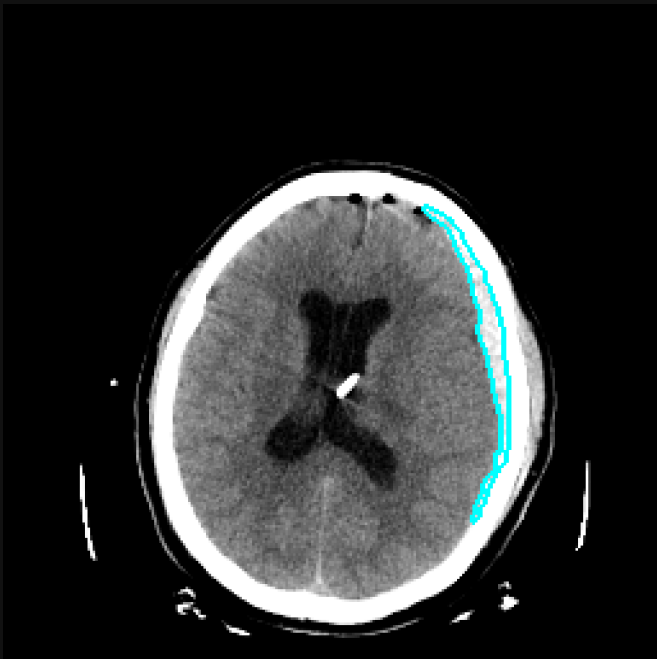

Axial (-3) Eval Composite

