Axial (+3) Image



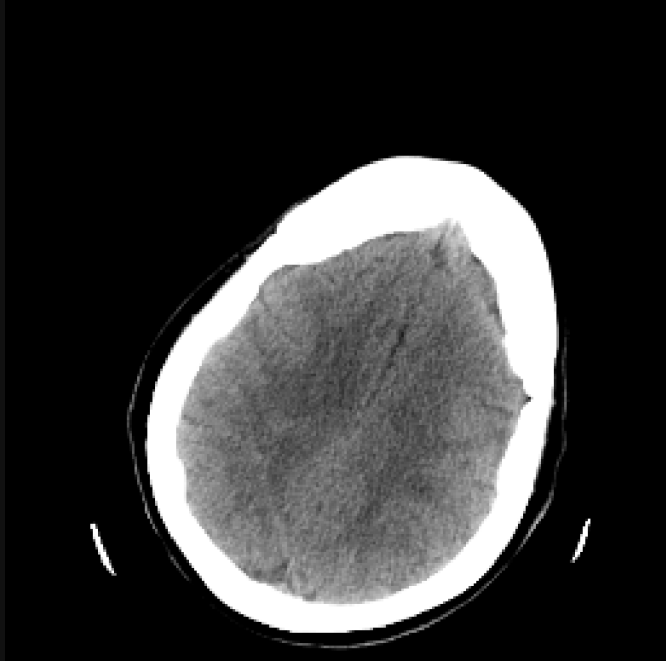

Axial (+3) Ground Truth



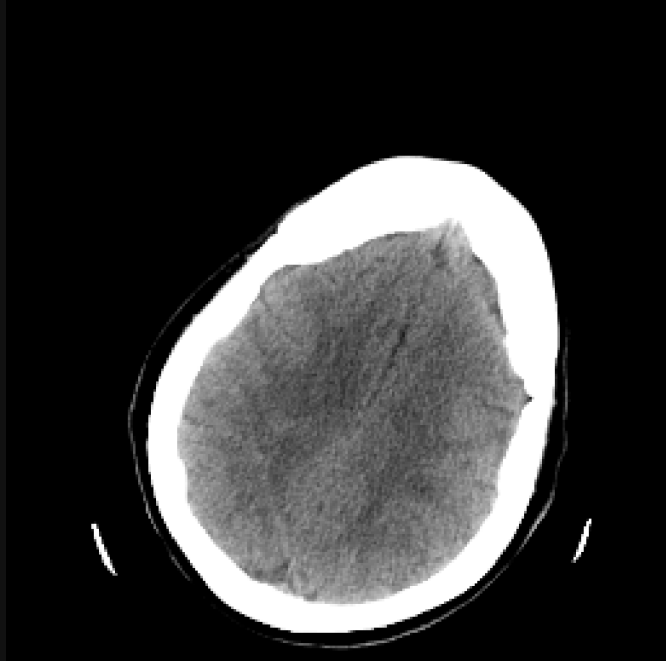

Axial (+3) Eval Composite



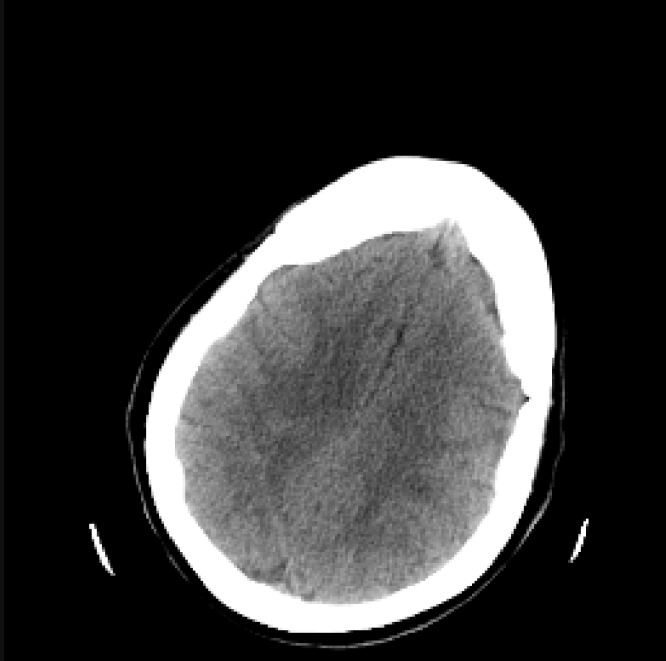

Patient: BHSD_0118
Dice: 0.4023 | IoU: 0.2518
Prec: 0.4291 | Rec: 0.3787 | Spec: 0.9996
TP:1125 FP:1497 FN:1846 TN:4189836

GT Vol: 14.17 mL | Pred Vol: 12.50 mL
RVD: -11.7%
HD95: 113.79 mm | ASSD: 58.92 mm

Lesions GT/Pred: 1/7
Lesion Sens/Prec: 1.00/0.14

Optimal Thresh: 0.70 (Dice 0.4272)

Diagnosis:
Severe under-segmentation; missed significant hemorrhage volume.
Boundary distance is large (HD95=113.8mm), indicating localized regions of poor boundary agreement even where bulk overlap looks fine.

True Positive
False Positive
False Negative
Ground Truth

Axial (Center) Image



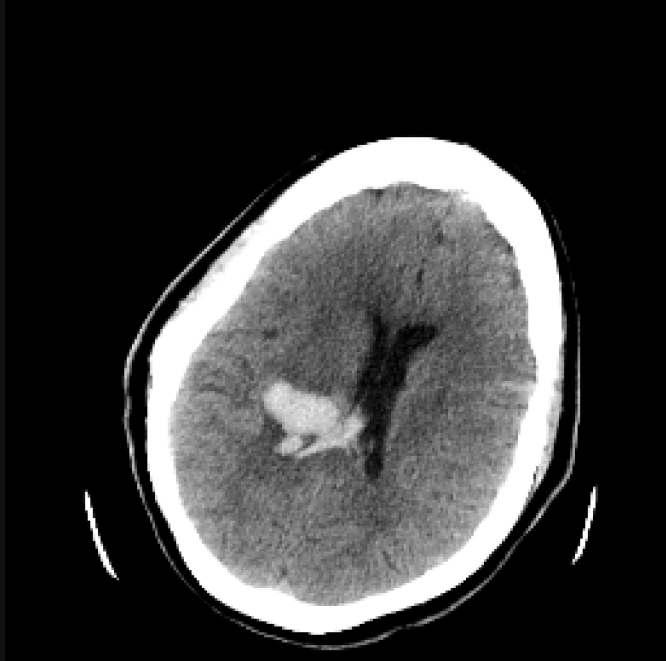

Axial (Center) Ground Truth



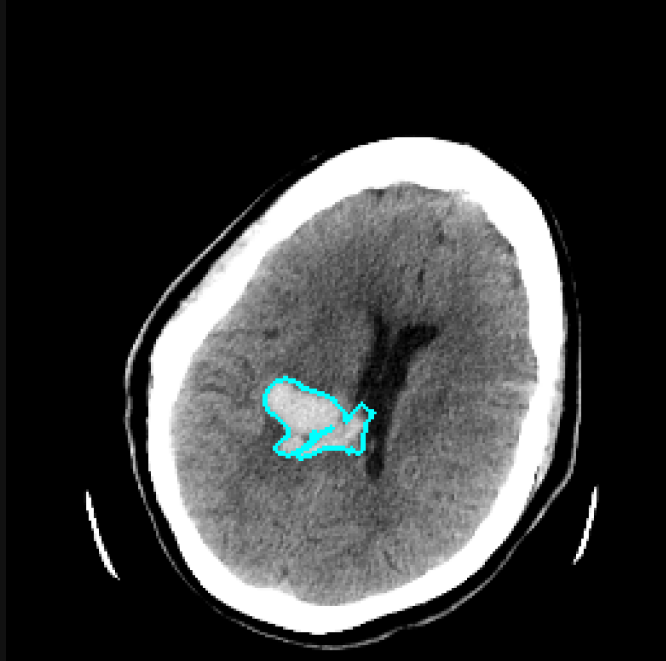

Axial (Center) Eval Composite



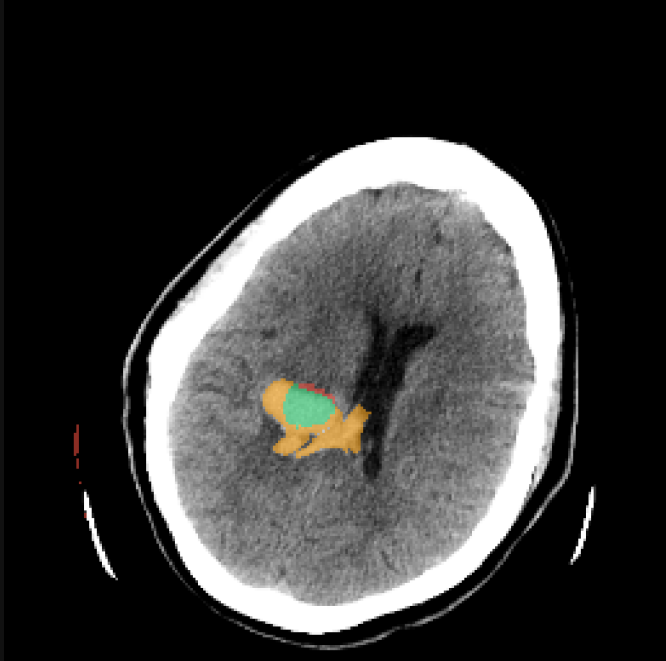

Axial (-3) Image



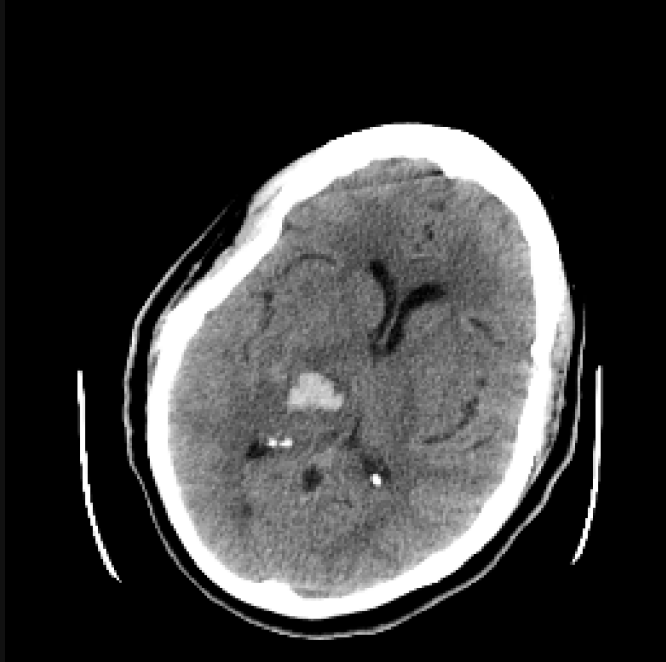

Axial (-3) Ground Truth



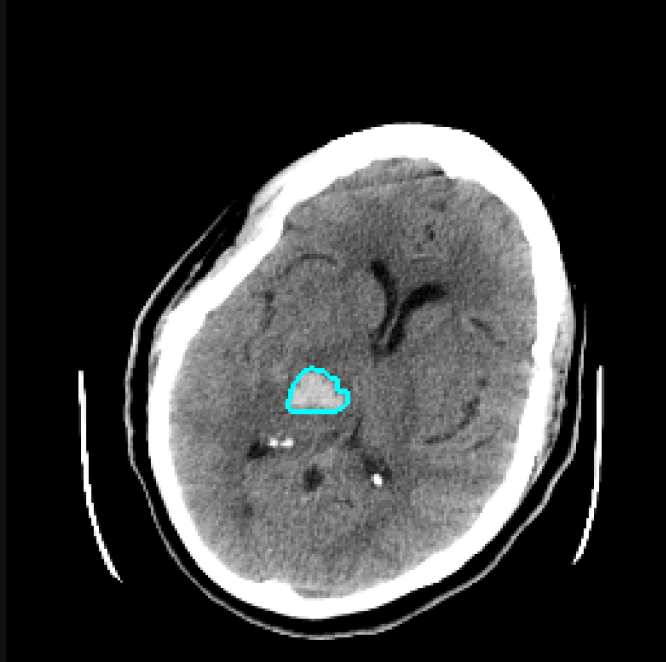

Axial (-3) Eval Composite

