Axial (+3) Image



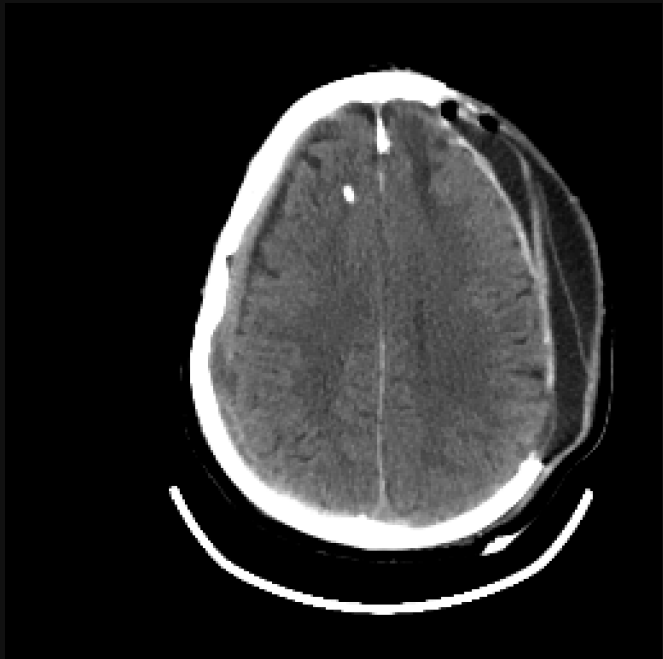

Axial (+3) Ground Truth



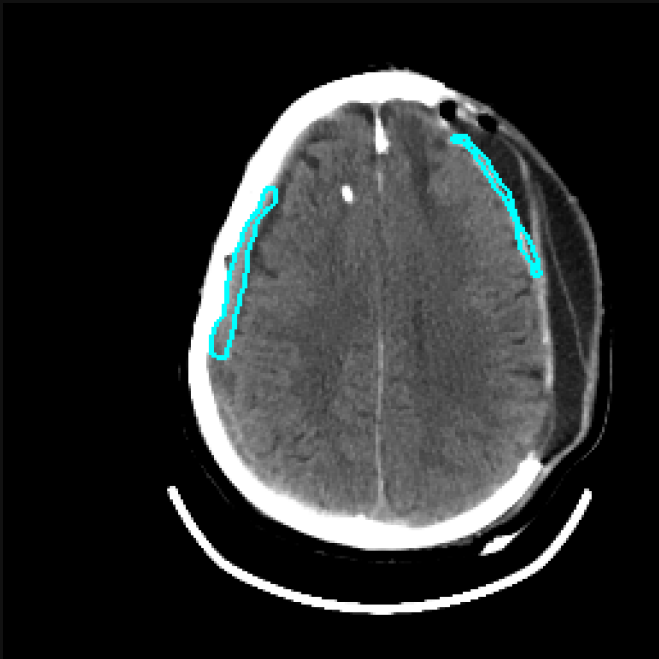

Axial (+3) Eval Composite



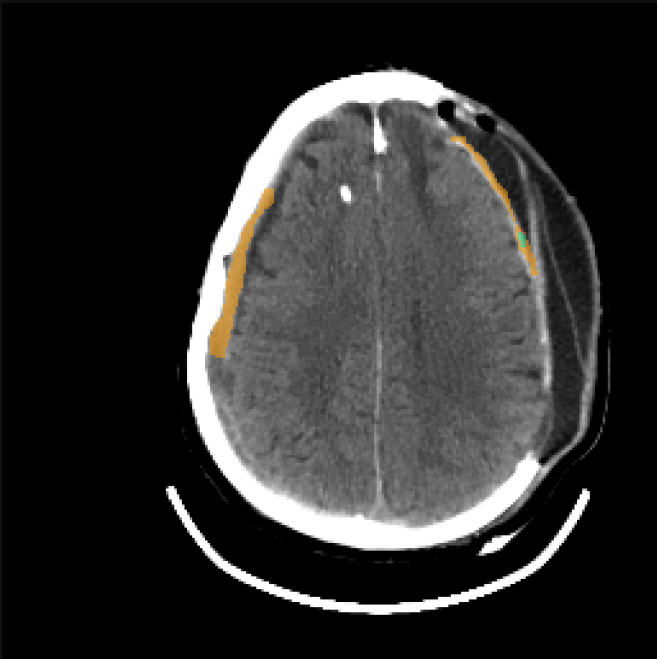

Patient: BHSD_0119
Dice: 0.0513 | IoU: 0.0263
Prec: 0.0806 | Rec: 0.0376 | Spec: 0.9989
TP:403 FP:4598 FN:10303 TN:4179000

GT Vol: 52.49 mL | Pred Vol: 24.52 mL
RVD: -53.3%
HD95: 101.92 mm | ASSD: 50.69 mm

Lesions GT/Pred: 11/5
Lesion Sens/Prec: 0.00/0.00

Optimal Thresh: 0.30 (Dice 0.0545)

Diagnosis:
Severe under-segmentation; missed significant hemorrhage volume.
Multi-focal case: Missed 11 of 11 distinct hemorrhage foci entirely, despite
distant pixel-level overlap on the detected ones. Boundary distance is large
(HD95=101.9mm), indicating localized regions of substantial disagreement
even where bulk overlap looks fine.

Legend:
True Positive
False Positive
False Negative
Ground Truth

Axial (Center) Image



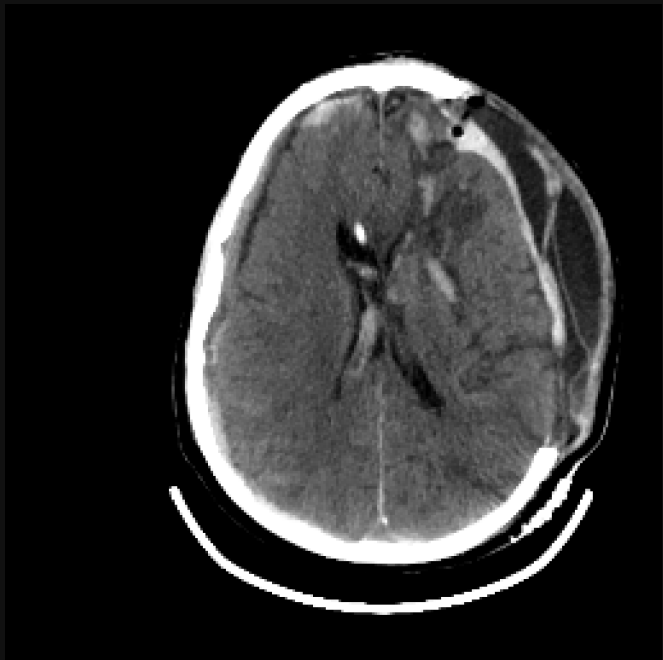

Axial (Center) Ground Truth



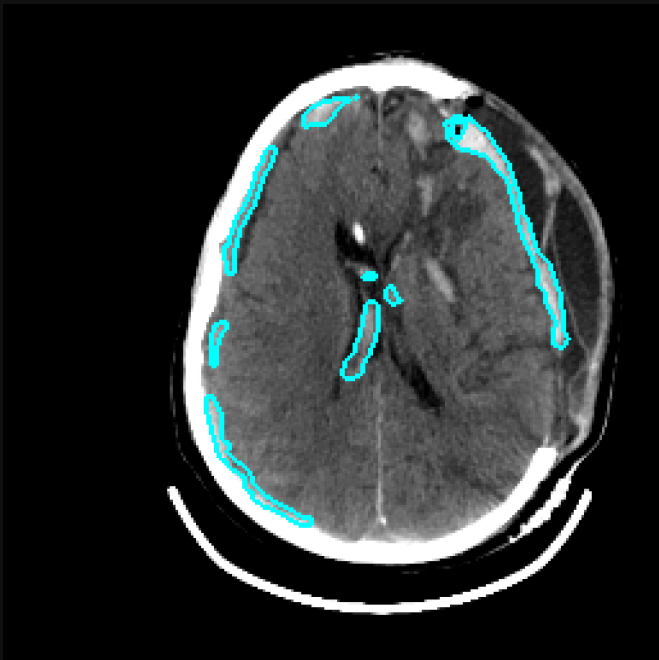

Axial (Center) Eval Composite



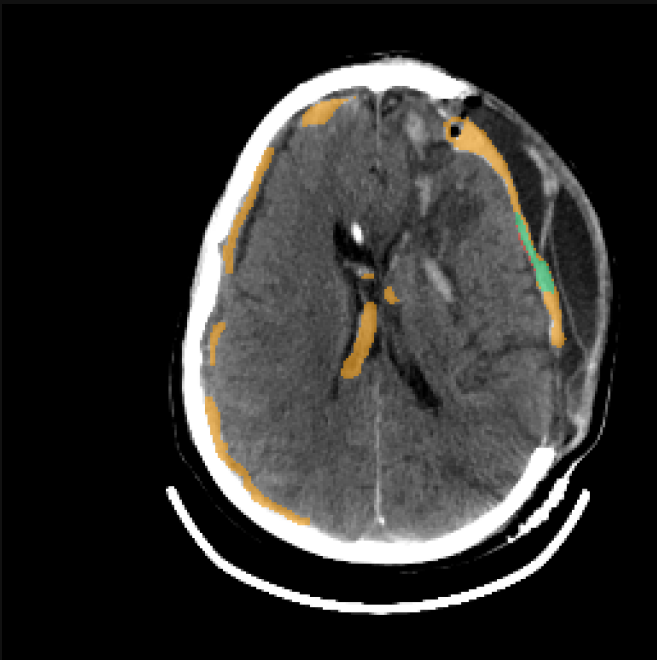

Axial (-3) Image



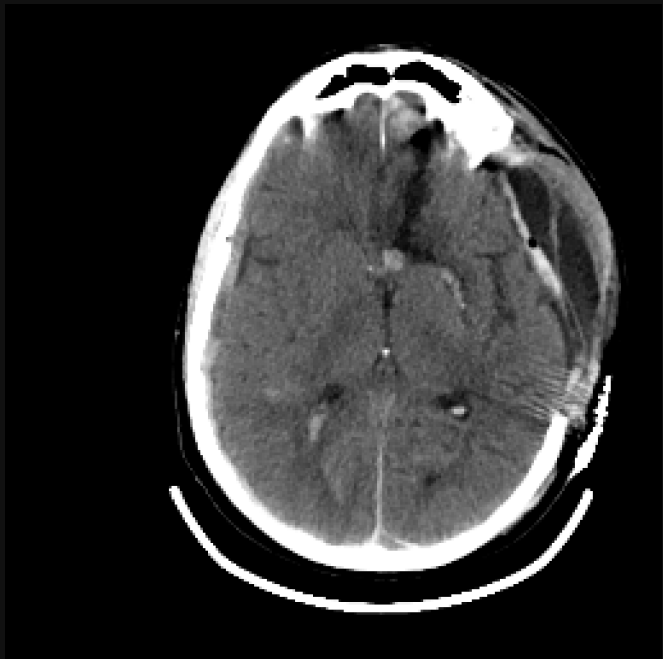

Axial (-3) Ground Truth



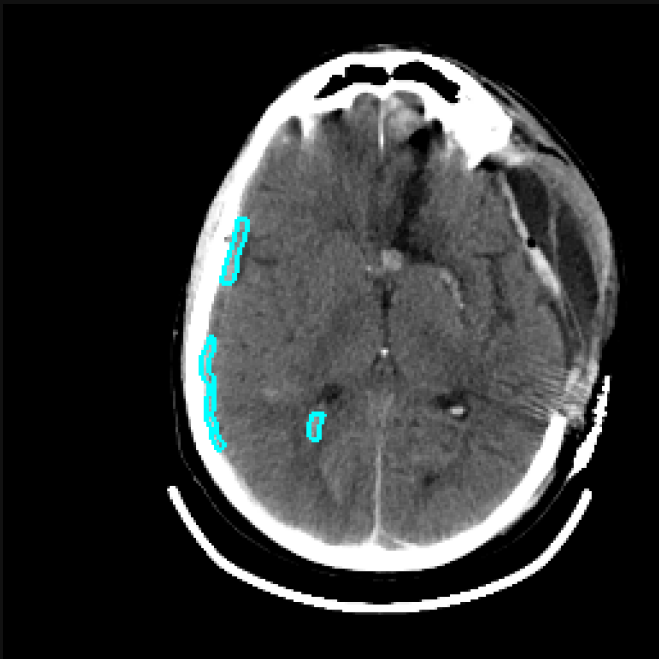

Axial (-3) Eval Composite

