Axial (+3) Image



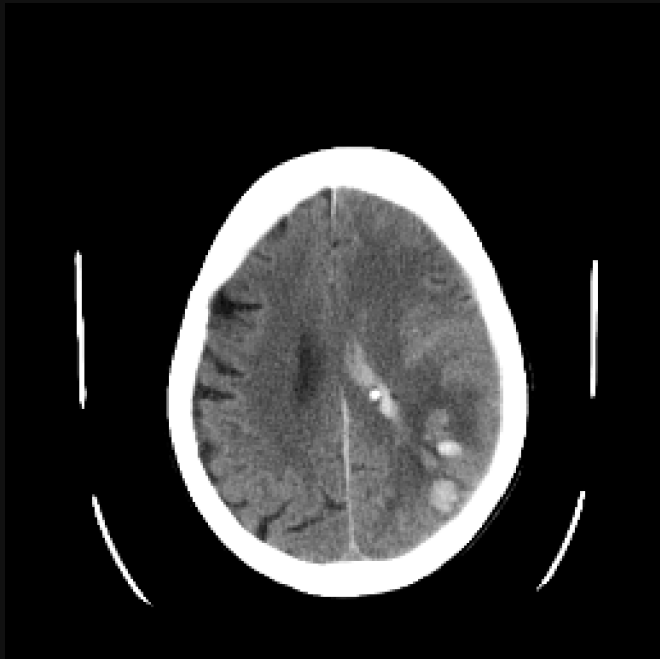

Axial (+3) Ground Truth



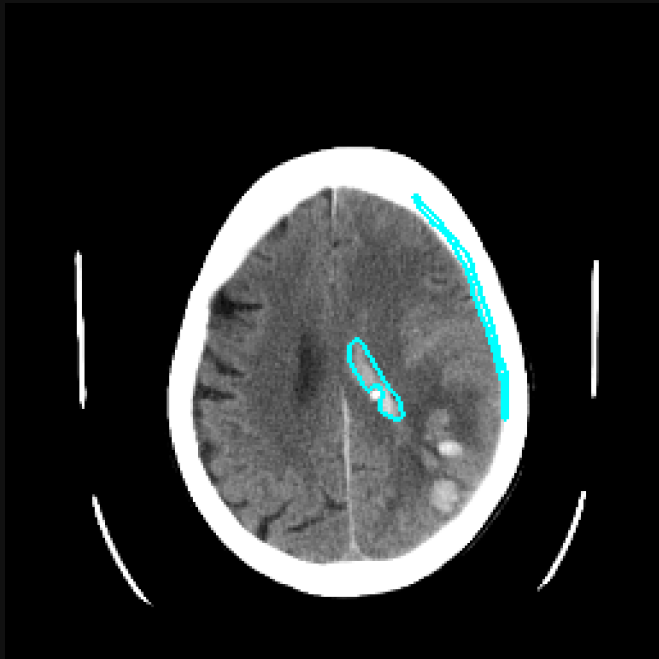

Axial (+3) Eval Composite



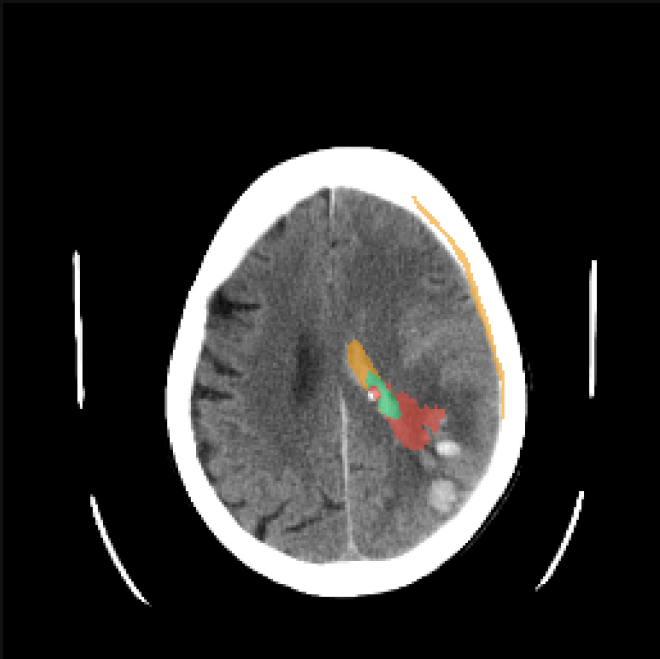

Patient: BHSD_0121
Dice: 0.0262 | IoU: 0.0133
Prec: 0.0165 | Rec: 0.0649 | Spec: 0.9963
TP:260 FP:15542 FN:3748 TN:4174754

GT Vol: 19.11 mL | Pred Vol: 75.35 mL
RVD: +294.3%
HD95: 91.10 mm | ASSD: 30.05 mm

Lesions GT/Pred: 6/9
Lesion Sens/Prec: 0.33/0.18

Optimal Thresh: 0.30 (Dice 0.0272)

Diagnosis:
Severe over-segmentation; spurious false-positive clusters present.
Multi-focal case: missed 4 of 6 distinct hemorrhage foci entirely, despite
detrimental pixel-level overlap on the detected ones. Boundary distance is
large (HD95=91.1mm), indicating localized regions of substantial
disagreement even where bulk overlap looks fine.

Legend:
True Positive
False Positive
False Negative
Ground Truth

Axial (Center) Image



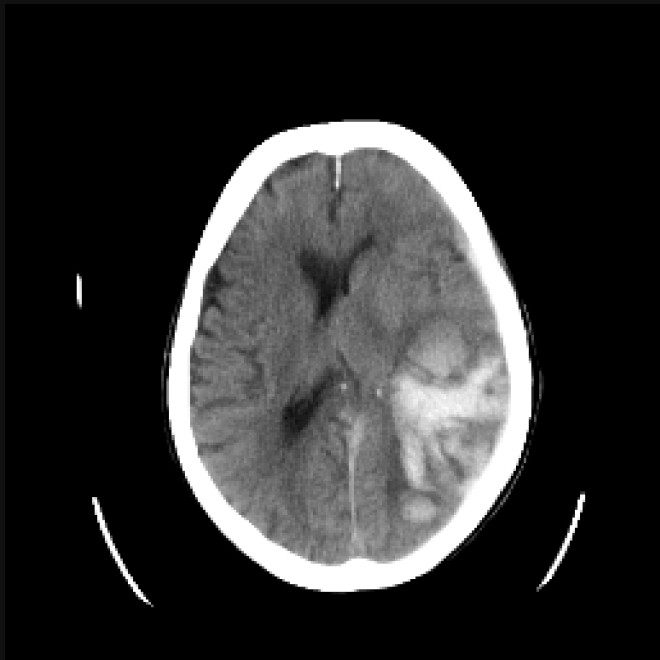

Axial (Center) Ground Truth



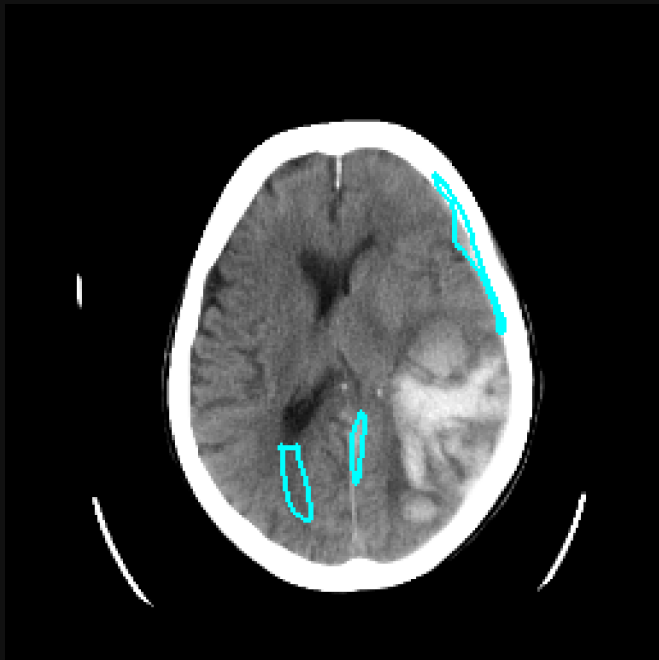

Axial (Center) Eval Composite



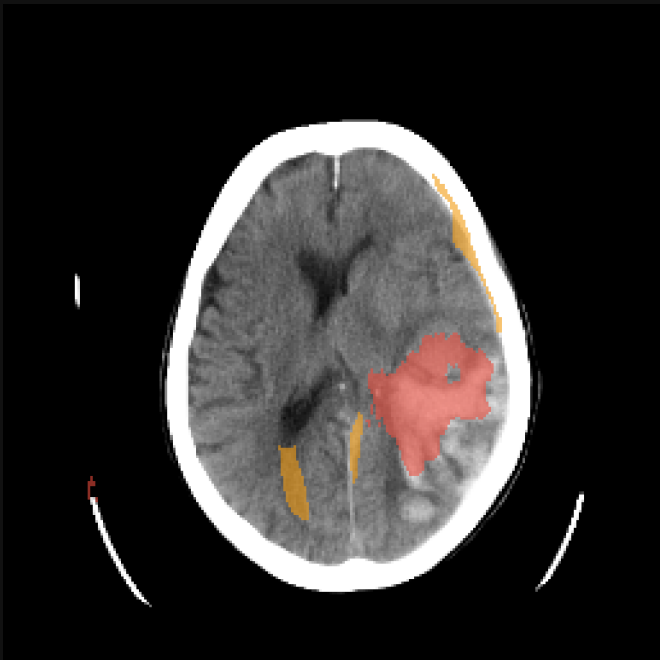

Axial (-3) Image



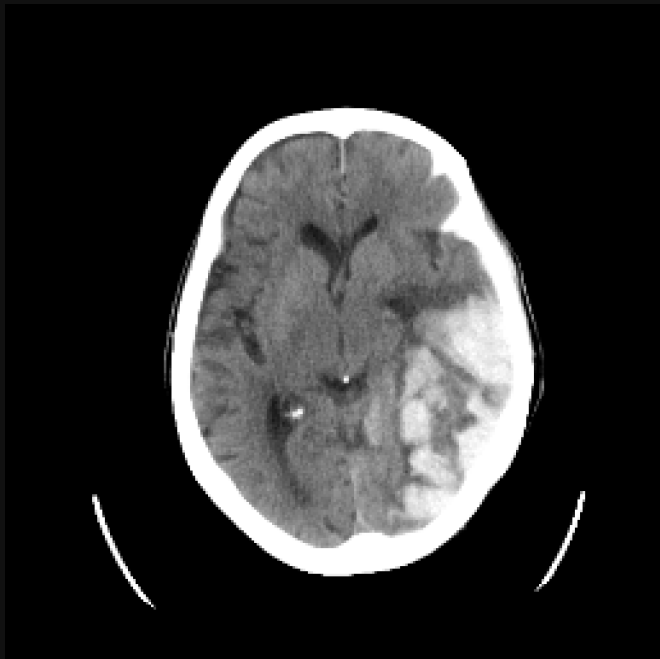

Axial (-3) Ground Truth



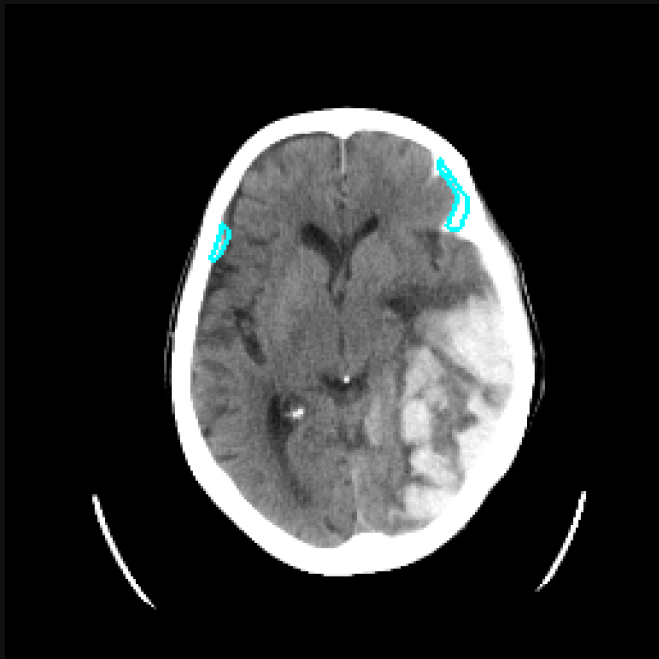

Axial (-3) Eval Composite

