Axial (+3) Image



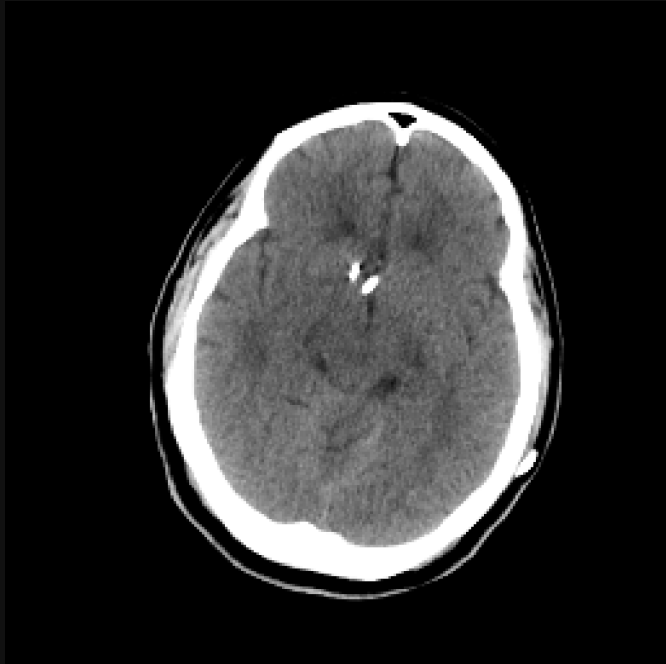

Axial (+3) Ground Truth



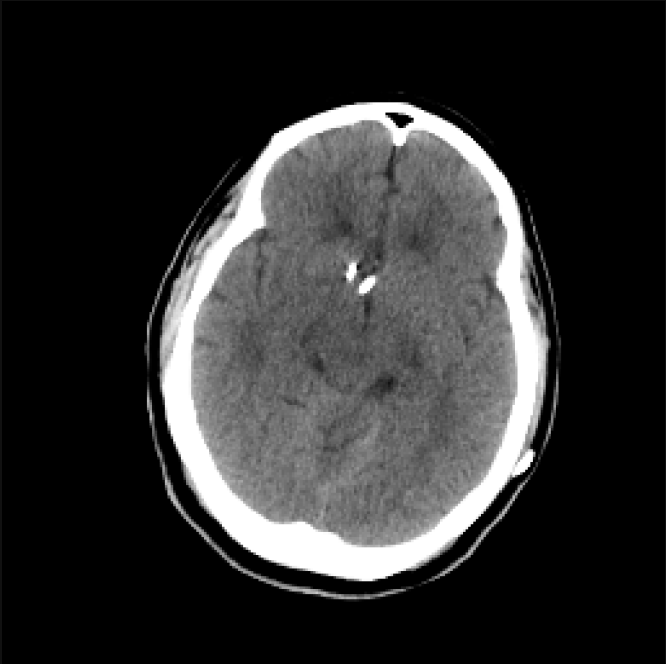

Axial (+3) Eval Composite



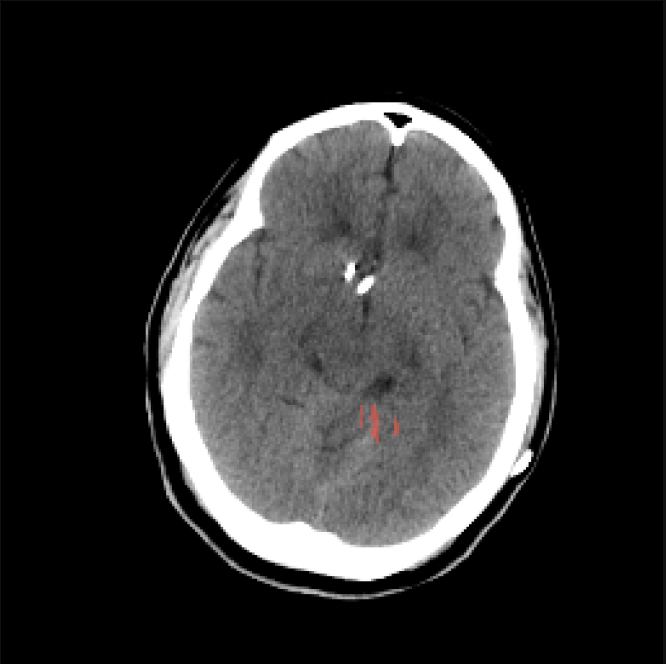

Patient: BHSD_0122
Dice: 0.3370 | IoU: 0.2027
Prec: 0.2699 | Rec: 0.4485 | Spec: 0.9994
TP:863 FP:2334 FN:1061 TN:4190046

GT Vol: 9.17 mL | Pred Vol: 15.24 mL
RVD: +66.2%
HD95: 146.48 mm | ASSD: 93.98 mm

Lesions GT/Pred: 1/6
Lesion Sens/Prec: 1.00/0.17

Optimal Thresh: 0.70 (Dice 0.3613)

Diagnosis:
Severe over-segmentation; spurious false-positive clusters present.
Boundary distance is large (HD95=146.5mm), indicating localized regions of poor boundary agreement even where bulk overlap looks fine.

True Positive
False Positive
False Negative
Ground Truth

Axial (Center) Image



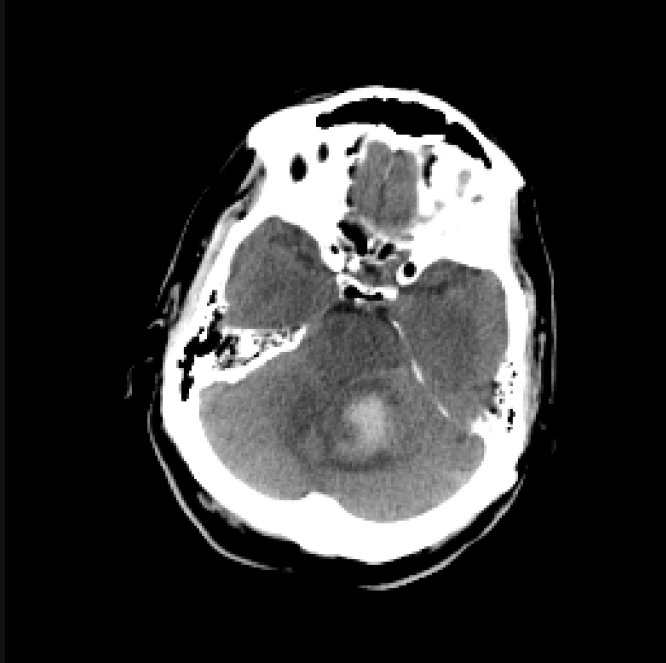

Axial (Center) Ground Truth



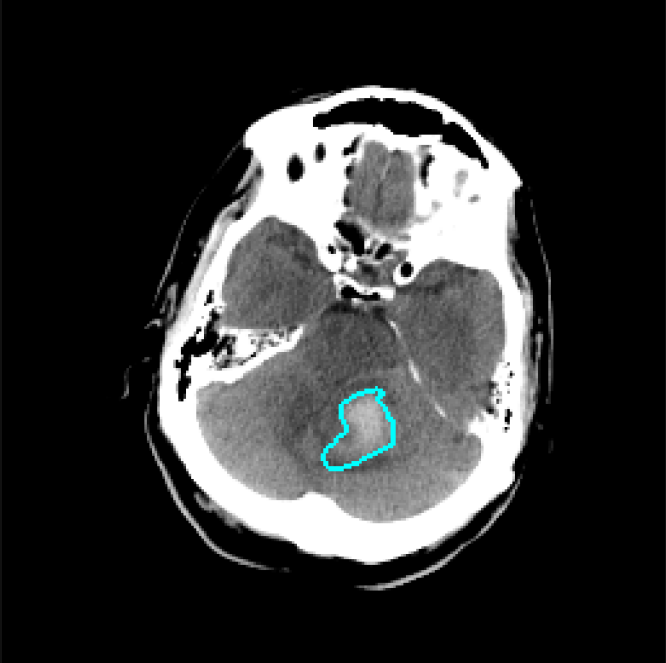

Axial (Center) Eval Composite



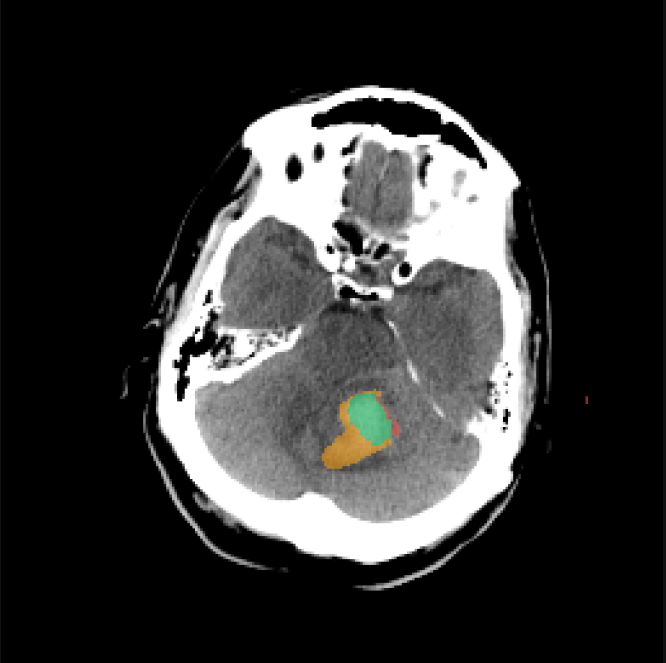

Axial (-3) Image



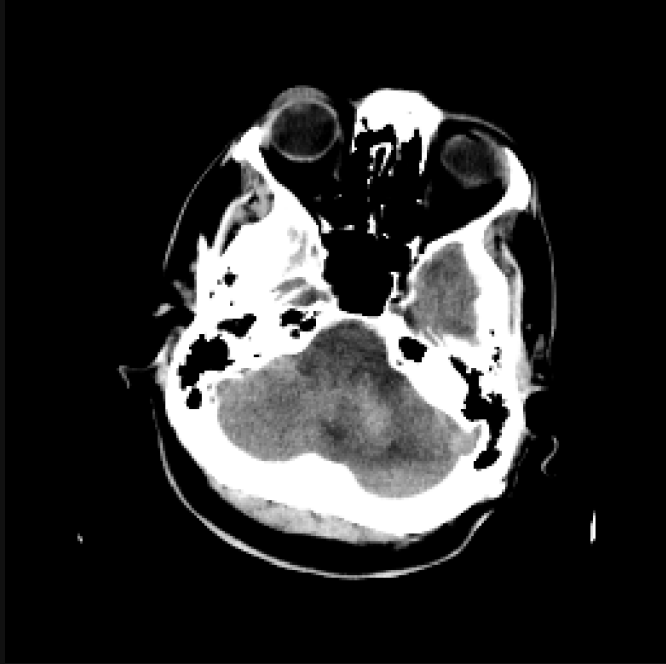

Axial (-3) Ground Truth



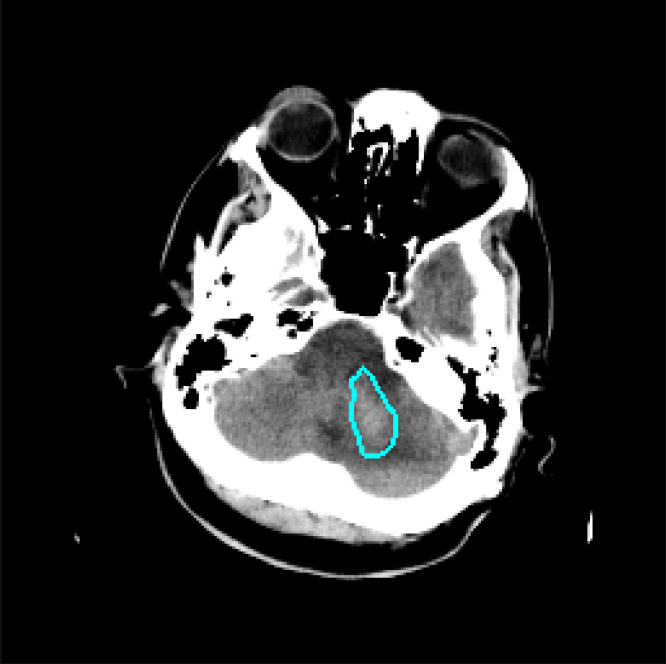

Axial (-3) Eval Composite

