Axial (+3) Image



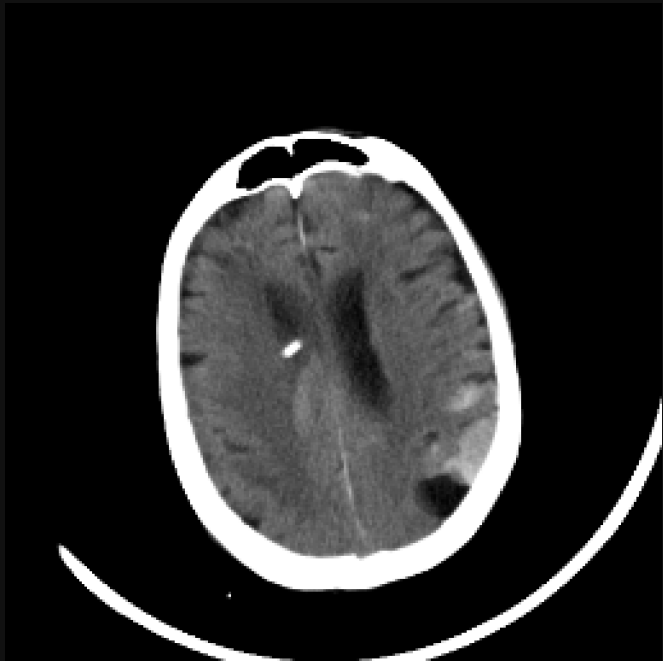

Axial (+3) Ground Truth



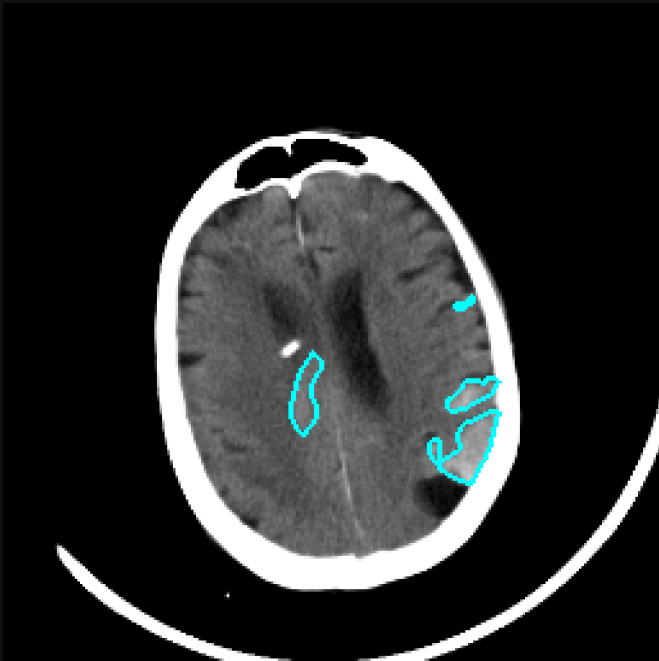

Axial (+3) Eval Composite



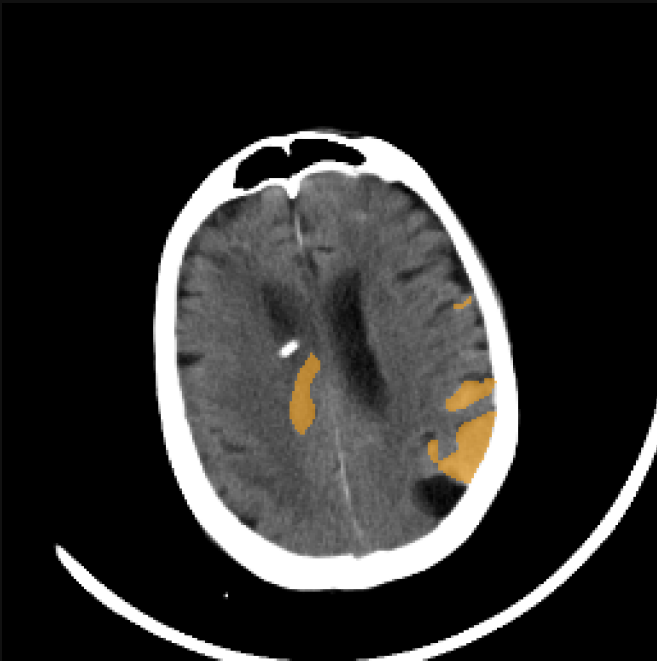

Patient: BHSD\_0123  
Dice: 0.4849 | IoU: 0.3200  
Prec: 0.5469 | Rec: 0.4355 | Spec: 0.9983  
TP:8811 FP:7299 FN:11423 TN:4166771

GT Vol: 96.48 mL | Pred Vol: 76.82 mL  
RVD: -20.4%  
HD95: 40.18 mm | ASSD: 3.84 mm

Lesions GT/Pred: 13/3  
Lesion Sens/Prec: 0.15/1.00

Optimal Thresh: 0.30 (Dice 0.4906)

Diagnosis:  
Severe under-segmentation; missed significant hemorrhage volume.  
Multi-focal case: Missed 11 of 13 distinct hemorrhage foci entirely, despite decent pixel-level overlap on the detected ones. Boundary distance is large (HD95=40.2mm), indicating localized regions of substantial disagreement even where bulk overlap looks fine.

Legend:  
True Positive  
False Positive  
False Negative  
Ground Truth

Axial (Center) Image



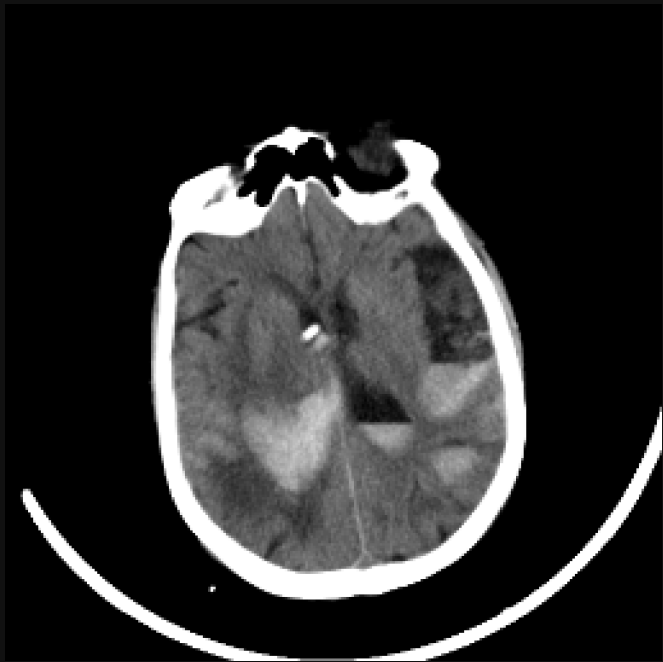

Axial (Center) Ground Truth



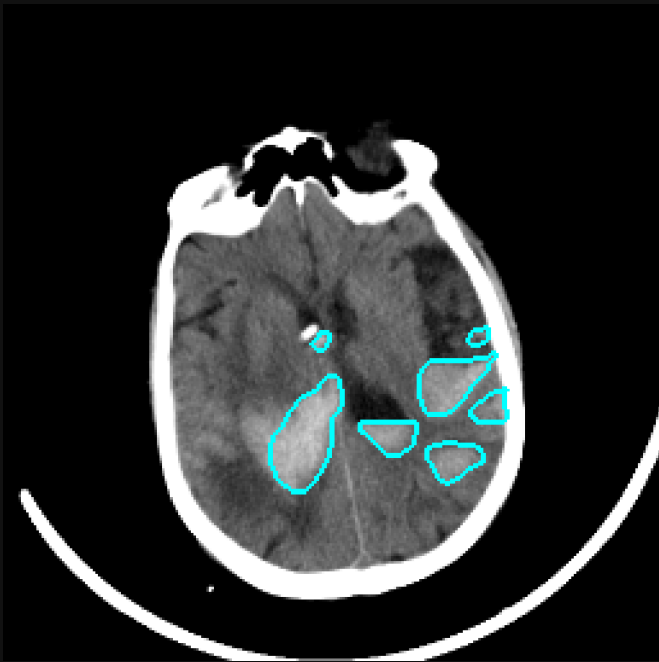

Axial (Center) Eval Composite



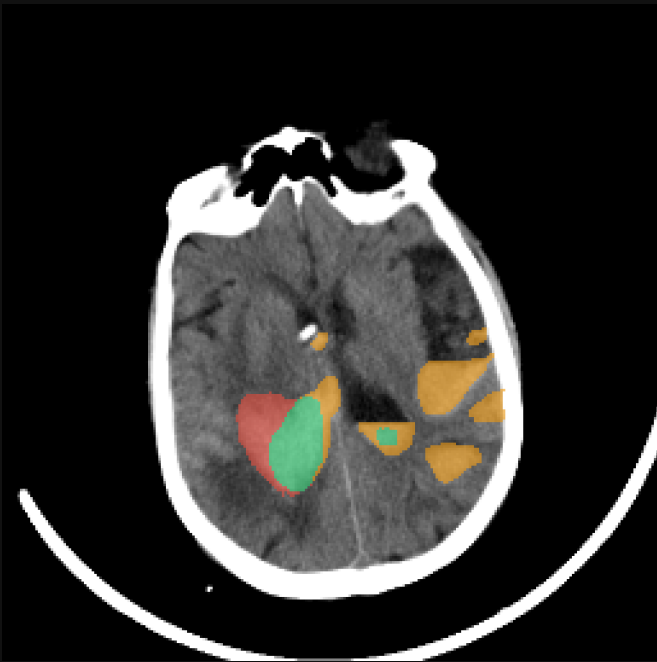

Axial (-3) Image



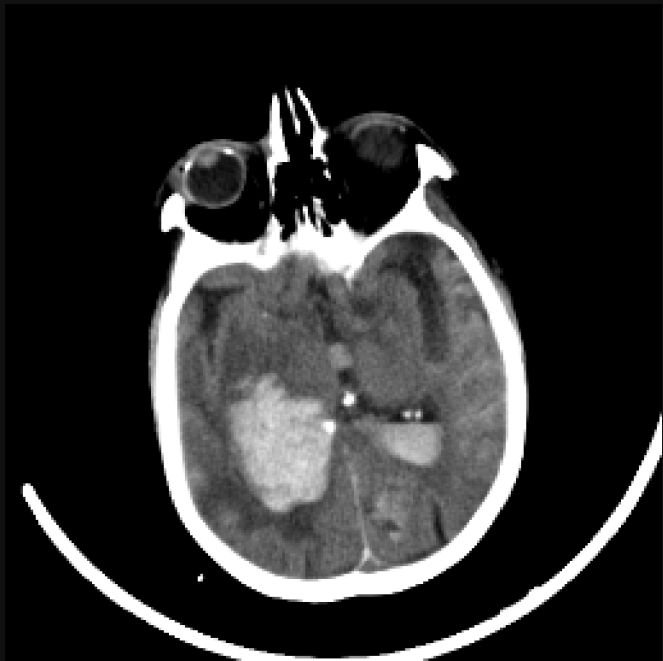

Axial (-3) Ground Truth



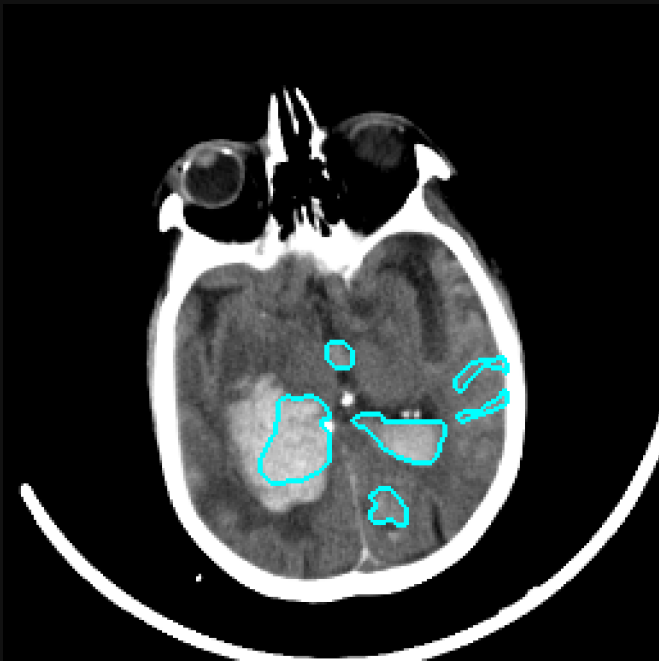

Axial (-3) Eval Composite

