Axial (+3) Image



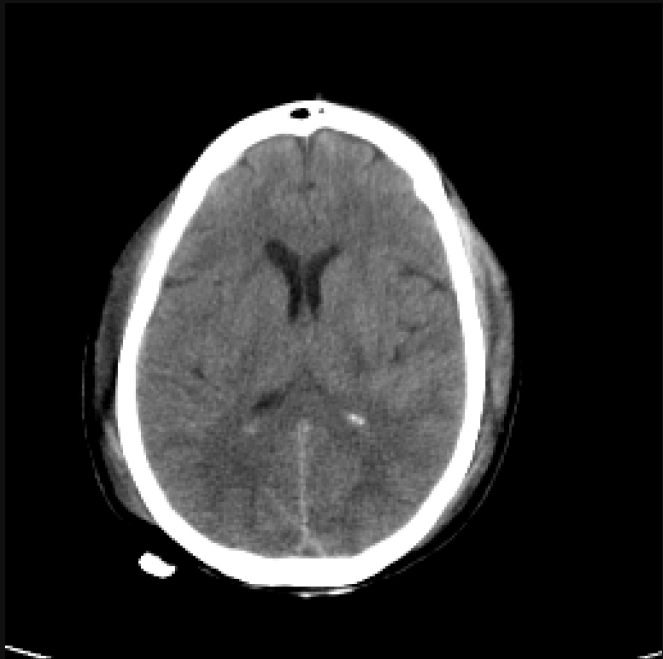

Axial (+3) Ground Truth



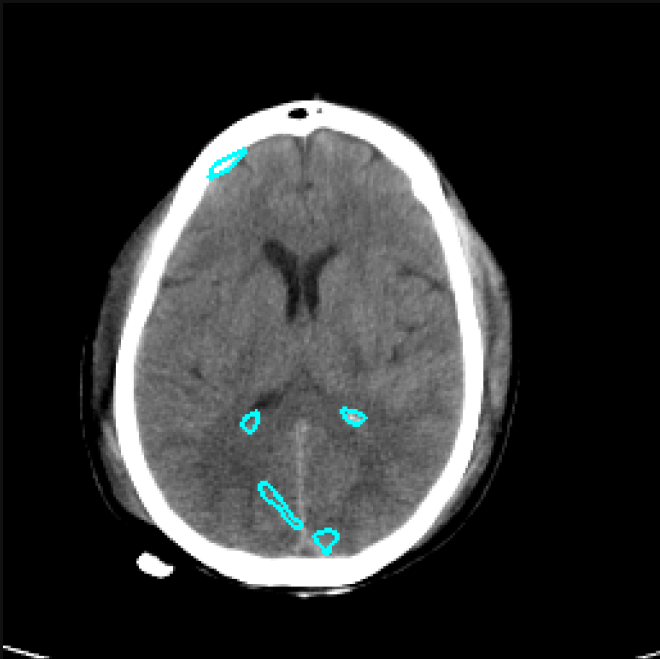

Axial (+3) Eval Composite



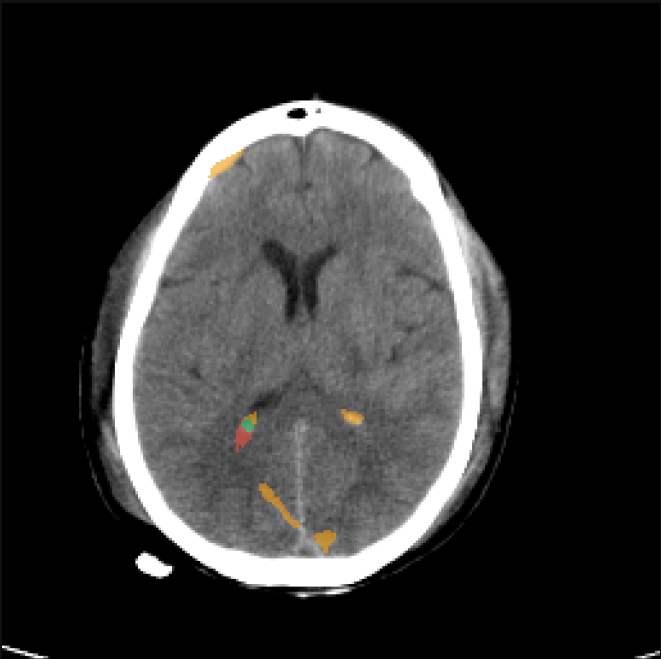

Patient: BHSD_0124
Dice: 0.1281 | IoU: 0.0685
Prec: 0.4005 | Rec: 0.0763 | Spec: 0.9998
TP:473 FP:708 FN:5728 TN:4187395

GT Vol: 29.57 mL | Pred Vol: 5.63 mL
RVD: -81.0%
HD95: 68.70 mm | ASSD: 8.97 mm

Lesions GT/Pred: 21/2
Lesion Sens/Prec: 0.05/0.50

Optimal Thresh: 0.30 (Dice 0.1302)

Diagnosis:
Severe under-segmentation; missed significant hemorrhage volume.
Multi-focal case: Missed 20 of 21 distinct hemorrhage foci entirely, despite decent bulk overlap on the detected ones. Boundary distance is large (HD95=68.7mm), indicating localized regions of substantial disagreement even where bulk overlap looks fine.

Legend:
True Positive
False Positive
False Negative
Ground Truth

Axial (Center) Image



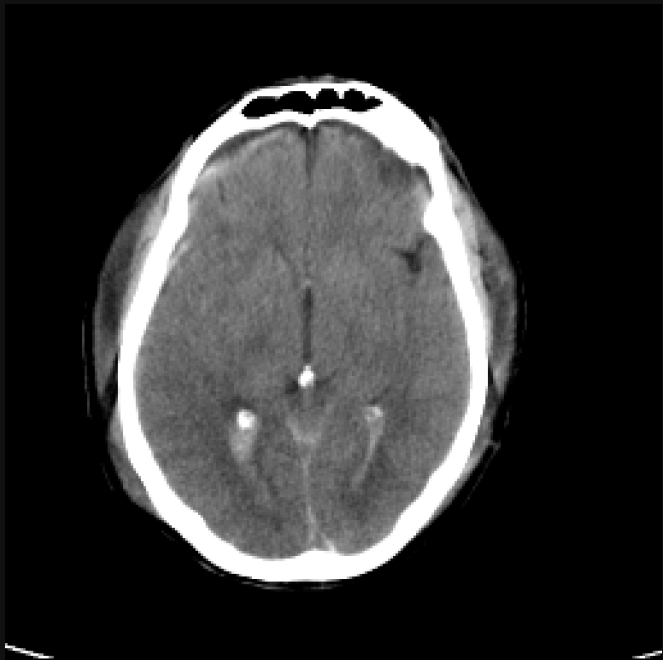

Axial (Center) Ground Truth



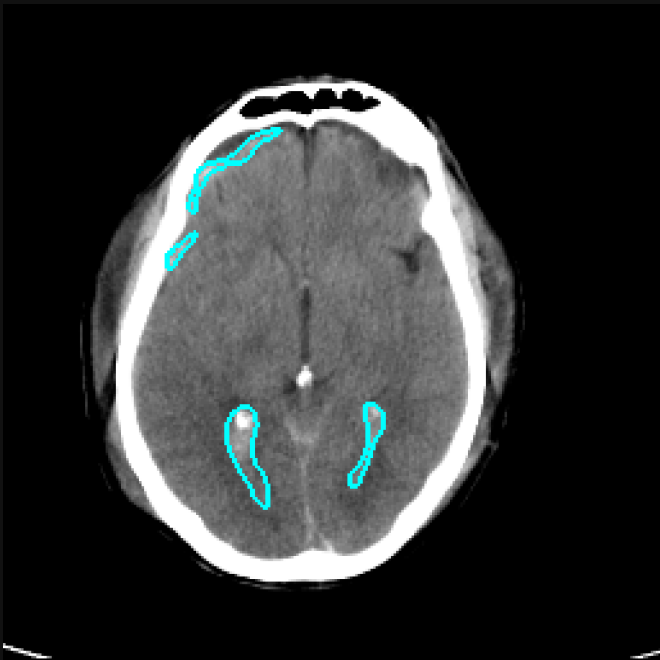

Axial (Center) Eval Composite



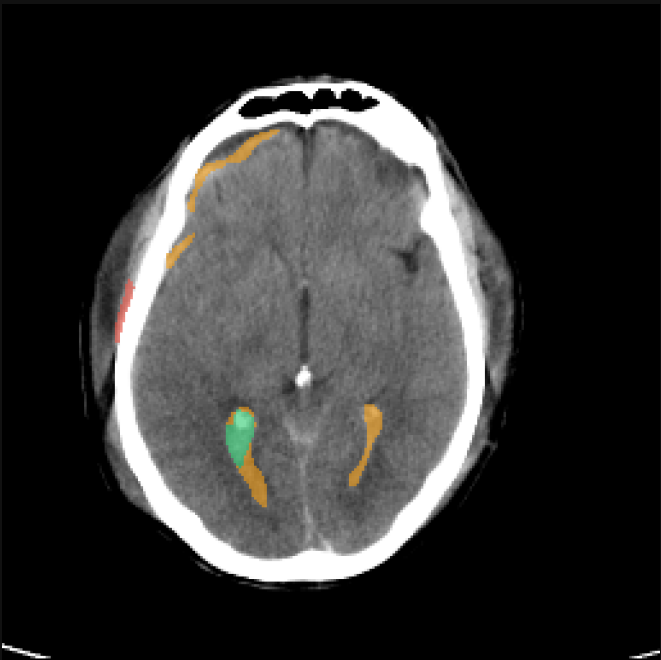

Axial (-3) Image



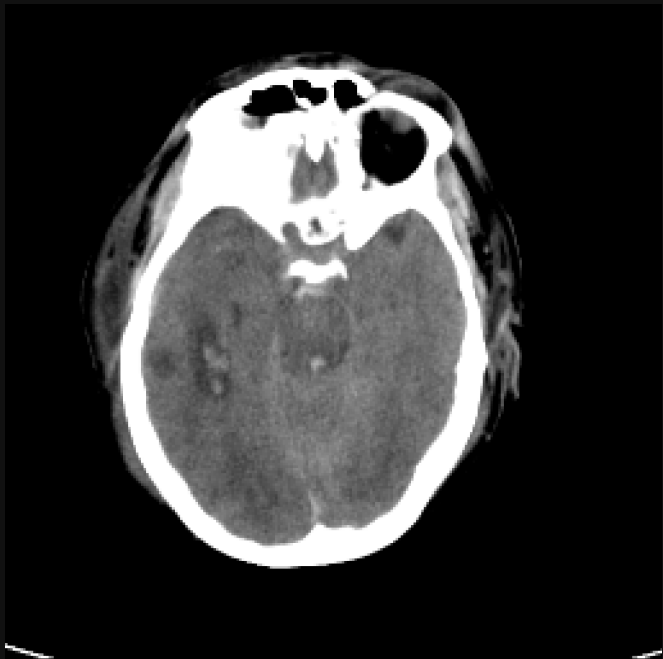

Axial (-3) Ground Truth



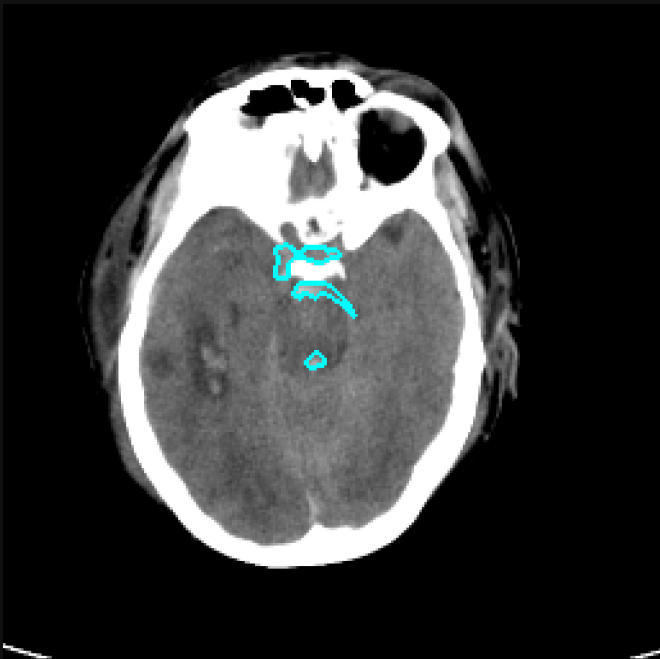

Axial (-3) Eval Composite

