Axial (+3) Image



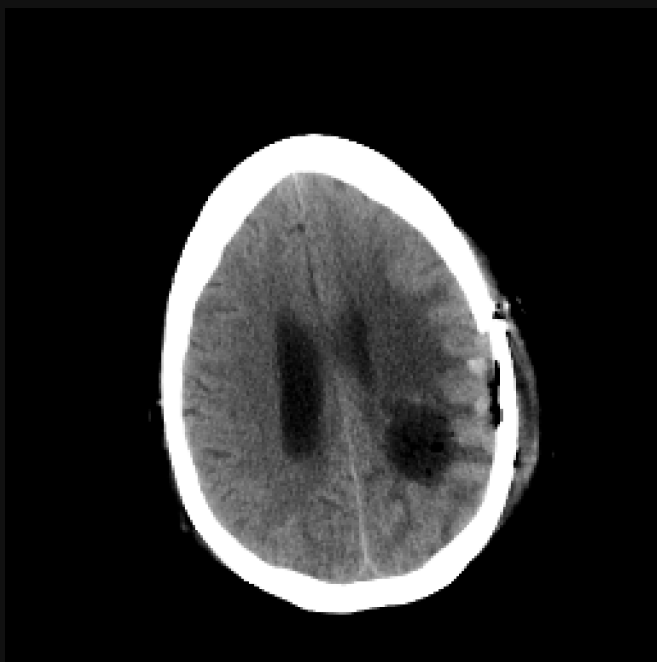

Axial (+3) Ground Truth



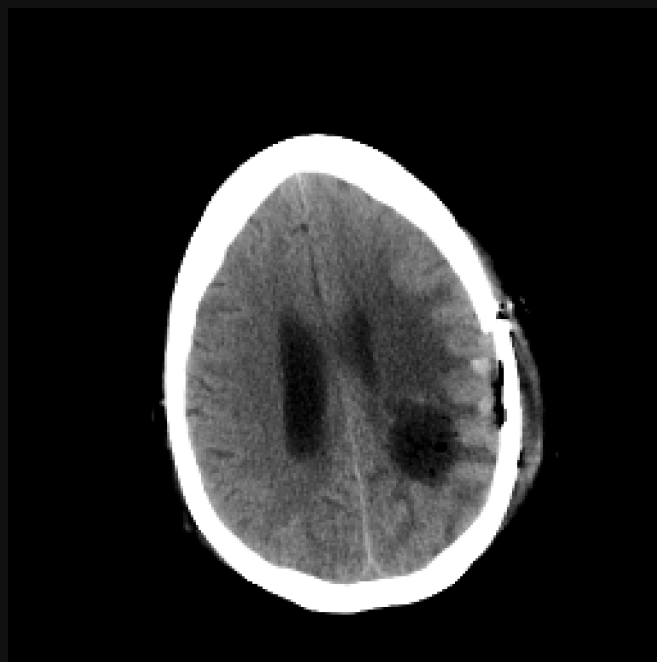

Axial (+3) Eval Composite



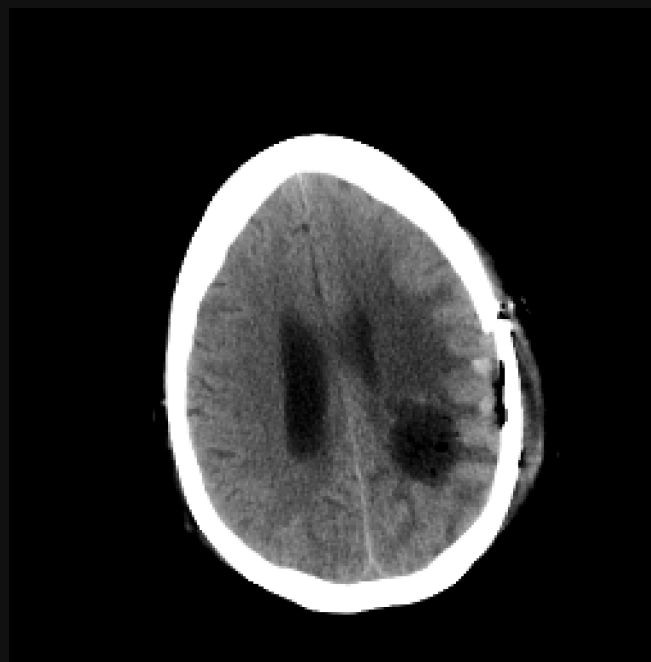

Patient: BHSD_0126
Dice: 0.0000 | IoU: 0.0000
Prec: 0.0000 | Rec: 0.0000 | Spec: 0.9995
TP:0 FP:2195 FN:1215 TN:4190894

GT Vol: 5.79 mL | Pred Vol: 10.47 mL
RVD: +80.7%
HD95: 98.64 mm | ASSD: 65.19 mm

Lesions GT/Pred: 5/5
Lesion Sens/Prec: 0.00/0.00

Optimal Thresh: 0.30 (Dice 0.0000)

Diagnosis:

Severe over-segmentation; spurious false-positive clusters present. Main focus case missed 5 of 5 distinct hemorrhage foci entirely, despite **False Positive** overlap on the detected ones. Boundary distance is large (HD95 = 98.6mm), indicating localized regions of substantial disagreement even where bulk overlap looks fine.

Axial (Center) Image



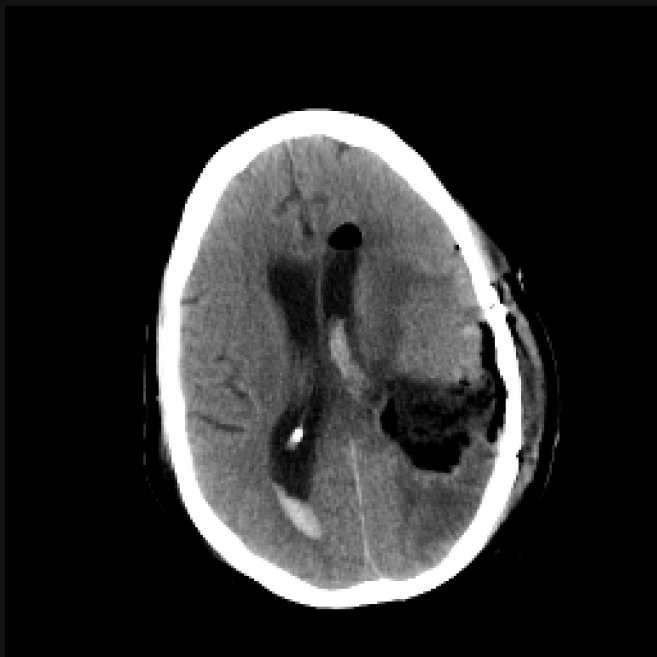

Axial (Center) Ground Truth



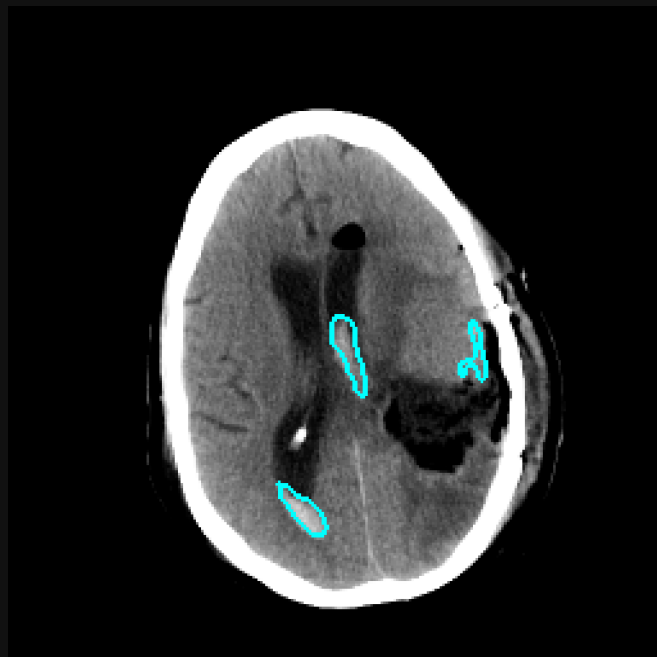

Axial (Center) Eval Composite



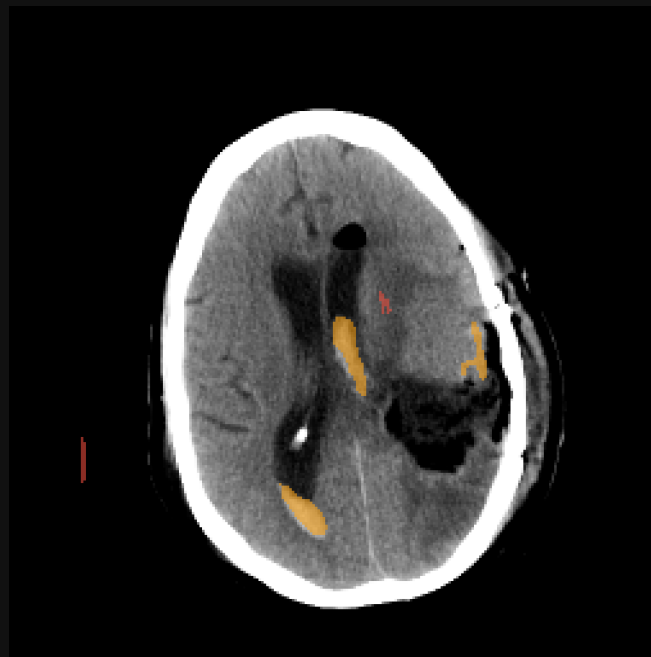

Axial (-3) Image



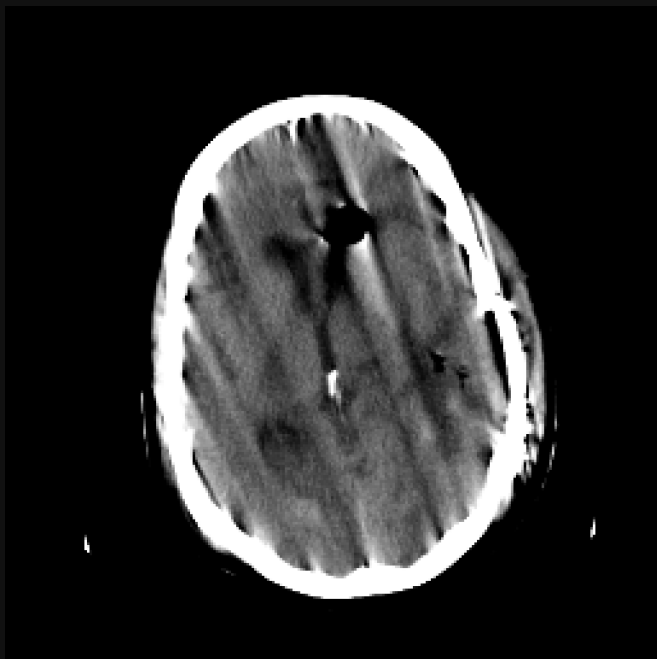

Axial (-3) Ground Truth



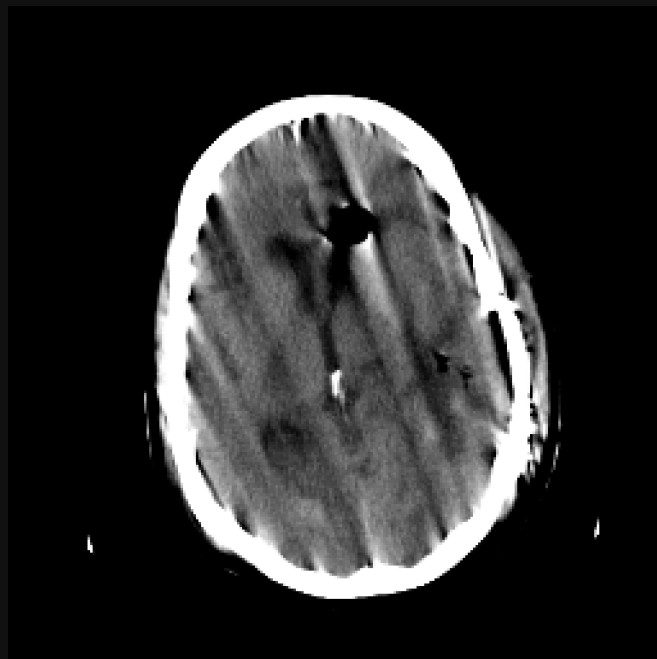

Axial (-3) Eval Composite

