Axial (+3) Image



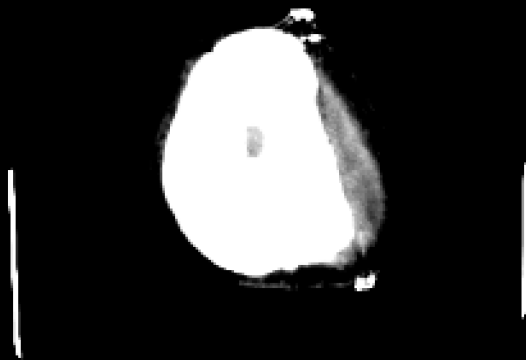

Axial (+3) Ground Truth



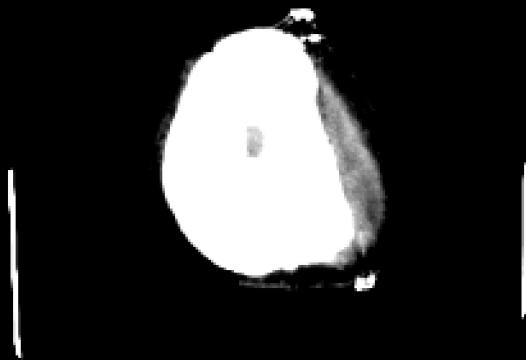

Axial (+3) Eval Composite



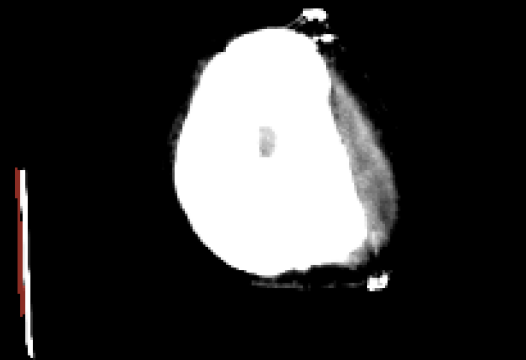

Patient: BHSD_0128
Dice: 0.0000 | IoU: 0.0000
Prec: 0.0000 | Rec: 0.0000 | Spec: 0.9988
TP:0 FP:5165 FN:2265 TN:4186874

GT Vol: 10.80 mL | Pred Vol: 24.63 mL
RVD: +128.0%
HD95: 169.71 mm | ASSD: 107.16 mm

Lesions GT/Pred: 2/7
Lesion Sens/Prec: 0.00/0.00

Optimal Thresh: 0.30 (Dice 0.0000)

Diagnosis:

Severe over-segmentation; spurious false-positive clusters present.
 Model-focal Cxcl1 missed 2 of 2 distinct hemorrhage foci entirely, despite
 moderate false-positive overlap on the detected ones. Boundary distance is
 large (HD95 = 169.7mm), indicating localized regions of substantial
 disagreement even where bulk overlap looks fine.

Legend:
 Positive
 Negative
 Ground Truth

 Ground Truth

Axial (Center) Image



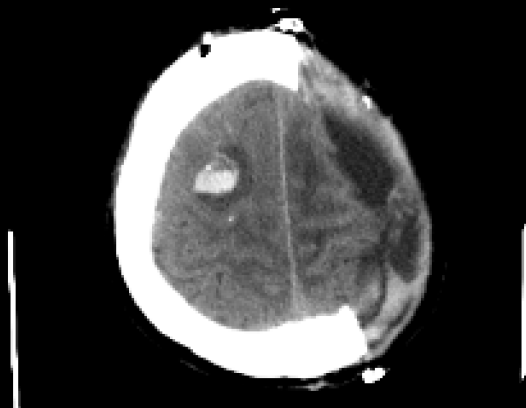

Axial (Center) Ground Truth



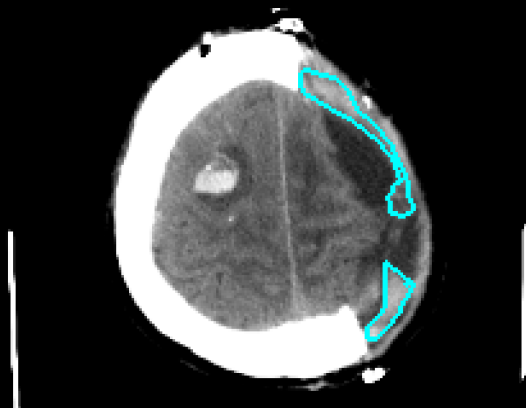

Axial (Center) Eval Composite



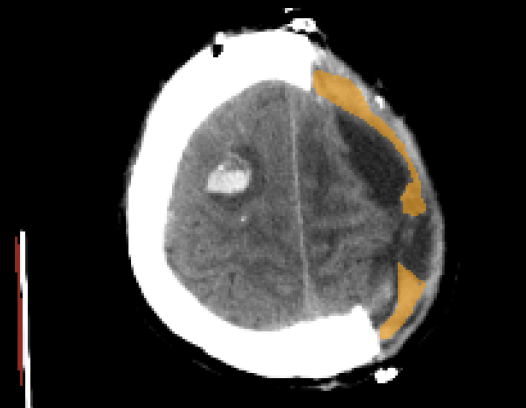

Axial (-3) Image



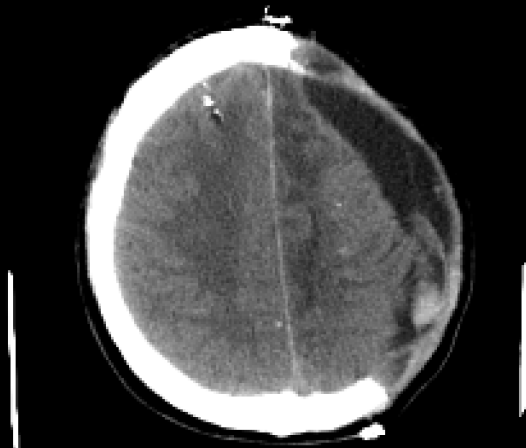

Axial (-3) Ground Truth



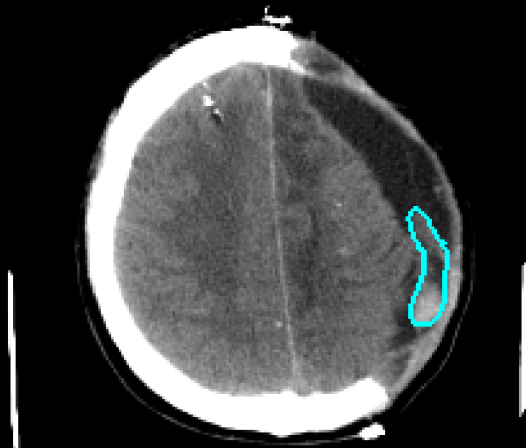

Axial (-3) Eval Composite

