Axial (+3) Image



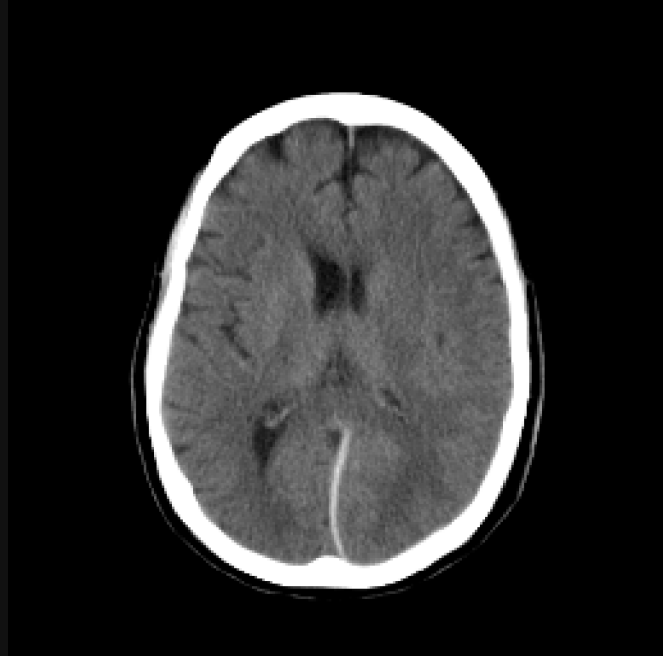

Axial (+3) Ground Truth



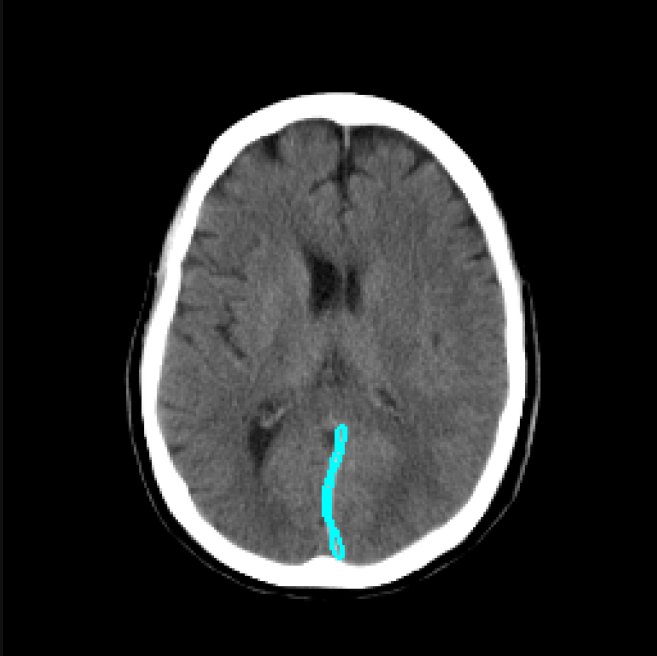

Axial (+3) Eval Composite



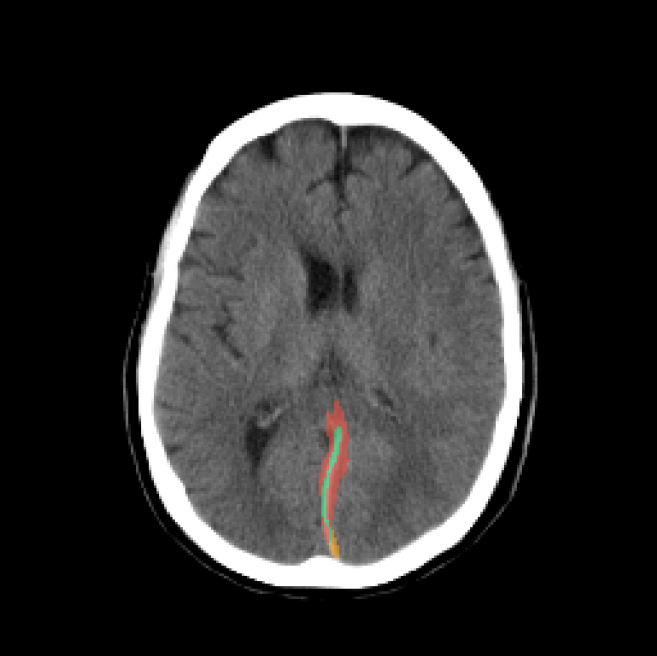

Patient: BHSD_0129
Dice: 0.4209 | IoU: 0.2665
Prec: 0.2961 | Rec: 0.7273 | Spec: 0.9989
TP:2000 FP:4754 FN:750 TN:4186800

GT Vol: 13.11 mL | Pred Vol: 32.21 mL
RVD: +145.6%
HD95: 19.08 mm | ASSD: 7.37 mm

Lesions GT/Pred: 3/2
Lesion Sens/Prec: 0.33/0.50

Optimal Thresh: 0.70 (Dice 0.4439)

Diagnosis:
Severe over-segmentation; spurious false-positive clusters present.
Multi-focal case: missed 2 of 3 distinct hemorrhage foci entirely, despite dense false-positive overlap on the detected ones. Boundary distance is large (HD95=19.1mm), indicating localized regions of substantial disagreement even where bulk overlap looks fine.

True Positive

False Positive

False Negative

Ground Truth

Axial (Center) Image



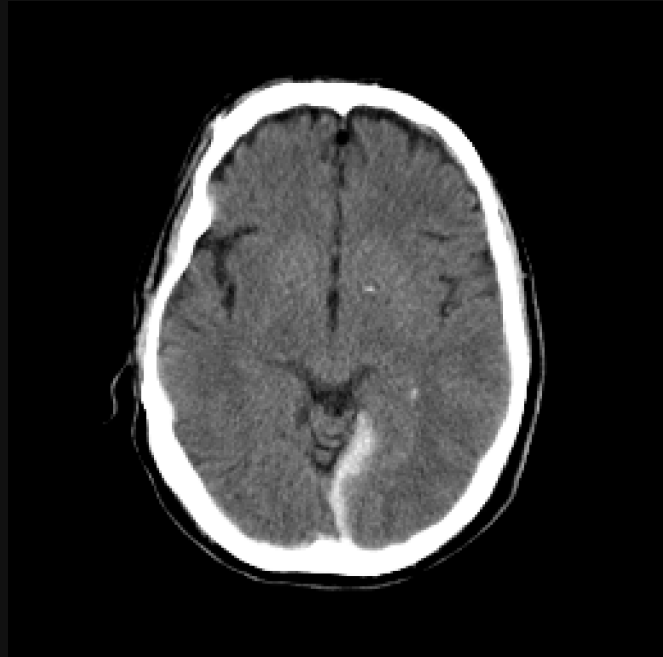

Axial (Center) Ground Truth



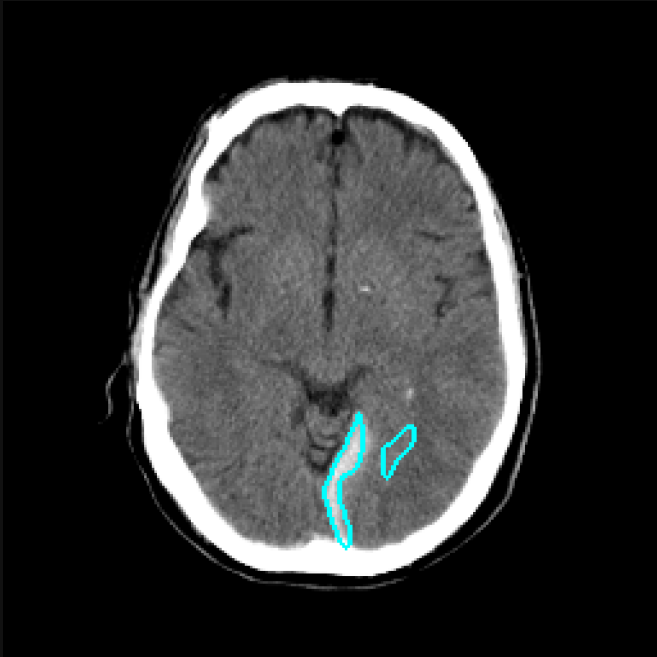

Axial (Center) Eval Composite



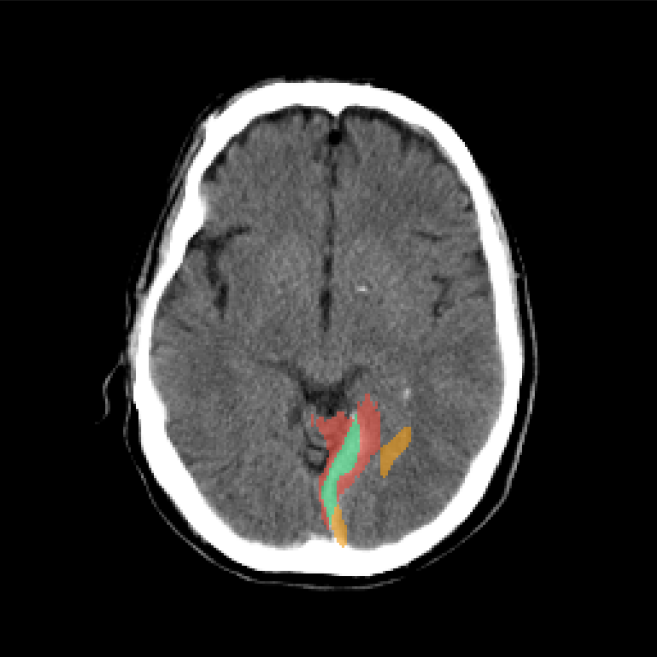

Axial (-3) Image



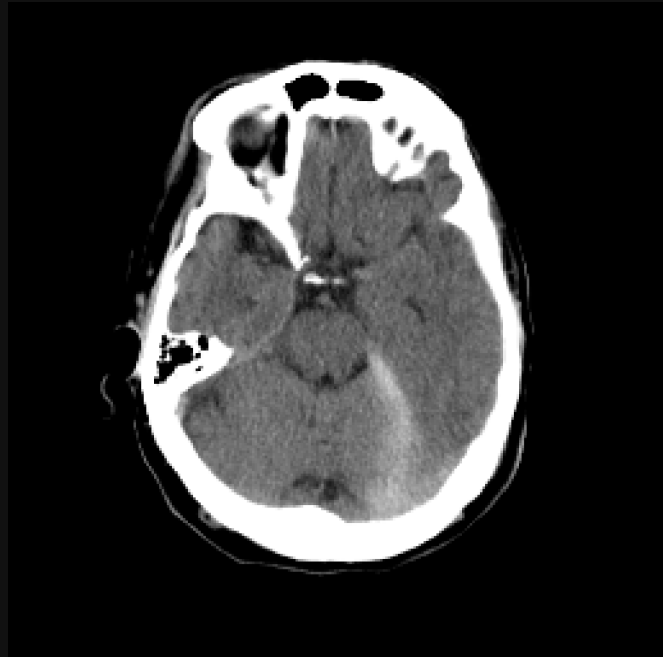

Axial (-3) Ground Truth



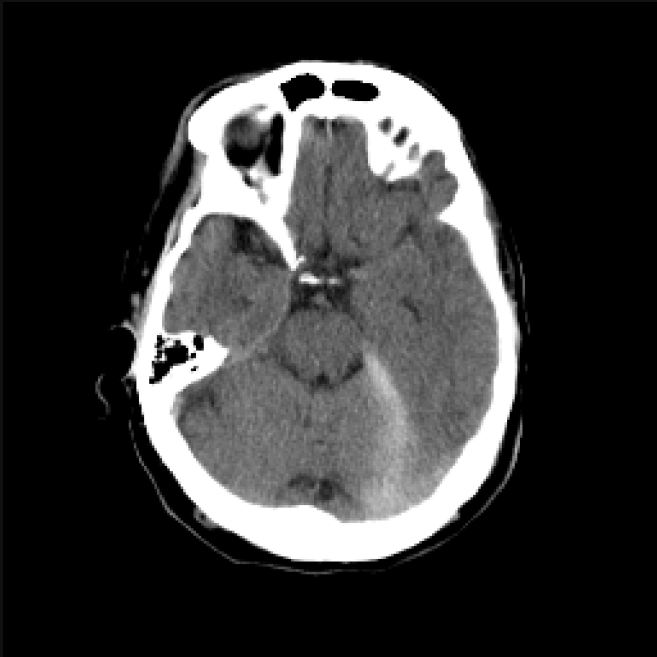

Axial (-3) Eval Composite

