Axial (+3) Image



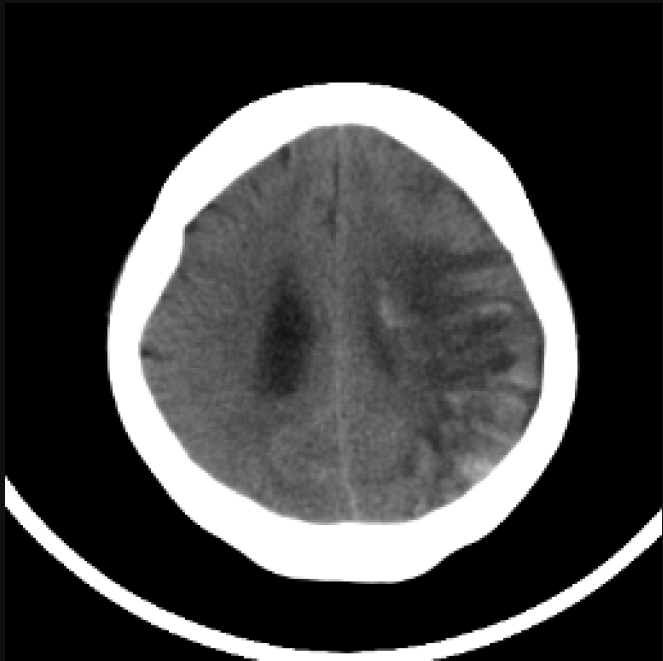

Axial (+3) Ground Truth



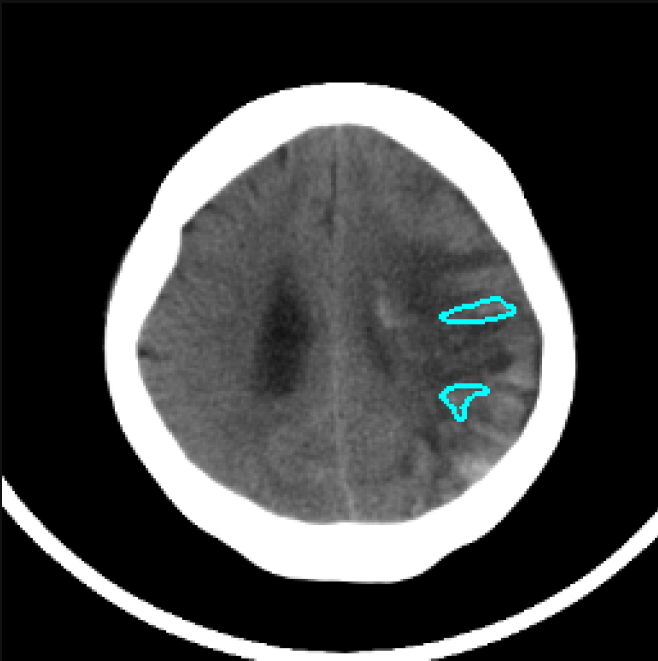

Axial (+3) Eval Composite



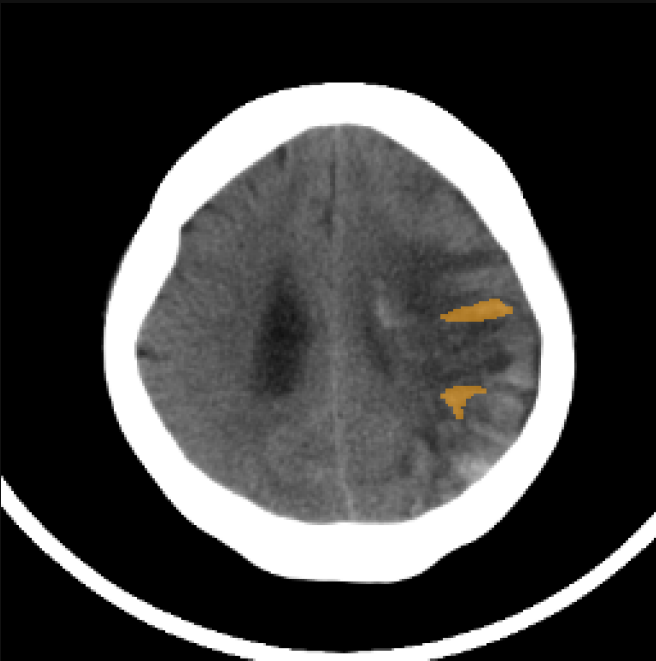

Patient: BHSD_0130
Dice: 0.0000 | IoU: 0.0000
Prec: 0.0000 | Rec: 0.0000 | Spec: 0.9981
TP:0 FP:7928 FN:5344 TN:4181032

GT Vol: 17.30 mL | Pred Vol: 25.67 mL
RVD: +48.4%
HD95: 66.65 mm | ASSD: 26.59 mm

Lesions GT/Pred: 13/6
Lesion Sens/Prec: 0.00/0.00

Optimal Thresh: 0.30 (Dice 0.0000)

Diagnosis:
Severe over-segmentation; spurious false-positive clusters present.
Multi-focal case: missed 13 of 13 distinct hemorrhage foci entirely, despite
count false-positive overlap on the detected ones. Boundary distance is large
(HD95=66.6mm), indicating localized regions of substantial disagreement
even where bulk overlap looks fine.

True Positive

False Positive

False Negative

Ground Truth

Axial (Center) Image



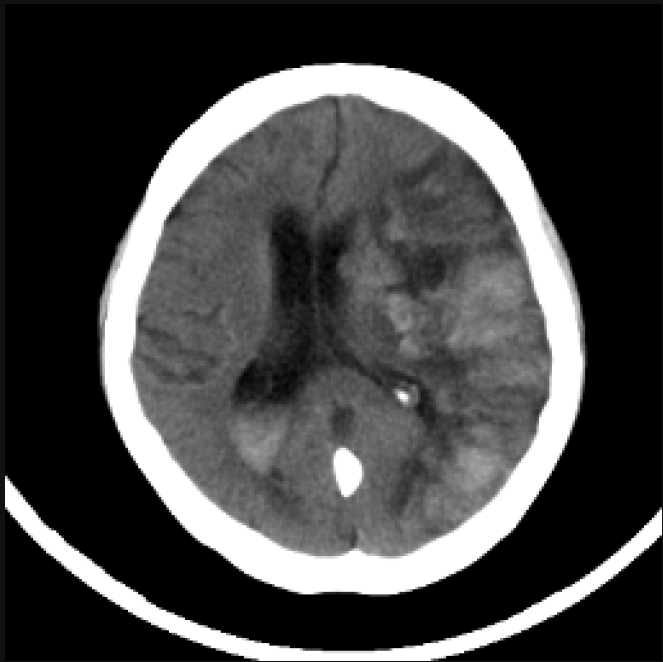

Axial (Center) Ground Truth



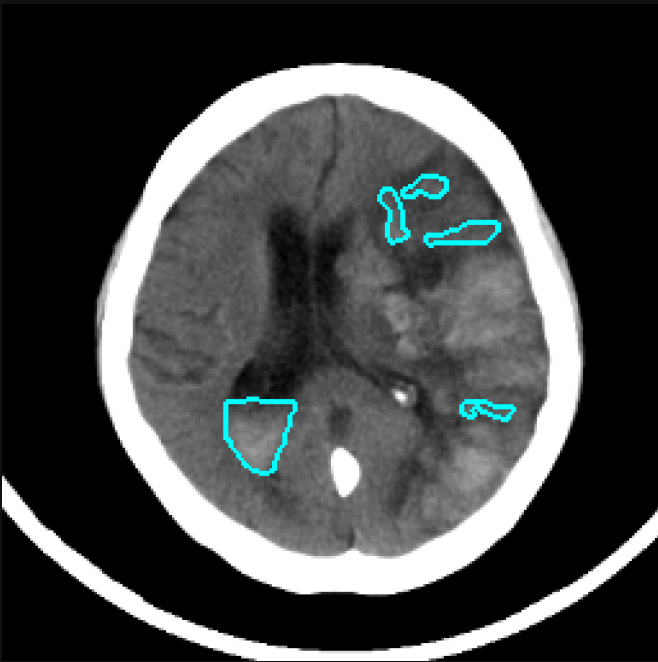

Axial (Center) Eval Composite



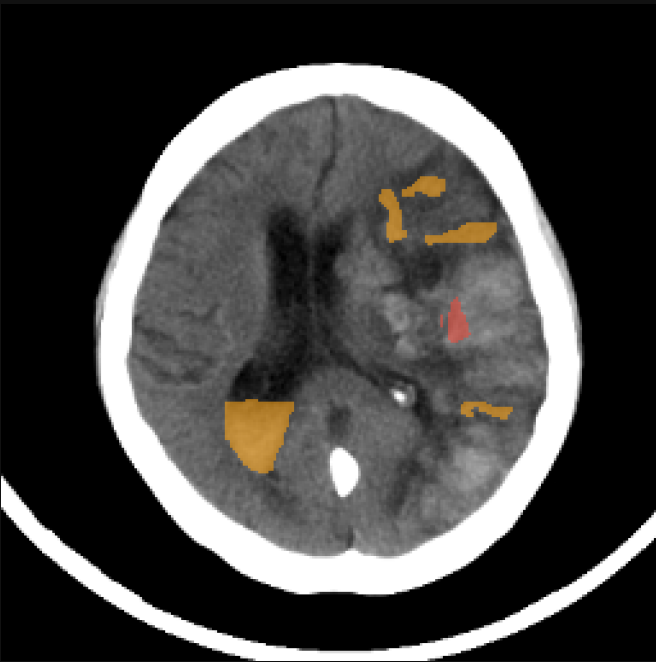

Axial (-3) Image



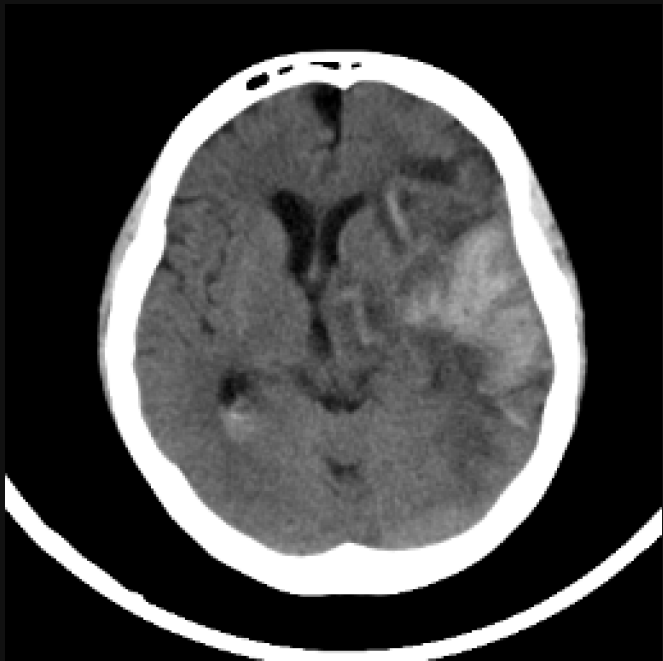

Axial (-3) Ground Truth



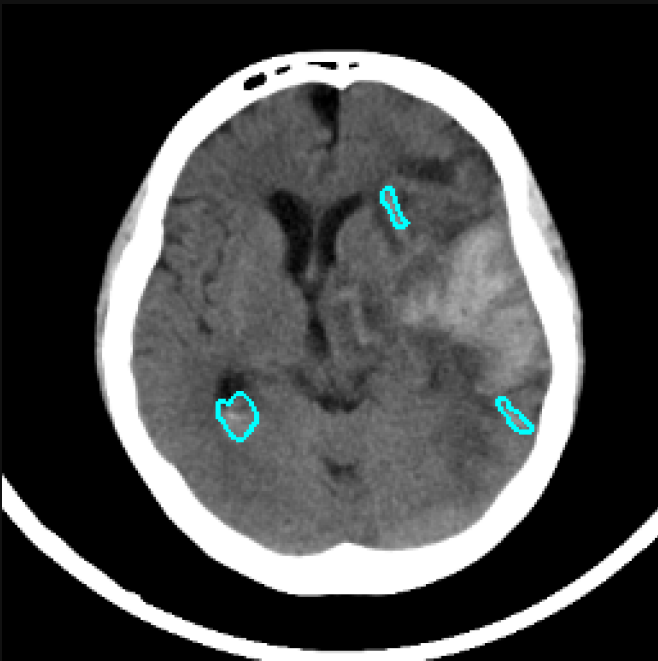

Axial (-3) Eval Composite

