Axial (+3) Image



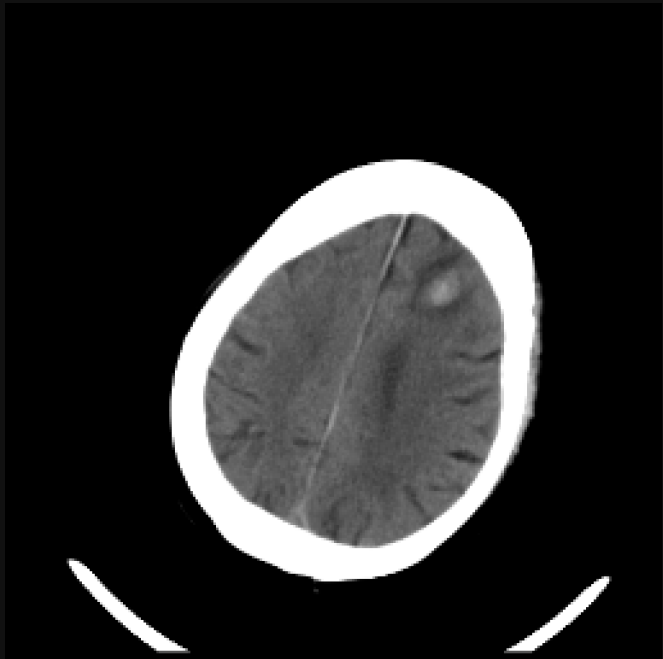

Axial (+3) Ground Truth



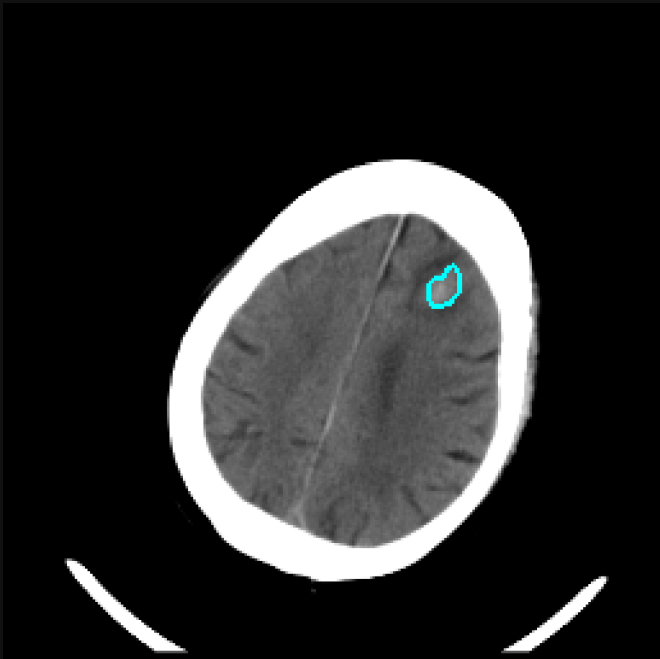

Axial (+3) Eval Composite



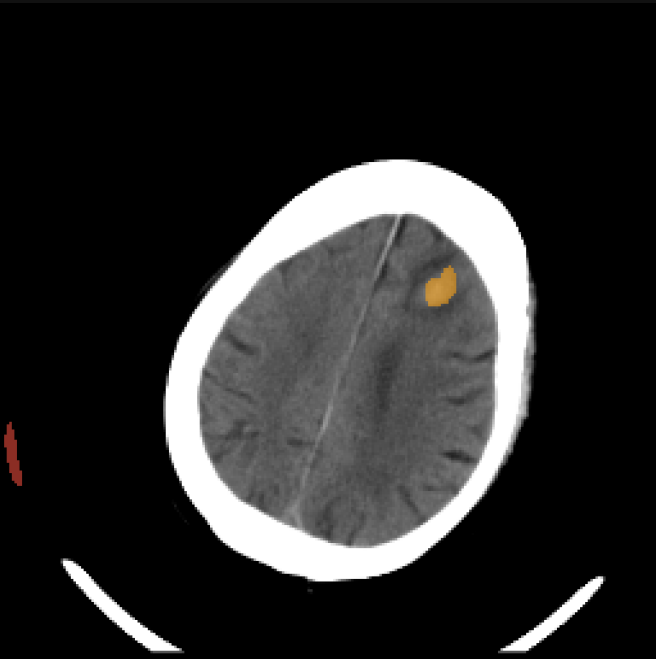

Patient: BHSD_0132
Dice: 0.2714 | IoU: 0.1570
Prec: 0.3515 | Rec: 0.2210 | Spec: 0.9995
TP:1206 FP:2225 FN:4251 TN:4186622

GT Vol: 26.02 mL | Pred Vol: 16.36 mL
RVD: -37.1%
HD95: 102.15 mm | ASSD: 52.43 mm

Lesions GT/Pred: 3/4
Lesion Sens/Prec: 0.33/0.25

Optimal Thresh: 0.70 (Dice 0.2862)

Diagnosis:
Severe under-segmentation; missed significant hemorrhage volume.
Multi-focal case: missed 2 of 3 distinct hemorrhage foci entirely, despite
distant pixel-level overlap on the detected ones. Boundary distance is
large (HD95=102.2mm), indicating localized regions of substantial
disagreement even where bulk overlap looks fine.

Legend:
True Positive
False Positive
False Negative
Ground Truth

Axial (Center) Image



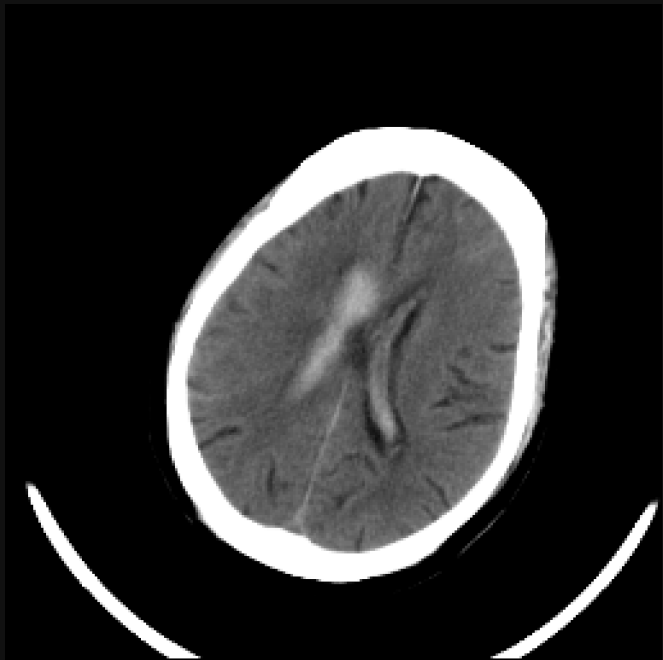

Axial (Center) Ground Truth



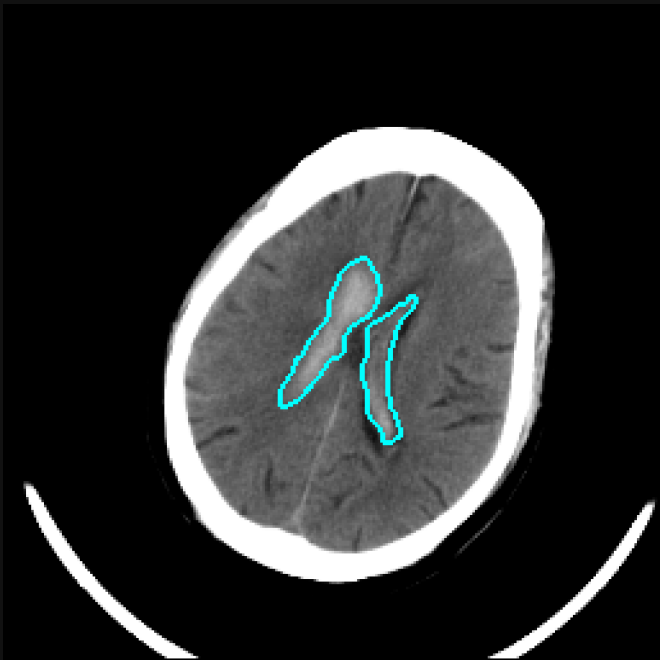

Axial (Center) Eval Composite



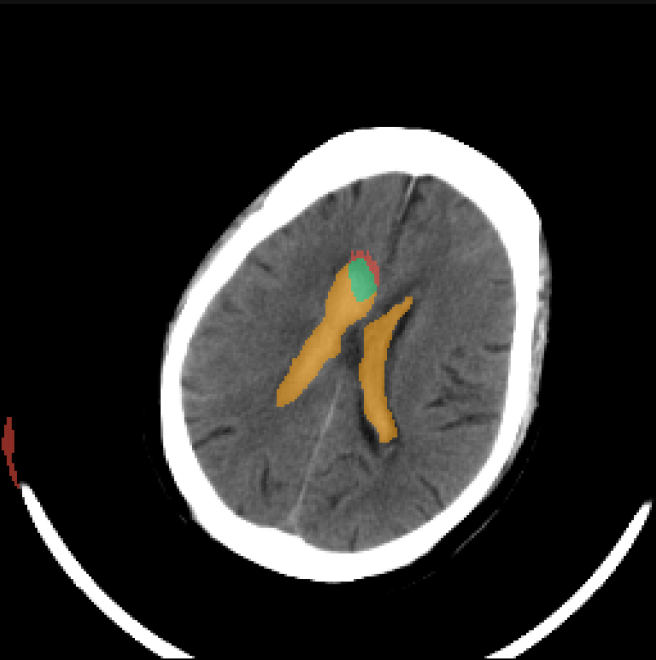

Axial (-3) Image



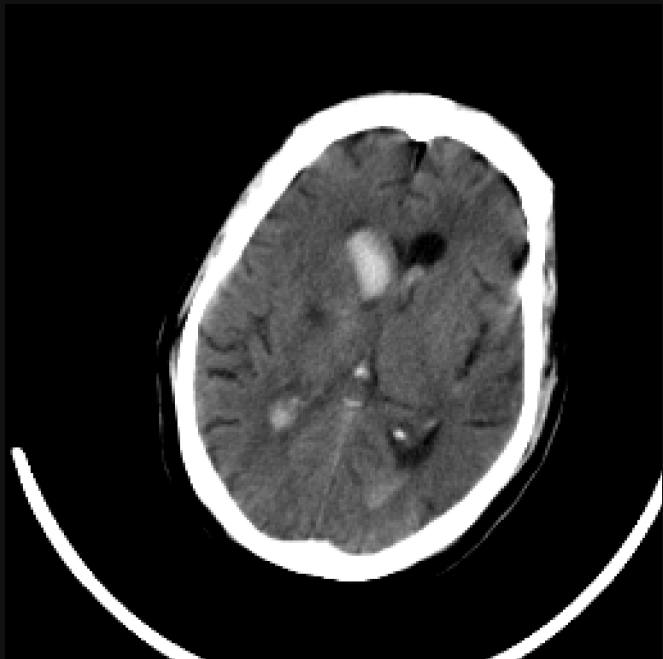

Axial (-3) Ground Truth



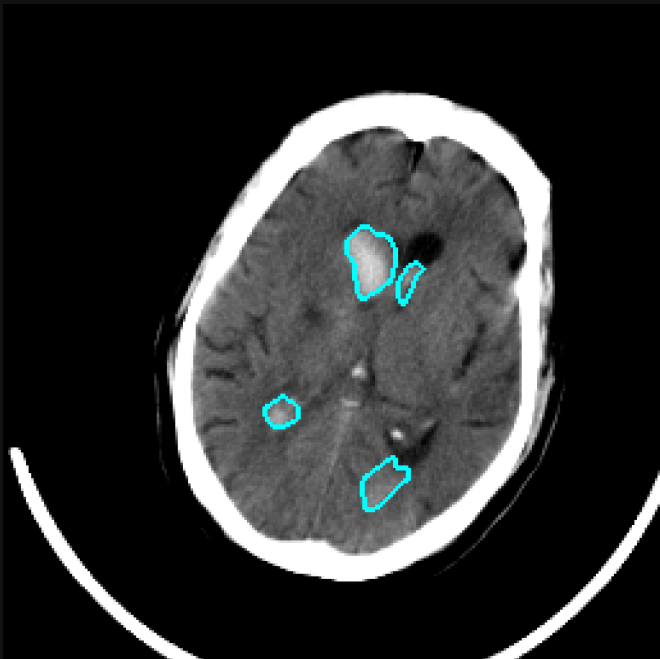

Axial (-3) Eval Composite

