Axial (+3) Image



Axial (+3) Ground Truth



Axial (+3) Eval Composite



Patient: BHSD_0135
Dice: 0.0000 | IoU: 0.0000
Prec: 0.0000 | Rec: 0.0000 | Spec: 0.9997
TP:0 FP:1092 FN:28 TN:4193184

GT Vol: 0.13 mL | Pred Vol: 5.21 mL
RVD: +3800.0%
HD95: 132.38 mm | ASSD: 111.35 mm

Lesions GT/Pred: 1/1
Lesion Sens/Prec: 0.00/0.00

Optimal Thresh: 0.30 (Dice 0.0000)

Diagnosis:
Model struggled on a small lesion (GT volume 0.13 mL) — low Dice here is partly a size-effect artifact, not purely a model failure. Boundary distance is large (HD95=132.4mm), indicating localized regions of substantial disagreement even where bulk overlap looks fine.

True Positive
False Positive
False Negative
Ground Truth

Axial (Center) Image



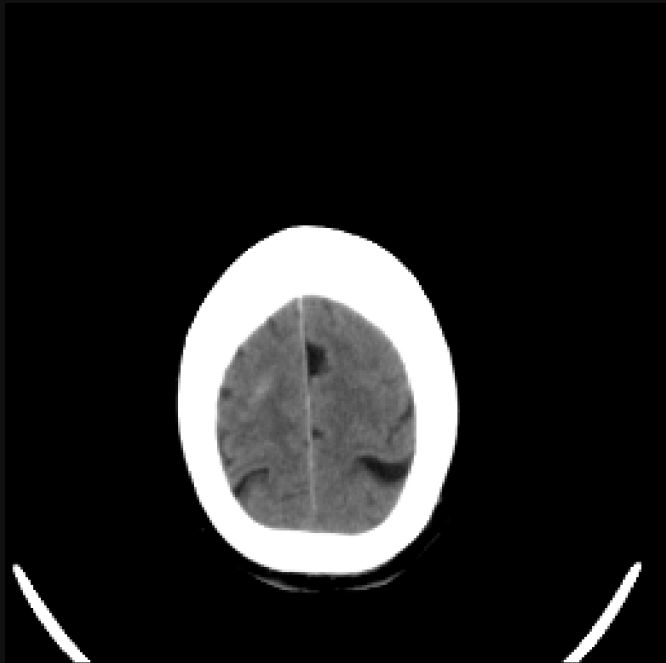

Axial (Center) Ground Truth



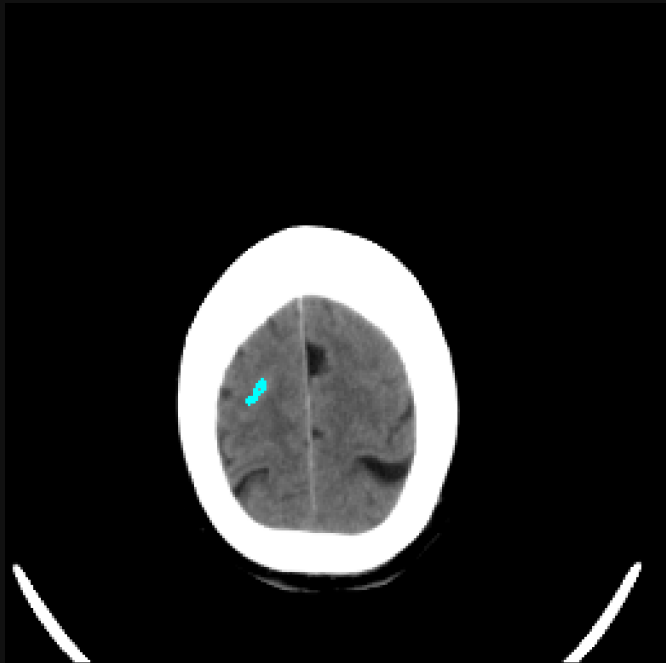

Axial (Center) Eval Composite



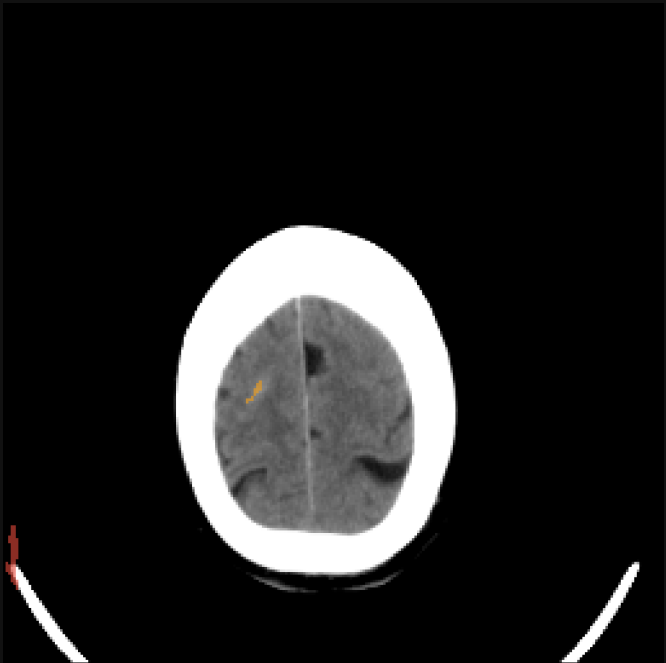

Axial (-3) Image



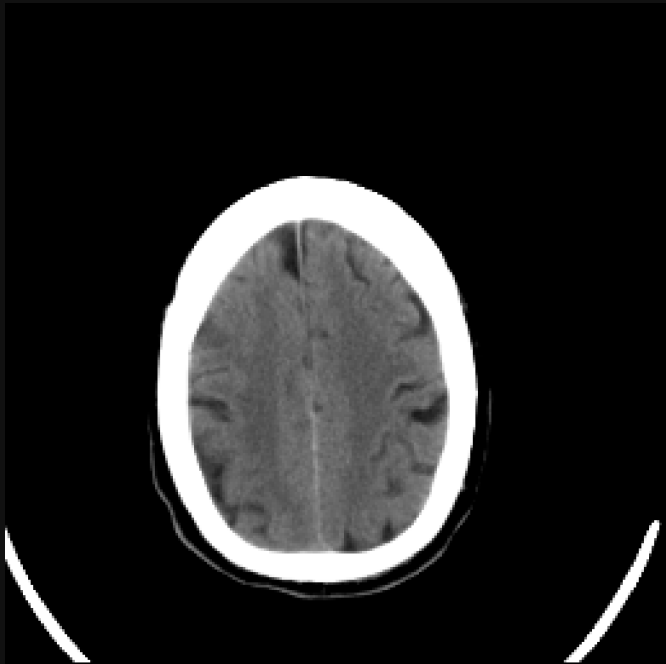

Axial (-3) Ground Truth



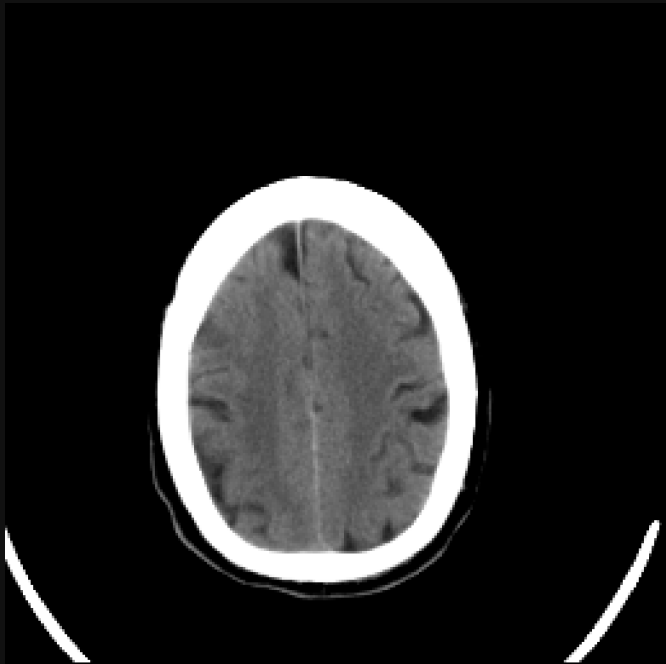

Axial (-3) Eval Composite

