Axial (+3) Image



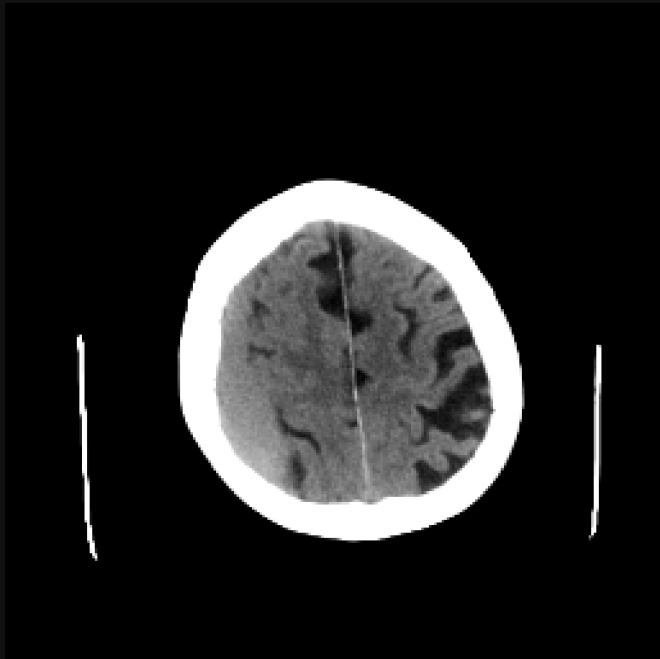

Axial (+3) Ground Truth



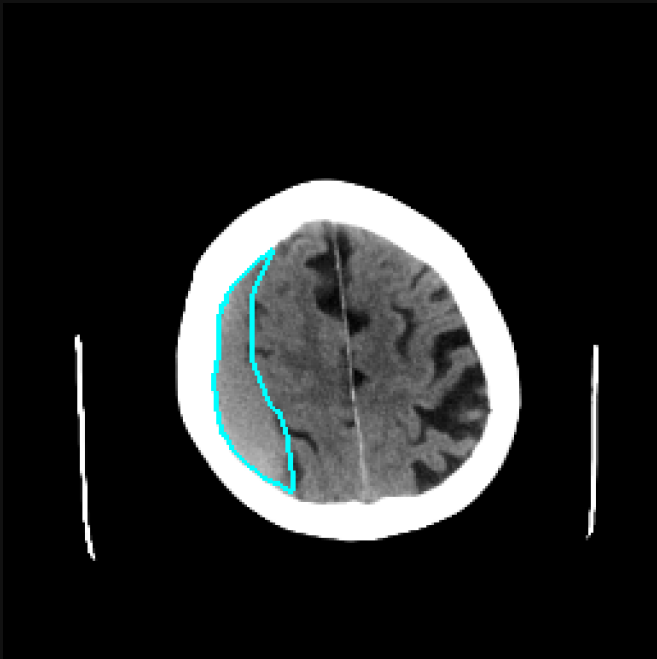

Axial (+3) Eval Composite



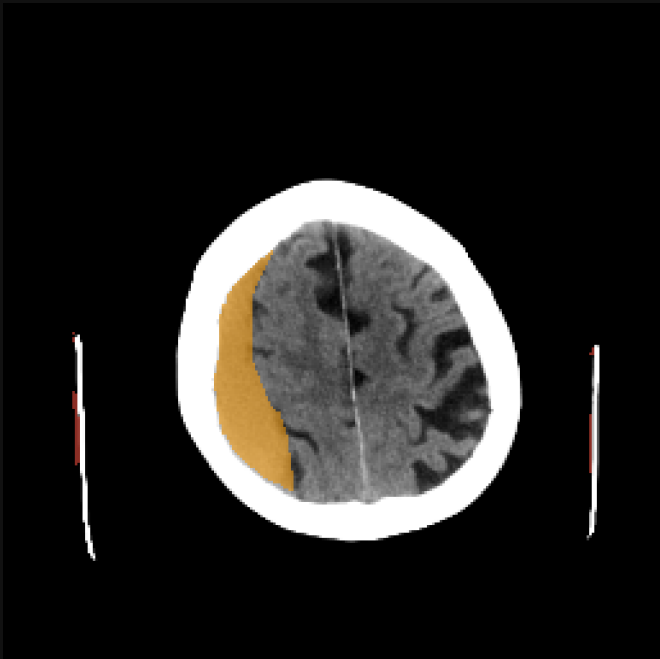

Patient: BHSD_0136
Dice: 0.0000 | IoU: 0.0000
Prec: 0.0000 | Rec: 0.0000 | Spec: 0.9993
TP:0 FP:2777 FN:11187 TN:4180340

GT Vol: 53.34 mL | Pred Vol: 13.24 mL
RVD: -75.2%
HD95: 119.19 mm | ASSD: 74.19 mm

Lesions GT/Pred: 3/13
Lesion Sens/Prec: 0.00/0.00

Optimal Thresh: 0.30 (Dice 0.0000)

Diagnosis:
Severe under-segmentation; missed significant hemorrhage volume.
Multi-focal case: Missed 3 of 3 distinct hemorrhage foci entirely, despite
detrimental pixel-level overlap on the detected ones. Boundary distance is
large (HD95=119.2mm), indicating localized regions of substantial
disagreement even where bulk overlap looks fine.

Legend:
True Positive
False Positive
False Negative
Ground Truth

Axial (Center) Image



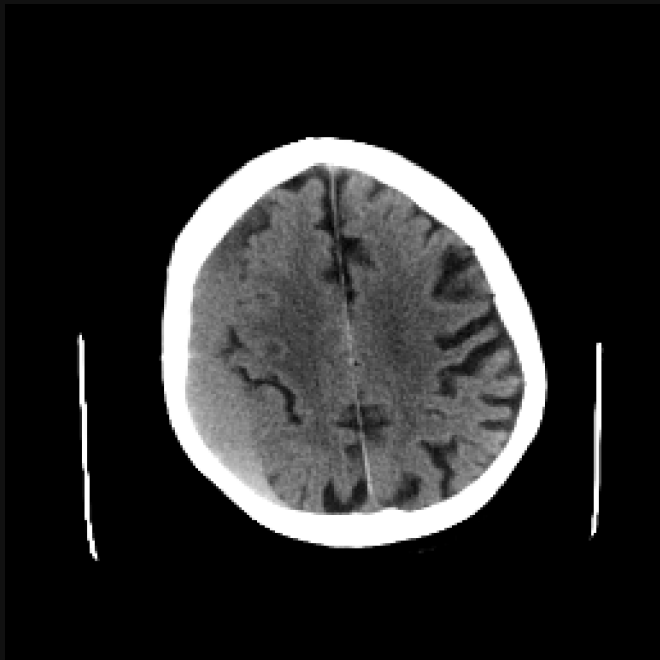

Axial (Center) Ground Truth



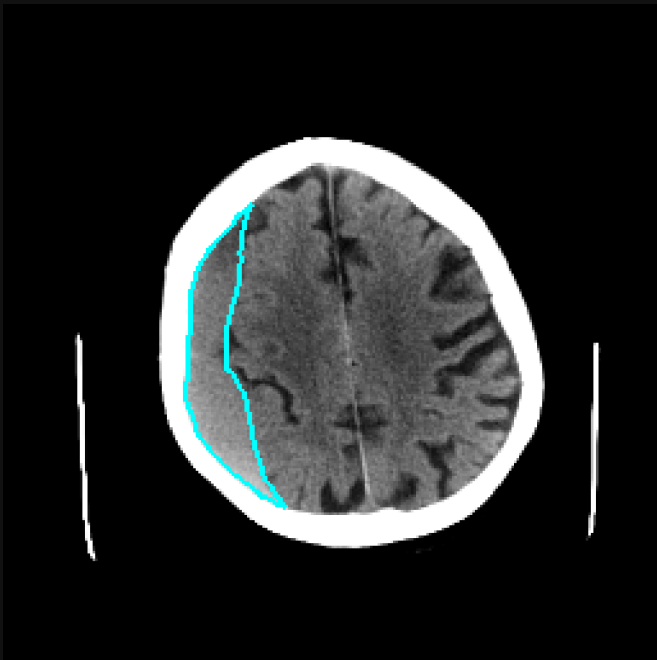

Axial (Center) Eval Composite



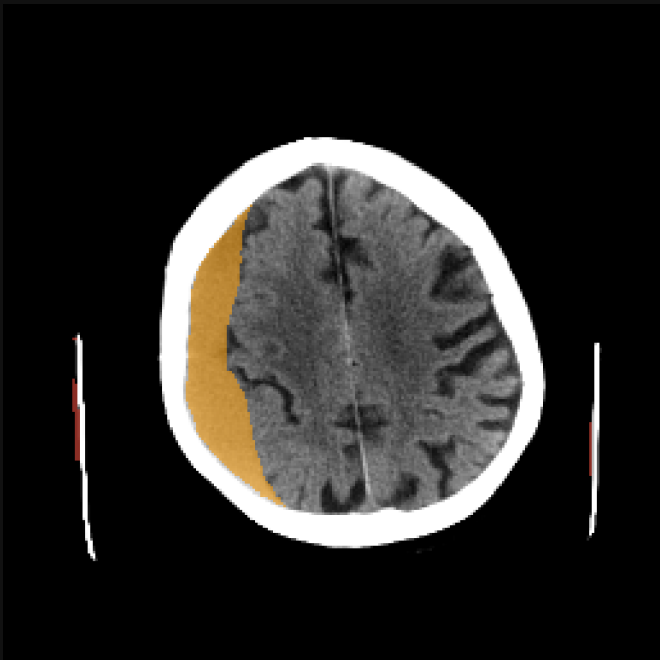

Axial (-3) Image



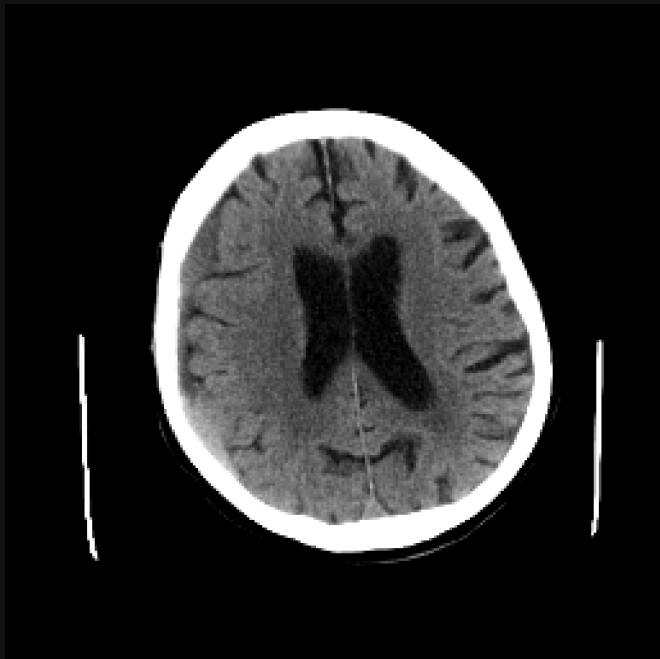

Axial (-3) Ground Truth



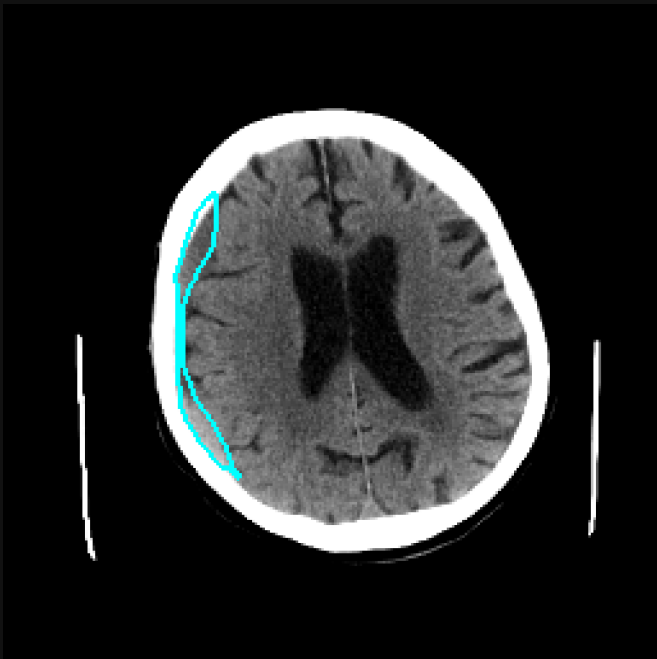

Axial (-3) Eval Composite

