Axial (+3) Image



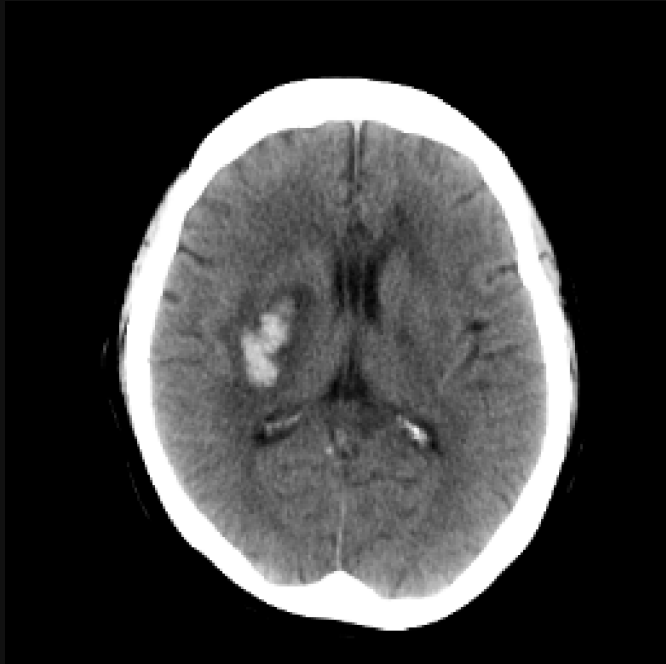

Axial (+3) Ground Truth



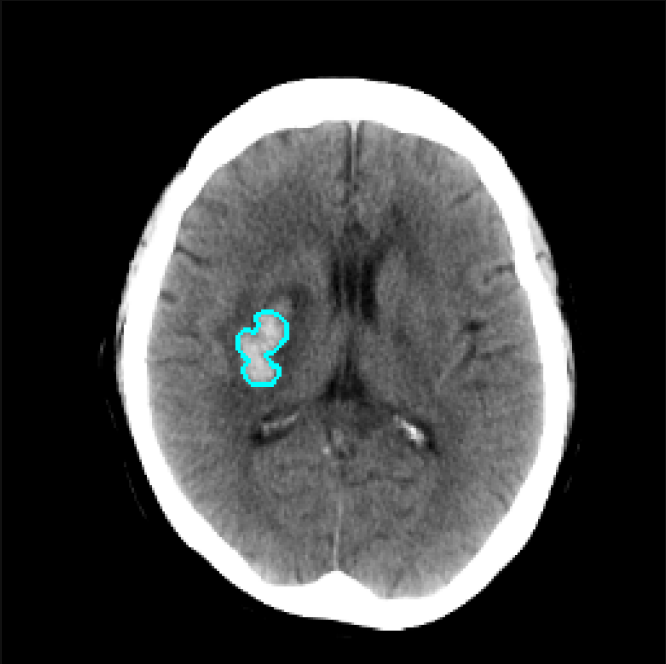

Axial (+3) Eval Composite



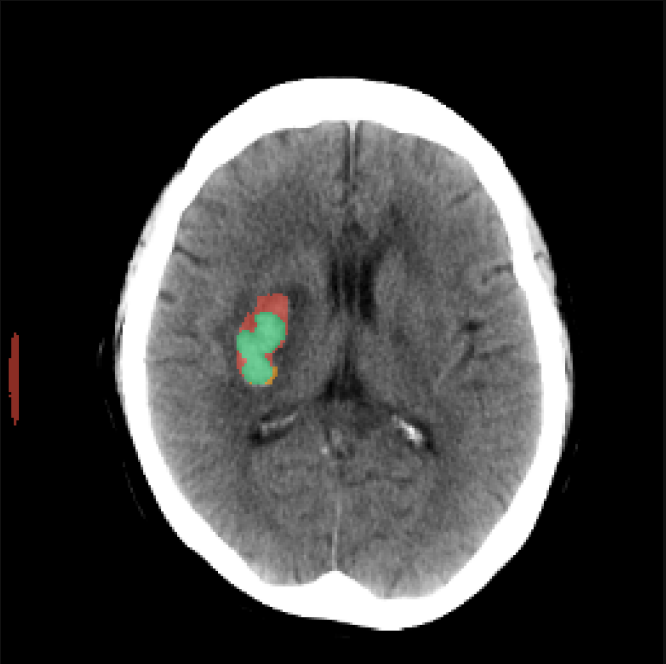

Patient: BHSD_0137
Dice: 0.4547 | IoU: 0.2943
Prec: 0.3110 | Rec: 0.8458 | Spec: 0.9985
TP:2797 FP:6198 FN:510 TN:4184799

GT Vol: 10.50 mL | Pred Vol: 28.56 mL
RVD: +172.0%
HD95: 114.95 mm | ASSD: 58.57 mm

Lesions GT/Pred: 1/3
Lesion Sens/Prec: 1.00/0.33

Optimal Thresh: 0.70 (Dice 0.5165)

Diagnosis:
Severe over-segmentation; spurious false-positive clusters present.
Boundary distance is large (HD95=114.9mm), indicating localized regions of poor boundary agreement even where bulk overlap looks fine.

True Positive
False Positive
False Negative
Ground Truth

Axial (Center) Image



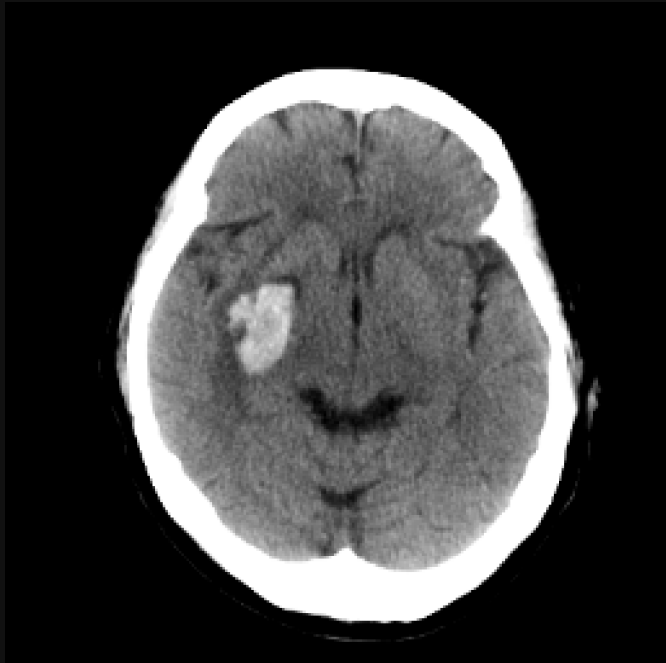

Axial (Center) Ground Truth



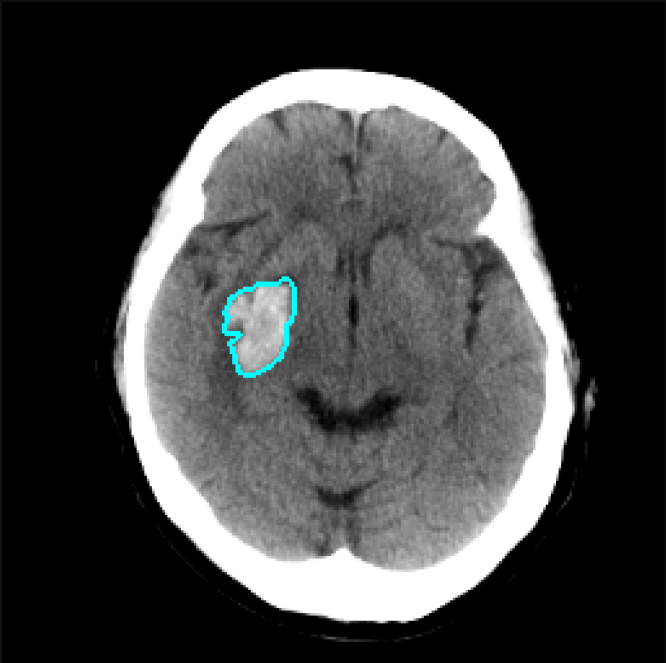

Axial (Center) Eval Composite



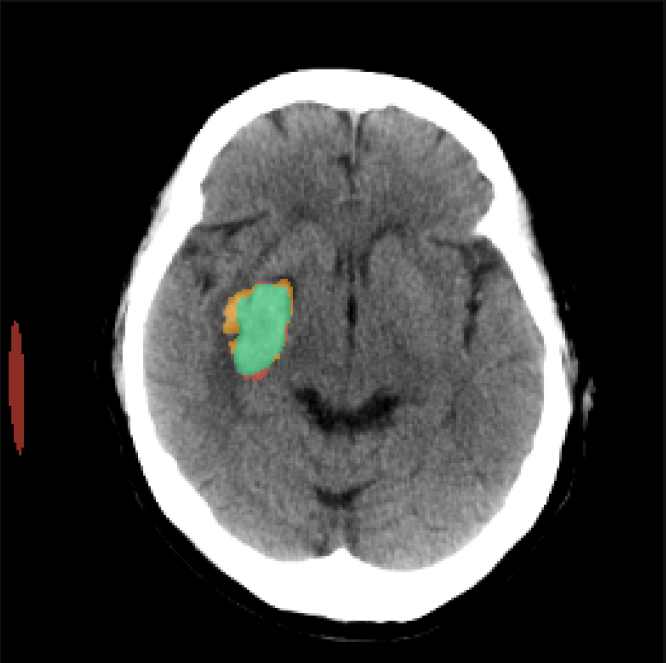

Axial (-3) Image



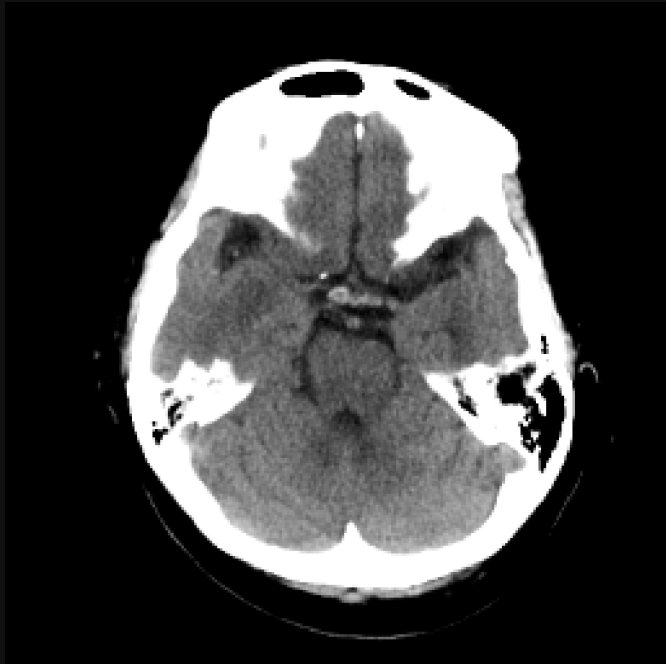

Axial (-3) Ground Truth



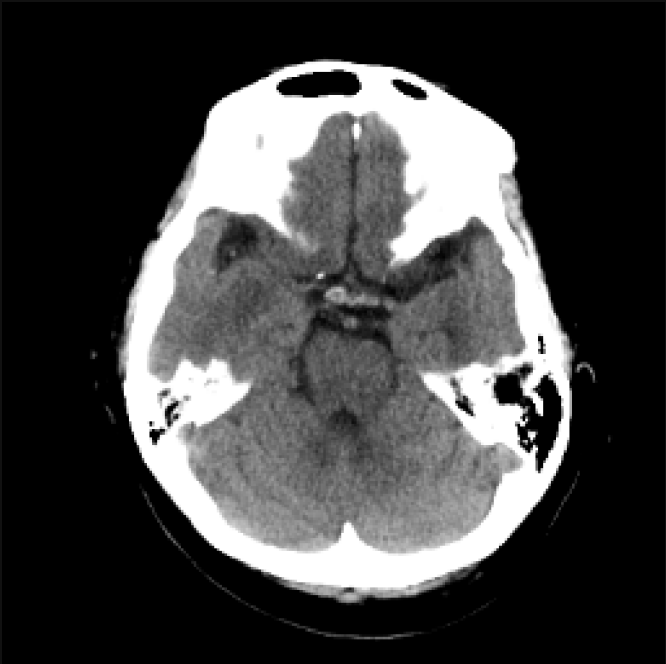

Axial (-3) Eval Composite

