Axial (+3) Image



Axial (+3) Ground Truth



Axial (+3) Eval Composite



Patient: BHSD_0138
Dice: 0.0000 | IoU: 0.0000
Prec: 0.0000 | Rec: 0.0000 | Spec: 0.9970
TP:0 FP:12714 FN:875 TN:4180715

GT Vol: 4.29 mL | Pred Vol: 62.33 mL
RVD: +1353.0%
HD95: 87.91 mm | ASSD: 64.04 mm

Lesions GT/Pred: 4/3
Lesion Sens/Prec: 0.00/0.00

Optimal Thresh: 0.30 (Dice 0.0000)

Diagnosis:
Severe over-segmentation; spurious false-positive clusters present.
True Positive
False Positive
False Negative
Ground Truth

Multi-focal case: missed 4 of 4 distinct hemorrhage foci entirely, despite decent pixel-level overlap on the detected ones. Boundary distance is large (HD95=87.9mm), indicating localized regions of substantial disagreement even where bulk overlap looks fine.

Ground Truth

Axial (Center) Image



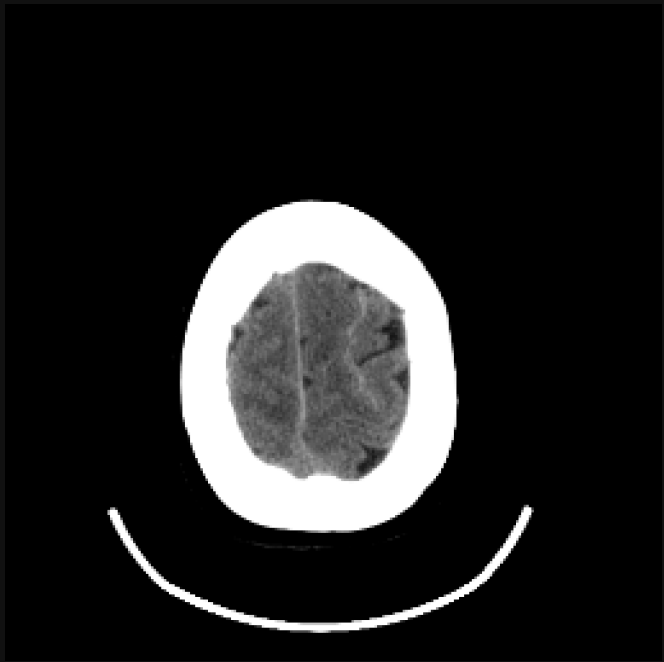

Axial (Center) Ground Truth



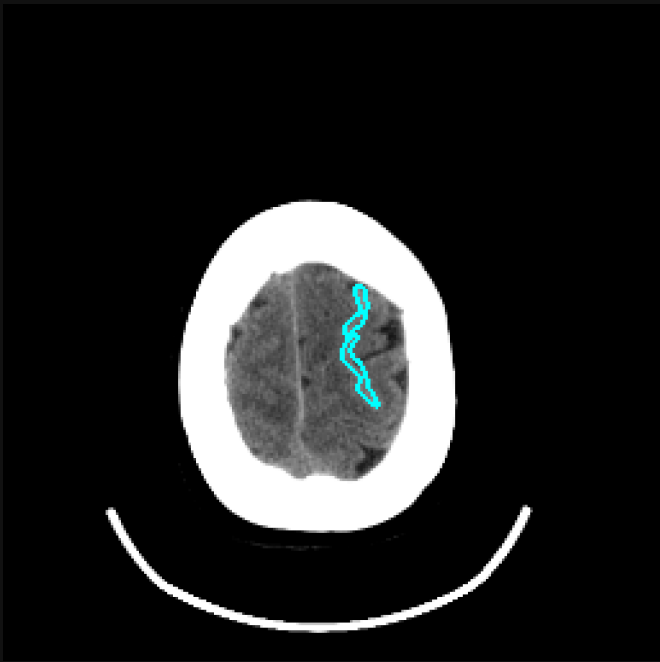

Axial (Center) Eval Composite



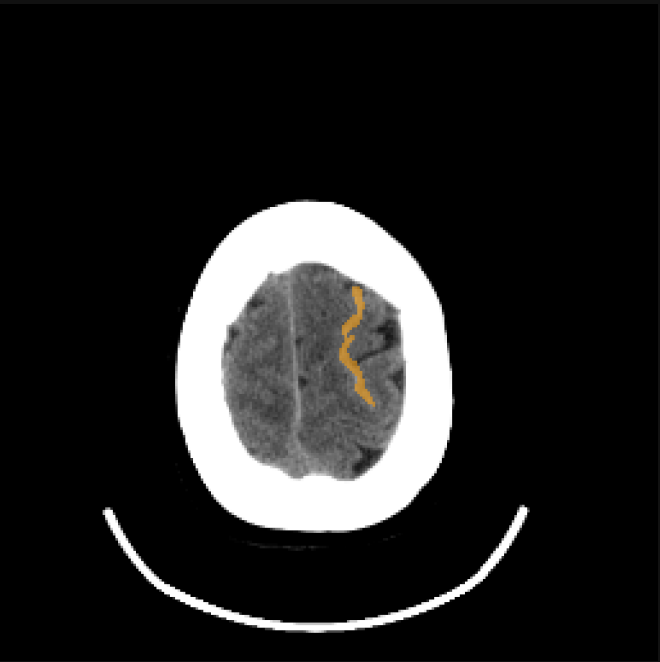

Axial (-3) Image



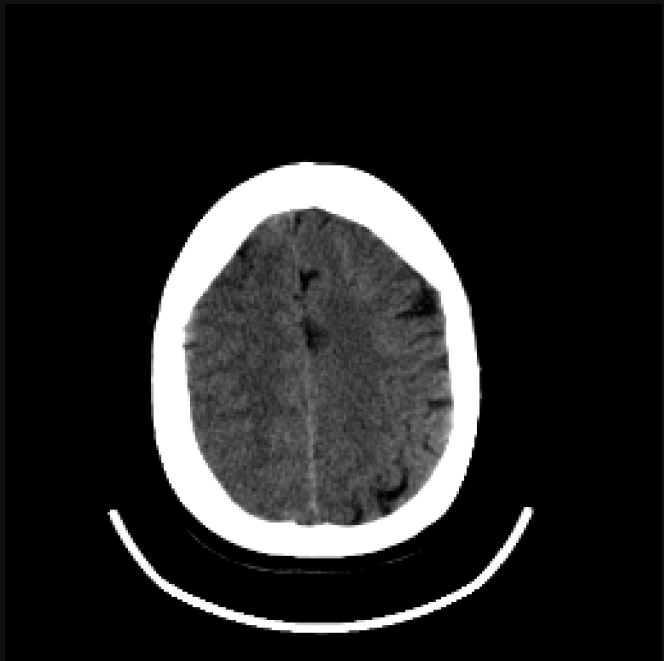

Axial (-3) Ground Truth



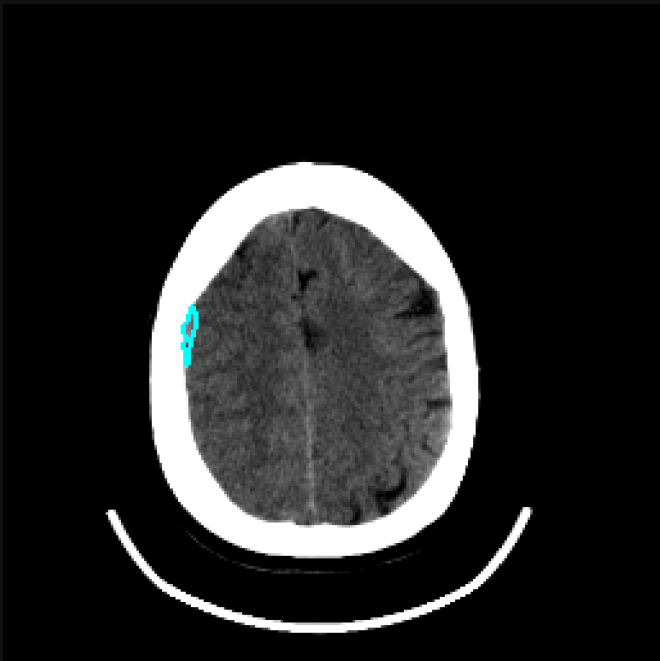

Axial (-3) Eval Composite

