Axial (+3) Image



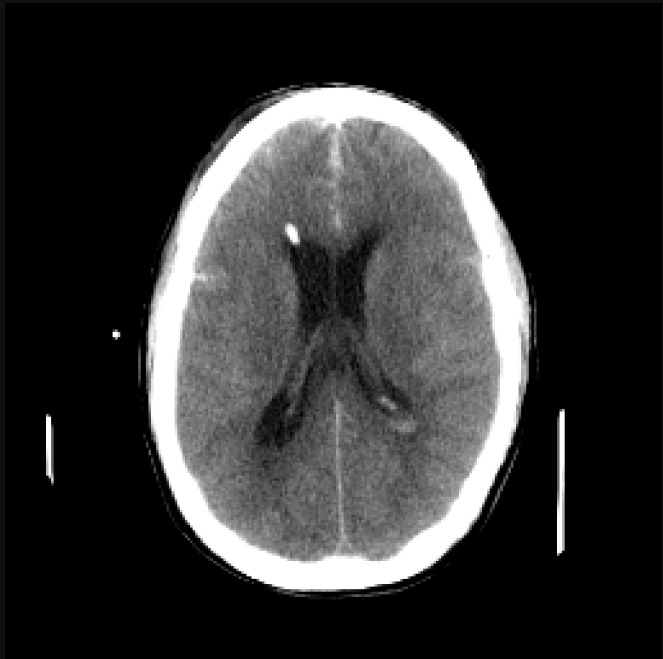

Axial (+3) Ground Truth



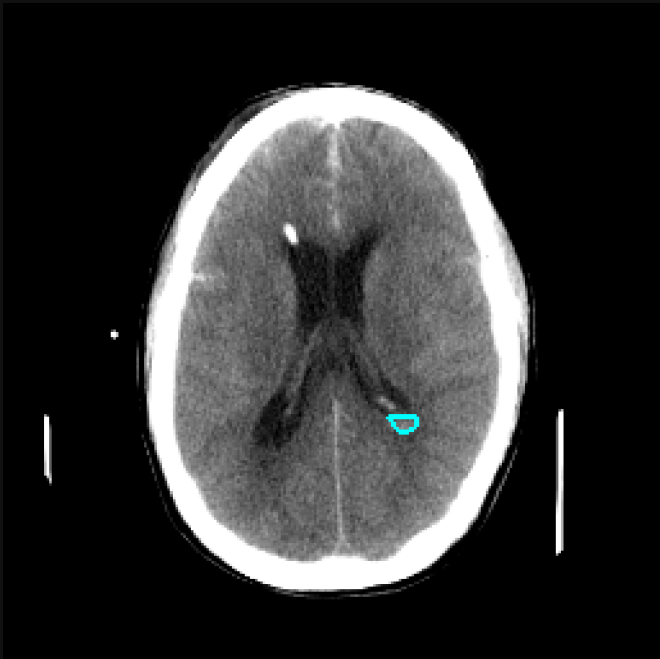

Axial (+3) Eval Composite



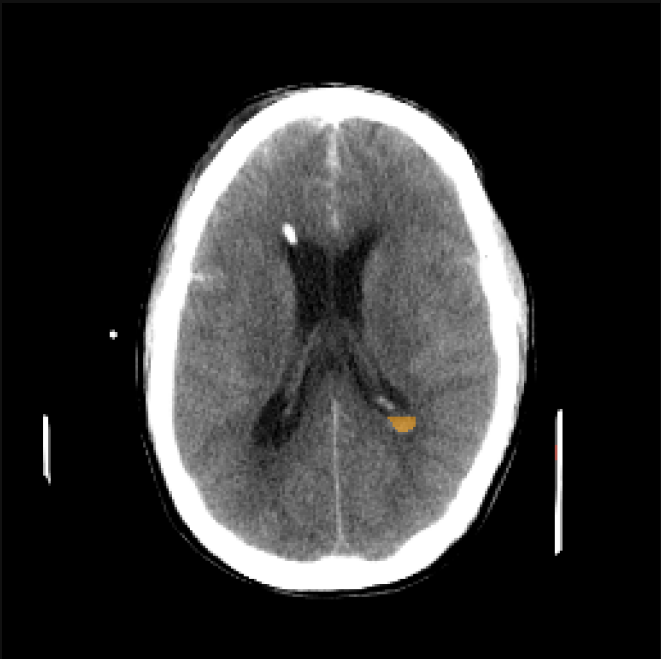

Patient: BHSD_0139
Dice: 0.0000 | IoU: 0.0000
Prec: 0.0000 | Rec: 0.0000 | Spec: 0.9999
TP:0 FP:415 FN:3763 TN:4190126

GT Vol: 17.94 mL | Pred Vol: 1.98 mL
RVD: -89.0%
HD95: 108.25 mm | ASSD: 59.24 mm

Lesions GT/Pred: 10/7
Lesion Sens/Prec: 0.00/0.00

Optimal Thresh: 0.30 (Dice 0.0000)

Diagnosis:
Severe under-segmentation; missed significant hemorrhage volume.
Multi-focal case: missed 10 of 10 distinct hemorrhage foci entirely, despite
distant false positive overlap on the detected ones. Boundary distance is large
(HD95=108.3mm), indicating localized regions of substantial disagreement
even where bulk overlap looks fine.

Legend:
True Positive
False Positive
False Negative
Ground Truth

Axial (Center) Image



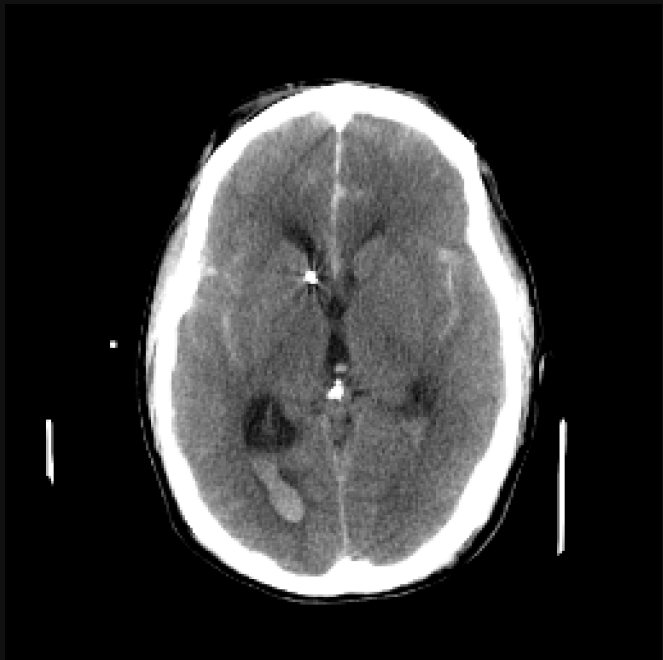

Axial (Center) Ground Truth



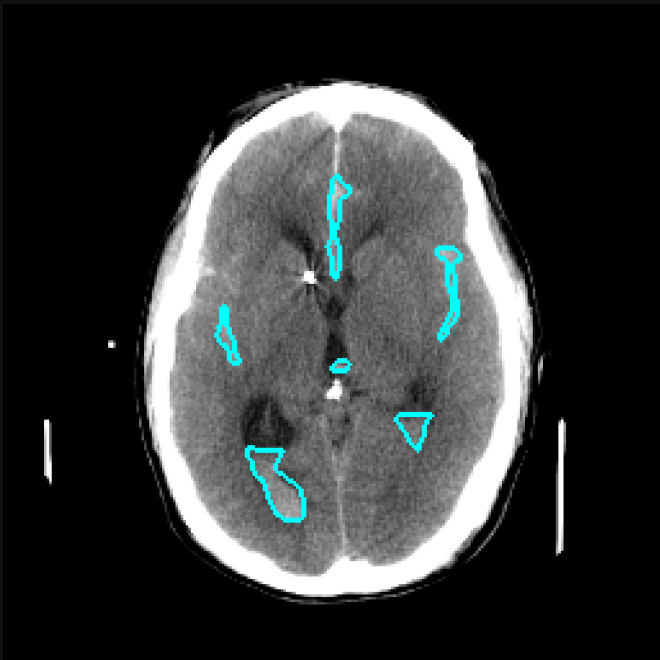

Axial (Center) Eval Composite



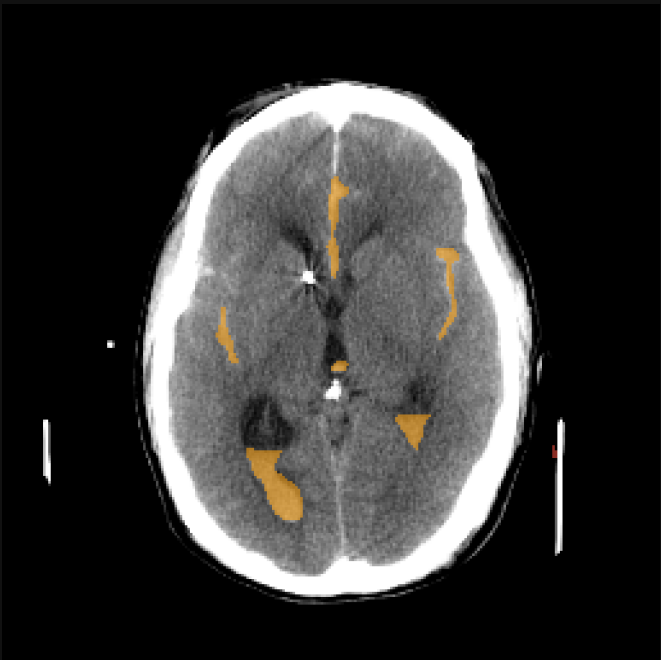

Axial (-3) Image



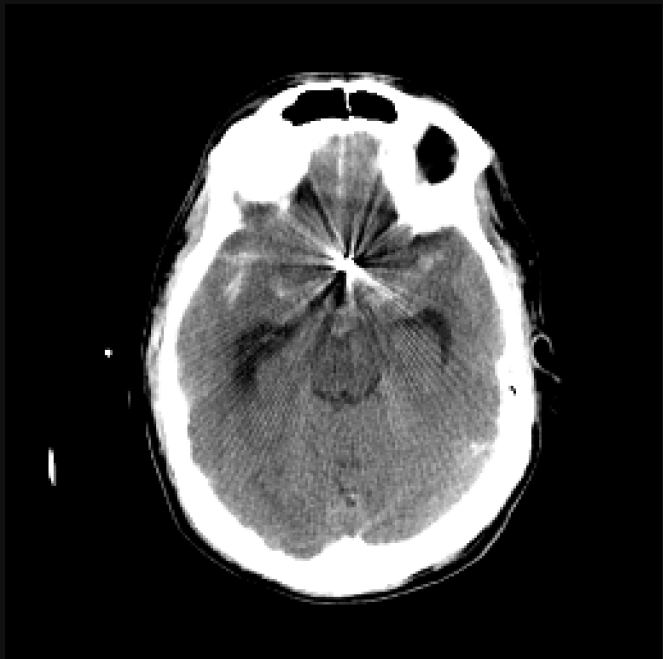

Axial (-3) Ground Truth



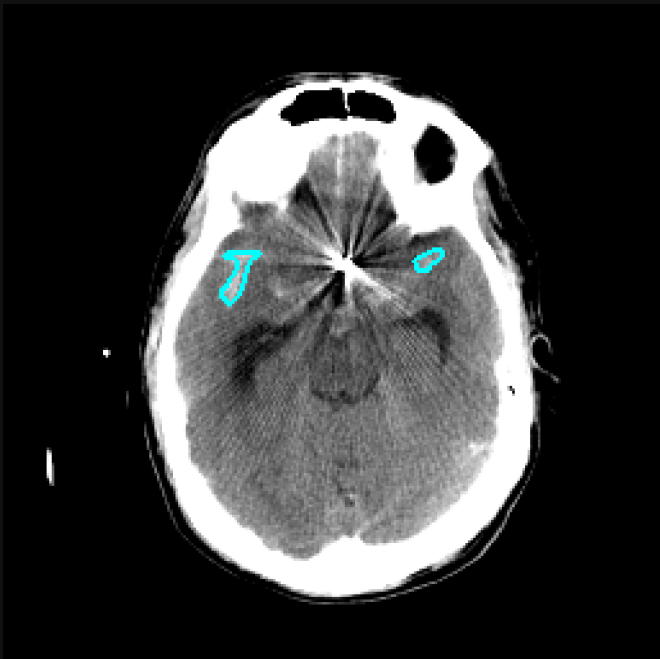

Axial (-3) Eval Composite

