

Axial (+3) Image



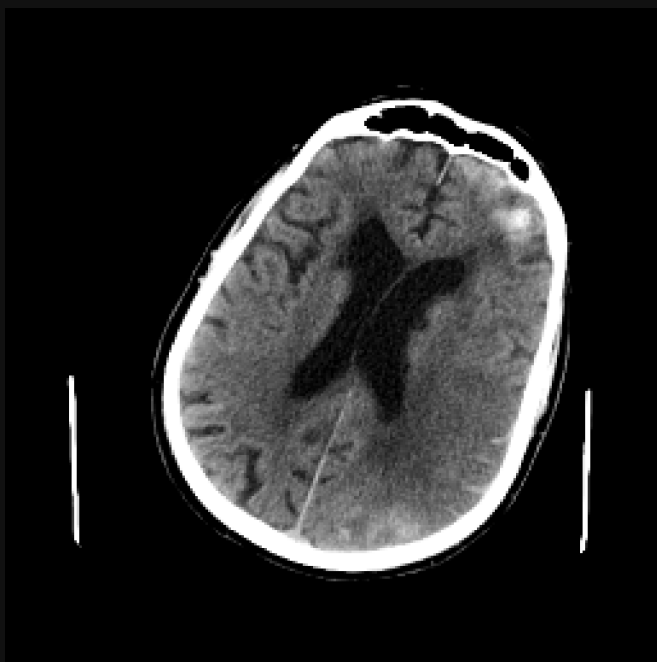

Axial (+3) Ground Truth



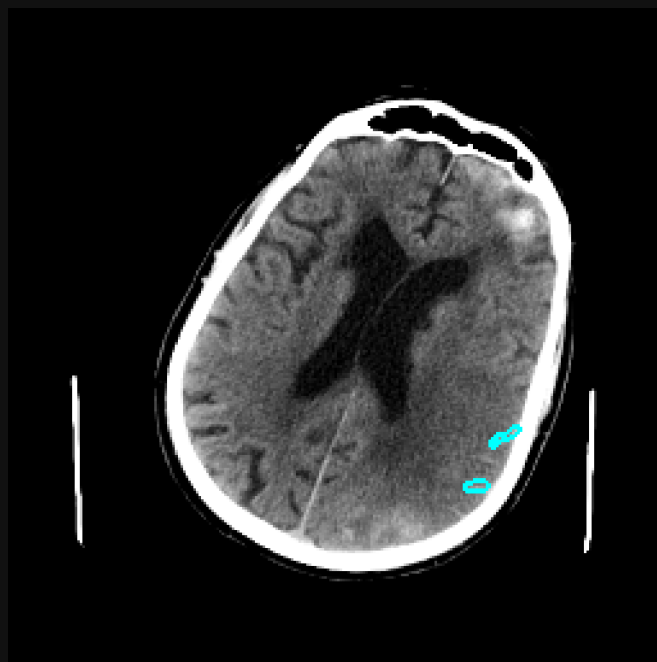

Axial (+3) Eval Composite



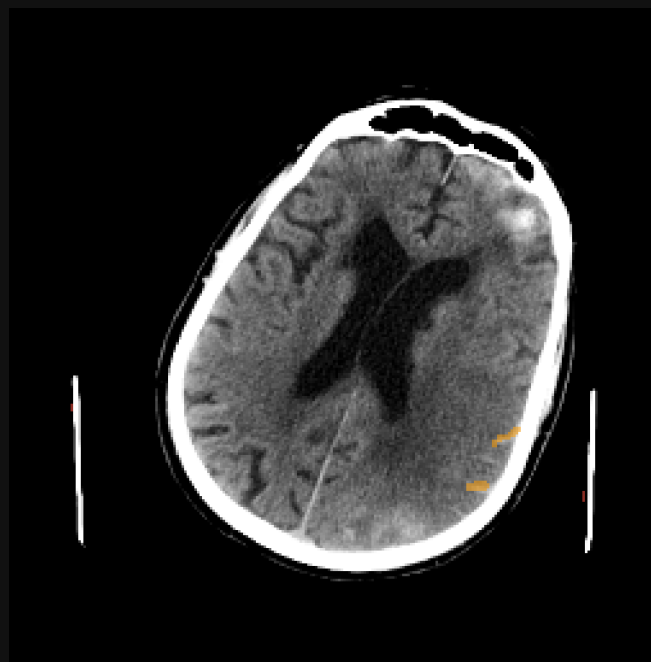

Patient: BHSD_0142
Dice: 0.0385 | IoU: 0.0196
Prec: 0.0333 | Rec: 0.0456 | Spec: 0.9996
TP:59 FP:1714 FN:1236 TN:4191295

GT Vol: 6.18 mL | Pred Vol: 8.45 mL
RVD: +36.9%
HD95: 85.42 mm | ASSD: 57.87 mm

Lesions GT/Pred: 9/7
Lesion Sens/Prec: 0.11/0.14

Optimal Thresh: 0.30 (Dice 0.0426)

Diagnosis:
Severe over-segmentation; spurious false-positive clusters present.
Model for FUPD missed 8 of 9 distinct hemorrhage foci entirely, despite
detractive level of overlap on the detected ones. Boundary distance is
large (HD95 = 85.4mm), indicating localized regions of substantial
disagreement even where bulk overlap looks fine.

Axial (Center) Image



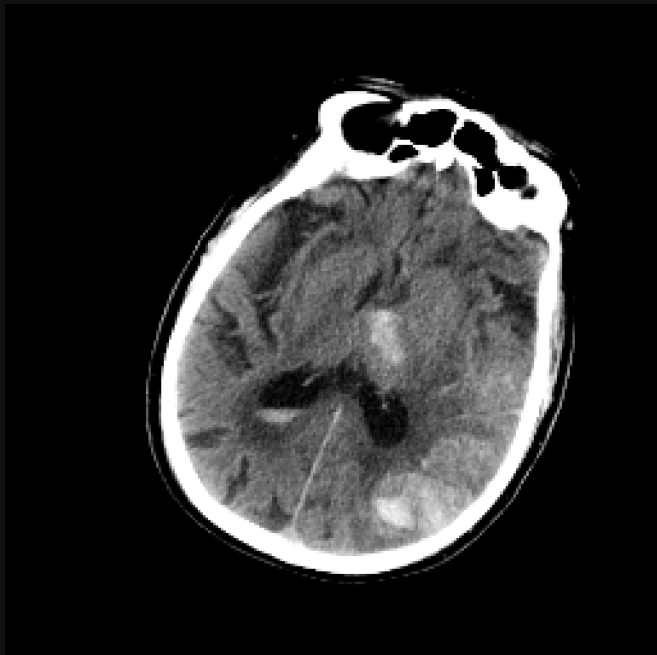

Axial (Center) Ground Truth



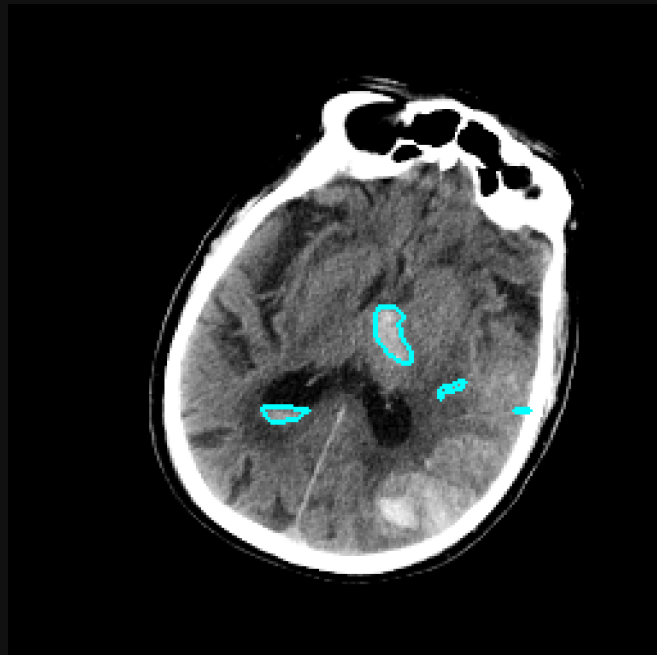

Axial (Center) Eval Composite



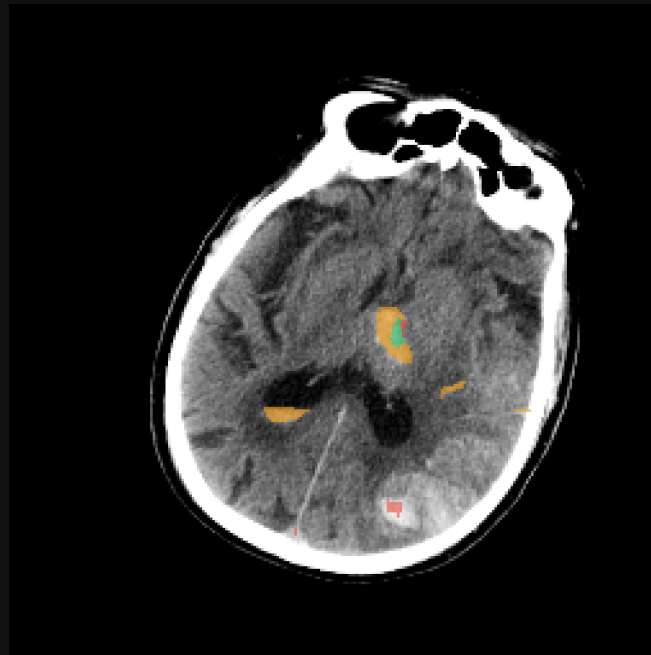

Axial (-3) Image



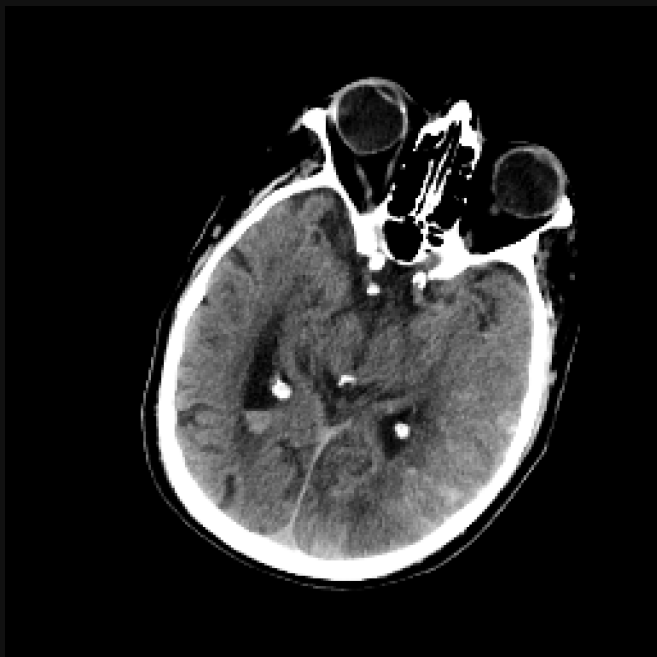

Axial (-3) Ground Truth



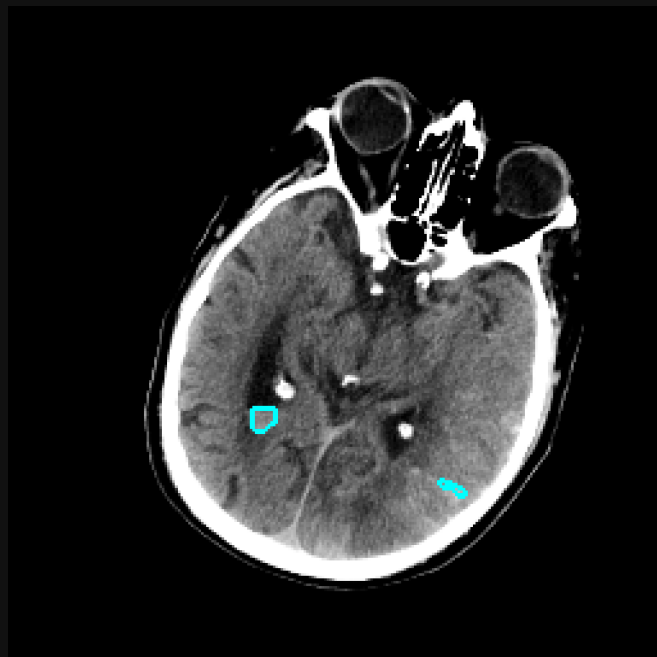

Axial (-3) Eval Composite

