Axial (+3) Image



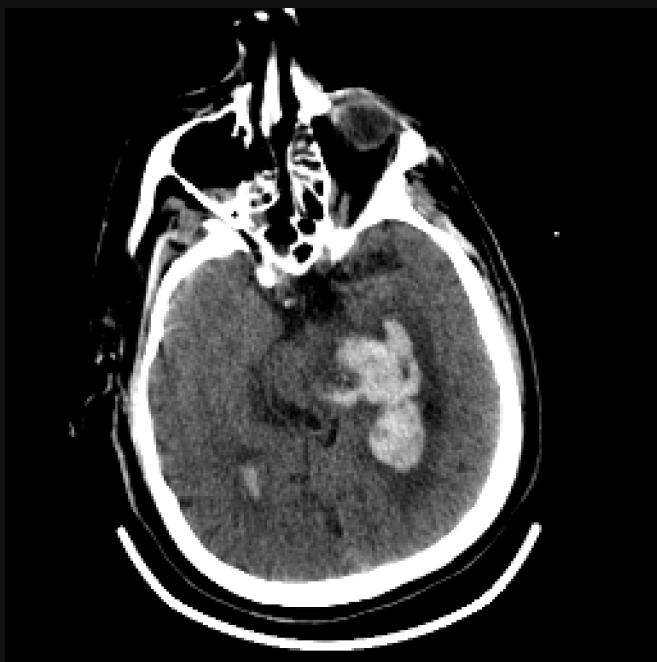

Axial (+3) Ground Truth



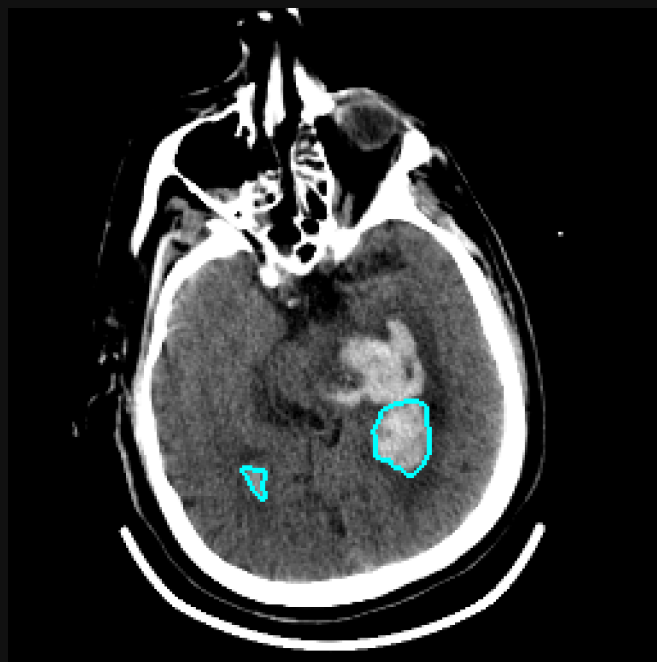

### Axial (+3) Eval Composite



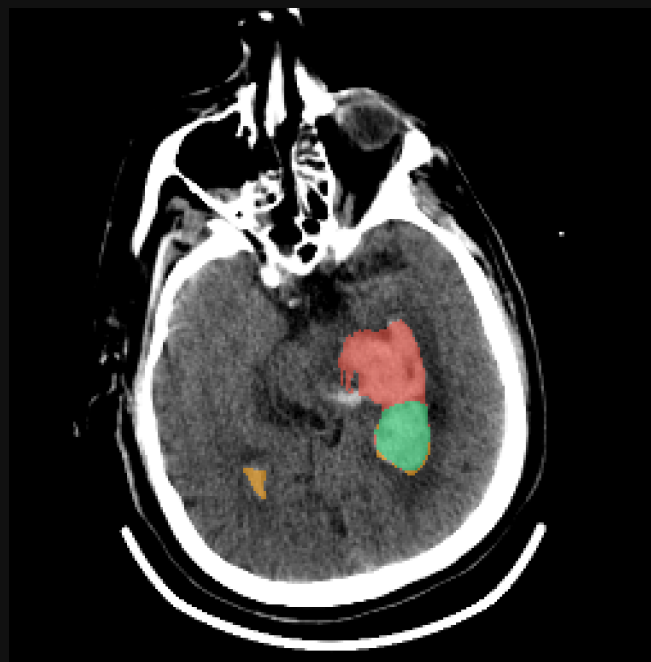

Patient: BHSD\_0143  
Dice: 0.3729 | IoU: 0.2292  
Prec: 0.2529 | Rec: 0.7092 | Spec: 0.9975  
TP:3516 FP:10385 FN:1442 TN:4178961

GT Vol: 24.31 mL | Pred Vol: 68.15 mL  
RVD: +180.4%  
HD95: 49.91 mm | ASSD: 7.20 mm

Lesions GT/Pred: 7/3  
Lesion Sens/Prec: 0.29/0.50

Optimal Thresh: 0.70 (Dice 0.3772)

Diagnosis:  
Severe over-segmentation; spurious false-positive clusters present.  
Main focus: missed 5 of 7 distinct hemorrhage foci entirely, despite  
central pixel-level overlap on the detected ones. Boundary distance is  
large (HD95 = 49.9mm), indicating localized regions of substantial  
disagreement even where bulk overlap looks fine.

Axial (Center) Image



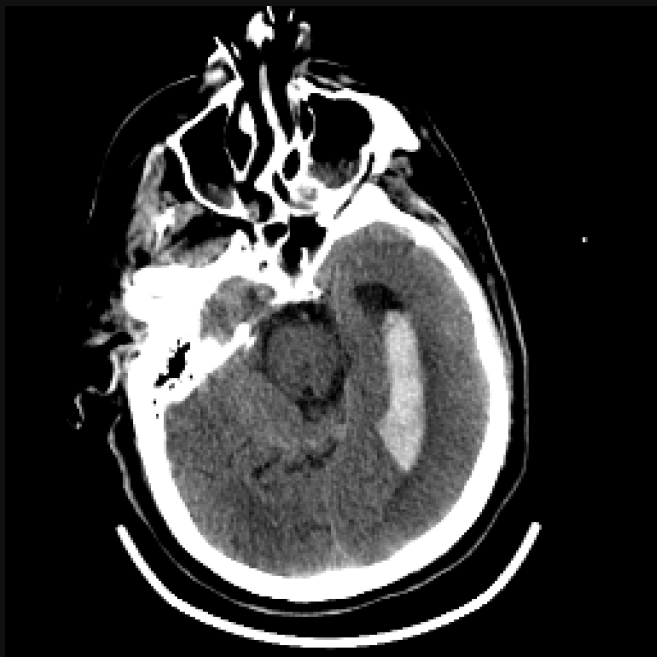

### Axial (Center) Ground Truth



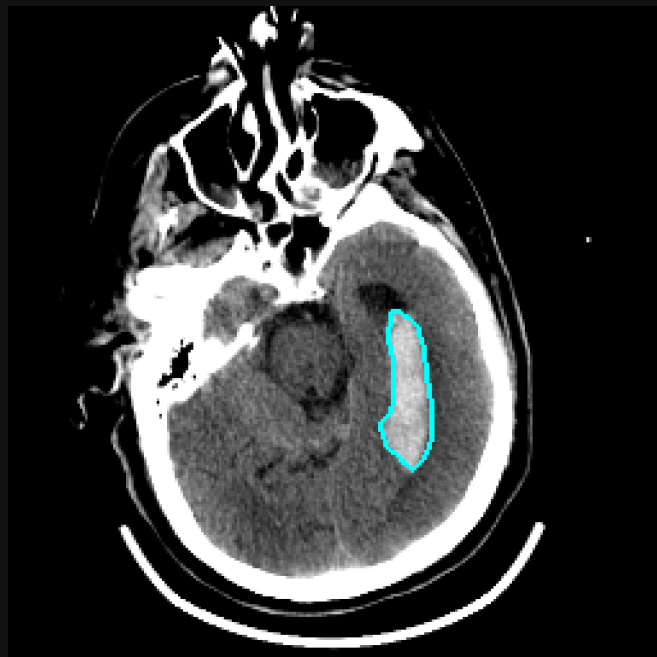

### Axial (Center) Eval Composite



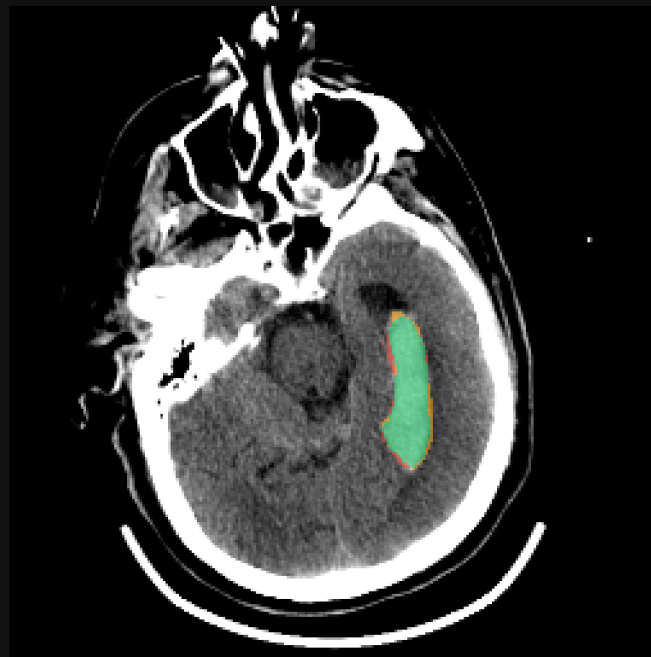

Axial (-3) Image



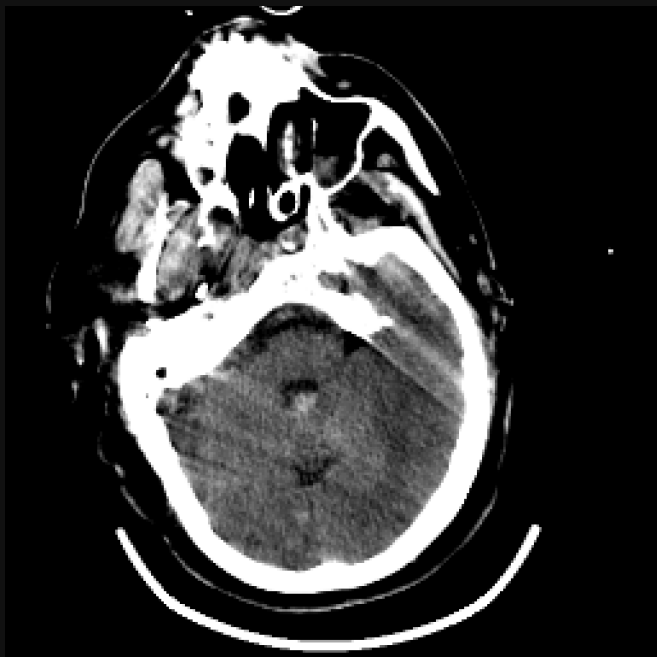

Axial (-3) Ground Truth



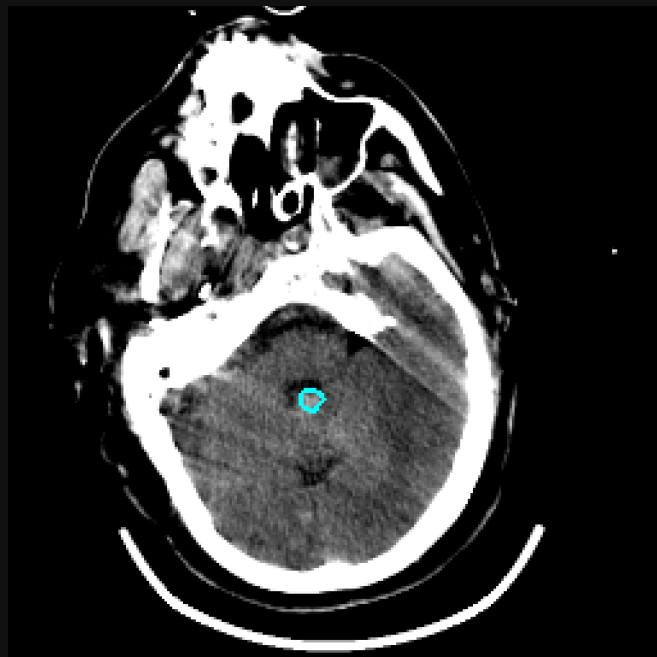

### Axial (-3) Eval Composite

