

Axial (+3) Image



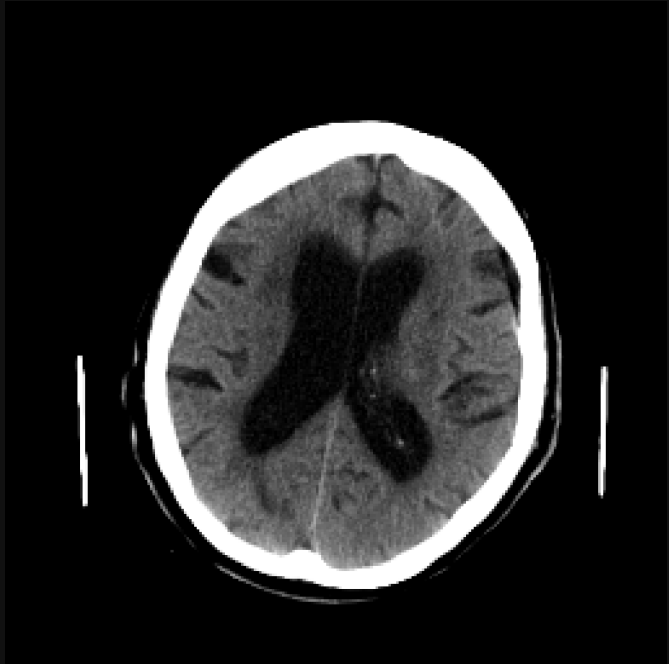

Axial (+3) Ground Truth



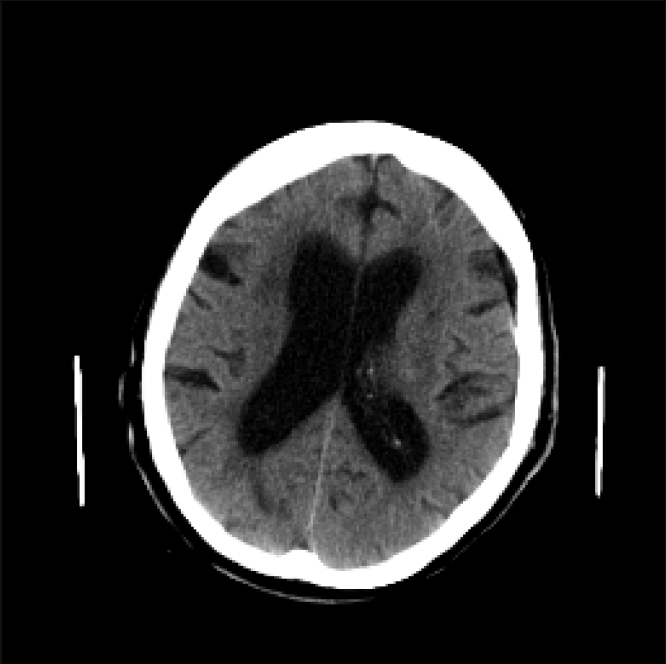

Axial (+3) Eval Composite



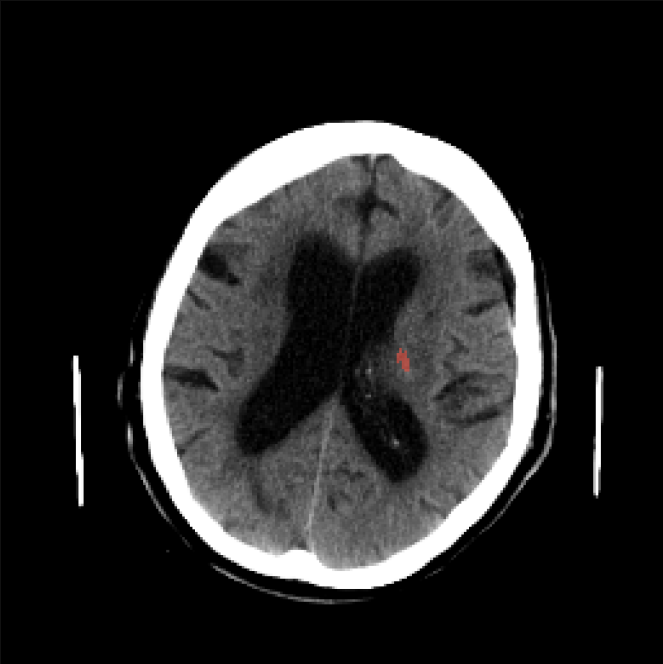

Patient: BHSD_0144
Dice: 0.1786 | IoU: 0.0981
Prec: 0.1029 | Rec: 0.6776 | Spec: 0.9993
TP:330 FP:2878 FN:157 TN:4190939

GT Vol: 2.32 mL | Pred Vol: 15.30 mL
RVD: +558.7%
HD95: 136.77 mm | ASSD: 65.24 mm

Lesions GT/Pred: 1/10
Lesion Sens/Prec: 1.00/0.10

Optimal Thresh: 0.70 (Dice 0.2152)

Diagnosis:
Severe over-segmentation; spurious false-positive clusters present.
Boundary distance is large (HD95=136.8mm), indicating localized regions of poor boundary agreement even where bulk overlap looks fine.

- False Positive
- False Negative
- Ground Truth

Axial (Center) Image



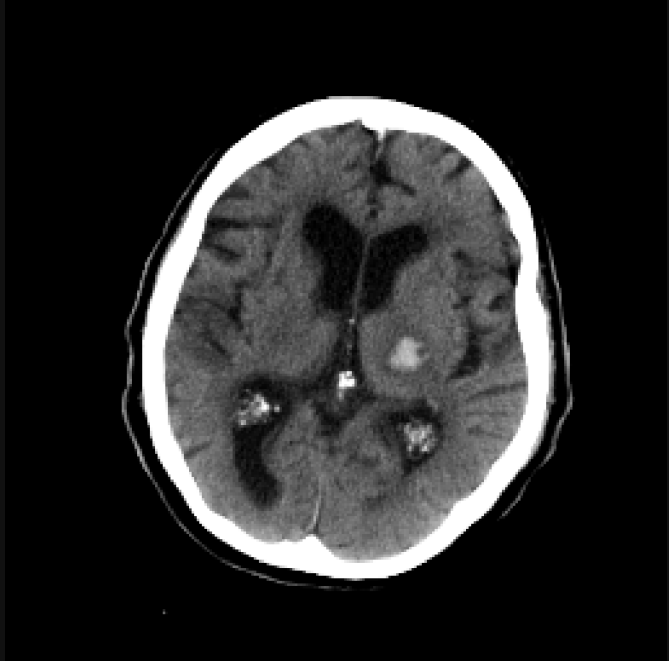

Axial (Center) Ground Truth



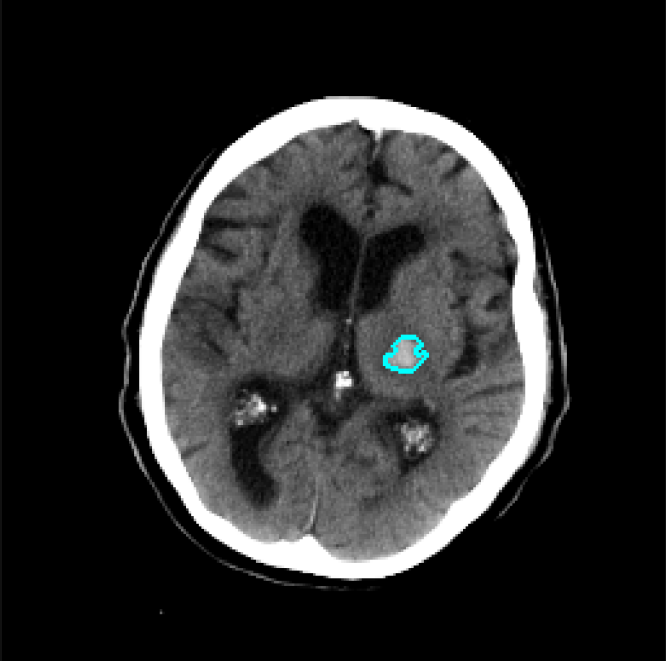

Axial (Center) Eval Composite



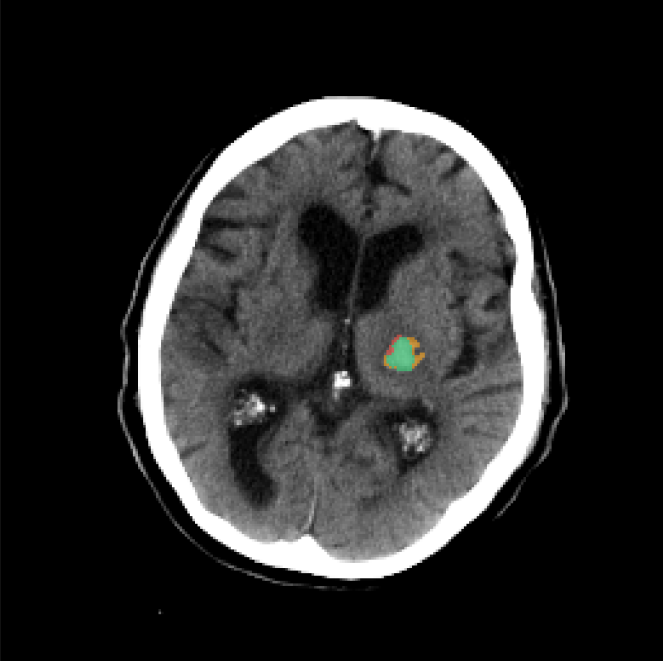

Axial (-3) Image



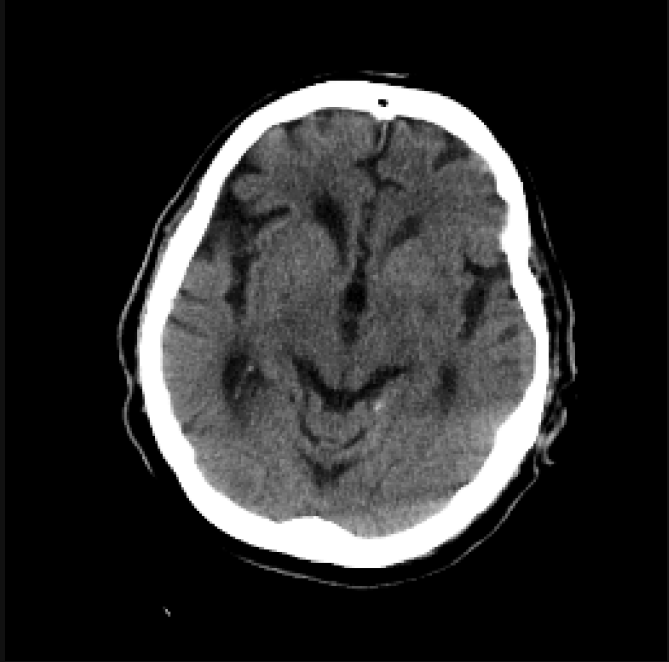

Axial (-3) Ground Truth



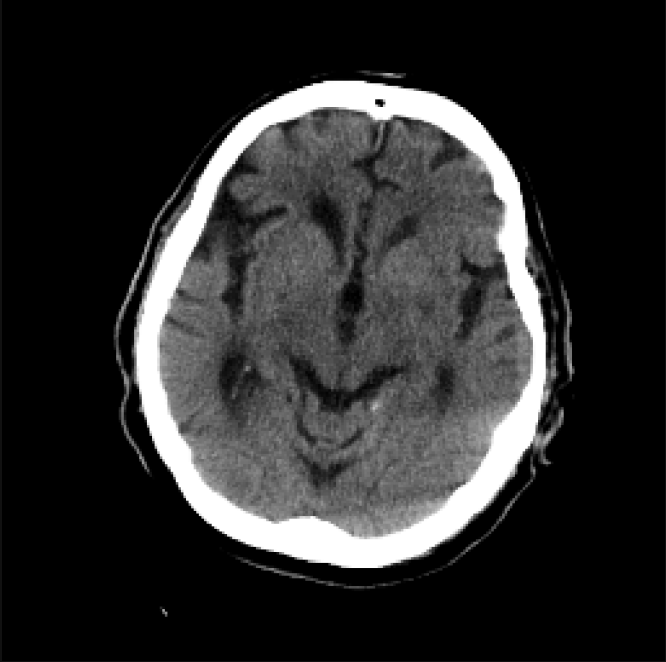

Axial (-3) Eval Composite

