Axial (+3) Image



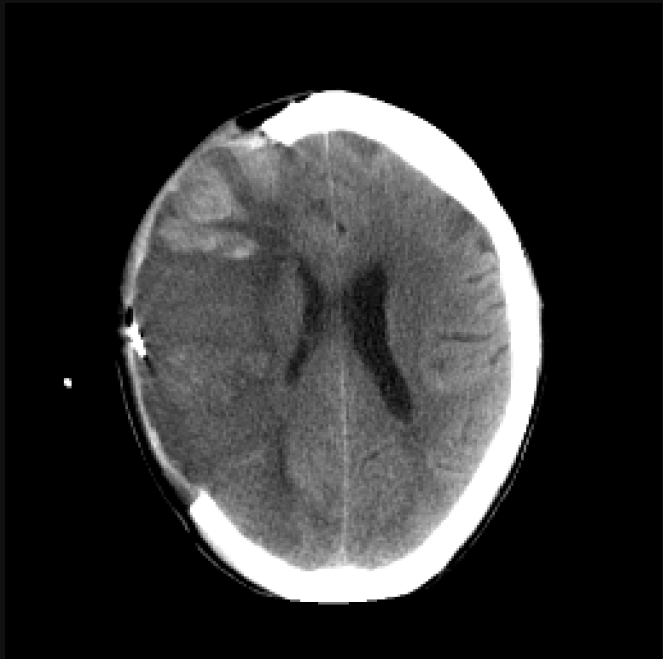

Axial (+3) Ground Truth



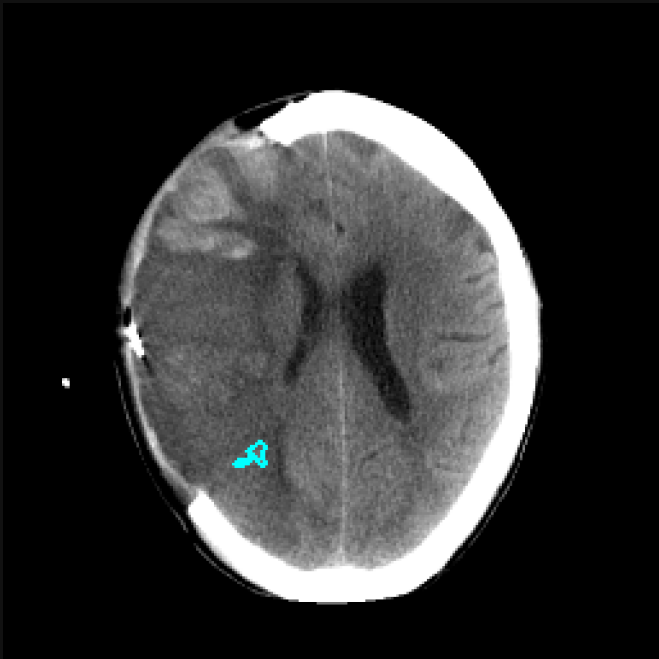

Axial (+3) Eval Composite



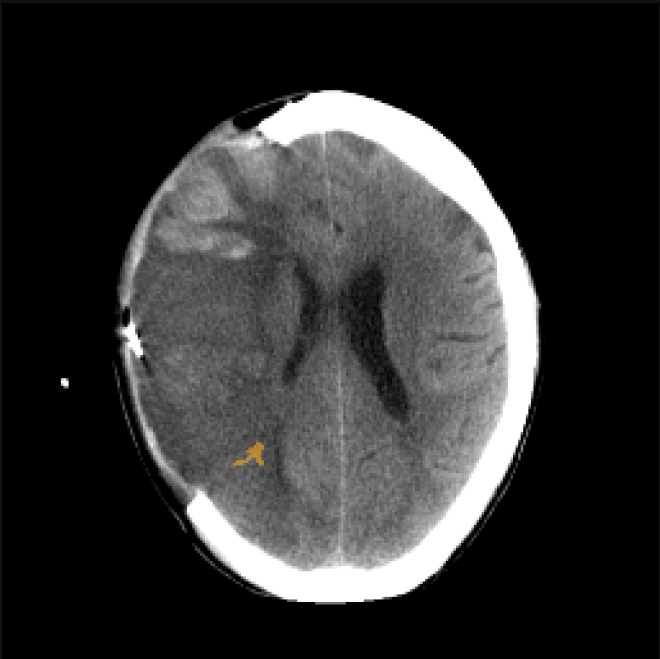

Patient: BHSD_0145
Dice: 0.0000 | IoU: 0.0000
Prec: 0.0000 | Rec: 0.0000 | Spec: 0.9998
TP:0 FP:789 FN:1372 TN:4192143

GT Vol: 6.54 mL | Pred Vol: 3.76 mL
RVD: -42.5%
HD95: 71.84 mm | ASSD: 35.04 mm

Lesions GT/Pred: 15/12
Lesion Sens/Prec: 0.00/0.00

Optimal Thresh: 0.30 (Dice 0.0000)

Diagnosis:
Severe under-segmentation; missed significant hemorrhage volume.
Multi-focal case: missed 15 of 15 distinct hemorrhage foci entirely, despite
countable overlap on the detected ones. Boundary distance is large
(HD95=71.8mm), indicating localized regions of substantial disagreement
even where bulk overlap looks fine.

Legend:
True Positive
False Positive
False Negative
Ground Truth

Axial (Center) Image



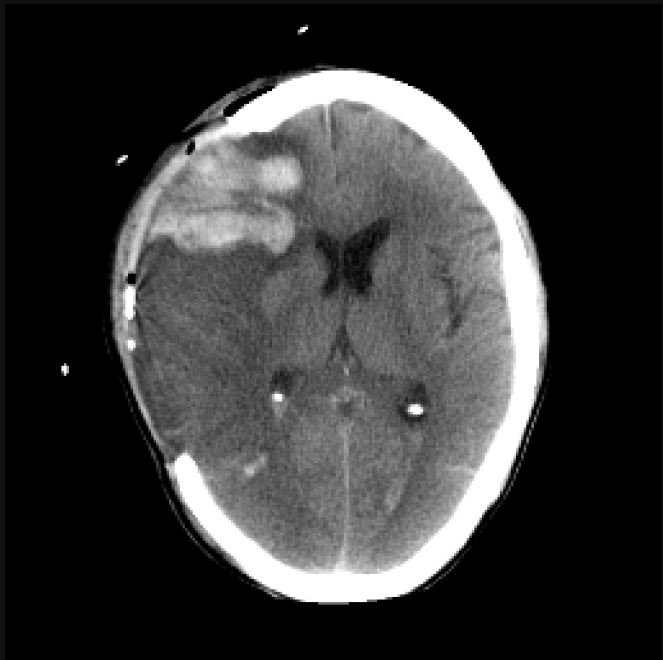

Axial (Center) Ground Truth



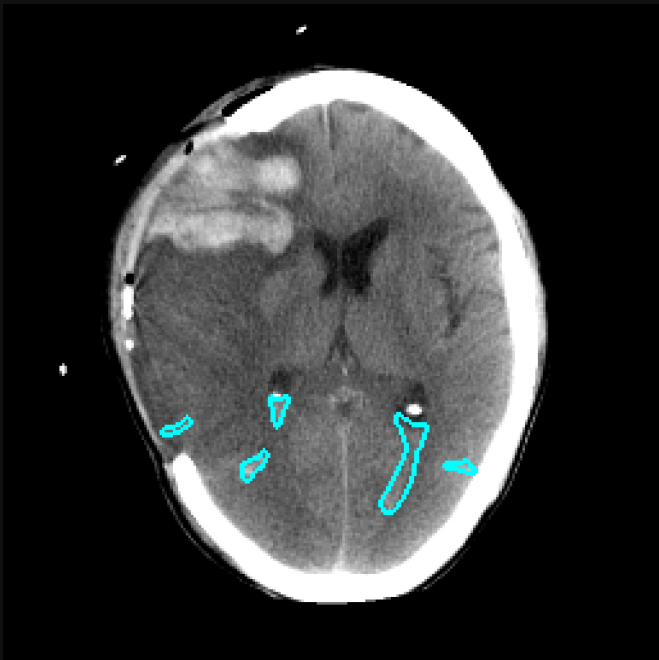

Axial (Center) Eval Composite



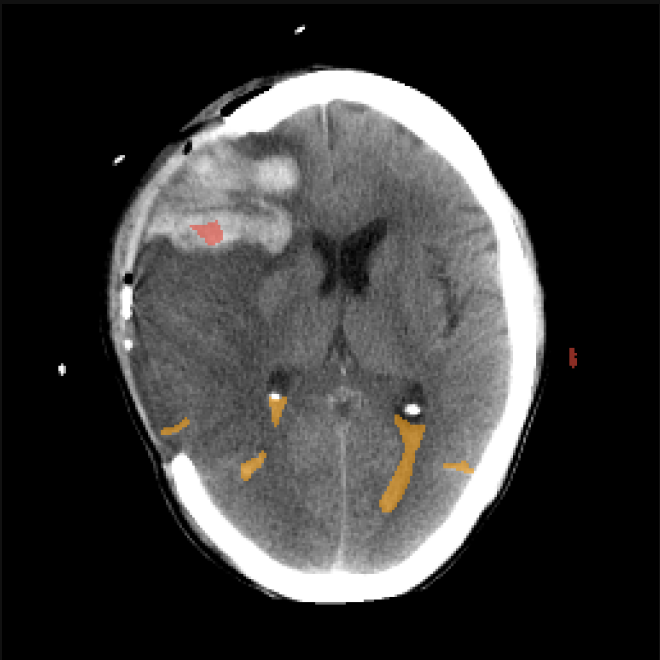

Axial (-3) Image



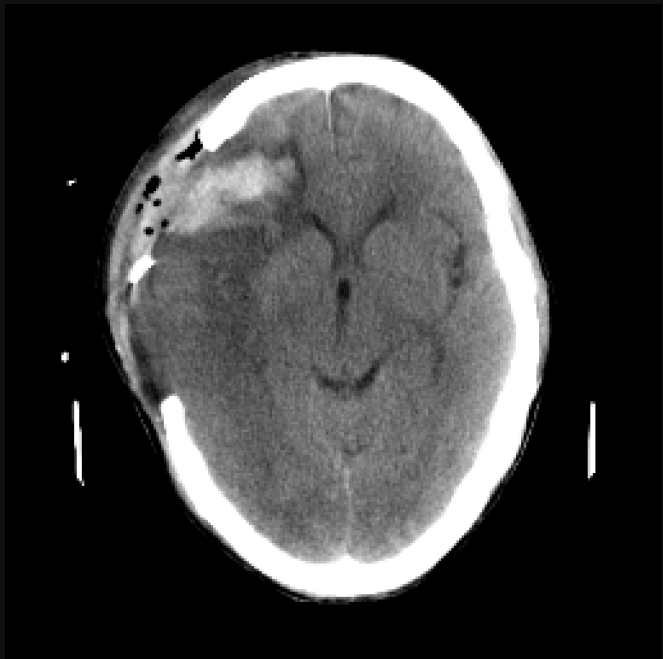

Axial (-3) Ground Truth



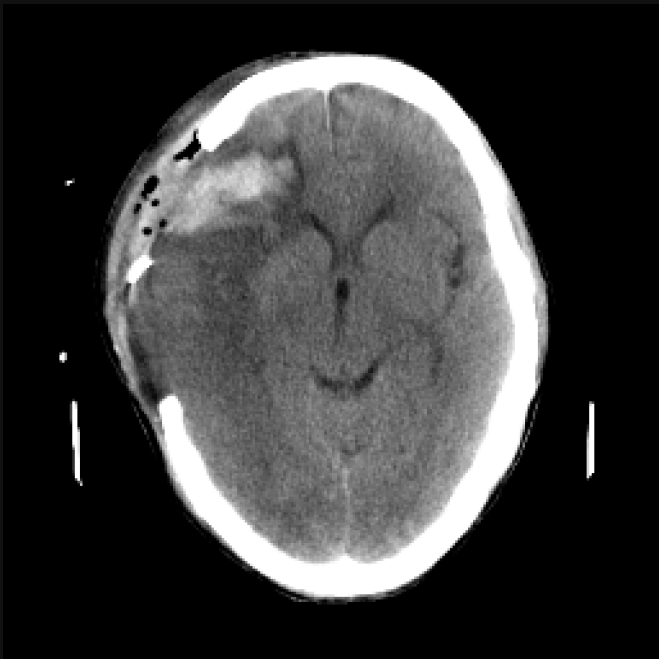

Axial (-3) Eval Composite

