Axial (+3) Image



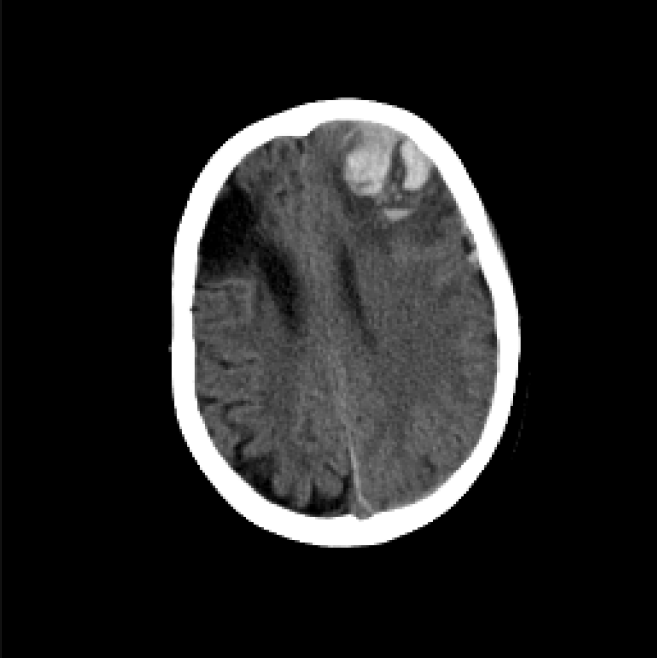

Axial (+3) Ground Truth



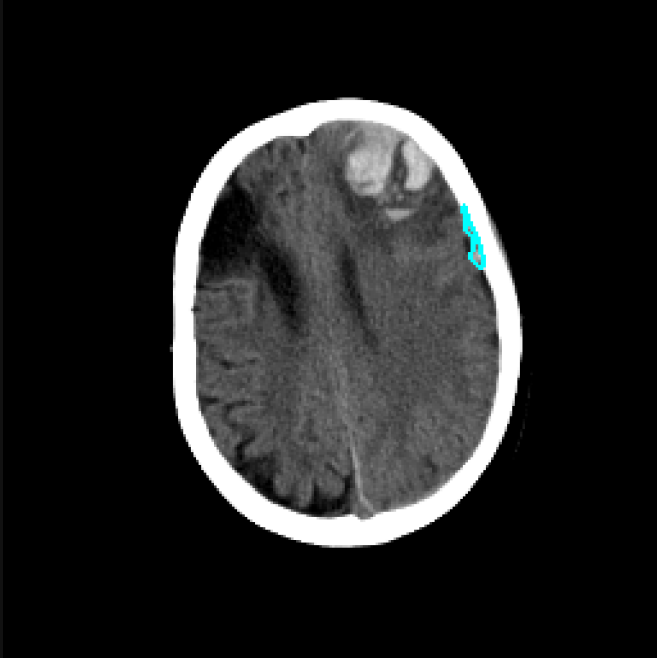

Axial (+3) Eval Composite



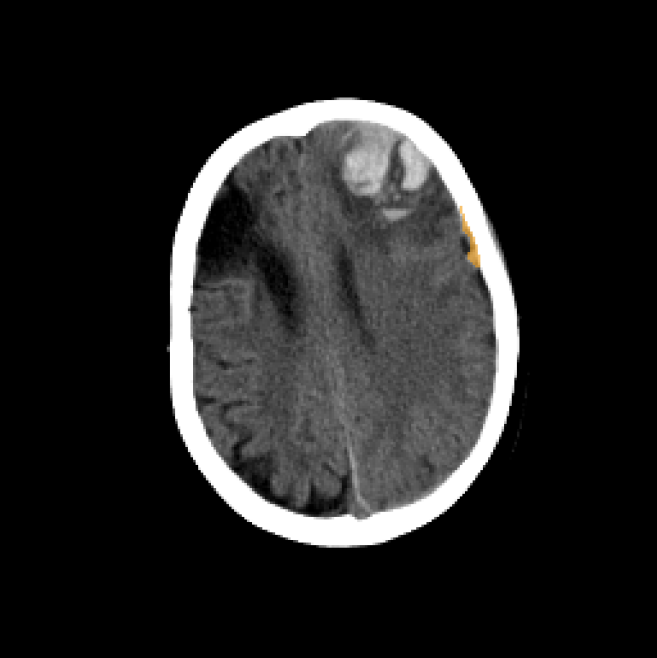

Patient: BHSD_0146
Dice: 0.0000 | IoU: 0.0000
Prec: 0.0000 | Rec: 0.0000 | Spec: 0.9989
TP:0 FP:4480 FN:1021 TN:4188803

GT Vol: 4.87 mL | Pred Vol: 21.36 mL
RVD: +338.8%
HD95: 65.68 mm | ASSD: 24.68 mm

Lesions GT/Pred: 3/5
Lesion Sens/Prec: 0.00/0.00

Optimal Thresh: 0.30 (Dice 0.0000)

Diagnosis:
Severe over-segmentation; spurious false-positive clusters present.
Multi-focal case: missed 3 of 3 distinct hemorrhage foci entirely, despite dense center-to-center overlap on the detected ones. Boundary distance is large (HD95=65.7mm), indicating localized regions of substantial disagreement even where bulk overlap looks fine.

Legend:
True Positive
False Positive
False Negative
Ground Truth

Axial (Center) Image



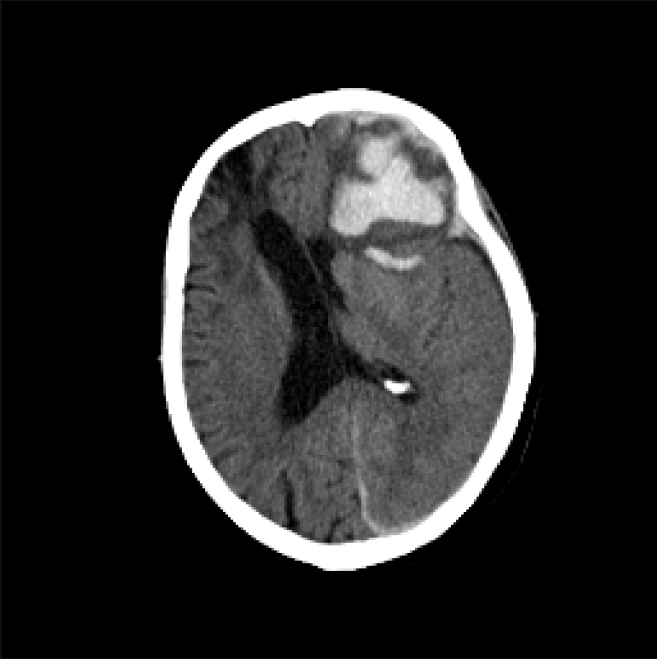

Axial (Center) Ground Truth



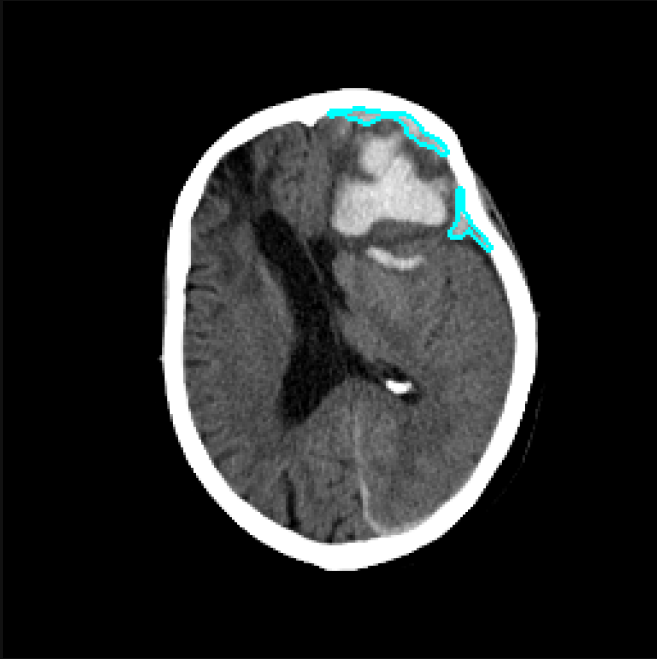

Axial (Center) Eval Composite



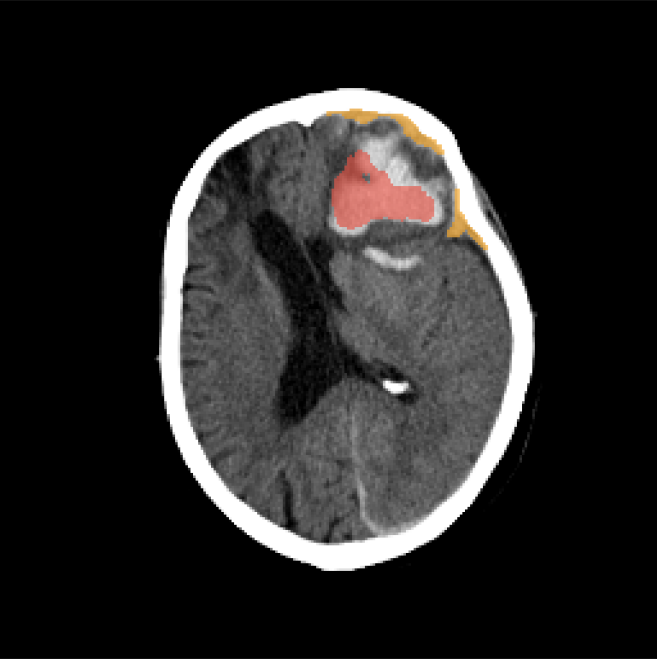

Axial (-3) Image



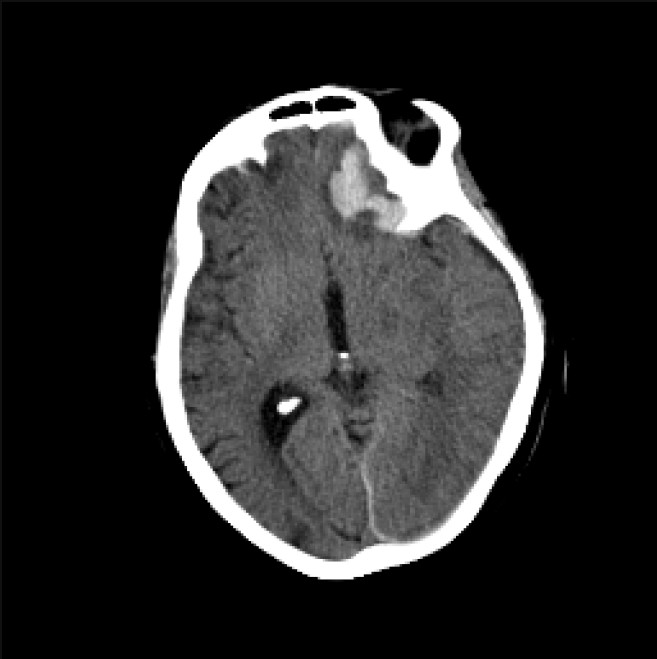

Axial (-3) Ground Truth



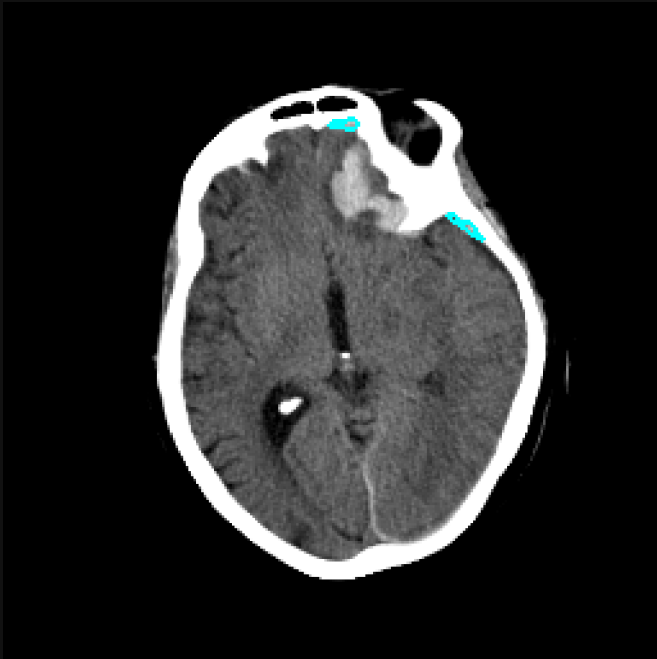

Axial (-3) Eval Composite

