Axial (+3) Image



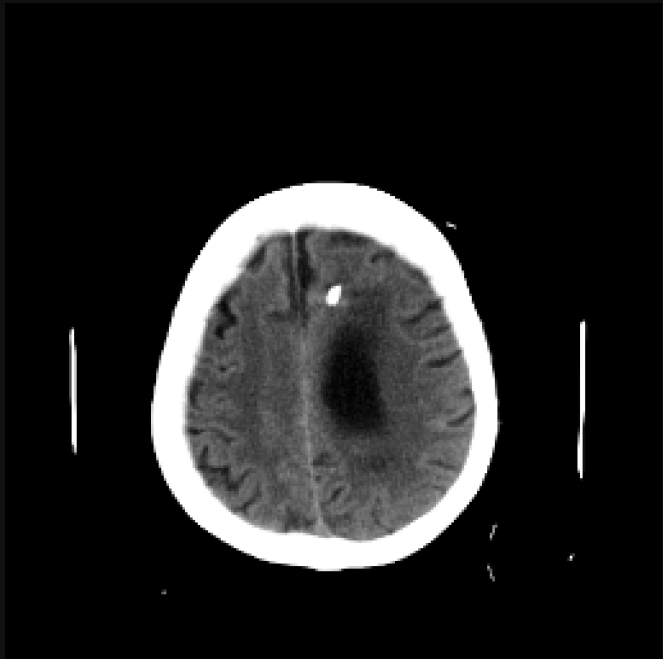

Axial (+3) Ground Truth



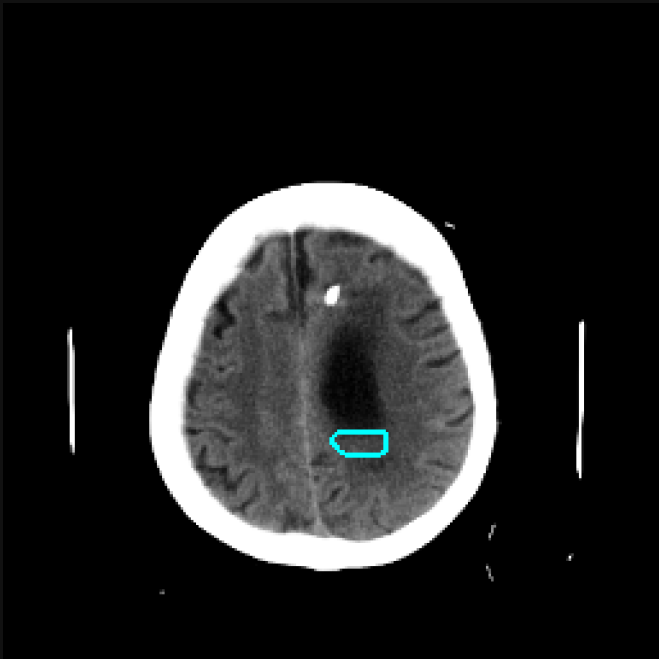

Axial (+3) Eval Composite



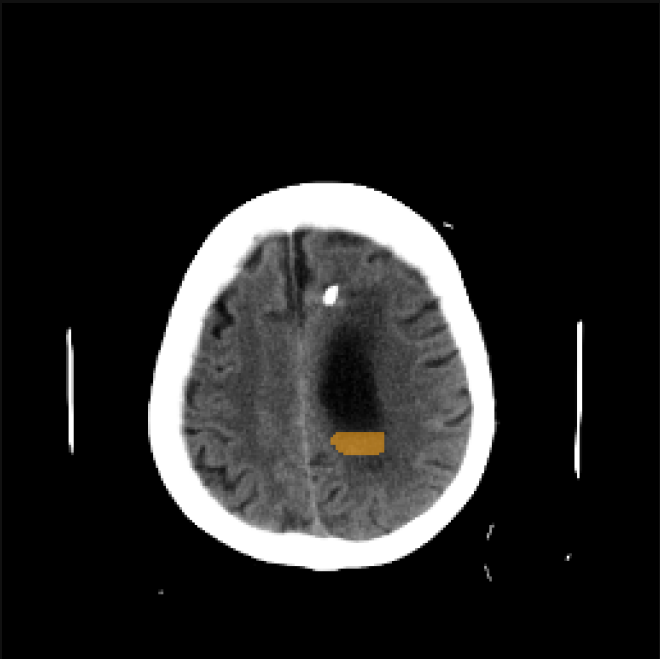

Patient: BHSD_0148
Dice: 0.1780 | IoU: 0.0977
Prec: 0.2412 | Rec: 0.1410 | Spec: 0.9996
TP:574 FP:1806 FN:3496 TN:4188428

GT Vol: 19.41 mL | Pred Vol: 11.35 mL
RVD: -41.5%
HD95: 71.90 mm | ASSD: 35.51 mm

Lesions GT/Pred: 13/10
Lesion Sens/Prec: 0.08/0.12

Optimal Thresh: 0.50 (Dice 0.1780)

Diagnosis:
Severe under-segmentation; missed significant hemorrhage volume.
Multi-focal case: Missed 12 of 13 distinct hemorrhage foci entirely, despite decent pixel-level overlap on the detected ones. Boundary distance is large (HD95=71.9mm), indicating localized regions of substantial disagreement even where bulk overlap looks fine.

Legend:
True Positive
False Positive
False Negative
Ground Truth

Axial (Center) Image



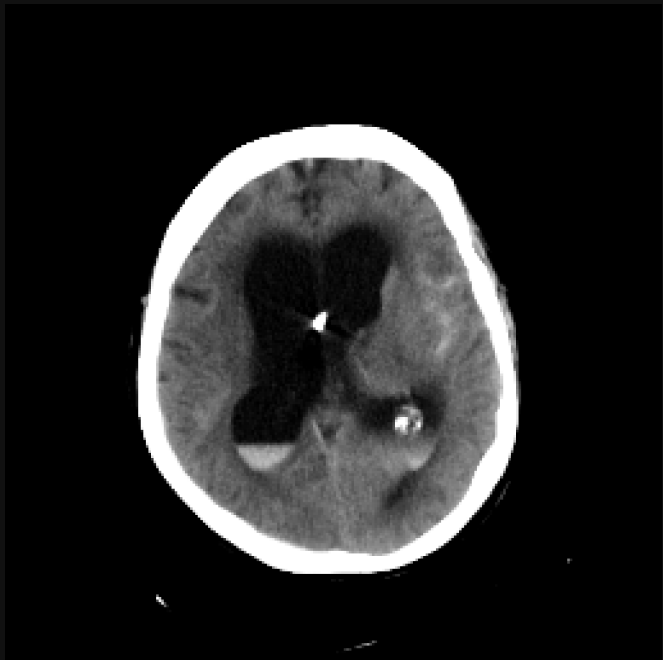

Axial (Center) Ground Truth



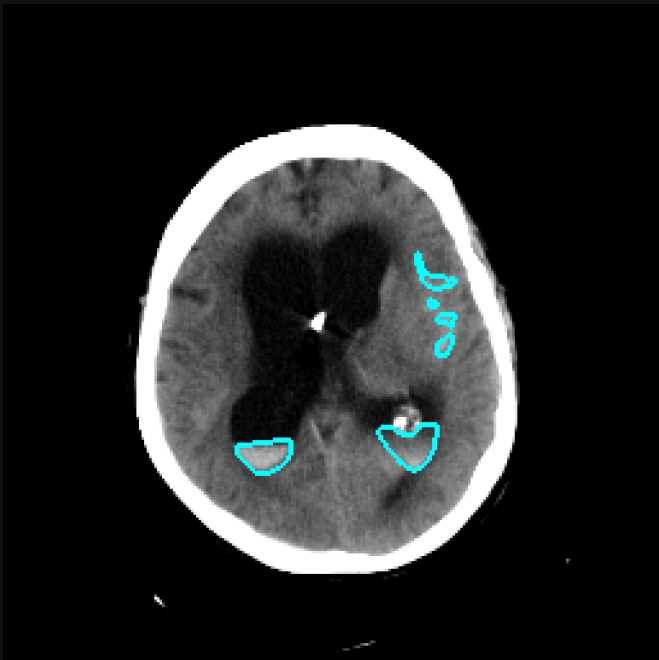

Axial (Center) Eval Composite



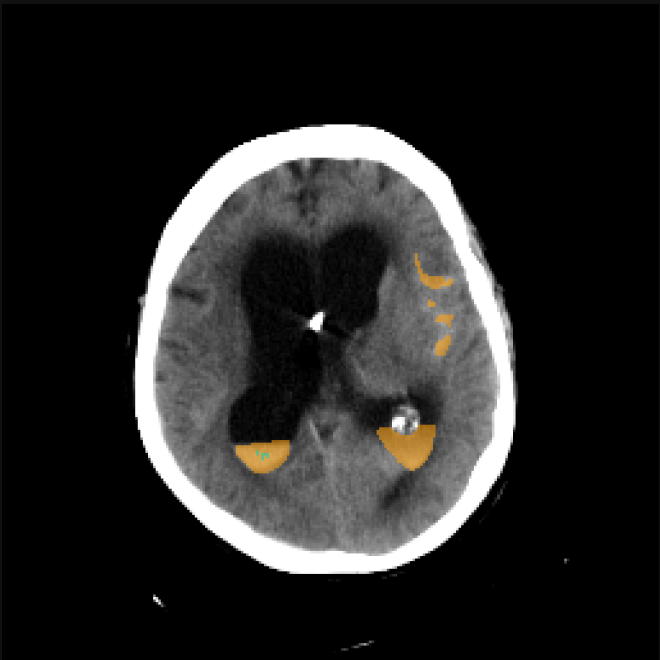

Axial (-3) Image



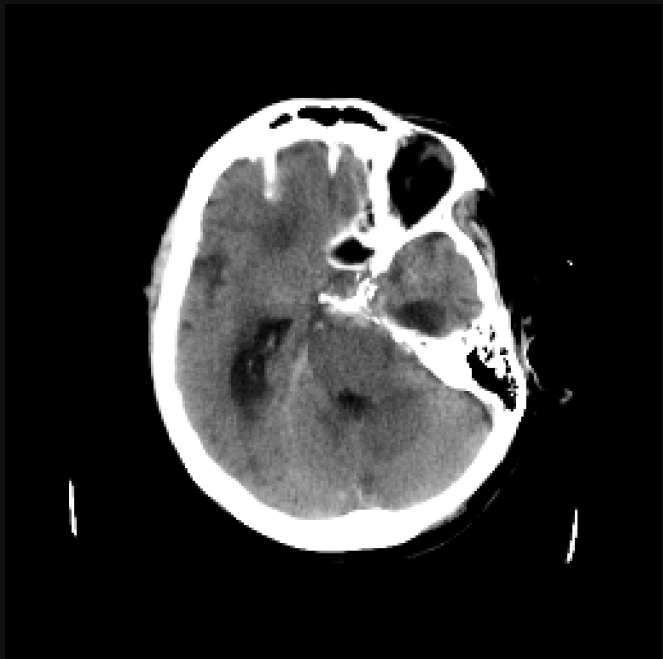

Axial (-3) Ground Truth



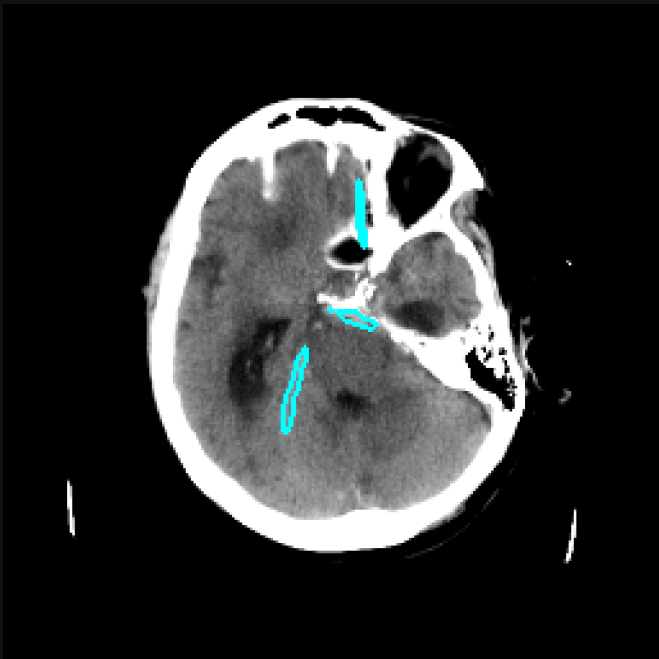

Axial (-3) Eval Composite

