Axial (+3) Image



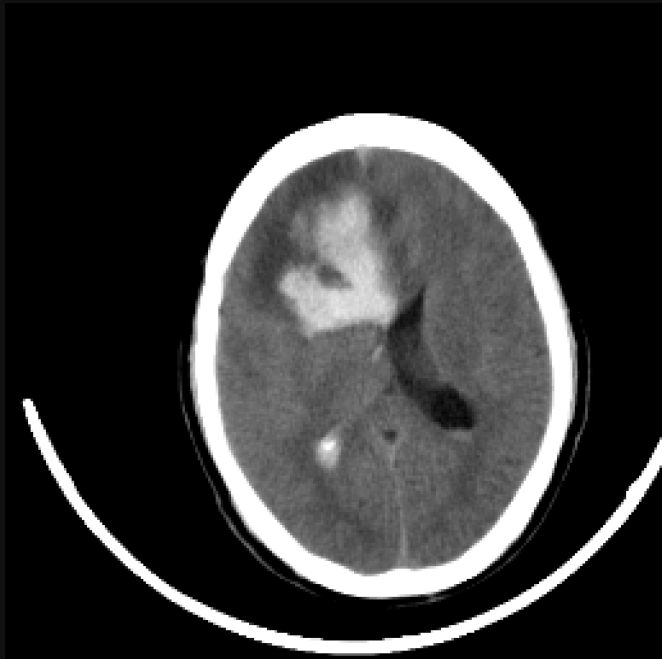

Axial (+3) Ground Truth



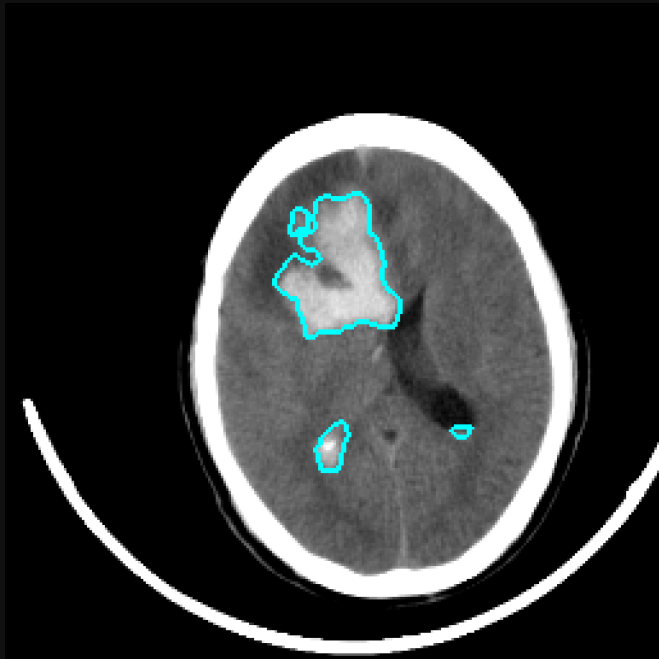

Axial (+3) Eval Composite



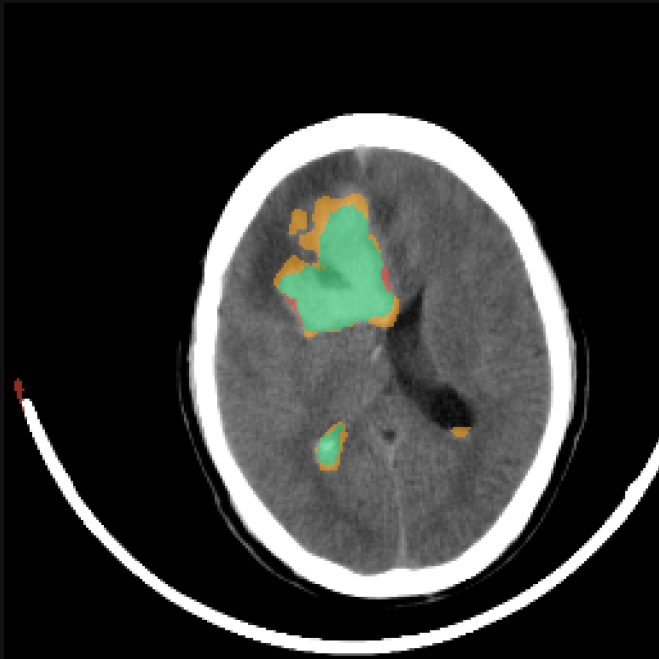

Patient: BHSD_0149
Dice: 0.6500 | IoU: 0.4815
Prec: 0.7974 | Rec: 0.5486 | Spec: 0.9993
TP:12012 FP:3052 FN:9883 TN:4169357

GT Vol: 104.40 mL | Pred Vol: 71.83 mL
RVD: -31.2%
HD95: 97.50 mm | ASSD: 9.55 mm

Lesions GT/Pred: 3/3
Lesion Sens/Prec: 0.67/0.67

Optimal Thresh: 0.30 (Dice 0.6510)

Diagnosis:
Tendency toward under-segmentation; missing lesion boundaries.
Multi-focal case: missed 1 of 3 distinct hemorrhage foci entirely, despite decent false positive overlap on the detected ones. Boundary distance is large (HD95=97.5mm), indicating localized regions of substantial disagreement even where bulk overlap looks fine.

Legend:
True Positive
False Positive
False Negative
Ground Truth

Axial (Center) Image



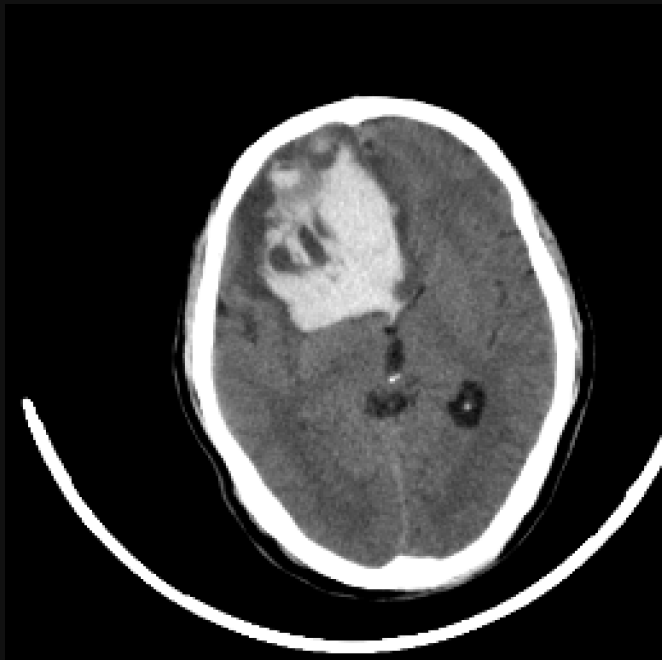

Axial (Center) Ground Truth



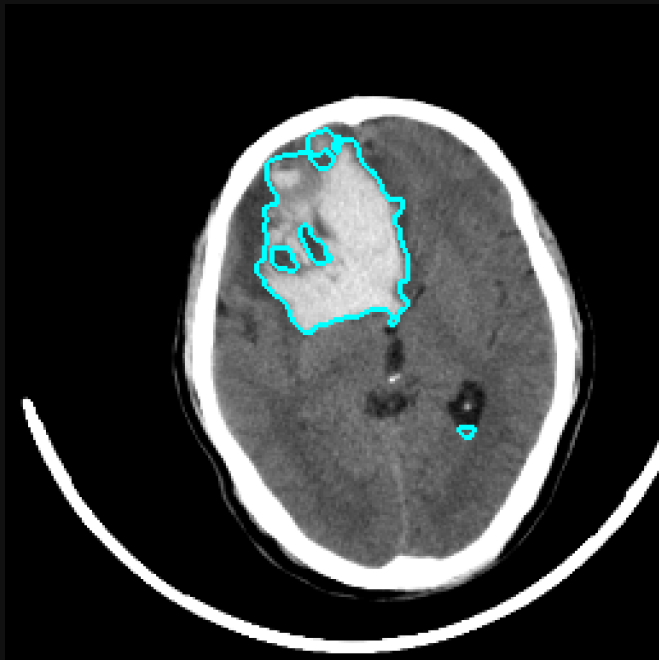

Axial (Center) Eval Composite



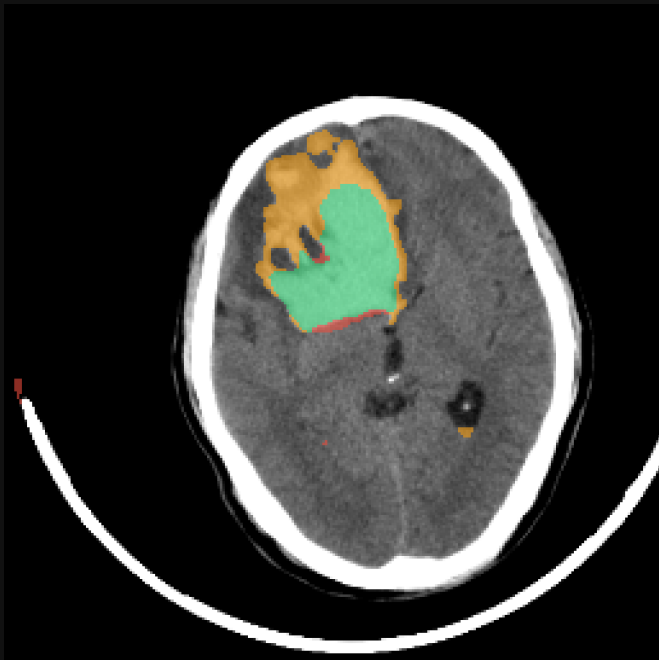

Axial (-3) Image



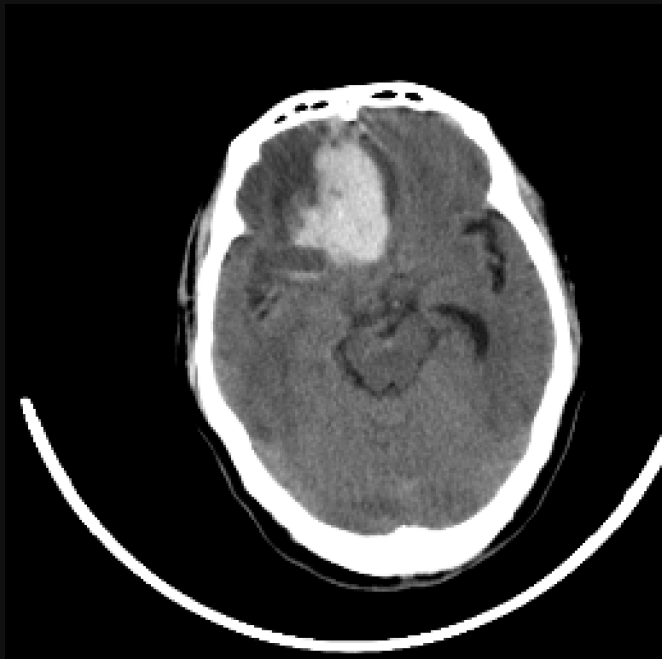

Axial (-3) Ground Truth



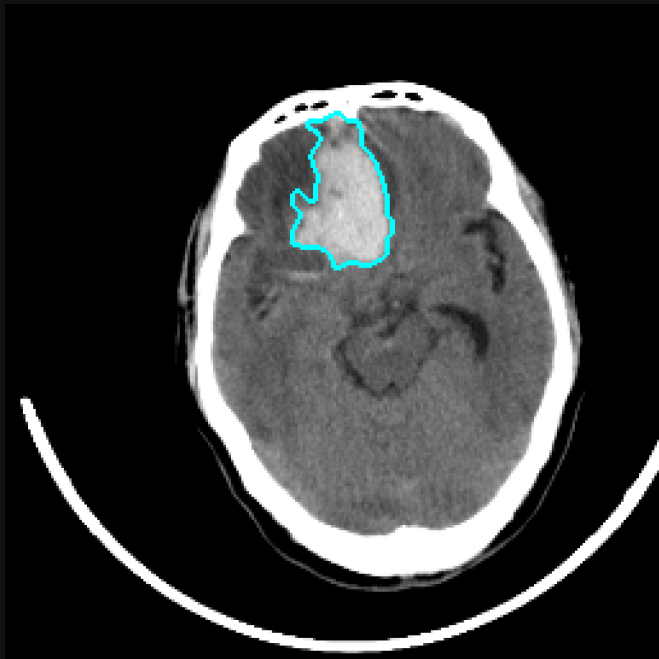

Axial (-3) Eval Composite

