Axial (+3) Image



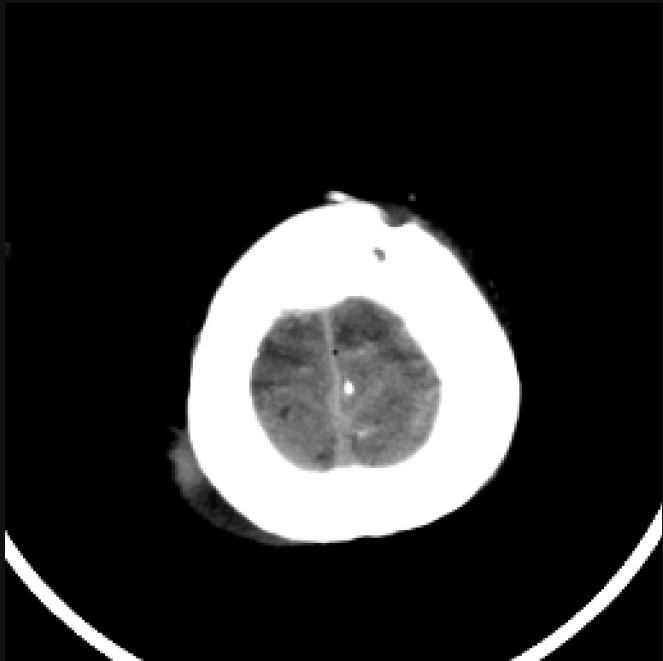

Axial (+3) Ground Truth



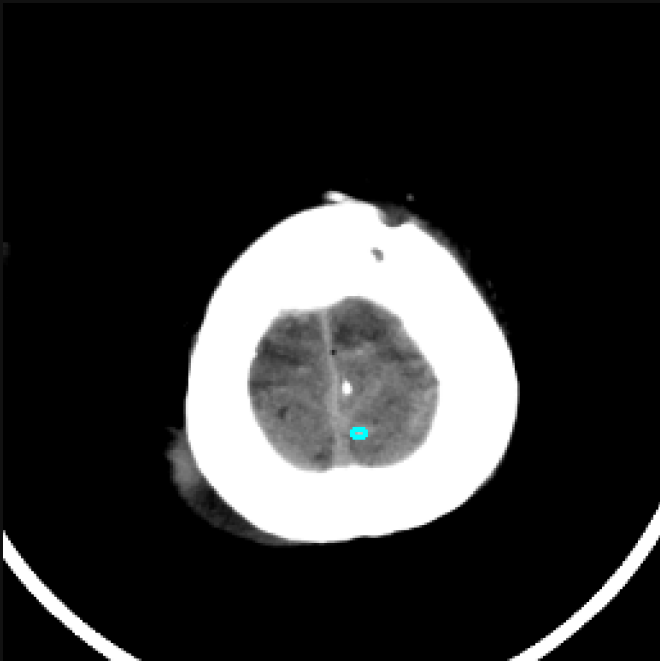

Axial (+3) Eval Composite



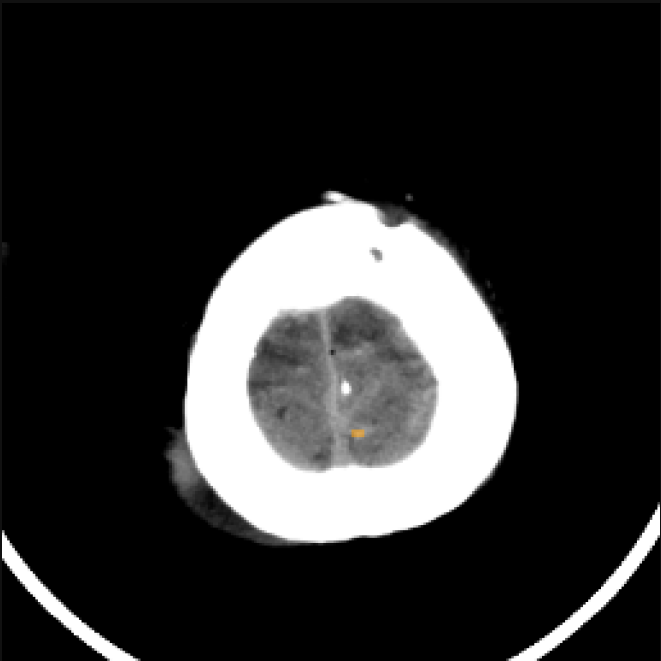

Patient: BHSD_0150
Dice: 0.0224 | IoU: 0.0113
Prec: 0.0389 | Rec: 0.0157 | Spec: 0.9999
TP:24 FP:593 FN:1502 TN:4192185

GT Vol: 6.00 mL | Pred Vol: 2.43 mL
RVD: -59.6%
HD95: 85.41 mm | ASSD: 29.21 mm

Lesions GT/Pred: 16/5
Lesion Sens/Prec: 0.06/0.20

Optimal Thresh: 0.30 (Dice 0.0239)

Diagnosis:
Severe under-segmentation; missed significant hemorrhage volume.
Multi-focal case: Missed 15 of 16 distinct hemorrhage foci entirely, despite decent pixel-level overlap on the detected ones. Boundary distance is large (HD95=85.4mm), indicating localized regions of substantial disagreement even where bulk overlap looks fine.

Legend:
True Positive
False Positive
False Negative
Ground Truth

Axial (Center) Image



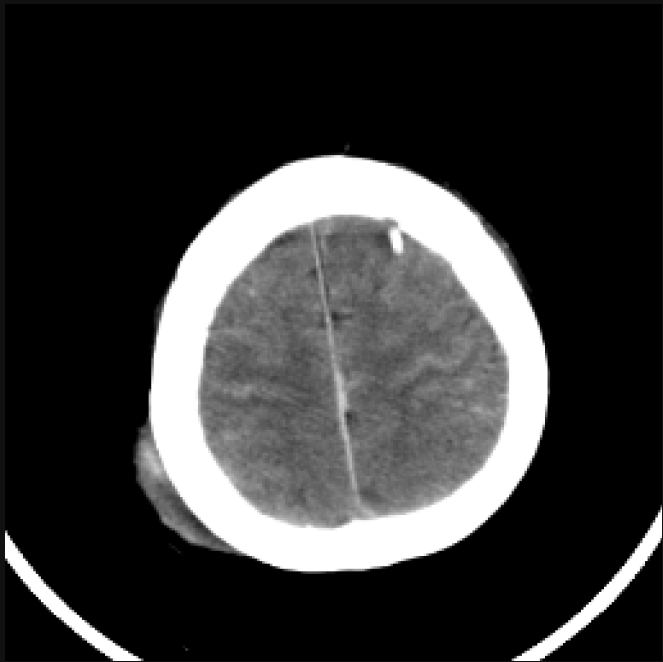

Axial (Center) Ground Truth



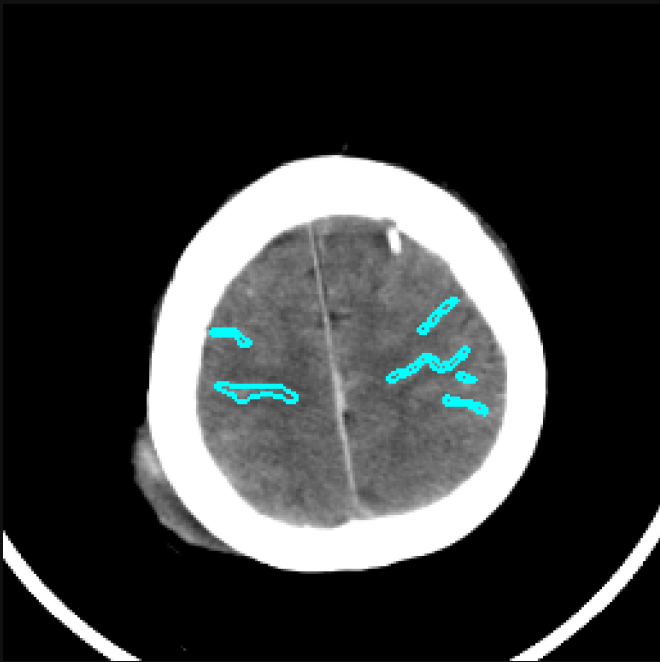

Axial (Center) Eval Composite



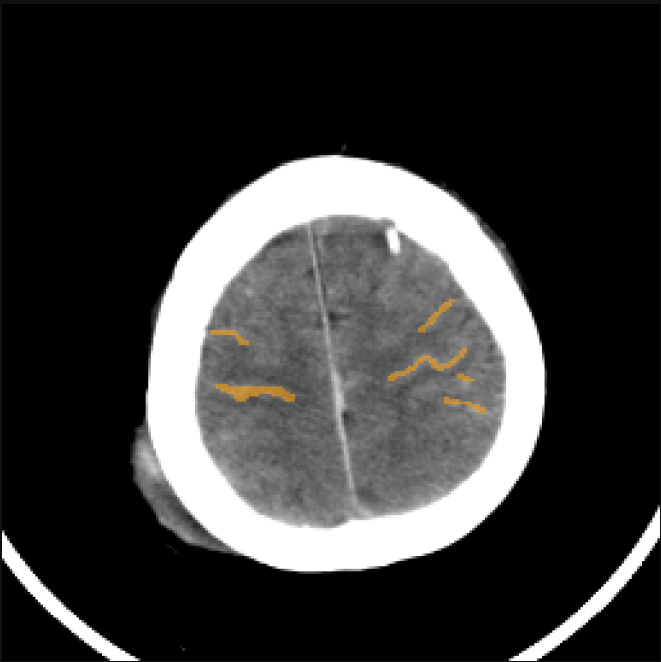

Axial (-3) Image



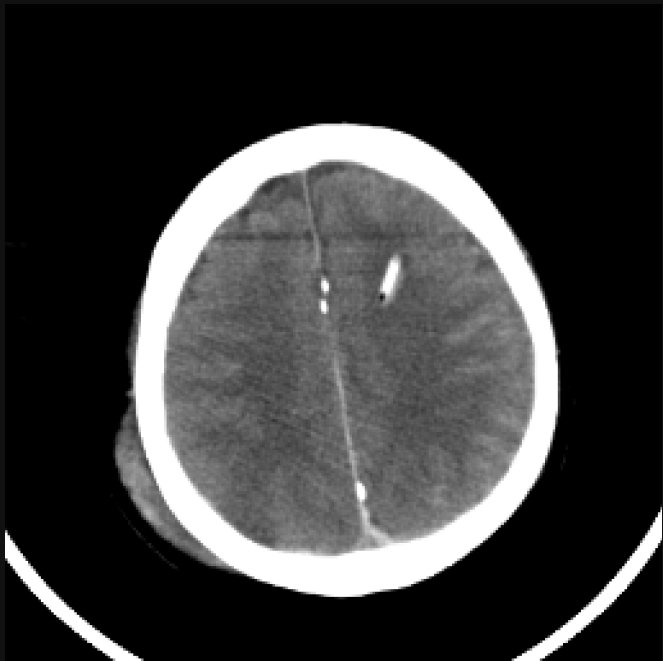

Axial (-3) Ground Truth



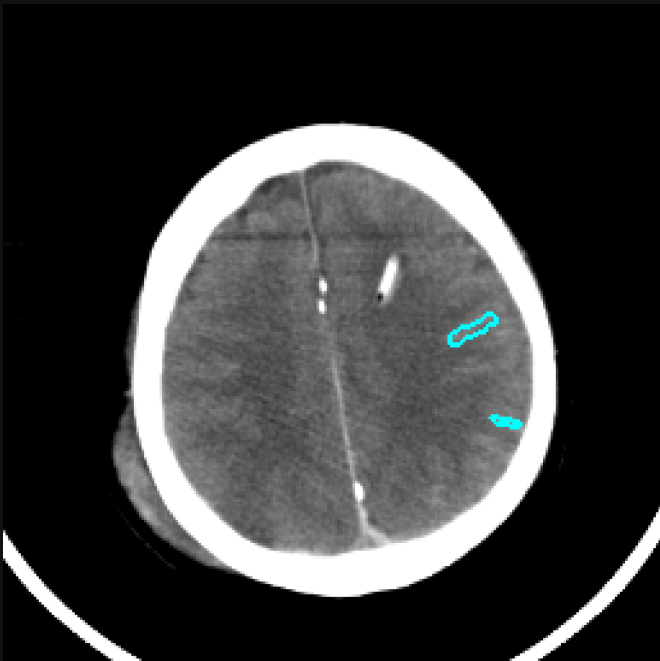

Axial (-3) Eval Composite

