

Axial (+3) Image



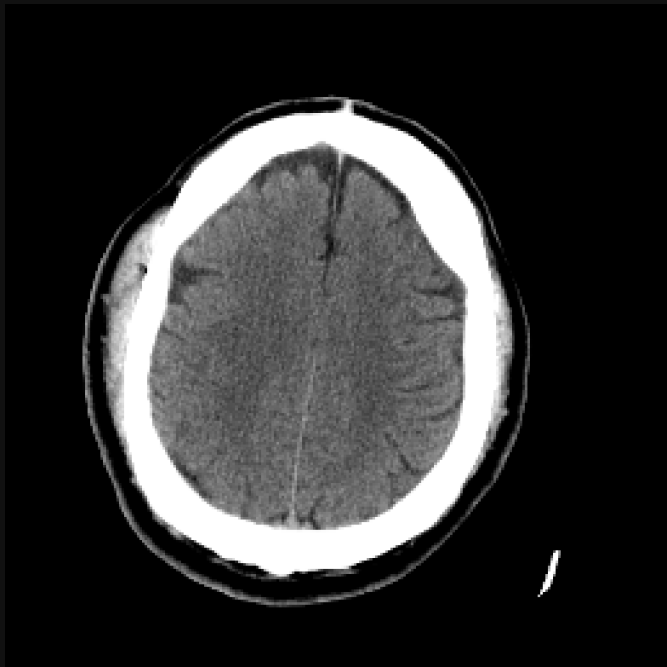

Axial (+3) Ground Truth



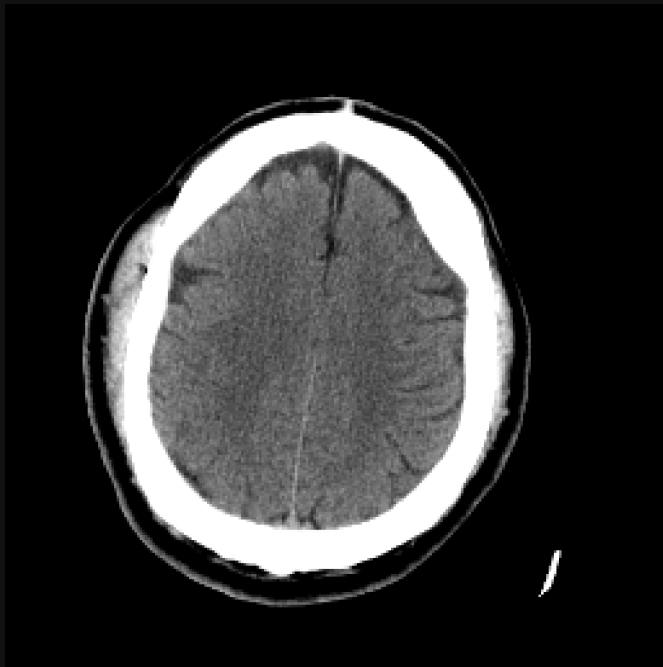

Axial (+3) Eval Composite



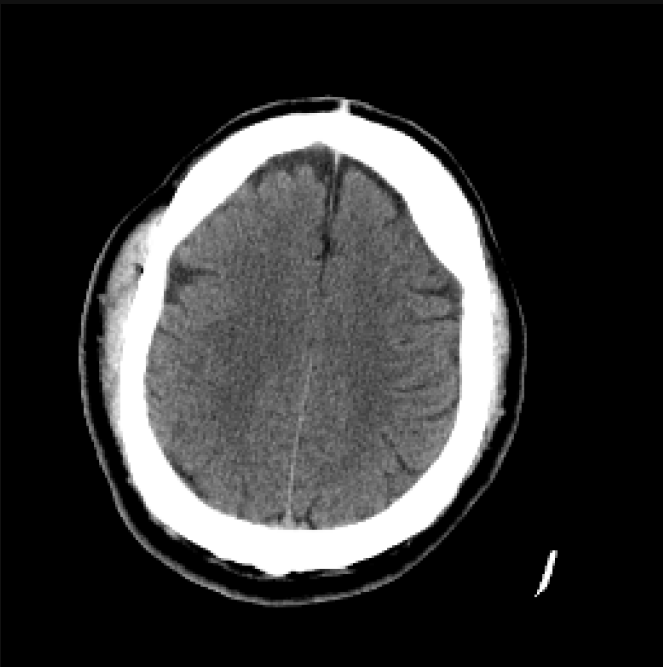

Patient: BHSD_0151
Dice: 0.2593 | IoU: 0.1490
Prec: 0.2021 | Rec: 0.3619 | Spec: 0.9992
TP:887 FP:3503 FN:1564 TN:4188350

GT Vol: 11.69 mL | Pred Vol: 20.93 mL
RVD: +79.1%
HD95: 97.90 mm | ASSD: 57.13 mm

Lesions GT/Pred: 1/4
Lesion Sens/Prec: 1.00/0.25

Optimal Thresh: 0.70 (Dice 0.3006)

Diagnosis:
Severe over-segmentation; spurious false-positive clusters present.
Boundary distance is large (HD95=97.9mm), indicating localized regions of
severe false-positive segmentation even where bulk overlap looks fine.

Legend:
True Positive
False Positive
False Negative
Ground Truth

Axial (Center) Image



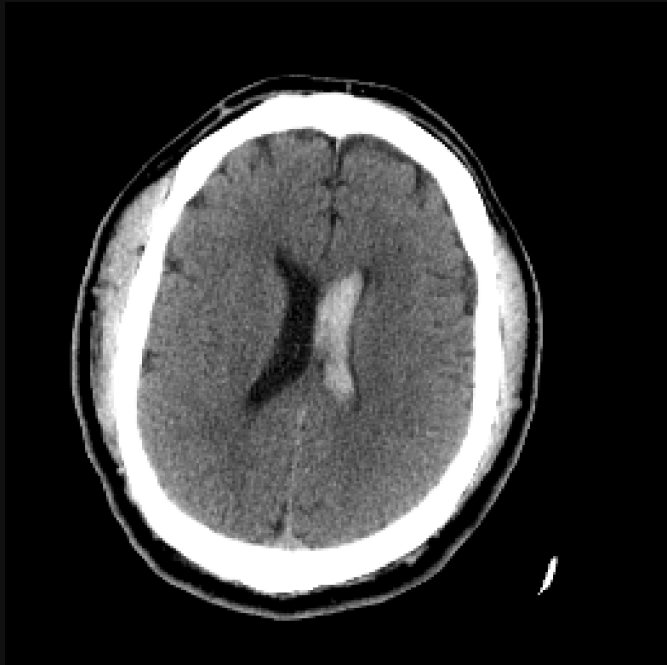

Axial (Center) Ground Truth



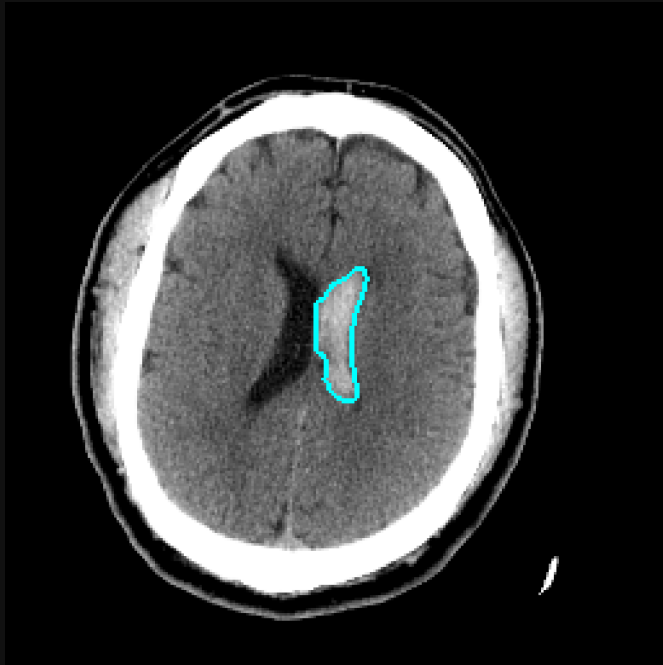

Axial (Center) Eval Composite



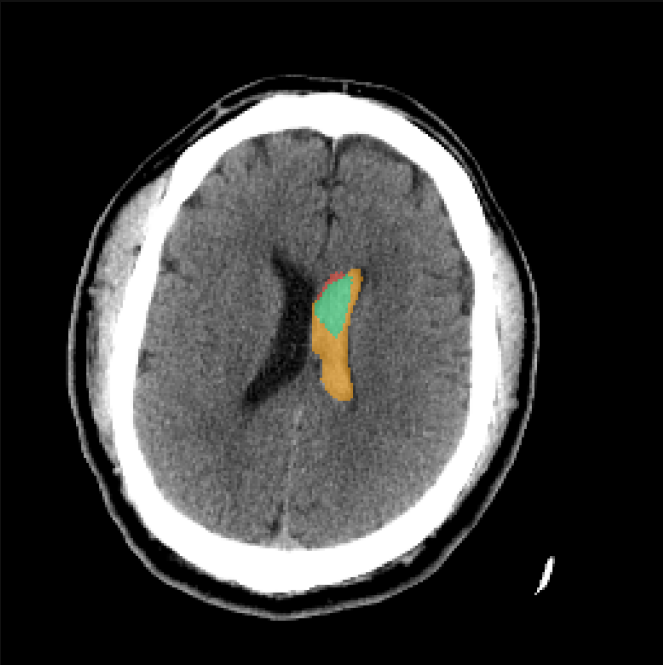

Axial (-3) Image



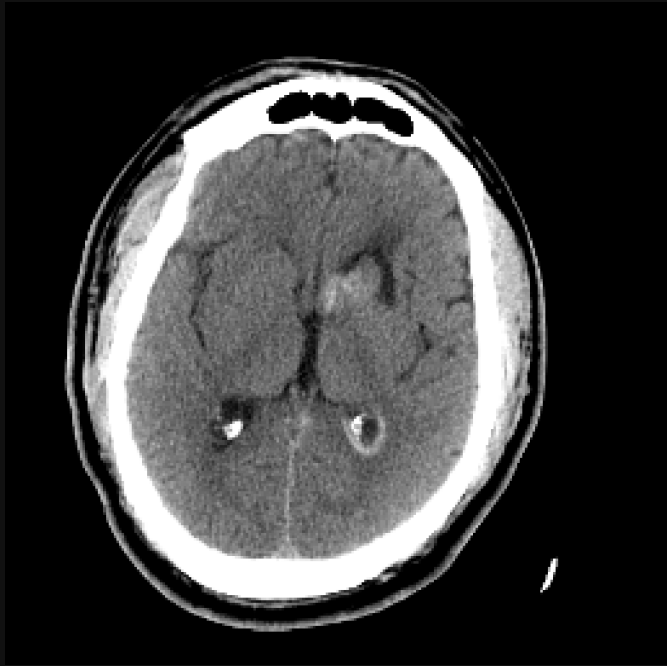

Axial (-3) Ground Truth



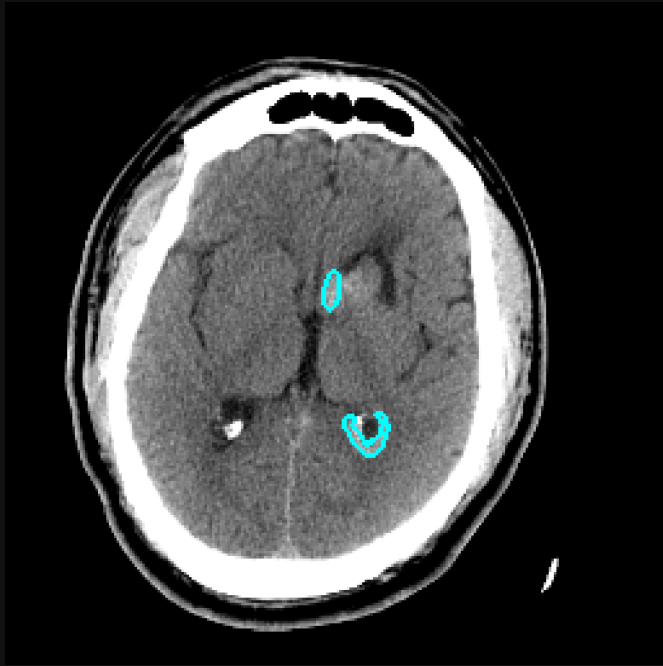

Axial (-3) Eval Composite

