Axial (+3) Image



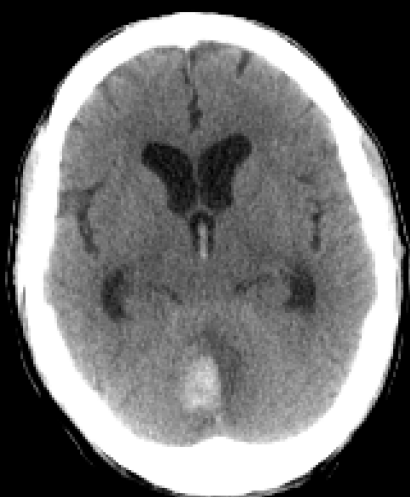

Axial (+3) Ground Truth



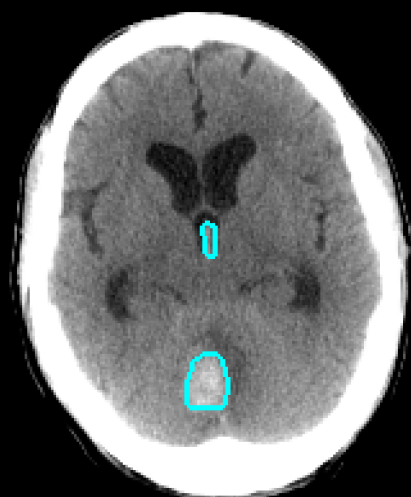

Axial (+3) Eval Composite



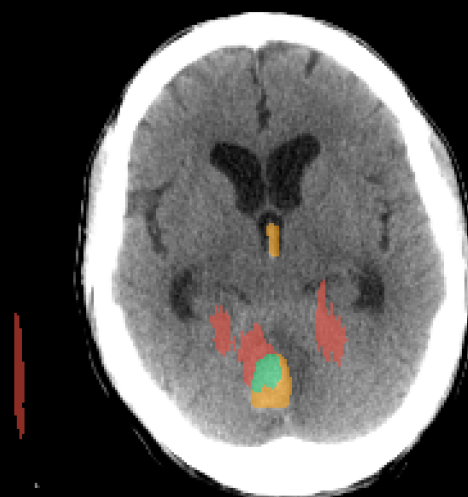

Patient: BHSD_0152
Dice: 0.4443 | IoU: 0.2856
Prec: 0.3688 | Rec: 0.5585 | Spec: 0.9985
TP:3578 FP:6123 FN:2828 TN:4181775

GT Vol: 30.55 mL | Pred Vol: 46.26 mL
RVD: +51.4%
HD95: 95.77 mm | ASSD: 39.14 mm

Lesions GT/Pred: 3/12
Lesion Sens/Prec: 0.33/0.08

Optimal Thresh: 0.70 (Dice 0.4817)

Diagnosis:
Severe over-segmentation; spurious false-positive clusters present.
Major False Positive: missed 2 of 3 distinct hemorrhage foci entirely, despite
containing false overlap on the detected ones. Boundary distance is
large ($HD_{95} = 95.8\text{mm}$), indicating localized regions of substantial
disagreement even where bulk overlap looks fine.
Ground Truth

Axial (Center) Image



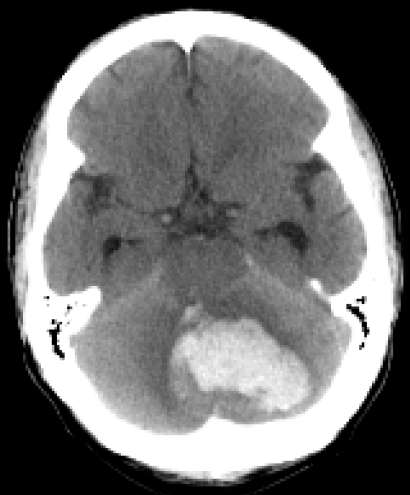

Axial (Center) Ground Truth



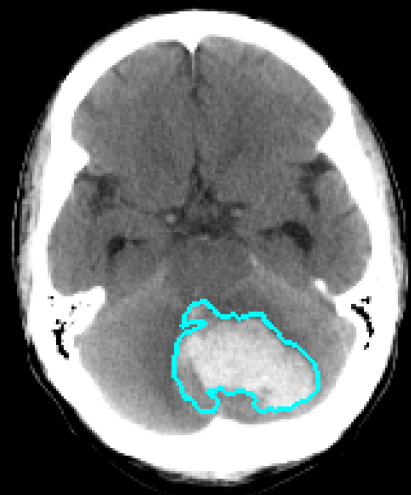

Axial (Center) Eval Composite



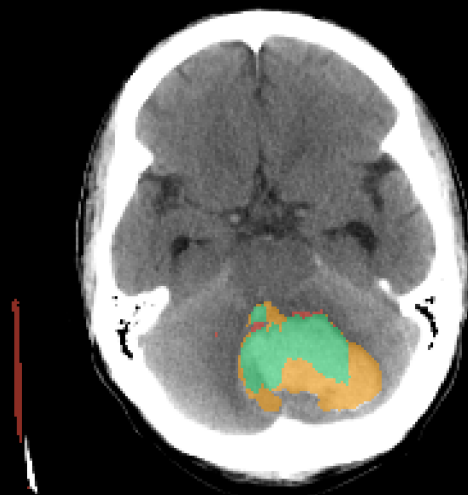

Axial (-3) Image



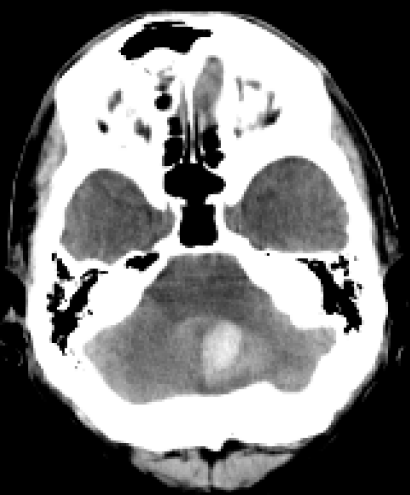

Axial (-3) Ground Truth



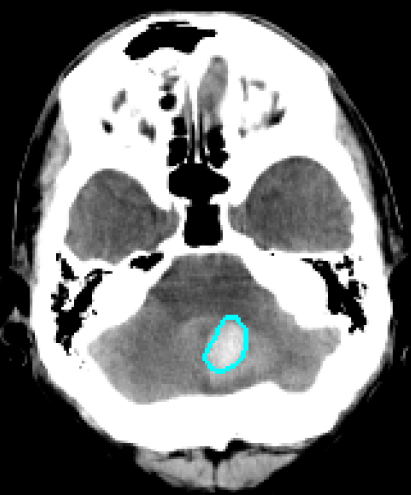

Axial (-3) Eval Composite

