Axial (+3) Image



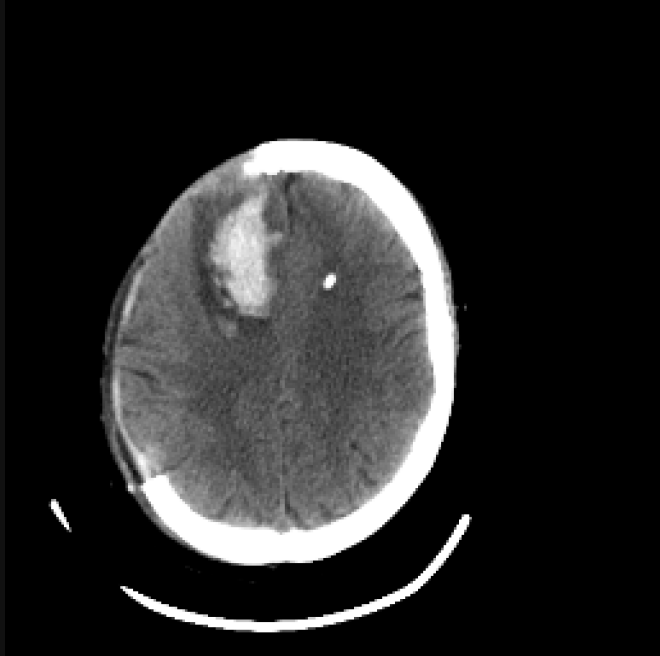

Axial (+3) Ground Truth



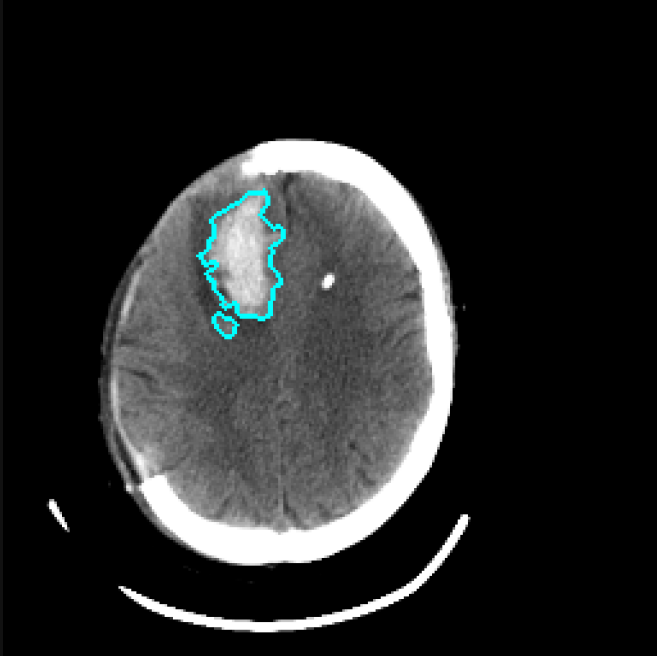

Axial (+3) Eval Composite



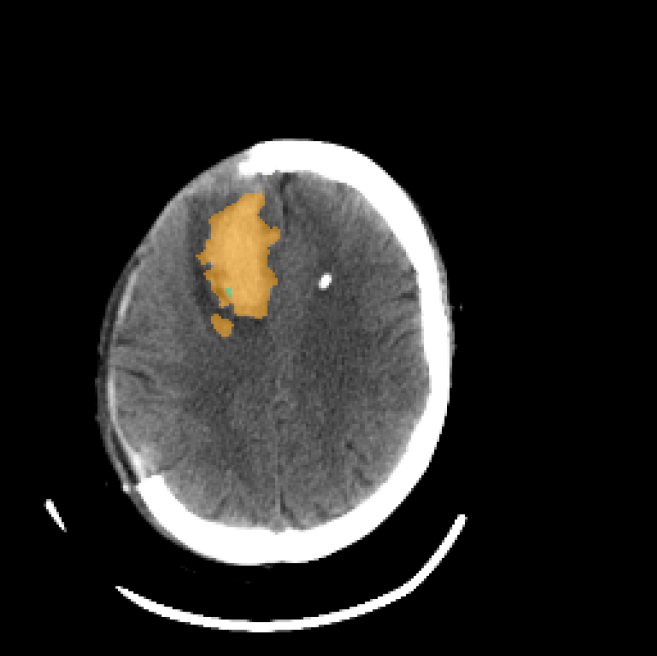

Patient: BHSD_0153
Dice: 0.1210 | IoU: 0.0644
Prec: 0.8340 | Rec: 0.0652 | Spec: 0.9999
TP:1176 FP:234 FN:16847 TN:4176047

GT Vol: 88.36 mL | Pred Vol: 6.91 mL
RVD: -92.2%
HD95: 59.28 mm | ASSD: 7.31 mm

Lesions GT/Pred: 4/6
Lesion Sens/Prec: 0.00/0.00

Optimal Thresh: 0.30 (Dice 0.1353)

Diagnosis:
Severe under-segmentation; missed significant hemorrhage volume.
Multi-focal case: missed 4 of 4 distinct hemorrhage foci entirely, despite
detrimental pixel overlap on the detected ones. Boundary distance is
large (HD95=59.3mm), indicating localized regions of substantial
disagreement even where bulk overlap looks fine.

Legend:
True Positive
False Positive
False Negative
Ground Truth

Axial (Center) Image



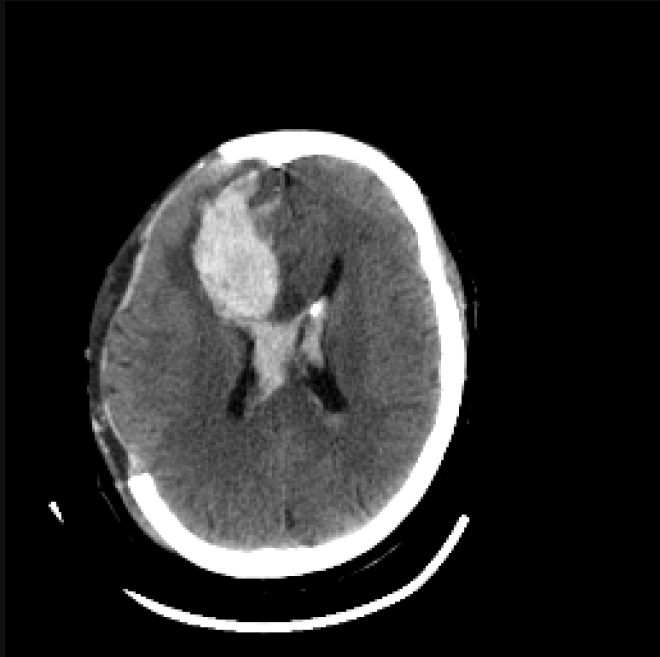

Axial (Center) Ground Truth



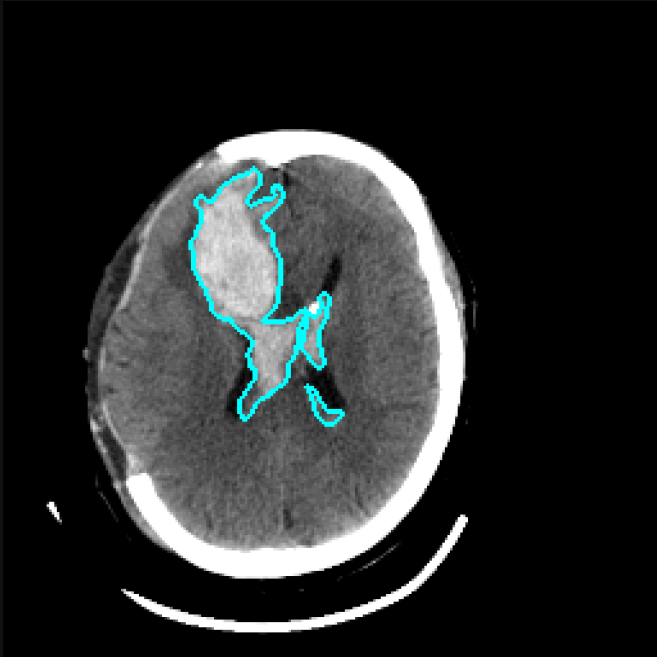

Axial (Center) Eval Composite



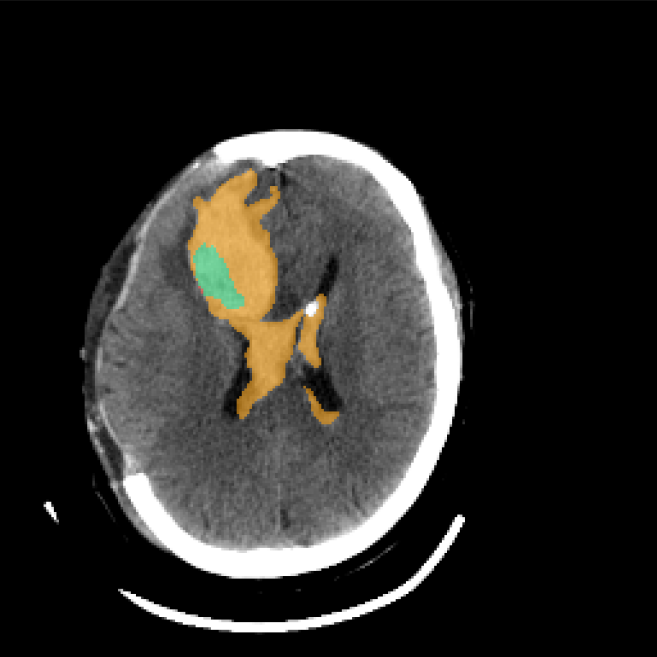

Axial (-3) Image



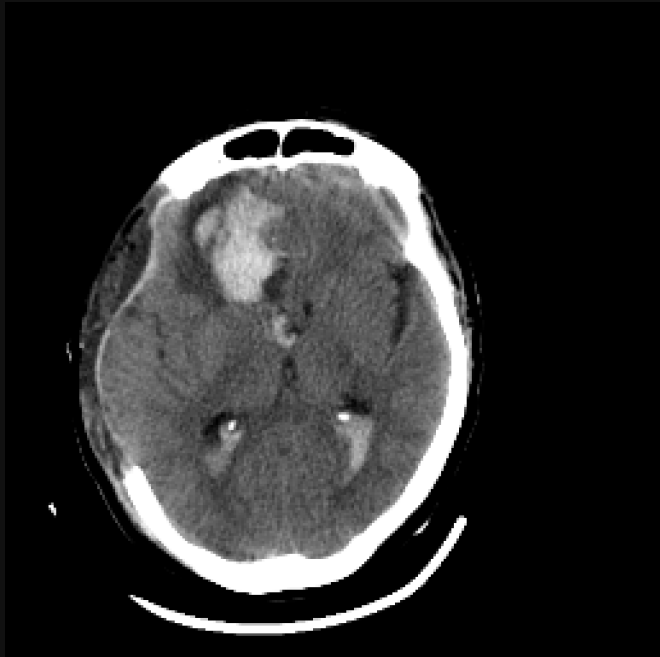

Axial (-3) Ground Truth



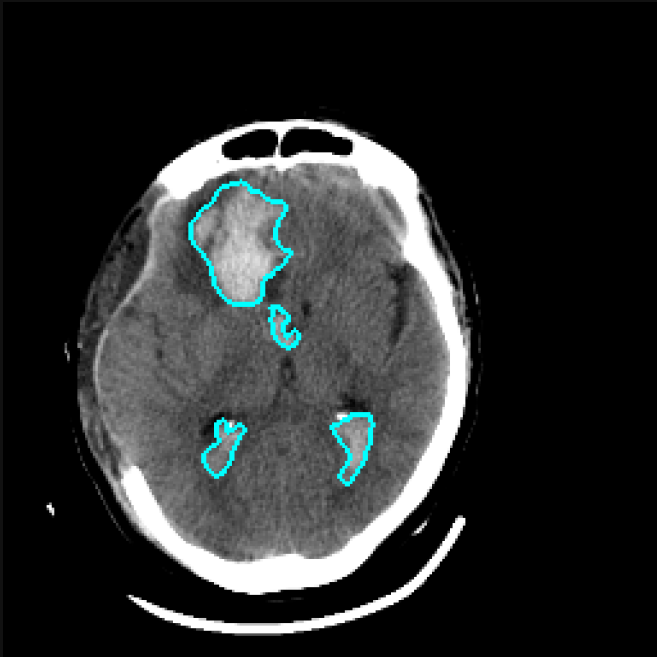

Axial (-3) Eval Composite

