Axial (+3) Image



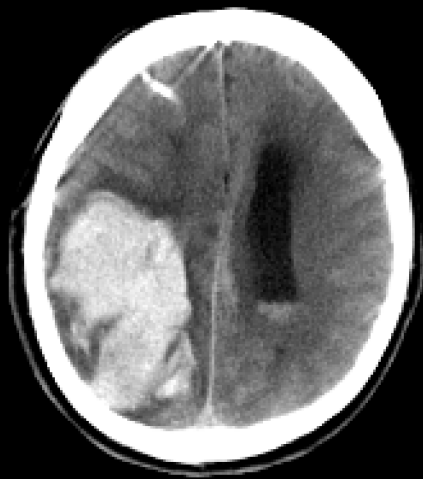

Axial (+3) Ground Truth



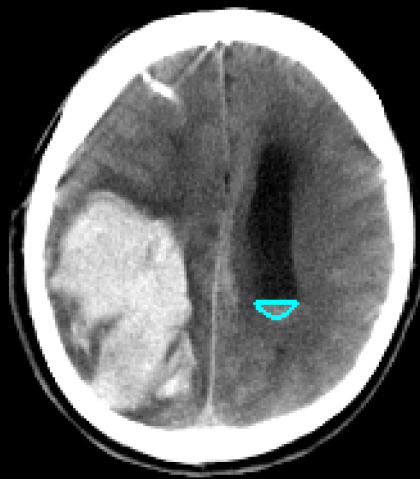

Axial (+3) Eval Composite



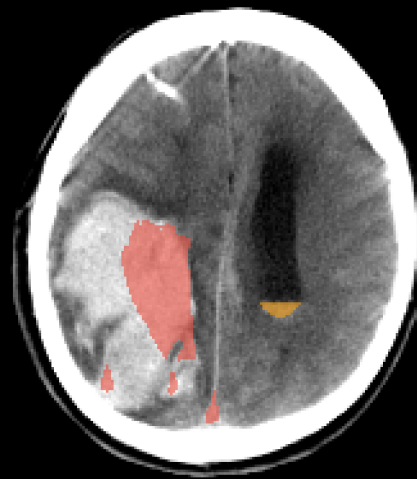

Patient: BHSD_0154
Dice: 0.0240 | IoU: 0.0122
Prec: 0.0184 | Rec: 0.0345 | Spec: 0.9970
TP:239 FP:12717 FN:6697 TN:4174651

GT Vol: 33.07 mL | Pred Vol: 61.78 mL
RVD: +86.8%
HD95: 51.97 mm | ASSD: 28.32 mm

Lesions GT/Pred: 6/8
Lesion Sens/Prec: 0.33/0.29

Optimal Thresh: 0.30 (Dice 0.0332)

Diagnosis:
Severe over-segmentation; spurious false-positive clusters present.
Main focus case: Missed 4 of 6 distinct hemorrhage foci entirely, despite
Partial Positive overlap on the detected ones. Boundary distance is
large (HD95 = 52.0mm), indicating localized regions of substantial
disagreement even where bulk overlap looks fine.
Ground Truth

Axial (Center) Image



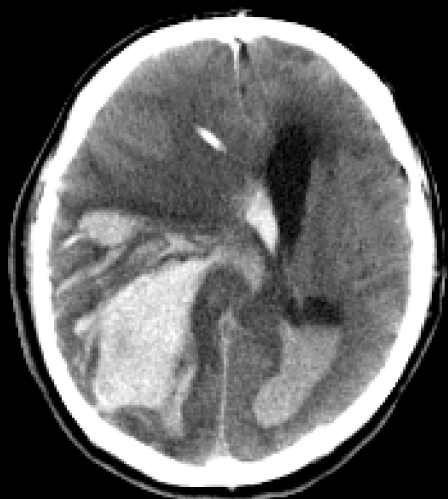

Axial (Center) Ground Truth



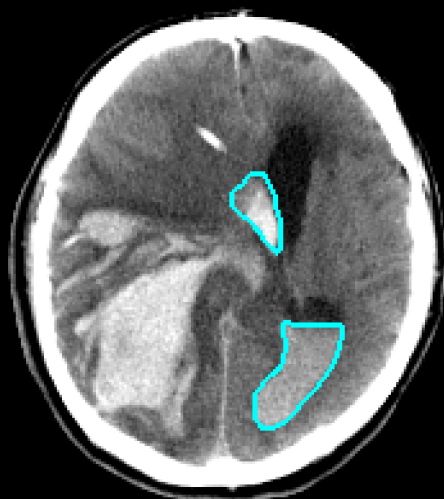

Axial (Center) Eval Composite



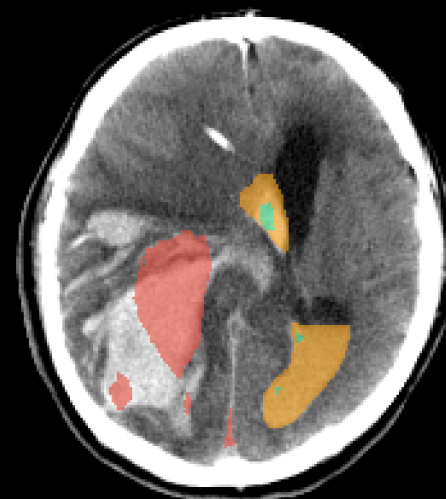

Axial (-3) Image



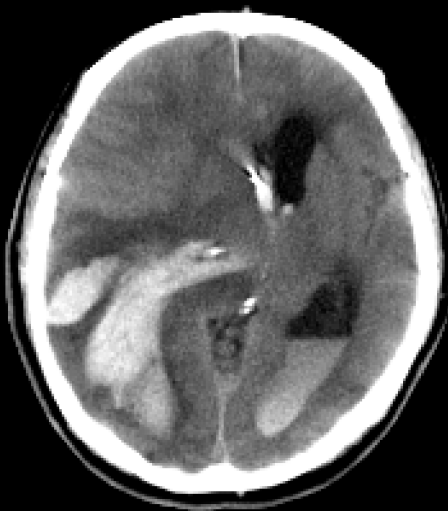

Axial (-3) Ground Truth



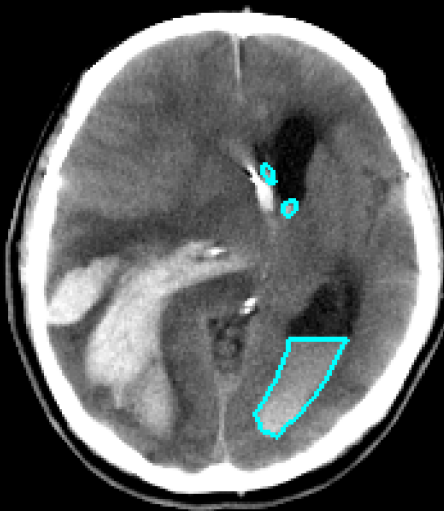

Axial (-3) Eval Composite

