Axial (+3) Image



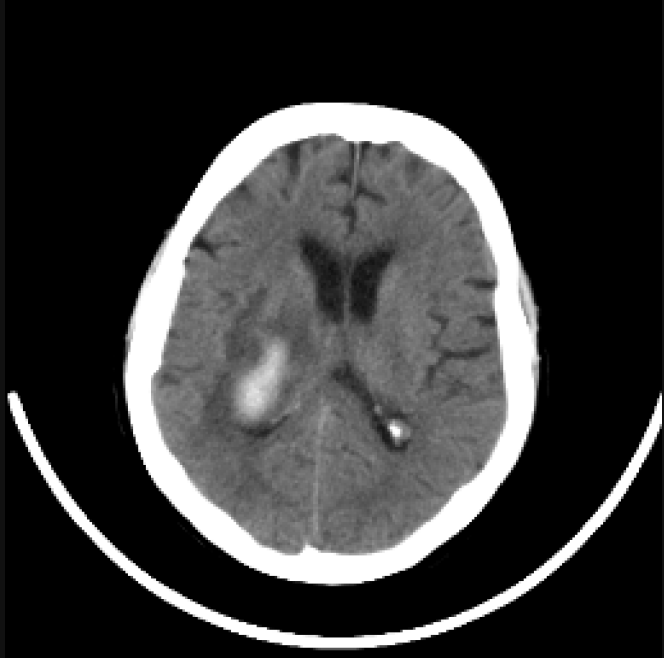

Axial (+3) Ground Truth



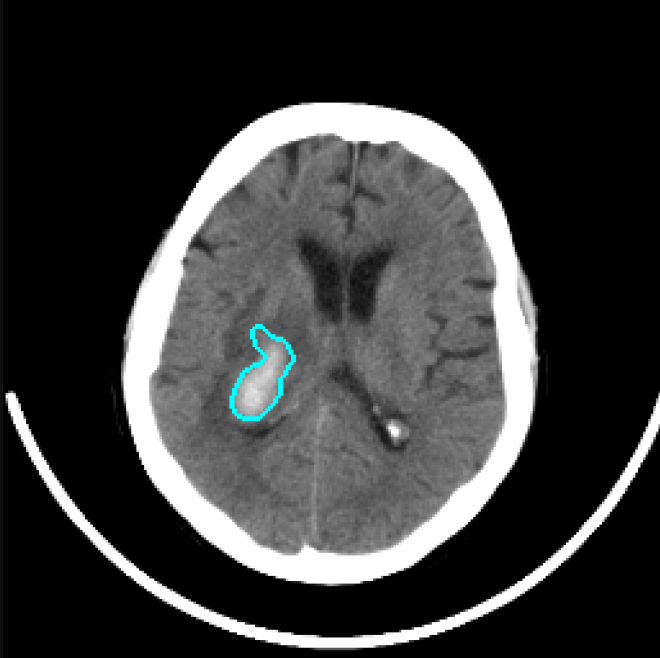

Axial (+3) Eval Composite



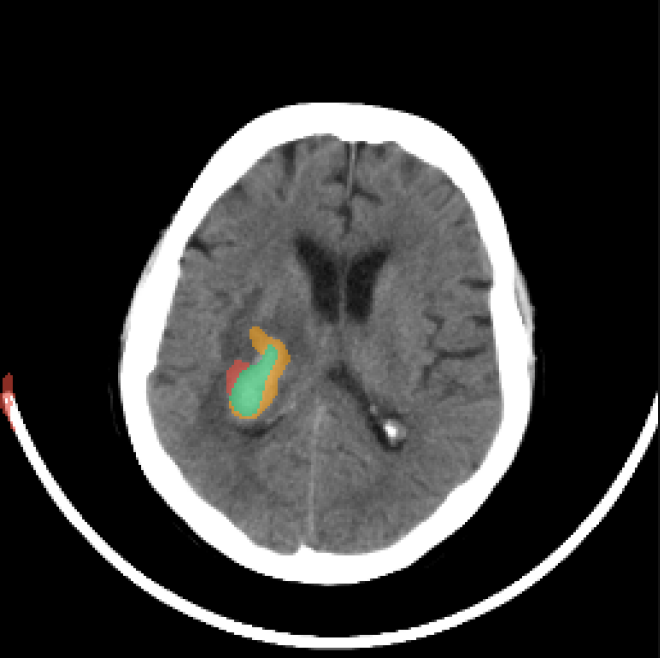

Patient: BHSD_0158
Dice: 0.3989 | IoU: 0.2491
Prec: 0.3362 | Rec: 0.4904 | Spec: 0.9993
TP:1384 FP:2733 FN:1438 TN:4188749

GT Vol: 13.46 mL | Pred Vol: 19.63 mL
RVD: +45.9%
HD95: 91.02 mm | ASSD: 43.71 mm

Lesions GT/Pred: 2/3
Lesion Sens/Prec: 0.50/0.33

Optimal Thresh: 0.70 (Dice 0.4257)

Diagnosis:
Severe over-segmentation; spurious false-positive clusters present.
Multi-focal case: missed 1 of 2 distinct hemorrhage foci entirely, despite
distant false-positive overlap on the detected ones. Boundary distance is
large (HD95=91.0mm), indicating localized regions of substantial
disagreement even where bulk overlap looks fine.

Legend:
True Positive
False Positive
False Negative
Ground Truth

Axial (Center) Image



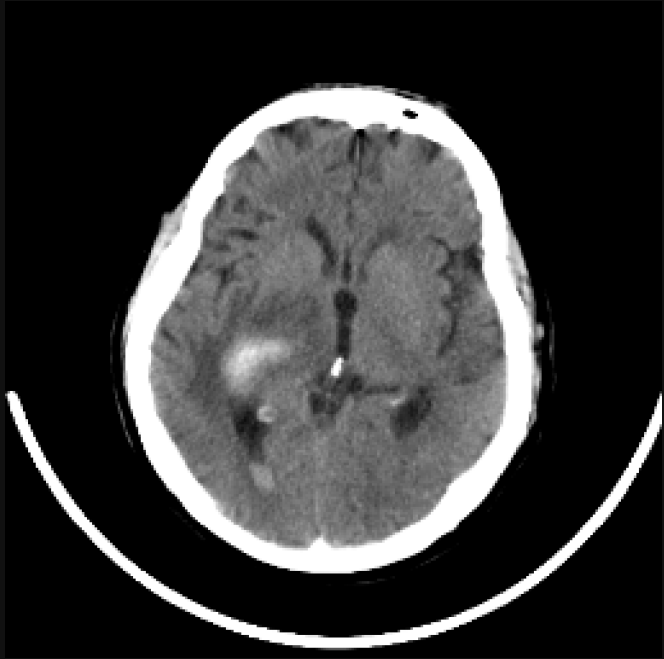

Axial (Center) Ground Truth



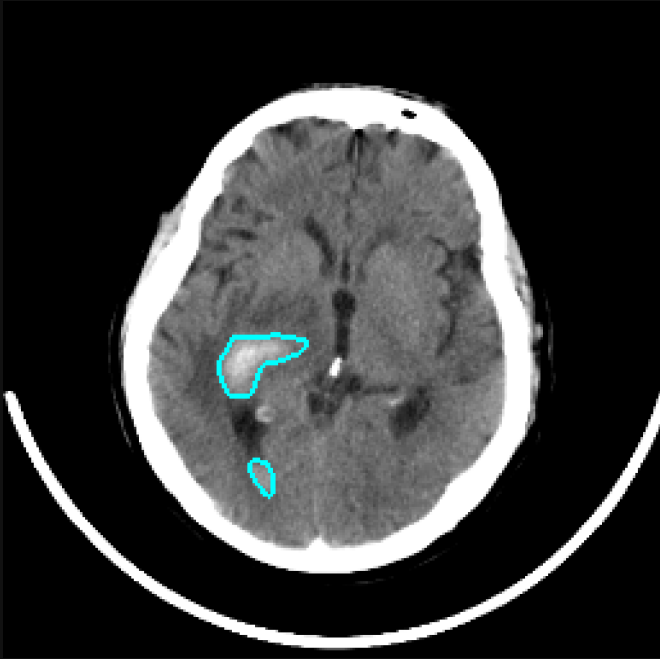

Axial (Center) Eval Composite



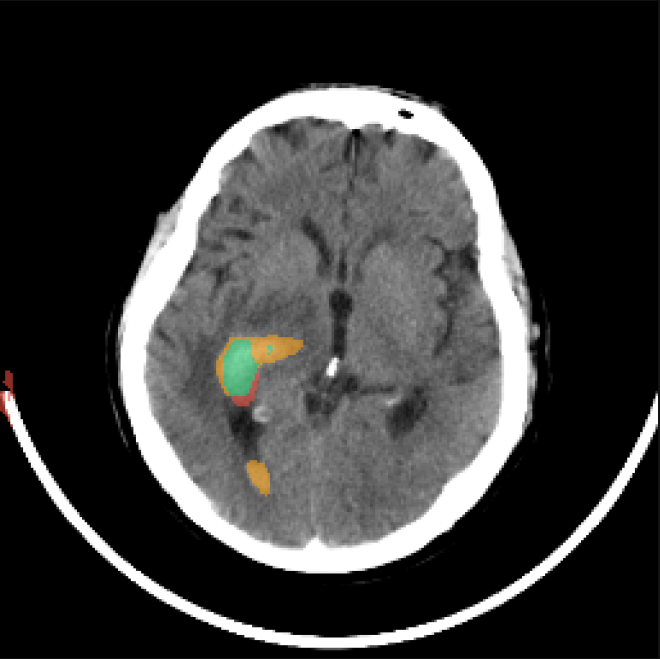

Axial (-3) Image



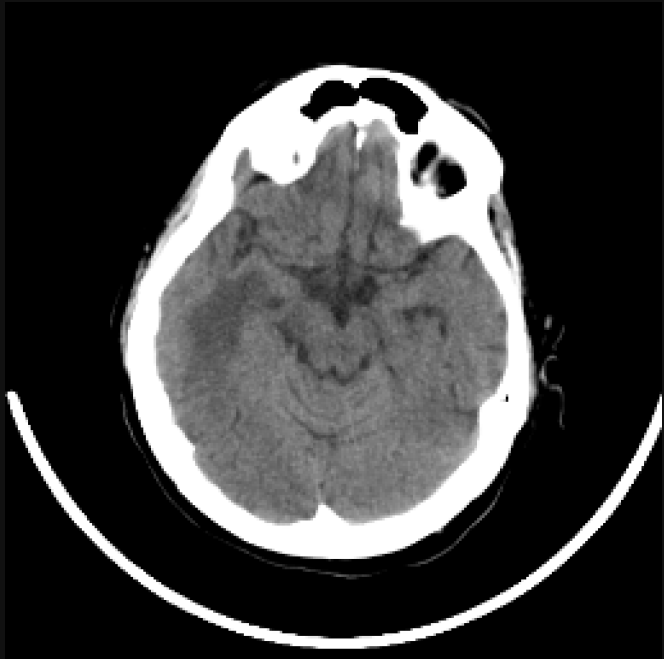

Axial (-3) Ground Truth



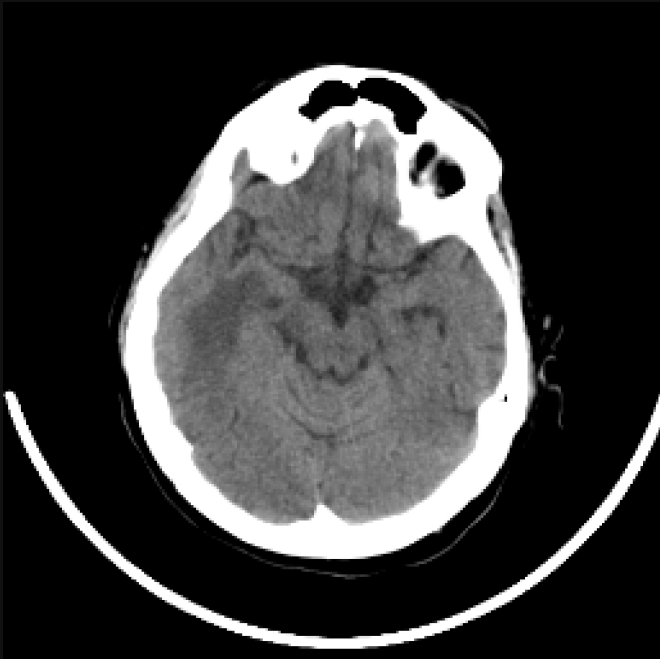

Axial (-3) Eval Composite

