Axial (+3) Image



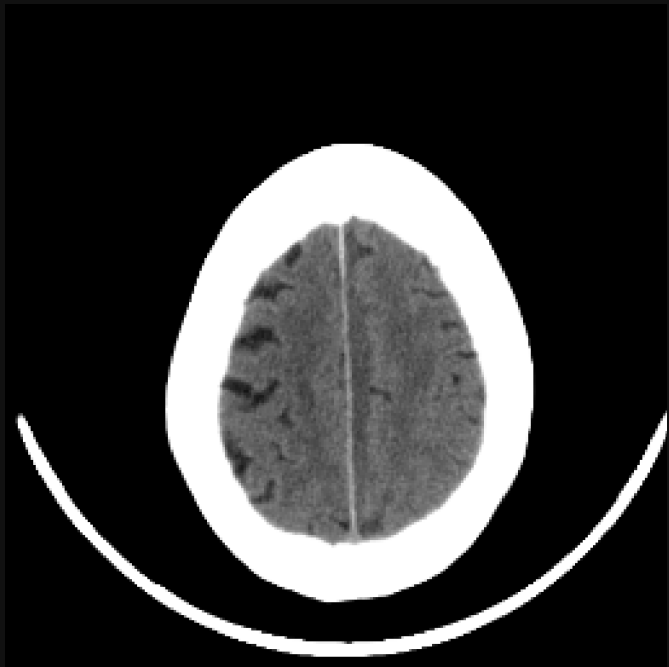

Axial (+3) Ground Truth



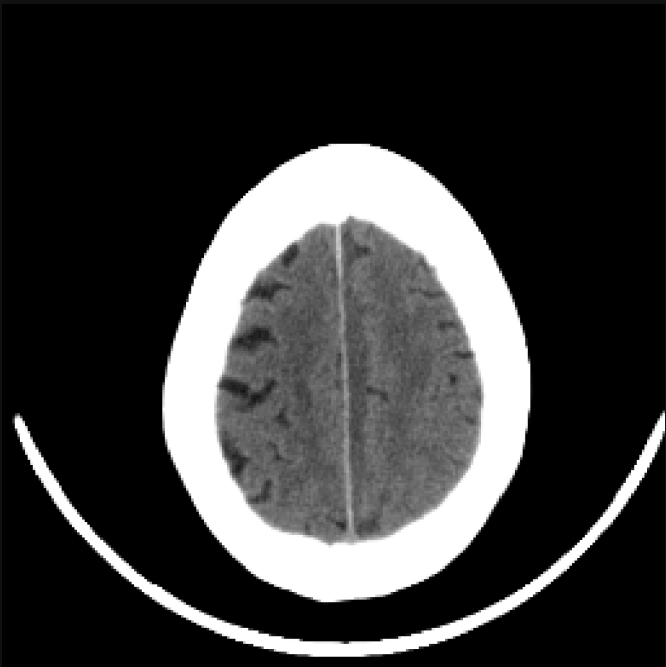

Axial (+3) Eval Composite



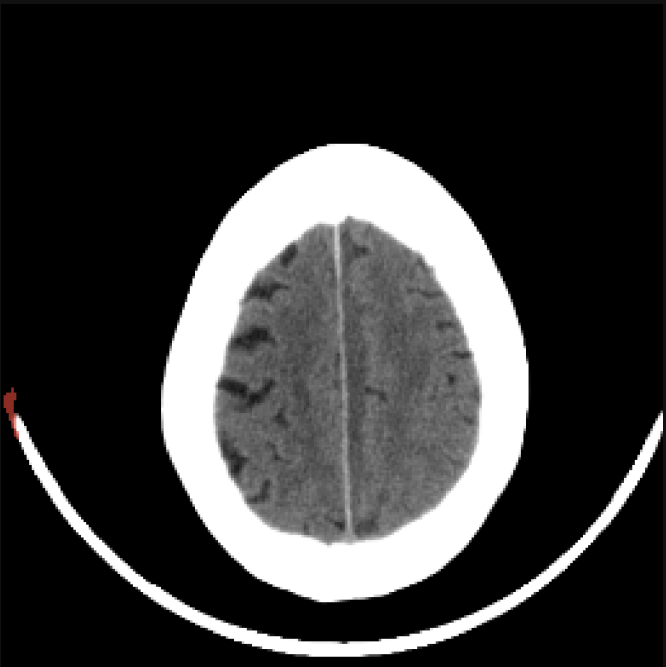

Patient: BHSD_0159
Dice: 0.0000 | IoU: 0.0000
Prec: 0.0000 | Rec: 0.0000 | Spec: 0.9999
TP:0 FP:620 FN:481 TN:4193203

GT Vol: 2.29 mL | Pred Vol: 2.96 mL
RVD: +28.9%
HD95: 140.01 mm | ASSD: 126.51 mm

Lesions GT/Pred: 1/4
Lesion Sens/Prec: 0.00/0.00

Optimal Thresh: 0.30 (Dice 0.0000)

Diagnosis:
Severe over-segmentation; spurious false-positive clusters present.
Boundary distance is large (HD95=140.0mm), indicating localized regions of poor boundary agreement even where bulk overlap looks fine.

- False Positive
- False Negative
- Ground Truth

Axial (Center) Image



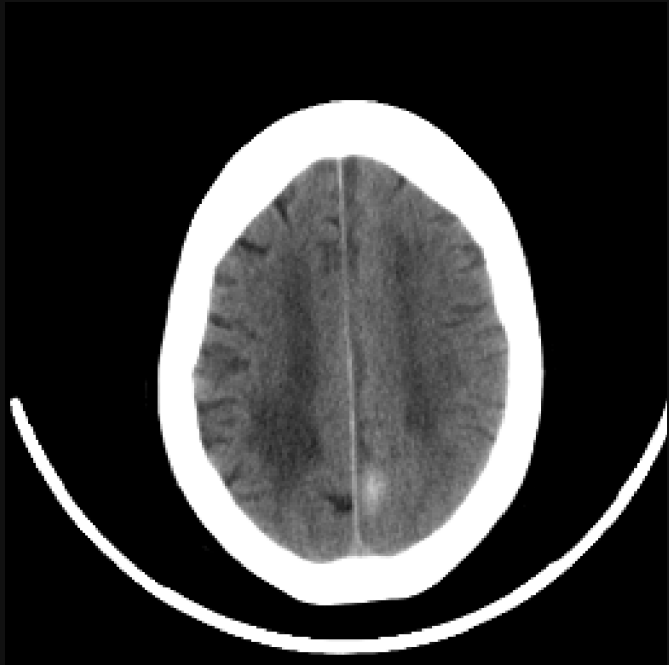

Axial (Center) Ground Truth



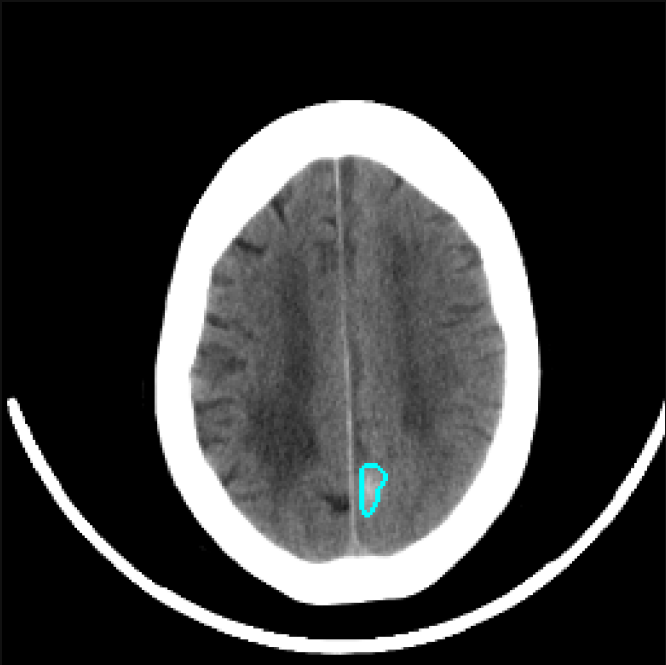

Axial (Center) Eval Composite



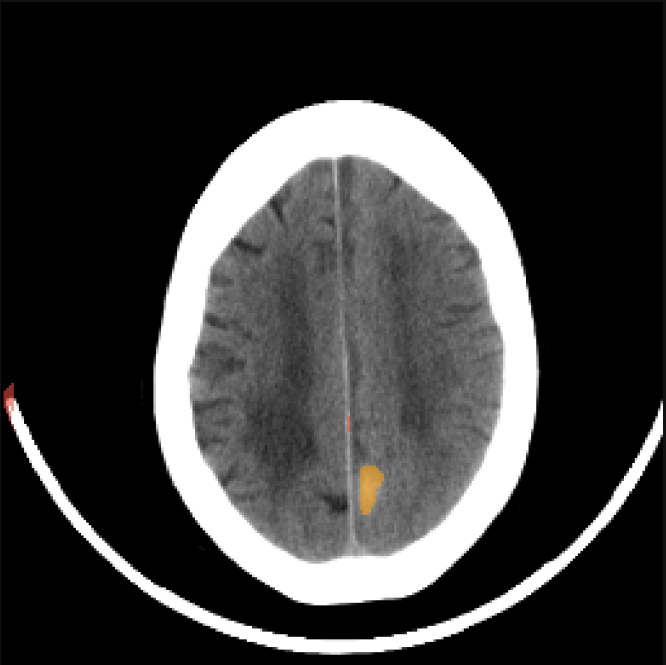

Axial (-3) Image



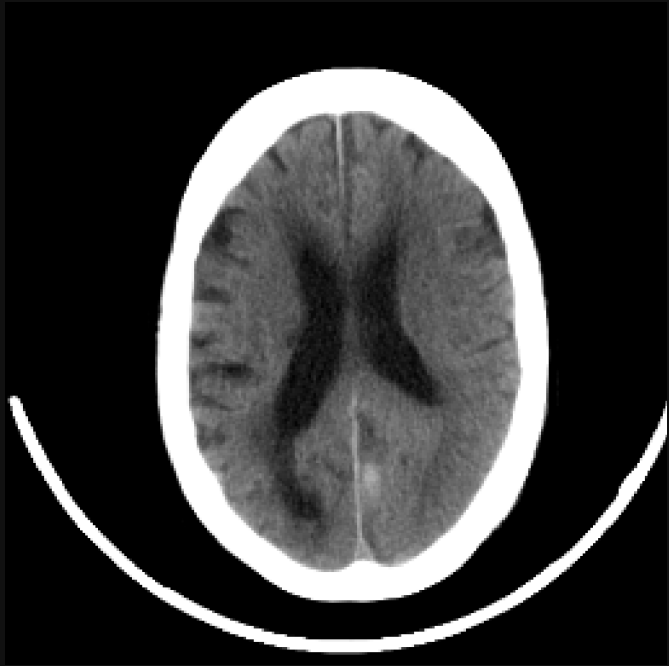

Axial (-3) Ground Truth



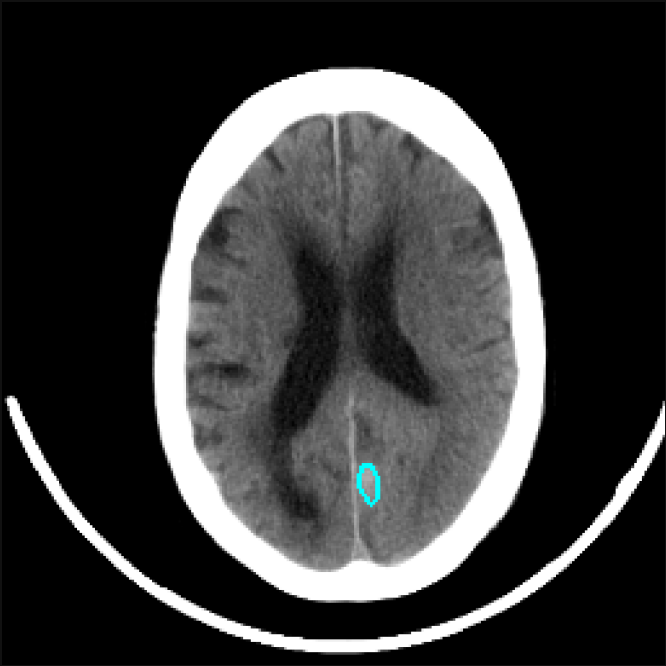

Axial (-3) Eval Composite

