Axial (+3) Image



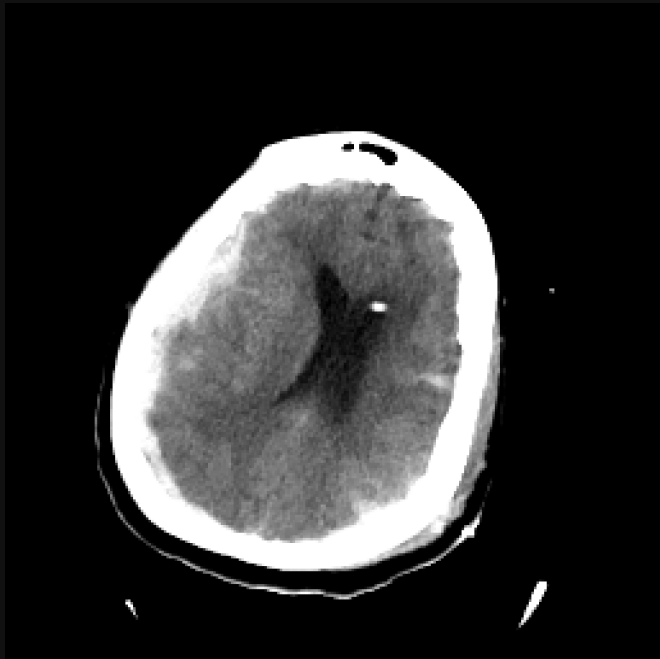

Axial (+3) Ground Truth



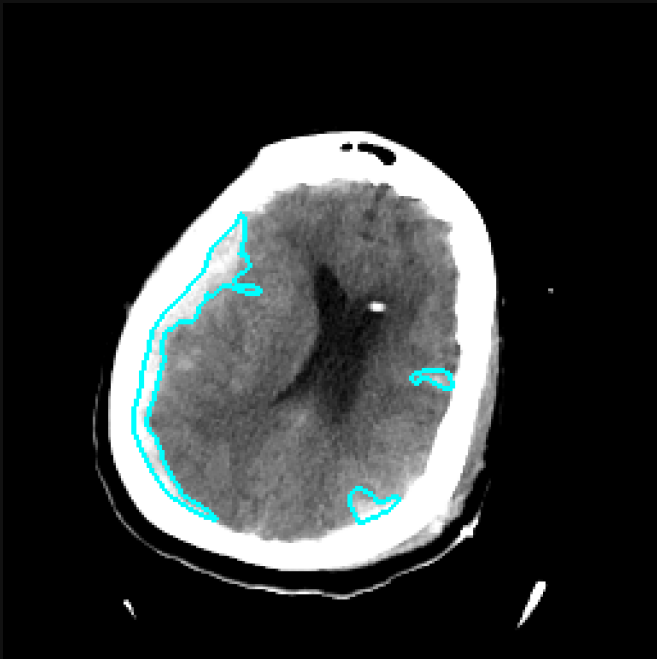

Axial (+3) Eval Composite



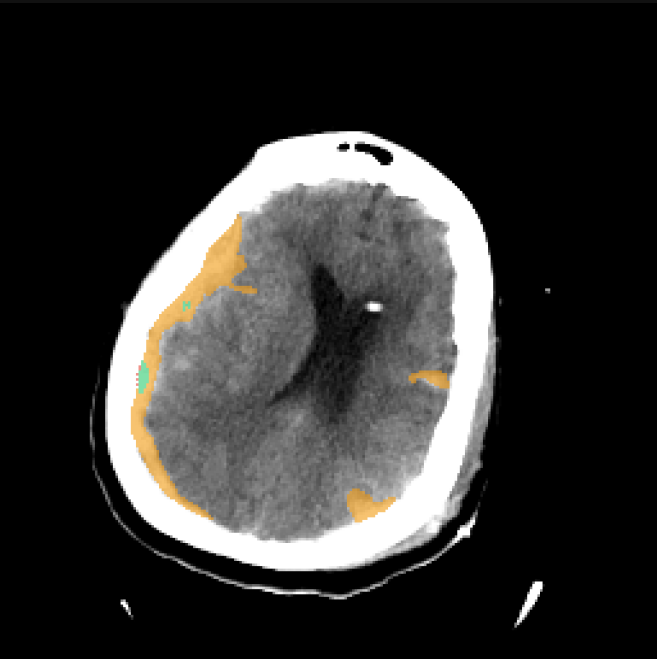

Patient: BHSD_0161
Dice: 0.1577 | IoU: 0.0856
Prec: 0.8432 | Rec: 0.0870 | Spec: 0.9999
TP:1887 FP:351 FN:19803 TN:4172263

GT Vol: 106.34 mL | Pred Vol: 10.97 mL
RVD: -89.7%
HD95: 59.82 mm | ASSD: 3.61 mm

Lesions GT/Pred: 7/5
Lesion Sens/Prec: 0.14/0.33

Optimal Thresh: 0.30 (Dice 0.1707)

Diagnosis:
Severe under-segmentation; missed significant hemorrhage volume.
Multi-focal case: missed 6 of 7 distinct hemorrhage foci entirely, despite
distant pixel-level overlap on the detected ones. Boundary distance is
large (HD95=59.8mm), indicating localized regions of substantial
disagreement even where bulk overlap looks fine.

Legend:
True Positive
False Positive
False Negative
Ground Truth

Axial (Center) Image



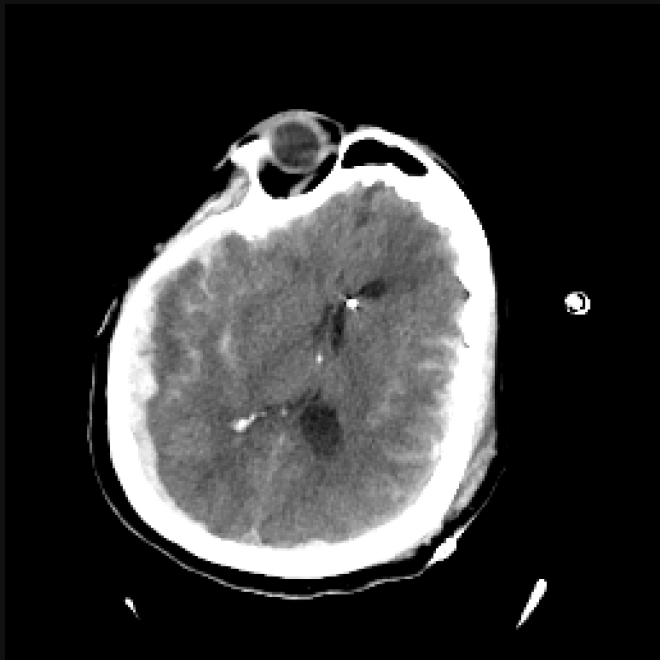

Axial (Center) Ground Truth



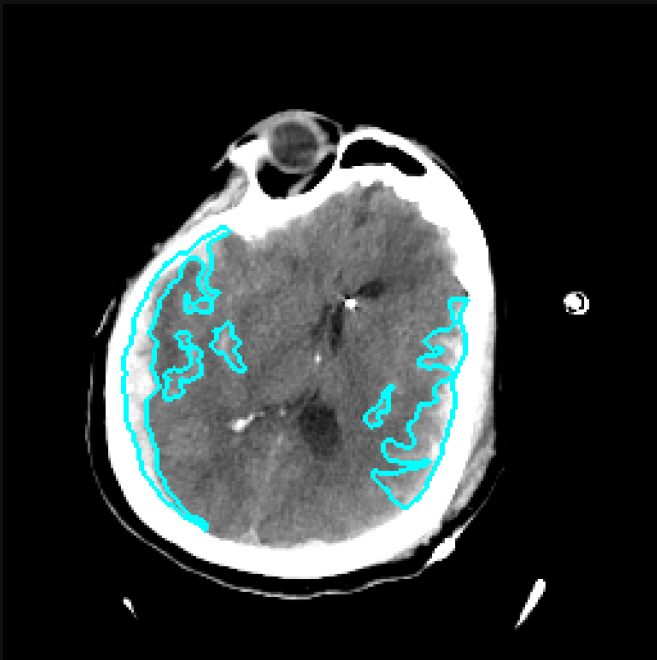

Axial (Center) Eval Composite



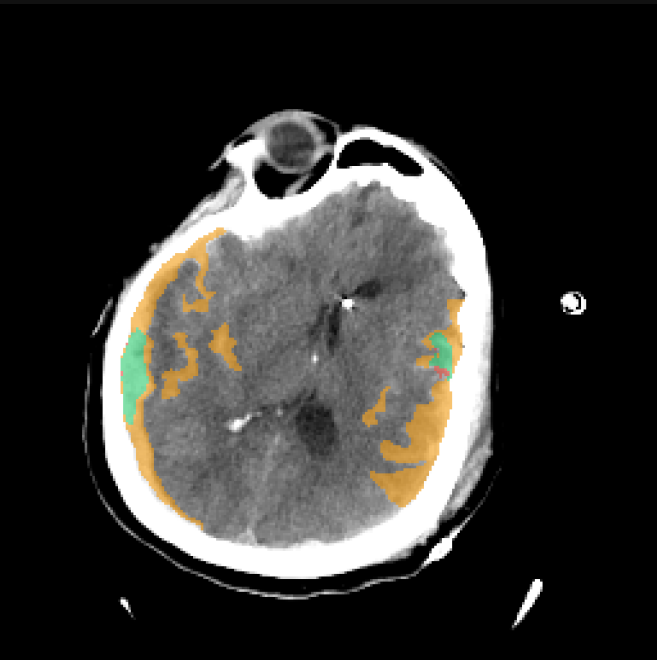

Axial (-3) Image



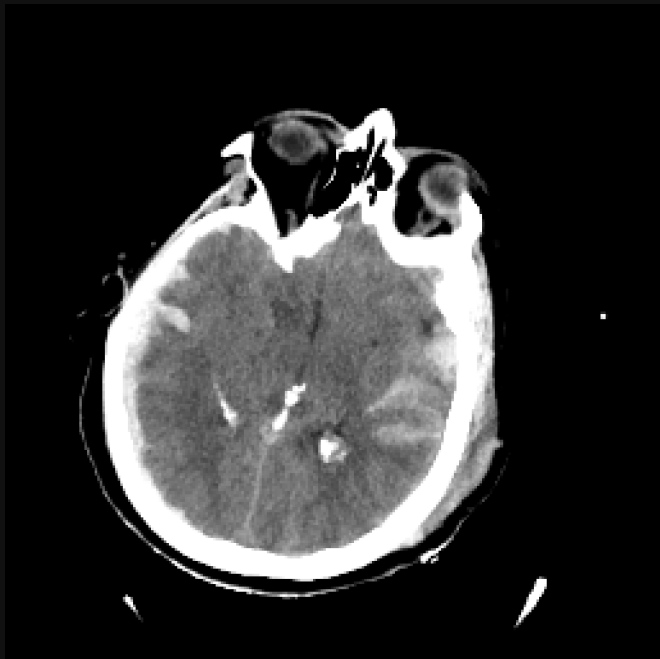

Axial (-3) Ground Truth



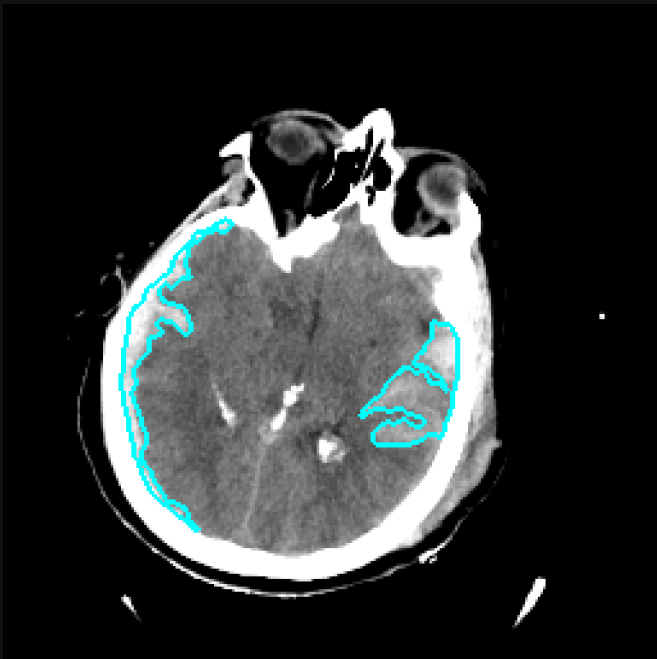

Axial (-3) Eval Composite

