Axial (+3) Image



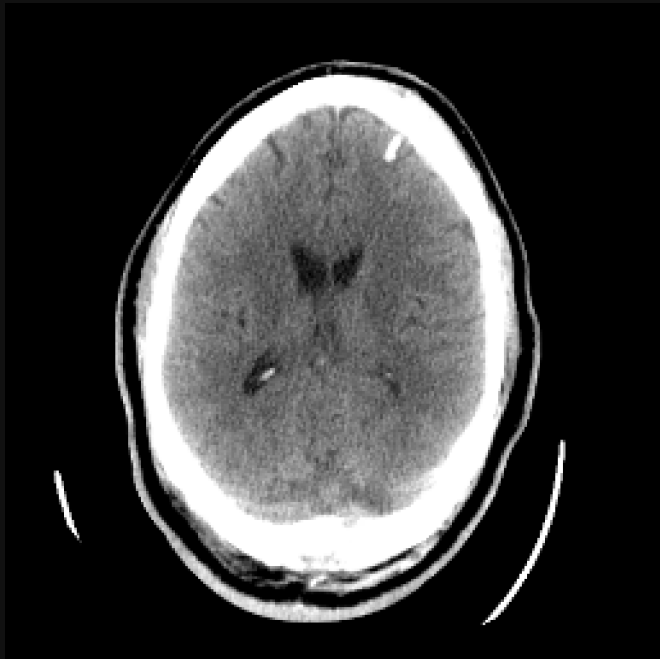

Axial (+3) Ground Truth



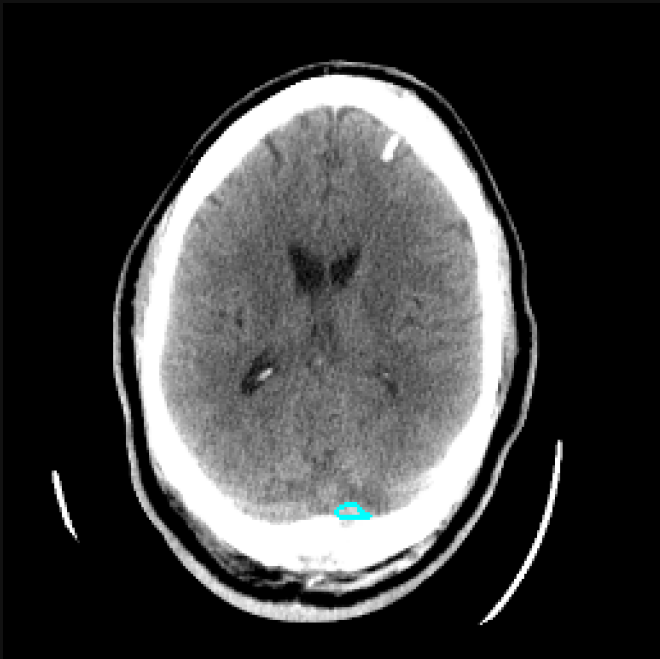

Axial (+3) Eval Composite



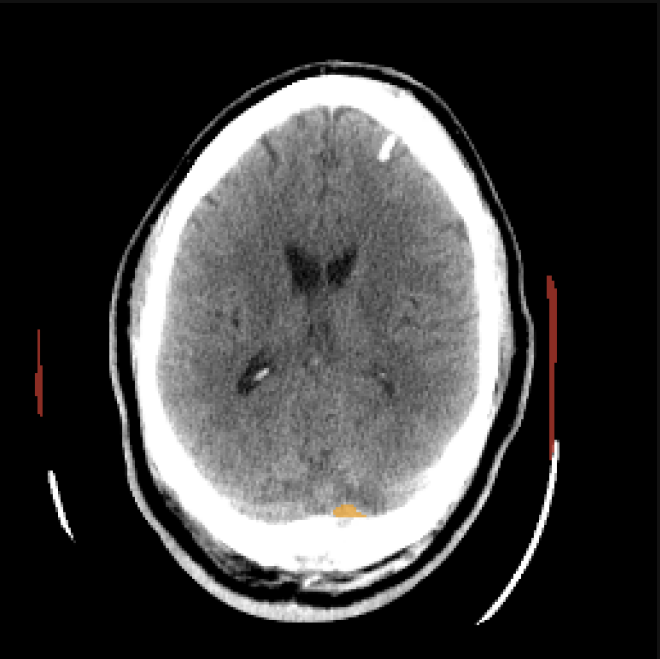

Patient: BHSD_0163
Dice: 0.0000 | IoU: 0.0000
Prec: 0.0000 | Rec: 0.0000 | Spec: 0.9991
TP:0 FP:3857 FN:742 TN:4189705

GT Vol: 3.54 mL | Pred Vol: 18.39 mL
RVD: +419.8%
HD95: 111.61 mm | ASSD: 96.62 mm

Lesions GT/Pred: 2/2
Lesion Sens/Prec: 0.00/0.00

Optimal Thresh: 0.30 (Dice 0.0000)

Diagnosis:
Severe over-segmentation; spurious false-positive clusters present.
Multi-focal case: missed 2 of 2 distinct hemorrhage foci entirely, despite
distant pixel-level overlap on the detected ones. Boundary distance is
large (HD95=111.6mm), indicating localized regions of substantial
disagreement even where bulk overlap looks fine.

Legend:
True Positive
False Positive
False Negative
Ground Truth

Axial (Center) Image



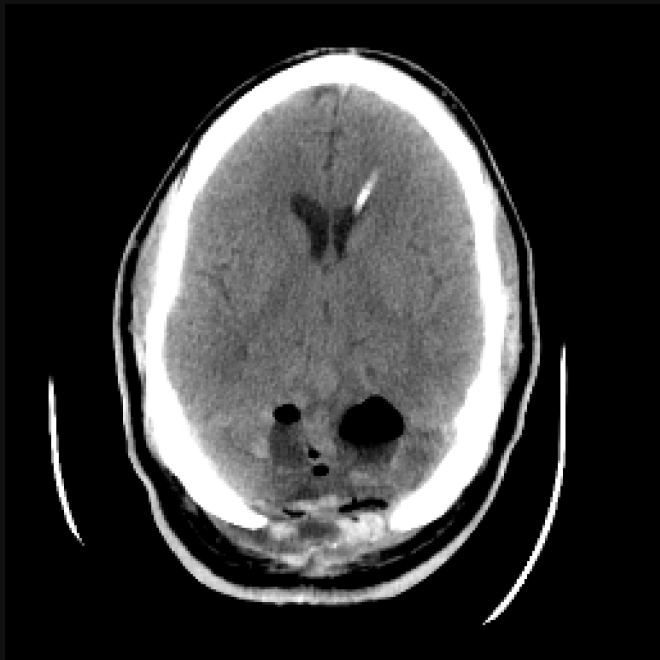

Axial (Center) Ground Truth



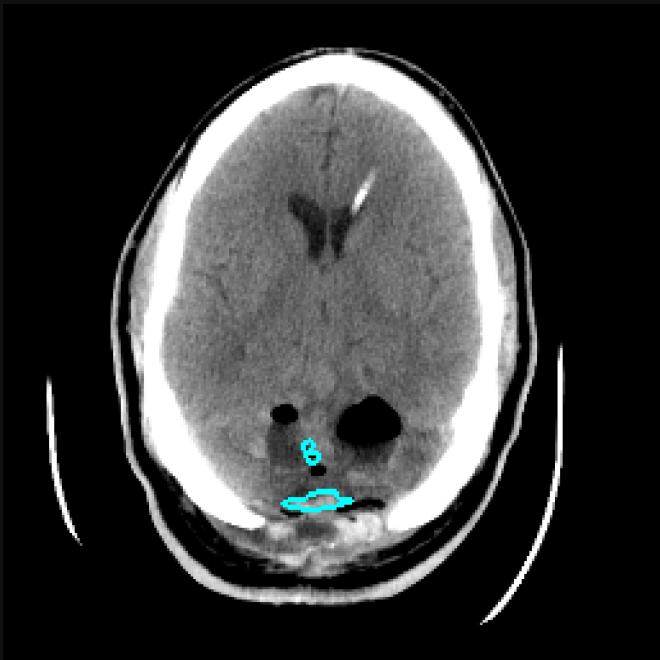

Axial (Center) Eval Composite



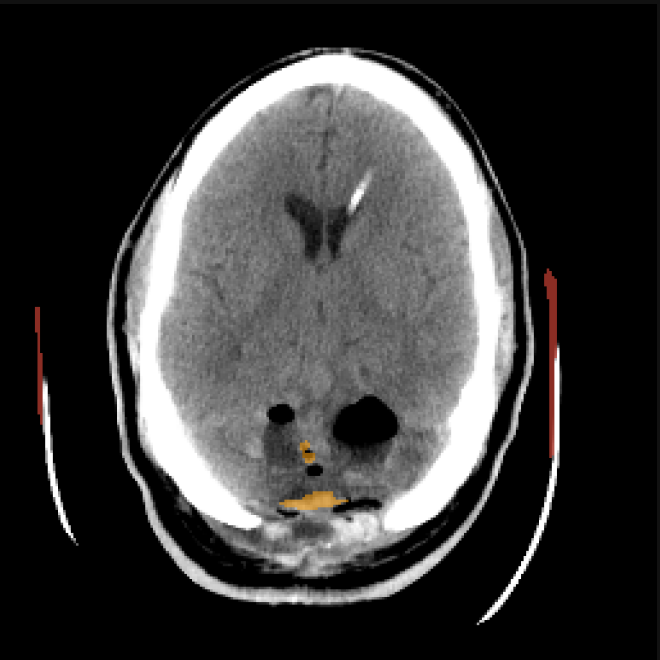

Axial (-3) Image



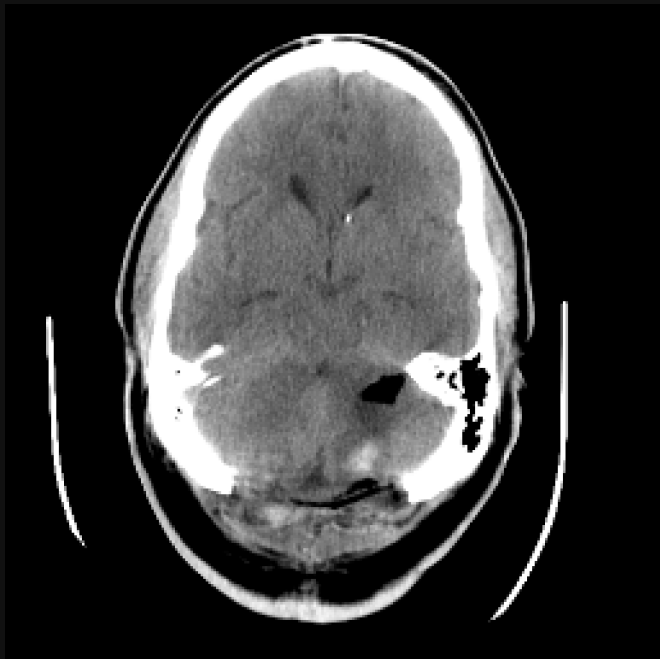

Axial (-3) Ground Truth



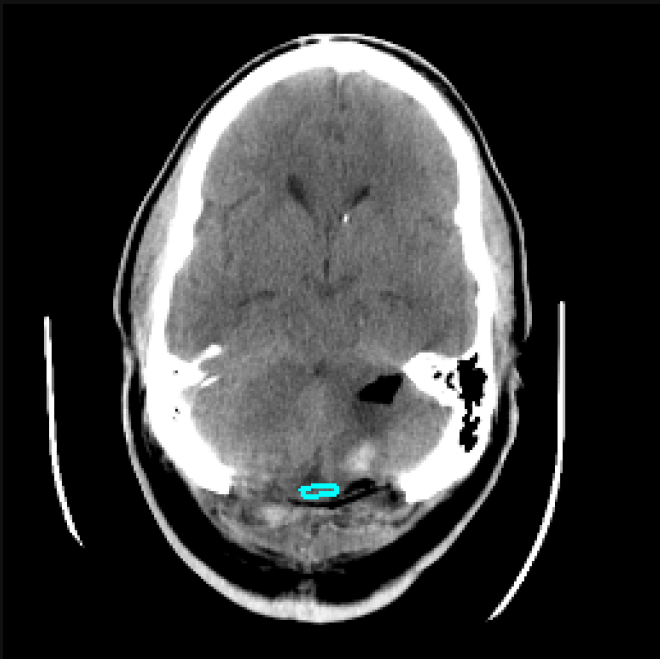

Axial (-3) Eval Composite

