Axial (+3) Image



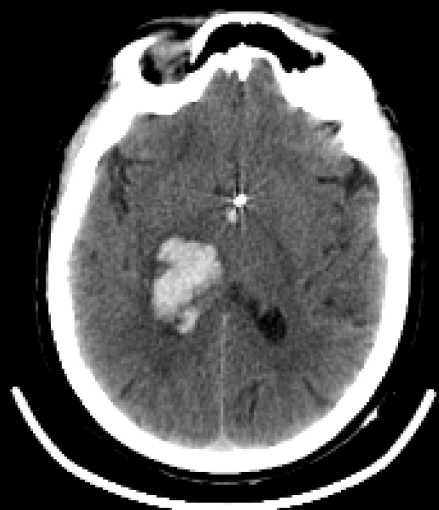

Axial (+3) Ground Truth



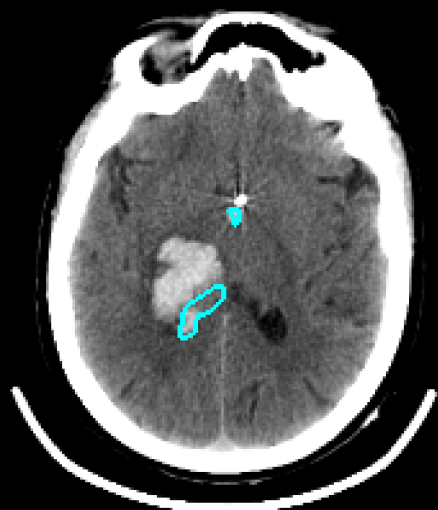

Axial (+3) Eval Composite



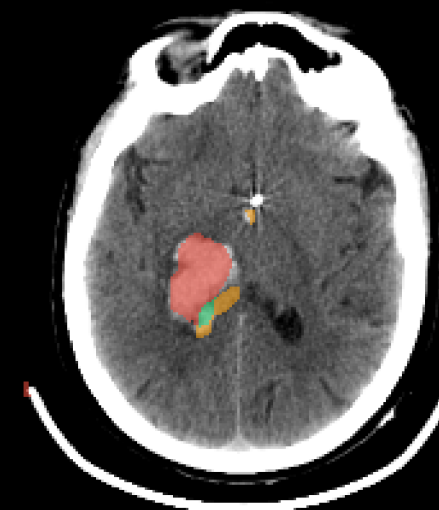

Patient: BHSD_0164
Dice: 0.0359 | IoU: 0.0183
Prec: 0.0276 | Rec: 0.0516 | Spec: 0.9989
TP:126 FP:4445 FN:2316 TN:4187417

GT Vol: 11.97 mL | Pred Vol: 22.41 mL
RVD: +87.2%
HD95: 67.16 mm | ASSD: 17.70 mm

Lesions GT/Pred: 6/4
Lesion Sens/Prec: 0.00/0.00

Optimal Thresh: 0.30 (Dice 0.0369)

Diagnosis:
Severe over-segmentation; spurious false-positive clusters present.
Main focus: missed 6 of 6 distinct hemorrhage foci entirely, despite
contrast enhancement overlap on the detected ones. Boundary distance is
large (HD95=67.2mm), indicating localized regions of substantial
disagreement even where bulk overlap looks fine.
Ground Truth

Axial (Center) Image



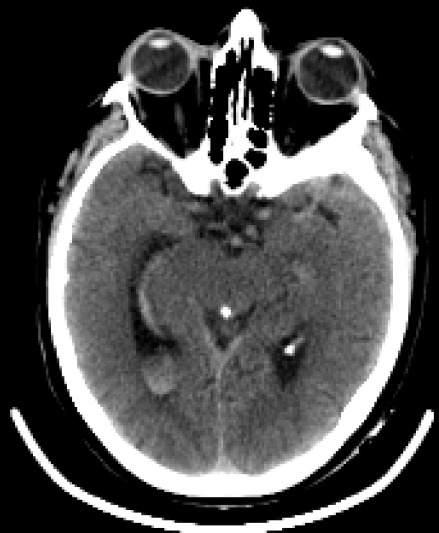

Axial (Center) Ground Truth



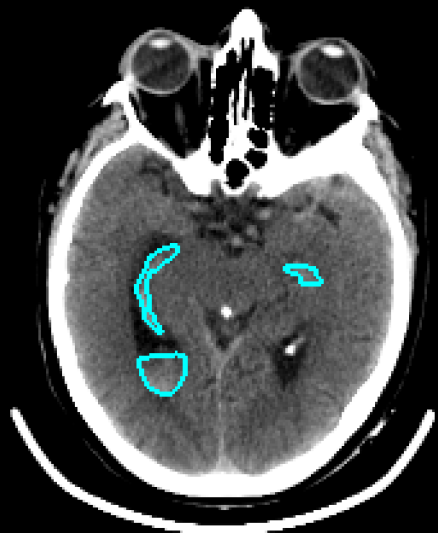

Axial (Center) Eval Composite



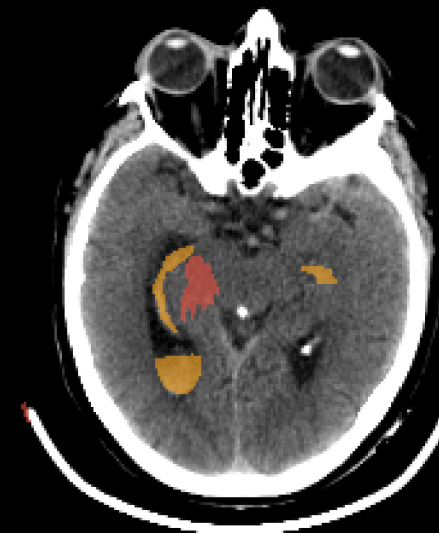

Axial (-3) Image



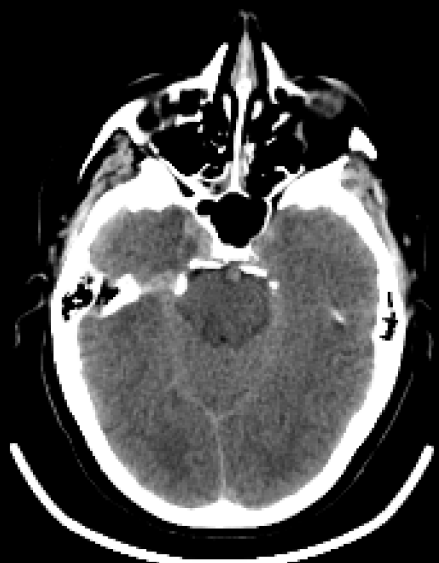

Axial (-3) Ground Truth



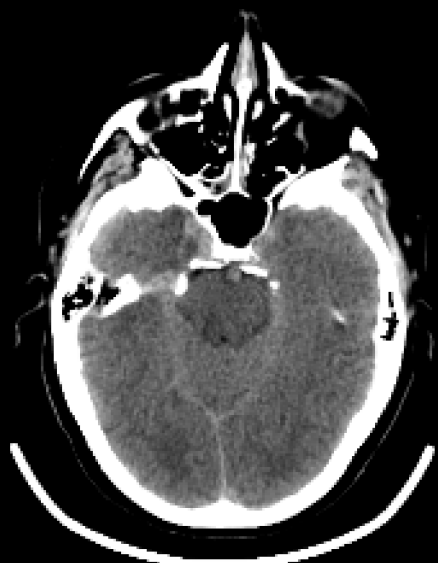

Axial (-3) Eval Composite

