Axial (+3) Image



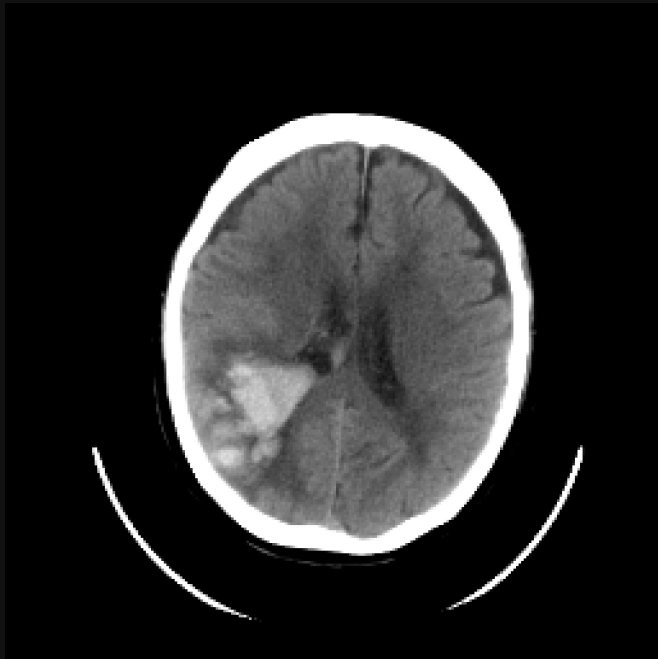

Axial (+3) Ground Truth



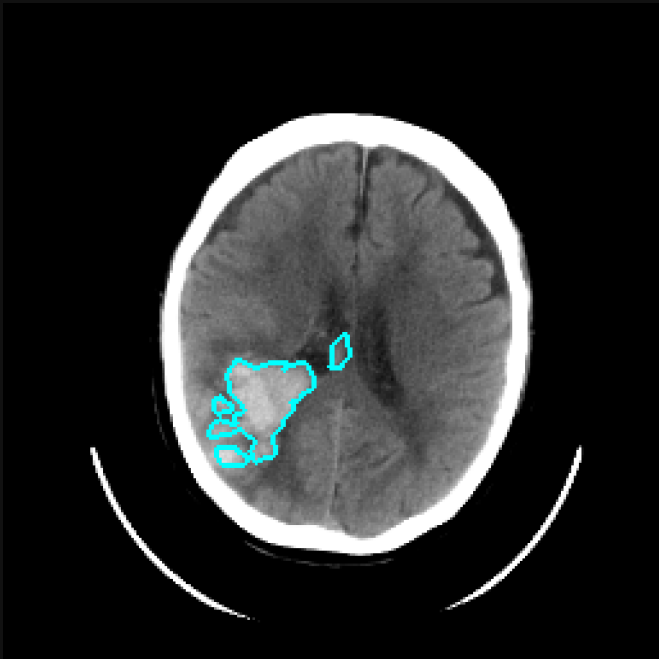

Axial (+3) Eval Composite



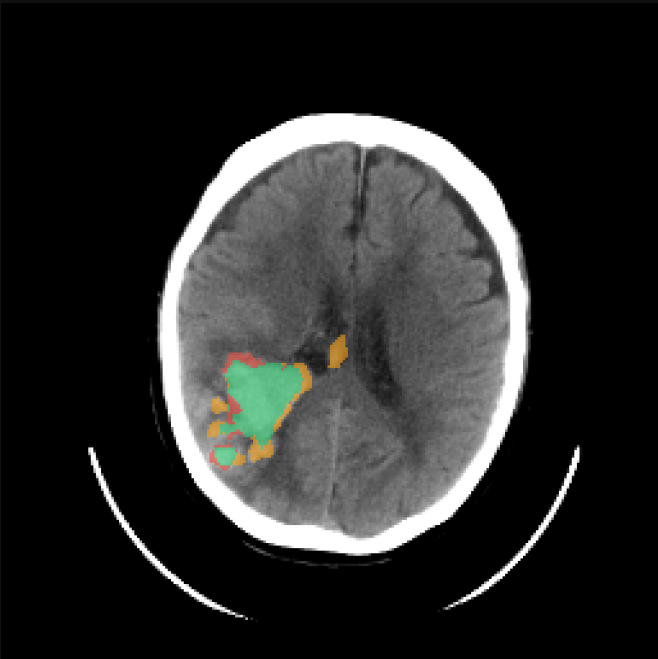

Patient: BHSD_0167
Dice: 0.7535 | IoU: 0.6045
Prec: 0.7467 | Rec: 0.7605 | Spec: 0.9993
TP:9047 FP:3069 FN:2849 TN:4179339

GT Vol: 56.72 mL | Pred Vol: 57.77 mL
RVD: +1.8%
HD95: 60.02 mm | ASSD: 8.58 mm

Lesions GT/Pred: 2/9
Lesion Sens/Prec: 0.50/0.11

Optimal Thresh: 0.70 (Dice 0.7623)

Diagnosis:
Moderate agreement with mixed boundary discrepancies. Multi-focal case:
True Positive
False Positive
False Negative
Ground Truth

Axial (Center) Image



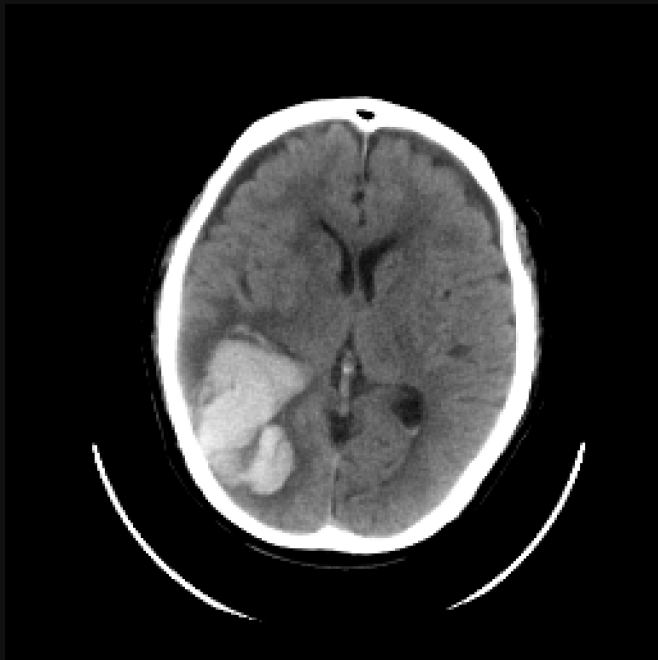

Axial (Center) Ground Truth



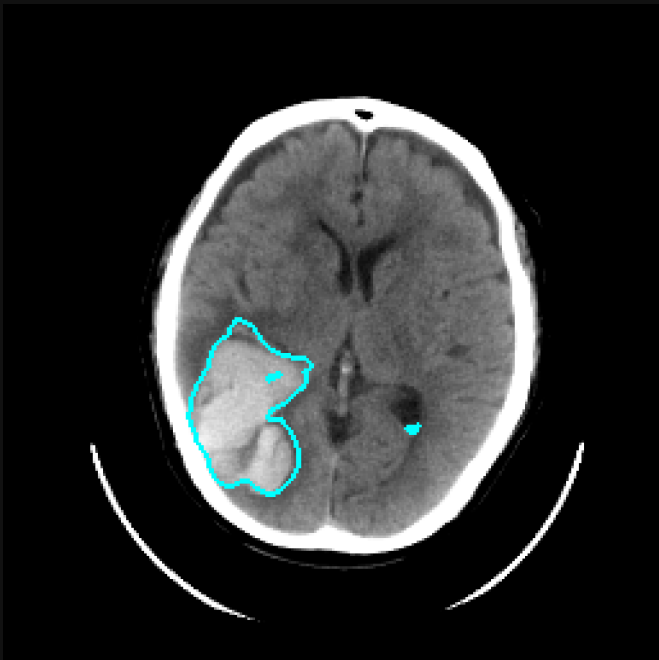

Axial (Center) Eval Composite



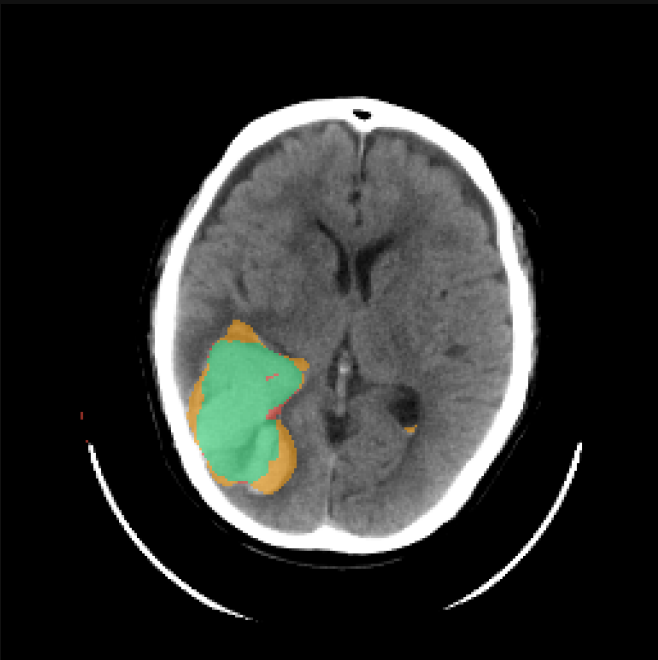

Axial (-3) Image



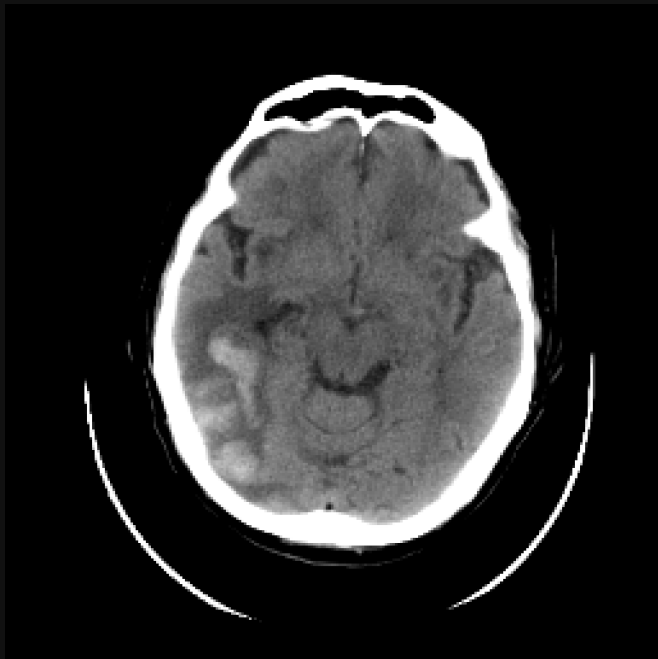

Axial (-3) Ground Truth



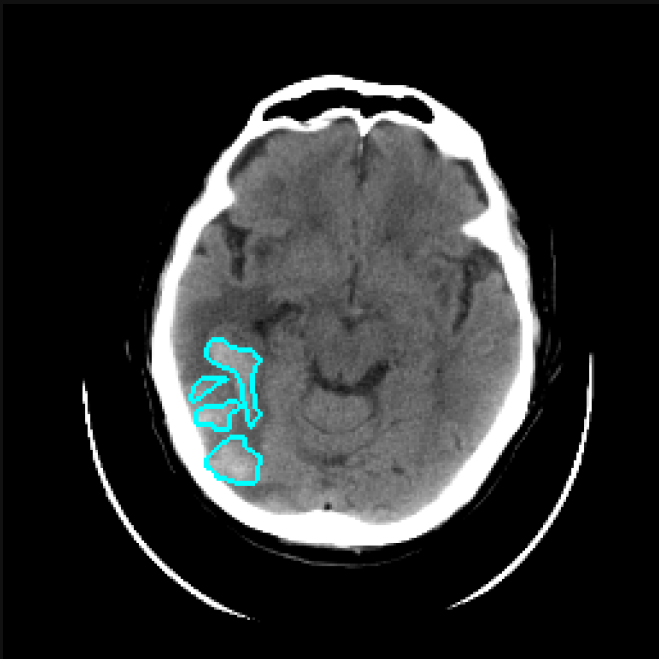

Axial (-3) Eval Composite

