Axial (+3) Image



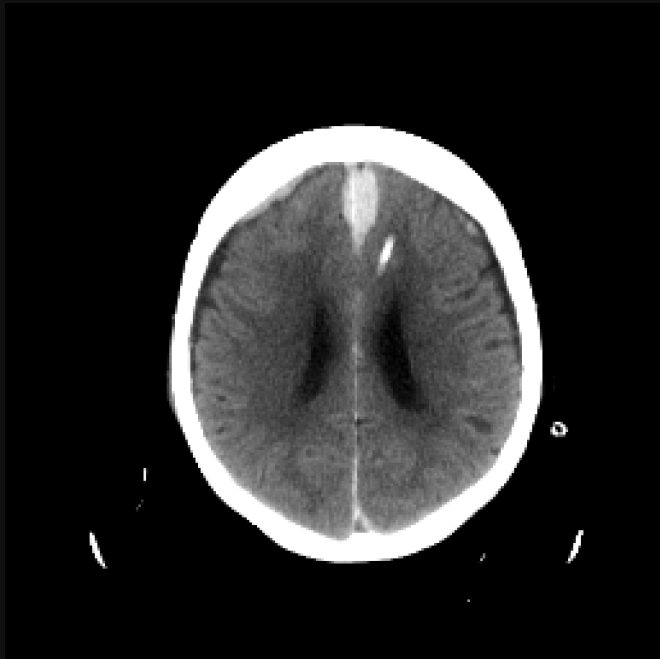

Axial (+3) Ground Truth



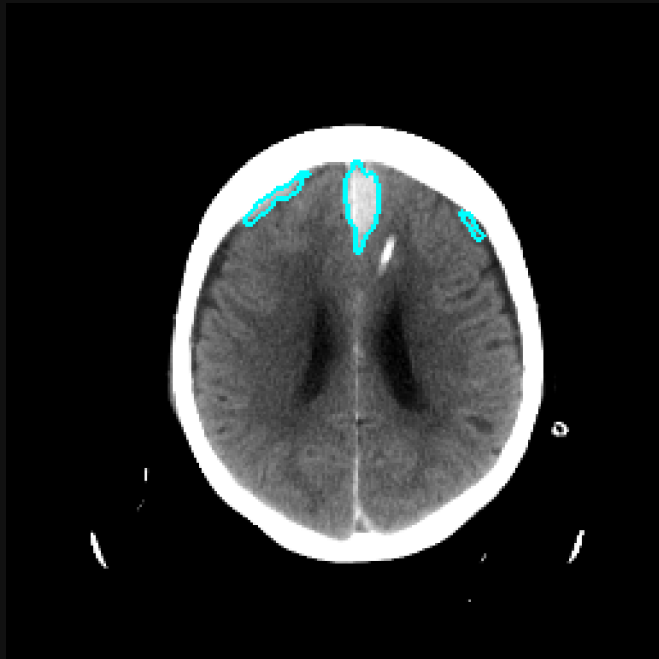

Axial (+3) Eval Composite



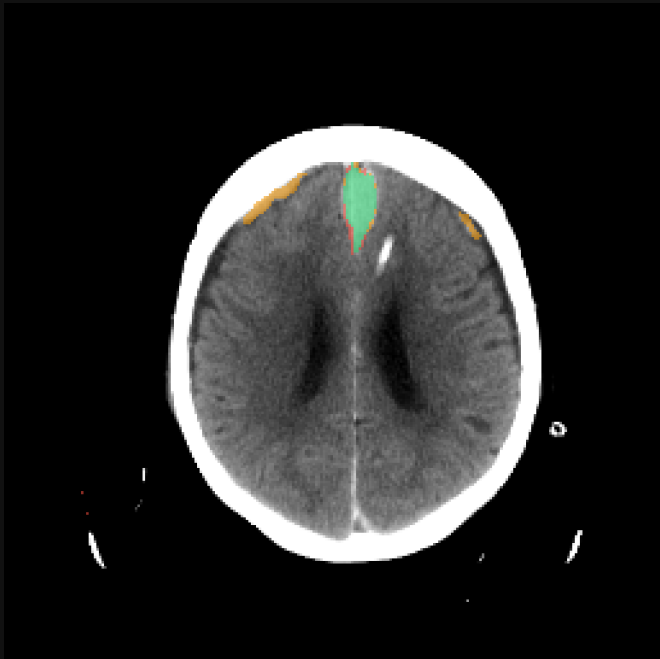

Patient: BHSD_0170
Dice: 0.4563 | IoU: 0.2956
Prec: 0.5345 | Rec: 0.3981 | Spec: 0.9993
TP:3126 FP:2723 FN:4726 TN:4183729

GT Vol: 37.44 mL | Pred Vol: 27.89 mL
RVD: -25.5%
HD95: 81.03 mm | ASSD: 36.82 mm

Lesions GT/Pred: 15/10
Lesion Sens/Prec: 0.07/0.12

Optimal Thresh: 0.70 (Dice 0.4708)

Diagnosis:
Severe under-segmentation; missed significant hemorrhage volume.
Multi-focal case: Missed 14 of 15 distinct hemorrhage foci entirely, despite
distant pixel-level overlap on the detected ones. Boundary distance is large
(HD95=81.0mm), indicating localized regions of substantial disagreement
even where bulk overlap looks fine.

Legend:
True Positive
False Positive
False Negative
Ground Truth

Axial (Center) Image



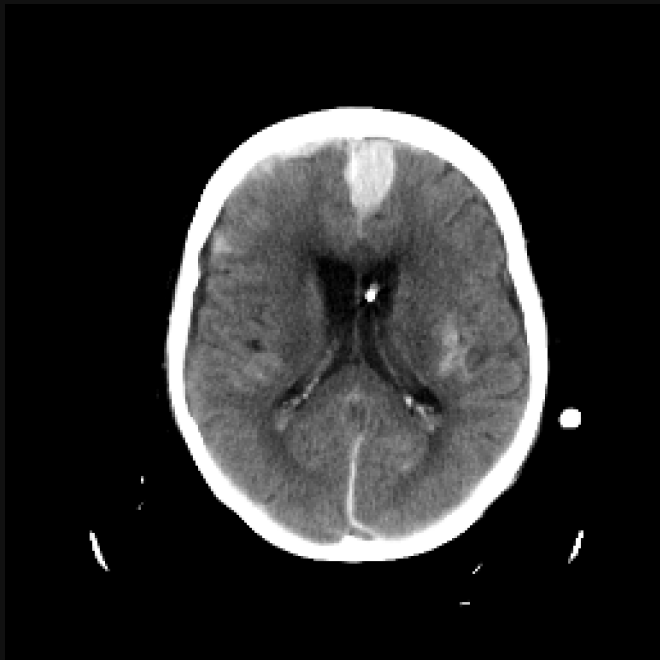

Axial (Center) Ground Truth



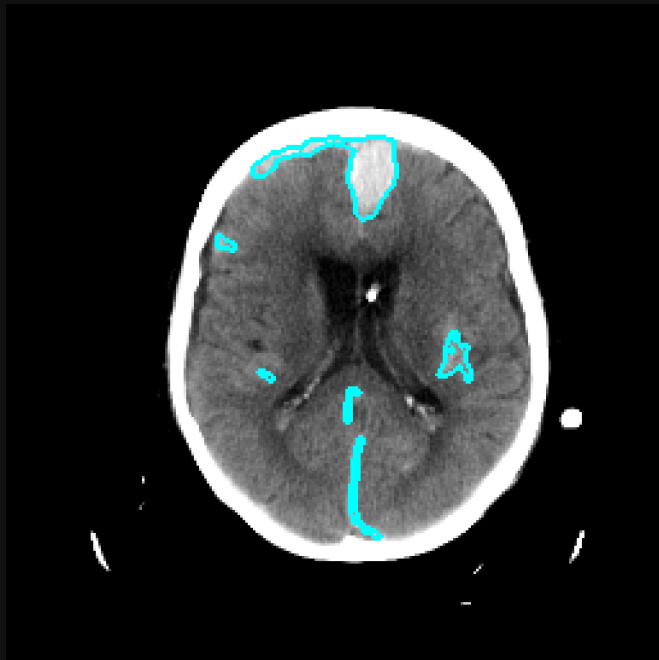

Axial (Center) Eval Composite



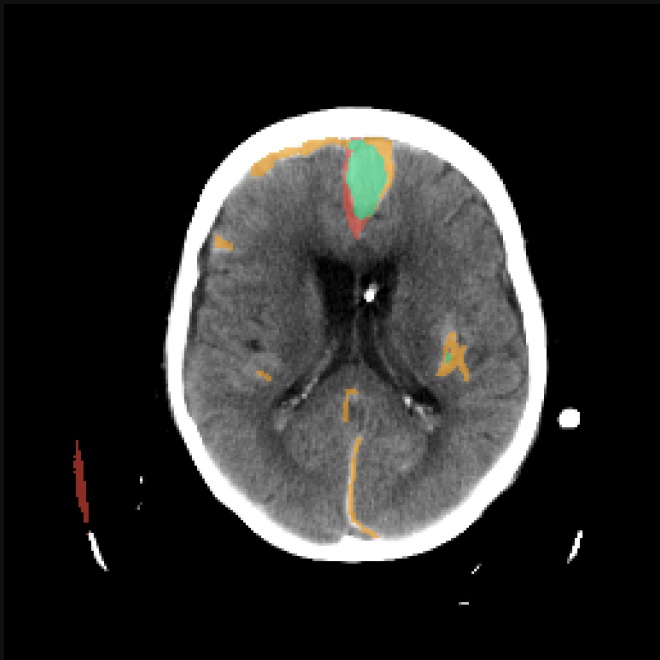

Axial (-3) Image



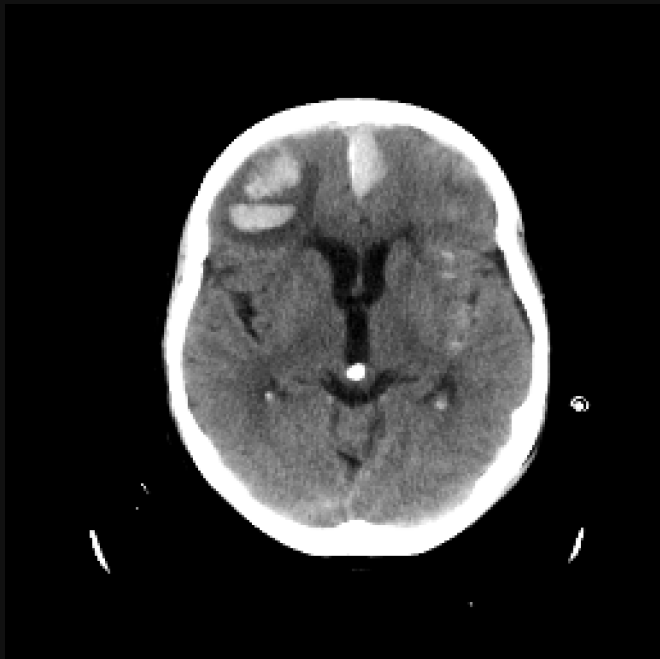

Axial (-3) Ground Truth



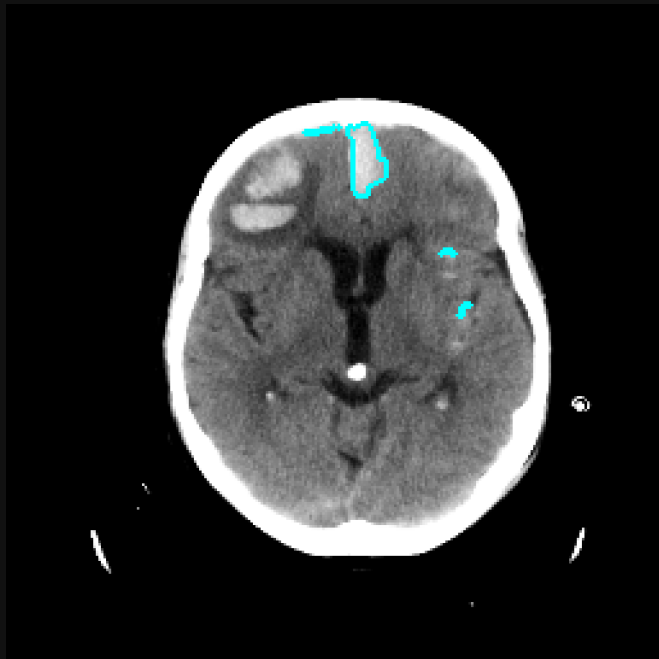

Axial (-3) Eval Composite

